World Journal of *Gastroenterology*

World J Gastroenterol 2020 April 21; 26(15): 1683-1846





Published by Baishideng Publishing Group Inc

World Journal of Gastroenterology

Contents

Weekly Volume 26 Number 15 April 21, 2020

OPINION REVIEW

1683 Determining the role for uric acid in non-alcoholic steatohepatitis development and the utility of urate metabolites in diagnosis: An opinion review Brennan P, Clare K, George J, Dillon JF

REVIEW

- 1691 Torque teno virus in liver diseases: On the way towards unity of view Reshetnyak VI, Maev IV, Burmistrov AI, Chekmazov IA, Karlovich TI
- 1708 Blood-based biomarkers for early detection of esophageal squamous cell carcinoma Chu LY, Peng YH, Weng XF, Xie JJ, Xu YW

MINIREVIEWS

- 1726 Spontaneous porto-systemic shunts in liver cirrhosis: Clinical and therapeutical aspects Nardelli S, Riggio O, Gioia S, Puzzono M, Pelle G, Ridola L
- 1733 Update on quinolone-containing rescue therapies for Helicobacter pylori infection Mori H. Suzuki H

ORIGINAL ARTICLE

Basic Study

- 1745 DNAH17-AS1 promotes pancreatic carcinoma by increasing PPME1 expression via inhibition of miR-432-5p Xu T, Lei T, Li SQ, Mai EH, Ding FH, Niu B
- 1758 PTEN-induced kinase 1-induced dynamin-related protein 1 Ser637 phosphorylation reduces mitochondrial fission and protects against intestinal ischemia reperfusion injury Qasim W, Li Y, Sun RM, Feng DC, Wang ZY, Liu DS, Yao JH, Tian XF

Case Control Study

1775 Value of long non-coding RNA Rpph1 in esophageal cancer and its effect on cancer cell sensitivity to radiotherapy Li ZY, Li HF, Zhang YY, Zhang XL, Wang B, Liu JT

Retrospective Study

1792 Prevalence, clinical characteristics, risk factors, and indicators for lean Chinese adults with nonalcoholic fatty liver disease Zeng J, Yang RX, Sun C, Pan Q, Zhang RN, Chen GY, Hu Y, Fan JG



Conte	World Journal of Gastroenterology Volume 26 Number 15 April 21, 2020
1805	Validation of the six-and-twelve criteria among patients with hepatocellular carcinoma and performance score 1 receiving transarterial chemoembolization <i>Wang ZX, Li J, Wang EX, Xia DD, Bai W, Wang QH, Yuan J, Li XM, Niu J, Yin ZX, Xia JL, Fan DM, Han GH</i>
1820	META-ANALYSIS Chemoprevention of gastric cancer development after <i>Helicobacter pylori</i> eradication therapy in an East Asian population: Meta-analysis <i>Sugimoto M, Murata M, Yamaoka Y</i>

CASE REPORT

1841 Refractory very early-onset inflammatory bowel disease associated with cytosolic isoleucyl-tRNA synthetase deficiency: A case report Fagbemi A, Newman WG, Tangye SG, Hughes SM, Cheesman E, Arkwright PD



Contents	<i>World Journal of Gastroenterology</i> Volume 26 Number 15 April 21, 2020		
ABOUT COVER	Associate Editor of <i>World Journal of Gastroenterology</i> , Daniel T Farkas, MD, Associate Professor, Surgeon, Department of Surgery, Bronx-Lebanon Hospital Center, Bronx, NY 10457, United States		
AIMS AND SCOPE	The primary aim of <i>World Journal of Gastroenterology</i> (<i>WJG, World J</i> <i>Gastroenterol</i>) is to provide scholars and readers from various fields of gastroenterology and hepatology with a platform to publish high-quality basic and clinical research articles and communicate their research findings online. <i>WJG</i> mainly publishes articles reporting research results and findings obtained in the field of gastroenterology and hepatology and covering a wide range of topics including gastroenterology, hepatology, gastrointestinal endoscopy, gastrointestinal surgery, gastrointestinal oncology, and pediatric gastroenterology.		
INDEXING/ABSTRACTING	The <i>WJG</i> is now indexed in Current Contents [®] /Clinical Medicine, Science Citation Index Expanded (also known as SciSearch [®]), Journal Citation Reports [®] , Index Medicus, MEDLINE, PubMed, PubMed Central, and Scopus. The 2019 edition of Journal Citation Report [®] cites the 2018 impact factor for <i>WJG</i> as 3.411 (5-year impact factor: 3.579), ranking <i>WJG</i> as 35 th among 84 journals in gastroenterology and hepatology (quartile in category Q2). CiteScore (2018): 3.43.		
RESPONSIBLE EDITORS FOR THIS ISSUE	Responsible Electronic Editor: Yu-Jie Ma Proofing Production Department Director: Xiang Li Responsible Editorial Office Director: Ze-Mao Gong		
NAME OF JOURNAL	INSTRUCTIONS TO AUTHORS		
World Journal of Gastroenterology ISSN ISSN 1007-9327 (print) ISSN 2219-2840 (online)	https://www.wjgnet.com/bpg/gerinfo/204 GUIDELINES FOR ETHICS DOCUMENTS https://www.wjgnet.com/bpg/GerInfo/287		
LAUNCH DATE October 1, 1995	GUIDELINES FOR NON-NATIVE SPEAKERS OF ENGLISH https://www.wjgnet.com/bpg/gerinfo/240		
FREQUENCY Weekly	PUBLICATION ETHICS https://www.wjgnet.com/bpg/GerInfo/288		
EDITORS-IN-CHIEF Subrata Ghosh, Andrzej S Tarnawski	PUBLICATION MISCONDUCT https://www.wjgnet.com/bpg/gerinfo/208		
EDITORIAL BOARD MEMBERS http://www.wjgnet.com/1007-9327/editorialboard.htm	ARTICLE PROCESSING CHARGE https://www.wjgnet.com/bpg/gerinfo/242		
PUBLICATION DATE April 21, 2020	STEPS FOR SUBMITTING MANUSCRIPTS https://www.wjgnet.com/bpg/GerInfo/239		
COPYRIGHT © 2020 Baishideng Publishing Group Inc	ONLINE SUBMISSION https://www.f6publishing.com		

© 2020 Baishideng Publishing Group Inc. All rights reserved. 7041 Koll Center Parkway, Suite 160, Pleasanton, CA 94566, USA E-mail: bpgoffice@wjgnet.com https://www.wjgnet.com



World Journal of WJ Gastroenterology

Submit a Manuscript: https://www.f6publishing.com

World J Gastroenterol 2020 April 21; 26(15): 1726-1732

DOI: 10.3748/wjg.v26.i15.1726

ISSN 1007-9327 (print) ISSN 2219-2840 (online)

MINIREVIEWS

Spontaneous porto-systemic shunts in liver cirrhosis: Clinical and therapeutical aspects

Silvia Nardelli, Oliviero Riggio, Stefania Gioia, Marta Puzzono, Giuseppe Pelle, Lorenzo Ridola

ORCID number: Silvia Nardelli (0000-0002-7038-9539); Oliviero Riggio (0000-0000-2241-3223); Stefania Gioia (0000-0002-3940-4390); Marta Puzzono (0000-0001-9959-9604); Giuseppe Pelle (0000-0002-5531-6606); Lorenzo Ridola (0000-0002-8596-2609).

Author contributions: Nardelli S and Ridola L drafted the article; Nardelli S, Riggio O and Ridola L contributed to critical revision of the article for important intellectual content; Nardelli S, Puzzono M and Gioia S contributed to conception and design; Pelle G contributed to shunts figures; Riggio O and Ridola L contributed to final approval of the article.

Conflict-of-interest statement: All authors have nothing to disclose and no conflict of interest.

Open-Access: This article is an open-access article that was selected by an in-house editor and fully peer-reviewed by external reviewers. It is distributed in accordance with the Creative Commons Attribution NonCommercial (CC BY-NC 4.0) license, which permits others to distribute, remix, adapt, build upon this work non-commercially, and license their derivative works on different terms, provided the original work is properly cited and the use is non-commercial. See: http://creativecommons.org/licen ses/by-nc/4.0/

Manuscript source: Unsolicited manuscript

Silvia Nardelli, Oliviero Riggio, Stefania Gioia, Marta Puzzono, Lorenzo Ridola, Department of Translational and Precision Medicine, "Sapienza" University of Rome, Rome 00185, Italy

Giuseppe Pelle, Department of Interventional Radiology, Santa Maria Goretti Hospital, Latina 04100, Italy

Corresponding author: Lorenzo Ridola, MD, PhD, Doctor, Department of Translational and Precision Medicine, "Sapienza" University of Rome, viale dell'Università 37, Rome 00185, Italy. lorenzo.ridola@uniroma1.it

Abstract

Spontaneous porto-systemic shunts (SPSS) are frequent in liver cirrhosis and their prevalence increases as liver function deteriorates, probably as a consequence of worsening portal hypertension, but without achieving an effective protection against cirrhosis' complications. Several types of SPSS have been described in the literature, each one associated with different clinical manifestations. In particular, recurrent or persistent hepatic encephalopathy is more frequent in patients with splenorenal shunt, while the presence of gastric varices and consequently the incidence of variceal bleeding is more common in gastrorenal shunt. In the advanced stage, the presence of large SPSS can lead to the so called "portosystemic shunt syndrome", characterized by a progressive deterioration of hepatic function, hepatic encephalopathy and, sometimes, portal vein thrombosis. The detection of SPSS in patients with liver cirrhosis is recommended in order to prevent or treat recurrent hepatic encephalopathy or variceal bleeding.

Key words: Porto-systemic shunts; Liver cirrhosis; Variceal bleeding; Hepatic encephalopathy; Portal vein thrombosis; Porto-systemic shunt syndrome

©The Author(s) 2020. Published by Baishideng Publishing Group Inc. All rights reserved.

Core tip: Liver cirrhosis is characterized by a progressive increase in portal hypertension and the consequent formation of porto-systemic shunts, that act as "release valves" to reduce the portal pressure, but also act as bypasses to normal liver flow. As the shunt becomes large enough, the complications appear including hepatic encephalopathy, variceal bleeding, portal vein thrombosis and the deterioration of liver function.

Citation: Nardelli S, Riggio O, Gioia S, Puzzono M, Pelle G, Ridola L. Spontaneous porto-



« WJG https://www.wjgnet.com

Received: February 15, 2020 Peer-review started: February 15, 2020

First decision: March 15, 2020 Revised: March 21, 2020 Accepted: March 27, 2020 Article in press: March 27, 2020 Published online: April 21, 2020

P-Reviewer: Balaban YH, Gatselis NK S-Editor: Wang YQ L-Editor: A E-Editor: Ma YJ



systemic shunts in liver cirrhosis: Clinical and therapeutical aspects. *World J Gastroenterol* 2020; 26(15): 1726-1732

URL: https://www.wjgnet.com/1007-9327/full/v26/i15/1726.htm **DOI**: https://dx.doi.org/10.3748/wjg.v26.i15.1726

INTRODUCTION

Portal hypertension is caused by an increase in resistance to portal outflow and by a growth in splanchnic blood flow^[1,2]. Regional alterations in vasoreactivity (vasodilation and vasoconstriction), sinusoidal remodeling and capillarization, angiogenesis, venous thrombosis and vascular distortion, all play a certain role in the pathophysiology of portal hypertension and expansion of the collateral circulation. Patients with liver cirrhosis frequently develop a vast variety of spontaneous portalsystemic shunts (SPSS) as a complication of long-standing portal hypertension^[3]. SPSS are communications between the portal vein and the systemic circulation than can open when portal pressure increases for the presence of liver cirrhosis^[4]. These SPSS act as "release valves" to reduce the portal pressure, but also act as bypasses to normal liver flow. Frequently, SPSS represent an insufficient compensatory mechanism, not allowing for an adequate reduction of portal pressure, but decreasing hepatic portal-venous perfusion^[3-5]. Numerous spontaneous portosystemic shunts have been described and named as shown in Table 1. SPSSs can be classified into leftsided and right-sided (central) shunts depending on their localization to the left or to the right of the spleno-porto-mesenteric confluence^[5]. The most frequent right-side shunt is paraumbilical shunt (Figure 1), while the most common left-sided shunts are gastrorenal shunt and splenorenal shunt. The gastrorenal shunt occurs in 80%-85% of cirrhotic patients with gastric varices and it is a communication between left gastric vein and left renal vein (Figure 2)^[6]. Less frequently, gastric varices could be sustained by a gastrorenal shunt. The splenorenal shunt consists in a direct communication between the splenic vein and the left renal vein (Figure 3) without passing through the submucosa of the gastrointestinal tract; in fact, it is not associated to gastric varices nor to bleeding risk. Gastric variceal bleeding is the most frequent complication of gastrorenal shunt^[5-7], while hepatic encephalopathy and portal vein thrombosis, are frequently associated to splenorenal shunt. Moreover, SPSSs could be classified in large or small size according to its maximum diameter, with a cut-off of 8 mm; this value was chosen since it was the smallest size of a symptomatic shunt embolized reported in the literature^[8,9]. A recent multicenter retrospective study^[8] shown that the prevalence of SPSS in patients with liver cirrhosis increases as liver function deteriorates. The search for SPSSs allows to identify patients with a higher risk of worse outcomes, that would benefit from a more intensive care^[8]. Until now, computed tomography (CT) scan represents the gold standard to detect SPSSs because it allows to trace the origin, course and outlet of the shunt with a reconstruction in 3D. Also, nuclear magnetic resonance imaging (MRI) can also provide the same information when interpreted by expert radiologists. The ultrasound examination, on the other hand, is not very specific and sensitive for the detection of SPSSs. For this reason, all cirrhotic patients should undergo at least once a year to CT or MRI scan for a better identification of the shunts.

SPSS AND HEPATIC ENCEPHALOPATHY

Hepatic encephalopathy (HE) is a neuropsychiatric syndrome that frequently occurs in patients with cirrhosis and refers to potentially reversible neurological alterarations related to an accumulation of toxins due to hepatocellular dysfunction and portosystemic shunting^[4,10-12]. According to the recent guidelines^[13], HE could be subdivided into: episodic, recurrent or persistent HE. While in some patients HE is related to a precipitating event, other patients have chronic HE, refractory to the conventional medical therapy, with a relatively mild hepatocellular disease that contrasts with the severity of the neurological impairment. In these patients the chronicity of HE may be sustained by presence of unrecognized spontaneous portosystemic shunts (SPSS)^[10-12], which are often large enough to divert a major proportion of the portal blood flow. The presence of the shunt increases the bioavailability of intestinal ammonia, increasing the risk of hepatic encephalopathy. Several clinical and pathophysiologic observations suggest the importance of portal-systemic shunts in

[®] WJG https://www.wjgnet.com

Table 1 Clinical features of the main spontaneous porto-systemic shunts						
SPSS type	Frequency	Clinical presentation (if any)	Laterality			
Gastrorenal shunt	80%-85% of patients with gastric varices	Gastric varices bleeding, less frequently hepatic encephalopathy or portal vein thrombosis if very large	Left			
Gastrocaval shunt	Less frequent than gastrorenal shunt	Gastric varices bleeding	Left			
Splenorenal shunt	14%-21% of patients with cirrhosis	Hepatic encephalopathy; Portal vein thrombosis	Left			
Mesorenal shunt	Uncommon	Hepatic encephalopathy	Central			
Paraumbilical shunt	6%-30% of patients with portal hypertension	Hepatic encephalopathy Portal vein thrombosis	Right			
Rectal varices	Rare	Lower gastro-intestinal bleeding	Right			
Esophageal varices	40%-80% of patients with cirrhosis	Hematemesis or melena	Right			

Table 1 Clinical features of	the main spontaneous	porto-systemic sh	iunts

SPSS: Spontaneous porto-systemic shunt.

the development of HE; in particular our group demonstrated the presence of SPSSs in 71% of cirrhotic patients with chronic HE, refractory to the standard medical treatment^[12]. In the retrospective cohort of Simón-Talero et al^[8] episodic HE was reported in 48% of patients with large SPSS, 34% of patients with small SPSS and 20% of patients without SPSS (P < 0.001). Recurrent or persistent HE was reported in 52% of patients with large SPSS, 44% of patients with small SPSS and 37% of patients without SPSS (P = 0.007). When patients were stratified by MELD score, SPSS were significantly associated to HE independently of liver function.

Another particular neurological alteration is the so called "cirrhosis-related Parkinsonism", characterized by extrapyramidal and cerebellar symptoms at precise neurological examination^[14]. Some patients develop a progressive hypokinetic-rigid syndrome with progressive ataxia, dystonia, choreoathetosis or spastic paraparesis with or without cognitive dysfunction. This chronic progressive form of HE is usually refractory to standard medical treatment and is frequently associated to the presence of SPSSs. Philips et al^[15] demonstrated that in five of seven patients with hepatic Parkinsonism, the embolization of the shunt significantly improved neurological symptoms. A large shunt may cause HE even in the absence of liver cirrhosis; this type of encephalopathy is classified as type B HE^[10-13].

SPSS AND ESOPHAGO-GASTRIC VARICES

The clinical importance of the shunts remains of great interest, as there is a discrepancy regarding the protective effect of SPSS from oesophageal variceal bleeding and the development of hepatic encephalopathy in cirrhotic patients^[16-18]. Many cirrhotic patients continue to maintain an elevated portal pressure and suffer from EGV hemorrhage even in the presence of a SPSS. Compared to esophageal varices, gastric varices are more often found in patients with gastrorenal shunt, as already described^[6,7]. With regards to the relation between SPSS and esophagogastric varices, the case-control study performed by Riggio et al^[12] found that patients with chronic HE and large SPSS had less esophageal varices and portal-hypertensive gastropathy than patients without SPSS, suggesting that SPSS could have a protective role on gastrointestinal bleeding. Nevertheless, in former studies[5,16,17], presence of SPSS was not associated with lower risk of bleeding as compared to controls. Berzigotti et al^[18] evaluated the relationship between SPSS detected by ultrasound and the presence of esophageal varices, concluding that the development of new SPSS was associated with a higher rate of varices formation and growth. In the study conducted by Simón-Talero et al^[8], SPSS were associated with more gastroesophageal varices and GI bleeding only in patients with SPSS but preserved liver function (MELD 6-9 or Child-Pugh A), who showed higher HVPG values and more clinical significant portal hypertension (CSPH). In addition, the presence of SPSS in patients with CSPH was associated to higher rate of complications compared to patients without SPSS with CSPH. Thus, the finding of SPSS in patients with good liver function probably identifies a subgroup of patients with more advanced portal hypertension, who are more likely to develop complications and might have a worse prognosis. The main limitation of the MELD score is the lack of information about portal hypertension's complications, thus a new score taking into account MELD and the presence of SPSSs

« WJG https://www.wjgnet.com

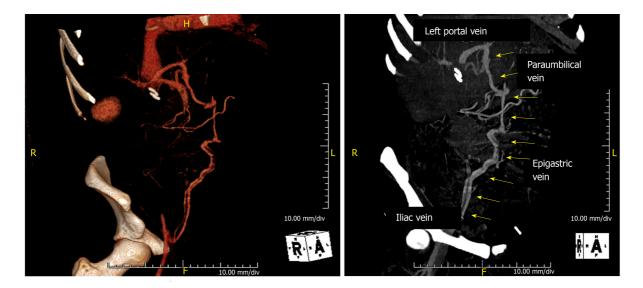

Figure 1 Paraumbilical shunt at computed tomography scan.

could have a better prognostic value compared to MELD alone.

SPSS AND PORTAL VEIN THROMBOSIS

With the progression of portal hypertension, SPSS grow and shunt more portal blood into the systemic circulation. Very "large" portosystemic shunts (with or without varices) can take over the splanchnic (splenic and mesenteric) outflow and compete with the liver (hepatic sinusoids) as the natural outflow of the portal vein; in other words, the liver disease, portal hypertension and portosystemic shunt become an enclosed vicious cycle^[19]. Once the cycle is complete, the portal vein becomes diminutive and flow within it becomes hepatofugal; the portal vein may even thrombose in the end-stage, resulting in the portosystemic shunt becoming the only outflow of the splanchnic (splenic and mesenteric) circulation. Portal vein diminution with or without thrombosis occurs with left-sided portosystemic shunts and not recannulated paraumbilical veins (right-sided or intrahepatic shunt). In splenic shunts (such as splenorenal and gastrorenal shunts), there is dilation of the splenic vein and diminution of the portal vein. Hypersplenism is also a feature of this syndrome composed of splenomegaly, thrombocytopenia, and in severe cases pancytopenia. As the shunting progresses, the liver atrophies, the portal vein thromboses, and both hepatic synthetic function and encephalopathy become debilitating and intractable^[20].

PORTOSYSTEMIC SHUNT SYNDROME

The term "portosystemic shunt syndrome" (PSS) was coined by Kumamoto *et al*^[21] to describe the gradual deterioration of hepatic function over five years in cirrhotic patients with SPSS. Subsequently, Saad *et al*^[20] elaborated on this term further by describing a complete syndrome with specific clinical manifestations. In the Saad classification, three stages were described. In the early stage (A), the patient is asymptomatic with well-preserved hepatic function and large SPSS. In th*e late stage* (B), the patient is symptomatic with recurrent/persistent HE and fairly-preserved hepatic function. The terminal/end stage (C) is characterized by hepatic failure and HE, ascites and jaundice. Thrombocytopenia is also frequently observed in patients with PSS.

PORTOSYSTEMIC SHUNTS OCCLUSION

The treatment of portosystemic shunt syndrome has become important and several interventional radiology procedures have become leading treatments for portal hypertension because of the extensive range of indications^[15]. The main indications are: bleeding from gastric varices sustained by a gastrorenal shunt; recurrent HE due to the presence of a SPSS. With balloon-occluded retrograde transvenous obliteration



s WJG https://www.wjgnet.com

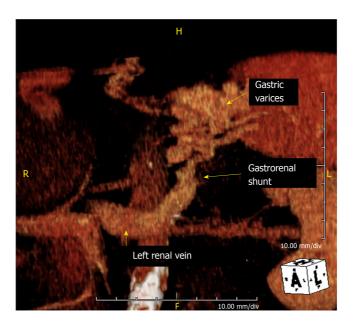

Figure 2 Gastrorenal shunt at computed tomography scan.

(BRTO), a balloon catheter (with a diameter similar to the shunt's size) is placed retrogradely in the gastrorenal shunt avoiding reflux into the inferior vena cava so that a sclerosant can be injected into the gastric varices for thrombus formation while the blood flow is cut off. Moreover, BRTO should be avoided when the contrast agent flows from the shunt into the portal vein under balloon-occluded retrograde venography, because there is a risk of portal thrombosis due to sclerosing agent migrated into the portal vein^[15]. BRTO has been shown to be very effective in treating gastric varices and refractory HE associated with SPSS with low rebleeding rates $(0\%-9\%)^{[22,23]}$.

Recently, new techniques such as plug assisted retrograde transvenous obliteration (PARTO) or coil assisted retrograde transvenous obliteration (CARTO) have been developed. In PARTO, a vascular plug is used as a substitute for the balloon and the procedure time is reduced^[24]. In CARTO, large-sized coils are used instead of the plug^[25].

Different studies demonstrated that shunt-related hepatic encephalopathy due to the increased shunt blood flow can be dramatically improved by closing the shunts^[15,26-29]. In some patients, with isolated oesophageal varices or type 1 gastrooesophageal varices (GOV1), Transjugular Intrahepatic Porto-Systemic Shunt (TIPS) should be used to decompress the portal venous system, and avoids variceal bleeding. However, in presence of type 2 gastro-oesophageal varices (GOV2) or Isolated gastric varices (IGV), TIPS could not be efficient to reduce the bleeding risk and in these patients additional embolization of the shunt should be considered. Regarding gastric variceal bleeding, Gimm *et al*^[28] demonstrated that BRTO provides better bleeding control, rebleeding-free survival and overall survival compared with transjugular intrahepatic porto-systemic shunt (TIPS).

SPSS AND LIVER TRANSPLANTATION

Spontaneous portosystemic shunts have been associated with worse clinical outcomes in the pre liver transplantation (LT) setting, but little is known about the potential impact of SPSSs in post LT patients^[30]. In a recent retrospective study^[31], after comparing 326 patients without, small or large SPSSs, no statistical difference was found for overall patient survival and graft survival.

CONCLUSION

In summary, all cirrhotic patients should be studied with radiological imaging in order to detect the presence of porto-systemic shunt. In several cases, patients with large SPSS had a more impaired liver function and more frequent complications of portal hypertension^[32] so these patients would probably benefit from a closer



[®] WJG https://www.wjgnet.com

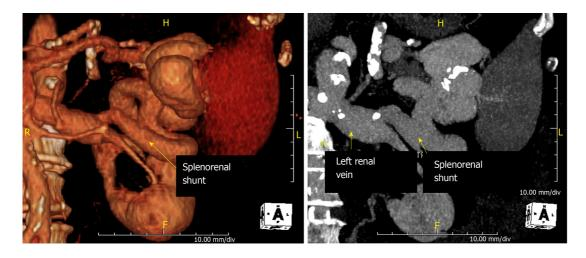

Figure 3 Splenorenal shunt at computed tomography scan.

surveillance and more intensive therapy. Moreover, the identification of SPSS became crucial in selected cases, in which the embolization of large SPSS may be associated with improved survival and liver function, as well as preventing the recurrence of HE or variceal bleeding.

REFERENCES

- Blei AT. Portal hypertension and its complications. Curr Opin Gastroenterol 2007; 23: 275-282 [PMID: 17414843 DOI: 10.1097/MOG.0b013e3280b0841f]
- 2 Fernandez M, Mejias M, Garcia-Pras E, Mendez R, Garcia-Pagan JC, Bosch J. Reversal of portal hypertension and hyperdynamic splanchnic circulation by combined vascular endothelial growth factor and platelet-derived growth factor blockade in rats. *Hepatology* 2007; 46: 1208-1217 [PMID: 17654489 DOI: 10.1002/hep.21785]
- 3 de Franchis R; Baveno VI Faculty. Expanding consensus in portal hypertension: Report of the Baveno VI Consensus Workshop: Stratifying risk and individualizing care for portal hypertension. *J Hepatol* 2015; 63: 743-752 [PMID: 26047908 DOI: 10.1016/j.jhep.2015.05.022]
- 4 Ohnishi K, Sato S, Saito M, Terabayashi H, Nakayama T, Saito M, Chin N, Iida S, Nomura F, Okuda K. Clinical and portal hemodynamic features in cirrhotic patients having a large spontaneous splenorenal and/or gastrorenal shunt. *Am J Gastroenterol* 1986; 81: 450-455 [PMID: 3518409]
- 5 Saad WE. Vascular anatomy and the morphologic and hemodynamic classifications of gastric varices and spontaneous portosystemic shunts relevant to the BRTO procedure. *Tech Vasc Interv Radiol* 2013; 16: 60-100 [PMID: 23830670 DOI: 10.1053/j.tvir.2013.02.002]
- 6 Al-Osaimi AM, Caldwell SH. Medical and endoscopic management of gastric varices. *Semin Intervent Radiol* 2011; 28: 273-282 [PMID: 22942544 DOI: 10.1055/s-0031-1284453]
- 7 Maruyama H, Okugawa H, Yoshizumi H, Kobayashi S, Yokosuka O. Hemodynamic features of gastrorenal shunt: a Doppler study in cirrhotic patients with gastric fundal varices. *Acad Radiol* 2008; 15: 1148-1154 [PMID: 18692756 DOI: 10.1016/j.acra.2008.03.008]
- Simón-Talero M, Roccarina D, Martínez J, Lampichler K, Baiges A, Low G, Llop E, Praktiknjo M, Maurer MH, Zipprich A, Triolo M, Vangrinsven G, Garcia-Martinez R, Dam A, Majumdar A, Picón C, Toth D, Darnell A, Abraldes JG, Lopez M, Kukuk G, Krag A, Bañares R, Laleman W, La Mura V, Ripoll C, Berzigotti A, Trebicka J, Calleja JL, Tandon P, Hernandez-Gea V, Reiberger T, Albillos A, Tsochatzis EA, Augustin S, Genescà J; Baveno VI-SPSS group from the Baveno Cooperation. Association Between Portosystemic Shunts and Increased Complications and Mortality in Patients With Cirrhosis. *Gastroenterology* 2018; 154: 1694-1705.e4 [PMID: 29360462 DOI: 10.1053/j.gastro.2018.01.028]
- 9 Sakurabayashi S, Sezai S, Yamamoto Y, Hirano M, Oka H. Embolization of portal-systemic shunts in cirrhotic patients with chronic recurrent hepatic encephalopathy. *Cardiovasc Intervent Radiol* 1997; 20: 120-124 [PMID: 9030502 DOI: 10.1007/s002709900118]
- 10 Nardelli S, Gioia S, Ridola L, Riggio O. Radiological Intervention for Shunt Related Encephalopathy. J Clin Exp Hepatol 2018; 8: 452-459 [PMID: 30564003 DOI: 10.1016/j.jceh.2018.04.008]
- 11 Shawcross DL, Olde Damink SW, Butterworth RF, Jalan R. Ammonia and hepatic encephalopathy: the more things change, the more they remain the same. *Metab Brain Dis* 2005; 20: 169-179 [PMID: 16167195 DOI: 10.1007/s11011-005-7205-0]
- 12 Riggio O, Efrati C, Catalano C, Pediconi F, Mecarelli O, Accornero N, Nicolao F, Angeloni S, Masini A, Ridola L, Attili AF, Merli M. High prevalence of spontaneous portal-systemic shunts in persistent hepatic encephalopathy: a case-control study. *Hepatology* 2005; 42: 1158-1165 [PMID: 16250033 DOI: 10.1002/hep.20905]
- 13 Vilstrup H, Amodio P, Bajaj J, Cordoba J, Ferenci P, Mullen KD, Weissenborn K, Wong P. Hepatic encephalopathy in chronic liver disease: 2014 Practice Guideline by the American Association for the Study of Liver Diseases and the European Association for the Study of the Liver. *Hepatology* 2014; 60: 715-735 [PMID: 25042402 DOI: 10.1002/hep.27210]
- 14 Tryc AB, Goldbecker A, Berding G, Rümke S, Afshar K, Shahrezaei GH, Pflugrad H, Barg-Hock H, Strassburg CP, Hecker H, Weissenborn K. Cirrhosis-related Parkinsonism: prevalence, mechanisms and response to treatments. *J Hepatol* 2013; 58: 698-705 [PMID: 23220368 DOI: 10.1016/j.jhep.2012.11.043]



- 15 Philips CA, Kumar L, Augustine P. Shunt occlusion for portosystemic shunt syndrome related refractory hepatic encephalopathy-A single-center experience in 21 patients from Kerala. Indian J Gastroenterol 2017; 36: 411-419 [PMID: 29124669 DOI: 10.1007/s12664-017-0787-8]
- 16 Lam KC, Juttner HU, Reynolds TB. Spontaneous portosystemic shunt: relationship to spontaneous encephalopathy and gastrointestinal hemorrhage. Dig Dis Sci 1981; 26: 346-352 [PMID: 6972295 DOI: 10.1007/bf01308377
- Aseni P, Beati C, Brambilla G, Bertini M, Belli L. Does large spontaneous portal systemic shunt in 17 cirrhosis protect from the risk of gastroesophageal bleeding? J Clin Gastroenterol 1986; 8: 235-238 [PMID: 3488341 DOI: 10.1097/00004836-198606000-00006]
- Berzigotti A, Merkel C, Magalotti D, Tiani C, Gaiani S, Sacerdoti D, Zoli M. New abdominal collaterals 18 at ultrasound: a clue of progression of portal hypertension. Dig Liver Dis 2008; 40: 62-67 [PMID: 17913603 DOI: 10.1016/j.dld.2007.08.011]
- 19 Saad WE, Lippert A, Saad NE, Caldwell S. Ectopic varices: anatomical classification, hemodynamic classification, and hemodynamic-based management. Tech Vasc Interv Radiol 2013; 16: 158-175 [PMID: 23830673 DOI: 10.1053/j.tvir.2013.02.004]
- Saad WE. Portosystemic shunt syndrome and endovascular management of hepatic encephalopathy. 20 Semin Intervent Radiol 2014; 31: 262-265 [PMID: 25177088 DOI: 10.1055/s-0034-1382795
- 21 Kumamoto M, Toyonaga A, Inoue H, Miyakoda K, Morita Y, Emori K, Sakamoto Y, Oho K, Sata M. Long-term results of balloon-occluded retrograde transvenous obliteration for gastric fundal varices: hepatic deterioration links to portosystemic shunt syndrome. J Gastroenterol Hepatol 2010; 25: 1129-1135 [PMID: 20594229 DOI: 10.1111/j.1440-1746.2010.06262.x]
- Kanagawa H, Mima S, Kouyama H, Gotoh K, Uchida T, Okuda K. Treatment of gastric fundal varices by 22 balloon-occluded retrograde transvenous obliteration. J Gastroenterol Hepatol 1996; 11: 51-58 [PMID: 672742 DOI: 10.1111/j.1440-1746.1996.tb00010.x]
- Hirota S, Matsumoto S, Tomita M, Sako M, Kono M. Retrograde transvenous obliteration of gastric 23 varices. Radiology 1999; 211: 349-356 [PMID: 10228513 DOI: 10.1148/radiology.211.2.r99ma25349]
- 24 Gwon DI, Kim YH, Ko GY, Kim JW, Ko HK, Kim JH, Shin JH, Yoon HK, Sung KB. Vascular Plug-Assisted Retrograde Transvenous Obliteration for the Treatment of Gastric Varices and Hepatic Encephalopathy: A Prospective Multicenter Study. J Vasc Interv Radiol 2015; 26: 1589-1595 [PMID: 26316136 DOI: 10.1016/j.jvir.2015.07.011]
- Lee EW, Saab S, Gomes AS, Busuttil R, McWilliams J, Durazo F, Han SH, Goldstein L, Tafti BA, 25 Moriarty J, Loh CT, Kee ST. Coil-Assisted Retrograde Transvenous Obliteration (CARTO) for the Treatment of Portal Hypertensive Variceal Bleeding: Preliminary Results. Clin Transl Gastroenterol 2014; 5: e61 [PMID: 25273155 DOI: 10.1038/ctg.2014.12]
- Laleman W, Simon-Talero M, Maleux G, Perez M, Ameloot K, Soriano G, Villalba J, Garcia-Pagan JC, 26 Barrufet M, Jalan R, Brookes J, Thalassinos E, Burroughs AK, Cordoba J, Nevens F; EASL-CLIF-Consortium. Embolization of large spontaneous portosystemic shunts for refractory hepatic encephalopathy: a multicenter survey on safety and efficacy. Hepatology 2013; 57: 2448-2457 [PMID: 3401201 DOI: 10.1002/hep.26314]
- Mukund A, Rajesh S, Arora A, Patidar Y, Jain D, Sarin SK. Efficacy of balloon-occluded retrograde 27 transvenous obliteration of large spontaneous lienorenal shunt in patients with severe recurrent hepatic encephalopathy with foam sclerotherapy: initial experience. J Vasc Interv Radiol 2012; 23: 1200-1206 [PMID: 22832139 DOI: 10.1016/j.jvir.2012.05.046]
- Gimm G, Chang Y, Kim HC, Shin A, Cho EJ, Lee JH, Yu SJ, Yoon JH, Kim YJ. Balloon-Occluded 28 Retrograde Transvenous Obliteration versus Transjugular Intrahepatic Portosystemic Shunt for the Management of Gastric Variceal Bleeding. Gut Liver 2018; 12: 704-713 [PMID: 29938456 DOI: 10.5009/gnl17515]
- An J, Kim KW, Han S, Lee J, Lim YS. Improvement in survival associated with embolisation of 29 spontaneous portosystemic shunt in patients with recurrent hepatic encephalopathy. Aliment Pharmacol Ther 2014: 39: 1418-1426 [PMID: 24754260 DOI: 10.1111/apt.127
- Saks K, Jensen KK, McLouth J, Hum J, Ahn J, Zaman A, Chang MF, Fung A, Schlansky B. Influence of 30 spontaneous splenorenal shunts on clinical outcomes in decompensated cirrhosis and after liver transplantation. Hepatol Commun 2018; 2: 437-444 [PMID: 29619421 DOI: 10.1002/hep4.1157
- Rodriguez EA, Perez R, Zhang N, Lim ES, Miller C, Schwartz MA, McGirr AJ, Srinivasan A, Hewitt W, 31 Silva AC, Rakela J, Vargas HE. Clinical Outcomes of Portosystemic Shunts on the Short-Term Outcome of Liver Transplantation. Liver Transpl 2019 [PMID: 31872966 DOI: 10.1002/lt.25710]
- Praktiknjo M, Simón-Talero M, Römer J, Roccarina D, Martínez J, Lampichler K, Baiges A, Low G, 32 Llop E, Maurer MH, Zipprich A, Triolo M, Maleux G, Fialla AD, Dam C, Vidal-González J, Majumdar A, Picón C, Toth D, Darnell A, Abraldes JG, López M, Jansen C, Chang J, Schierwagen R, Uschner F, Kukuk G, Meyer C, Thomas D, Wolter K, Strassburg CP, Laleman W, La Mura V, Ripoll C, Berzigotti A, Calleja JL, Tandon P, Hernandez-Gea V, Reiberger T, Albillos A, Tsochatzis EA, Krag A, Genescà J, Trebicka J; Baveno VI-SPSS group of the Baveno Cooperation. Total area of spontaneous portosystemic shunts independently predicts hepatic encephalopathy and mortality in liver cirrhosis. J Hepatol 2020 [PMID: 31954206 DOI: 10.1016/j.jhep.2019.12.021]

WJG | https://www.wjgnet.com



Published By Baishideng Publishing Group Inc 7041 Koll Center Parkway, Suite 160, Pleasanton, CA 94566, USA Telephone: +1-925-3991568 E-mail: bpgoffice@wjgnet.com Help Desk:http://www.f6publishing.com/helpdesk http://www.wjgnet.com



© 2020 Baishideng Publishing Group Inc. All rights reserved.