



Contents lists available at ScienceDirect

# International Journal of Surgery Case Reports

journal homepage: [www.casereports.com](http://www.casereports.com)



## Symptomatic annular pancreas in adult: Report of two different presentations and treatments and review of the literature

**Q1** Fabio Rondelli <sup>a,b</sup>, Walter Bugiantella <sup>a,c,\*</sup>, Paolo Stella <sup>a</sup>, Marcello Boni <sup>a</sup>, Enrico Mariani <sup>a</sup>, Federico Crusco <sup>d</sup>, Alessandro Sanguinetti <sup>e</sup>, Andrea Polistena <sup>e</sup>, Nicola Avenia <sup>e</sup>

**Q2** <sup>a</sup> General Surgery, "San Giovanni Battista Hospital", AUSL Umbria 2, Via M. Arcamone, 06034 Foligno, Perugia, Italy

<sup>b</sup> University of Perugia, Department of Surgical and Biomedical Sciences, Via G. Dottori, 06100 Perugia, Italy

**Q3** <sup>c</sup> University of Perugia, Ph.D. School of Biotechnologies, Italy

<sup>d</sup> Radiology, "San Giovanni Battista Hospital", AUSL Umbria 2, Via M. Arcamone, 06034 Foligno, Perugia, Italy

**Q4** <sup>e</sup> General and Specialized Surgery, "Santa Maria" Hospital, Via T. Di Joannuccio, 05100 Terni, Italy

### ARTICLE INFO

*Article history:*  
Available online xxx

*Keywords:*  
Annular pancreas  
Duodenal obstruction  
Pancreatitis  
Pancreatic surgery

### ABSTRACT

Annular pancreas (AP) in adults is a rare embryologic abnormality detected after development of complications or as incidental finding. Diagnosis and treatment strategies for symptomatic adult AP remain controversial.

We describe two different presentation of AP: a woman with a specific upper abdominal pain treated with medical therapy and a man with upper gastroenteric obstructive symptoms which underwent surgical duodeno-jejunal by-pass. English language literature about annular pancreas etiology, diagnosis and treatment was reviewed.

No specific guidelines and protocols exist about management of AP, therefore, treatment and operative approaches must be individualized. In consideration of the possible post-operative complications, surgical treatment should be reserved in case of failure of conservative medical therapies.

© 2016 Published by Elsevier Ltd. on behalf of IJS Publishing Group Ltd. This is an open access article under the CC BY-NC-ND license (<http://creativecommons.org/licenses/by-nc-nd/4.0/>).

### 1. Introduction

**Q5** Annular pancreas (AP) is a rare congenital anomaly formed by a thin band of normal pancreatic tissue that completely or partially encircles the second portion of the duodenum and results in various degrees of obstruction [1–5]. Most cases are diagnosed early in life in patients presenting symptoms of gastric outlet obstruction [3]. In a few cases the condition may be found in adults where the symptoms are directly related to the degree of duodenal obstruction [1]. In some cases, the obstruction is not significant until inflammation of the annulus narrows the duodenum, in other cases the diagnosis is incidentally made when the patient is evaluated for symptoms of pancreatitis or peptic ulcer disease [6]. Usual symptoms in adults are abdominal pain in 70%,

nausea and vomiting in 60%, and hematemesis in 10% of patients [6]. Up to 40% of cases requires surgery: duodeno-duodenostomy or duodeno-jejunosotomy is performed to bypass the obstructed duodenal segment. Division of the pancreatic ring is not recommended due to high post-operative incidence of complications that include fistula formation, pancreatitis or duodenal stenosis secondary to local fibrosis. Pancreatico-duodenectomy has been recommended only when an AP is associated with pancreaticolithiasis complicated by chronic pancreatitis [7].

The imaging techniques used to AP are computed tomography (CT), endoscopic retrograde cholangiopancreatography (ERCP), and magnetic resonance cholangiopancreatography (MRCP) [8,9].

We reported two remarkable cases of symptomatic AP in adults (among the 20 cases, both symptomatic and asymptomatic, reported in our department between 2007 and 2014) and we reviewed the literature.

### 2. Materials and methods

From 2007 to 2014, 20 cases of AP were diagnosed in adults at the General Surgery Department of "San Giovanni Battista Hospital" in Foligno (Italy). Thirteen of them were asymptomatic and thus represented an incidental diagnosis, 5 were symptomatic: 3 duodenal obstructions and 2 acute pancreatitis. Herein two remarkable cases of symptomatic AP are reported.

*Abbreviations:* AP, annular pancreas; CT, computed tomography; ERCP, endoscopic retrograde cholangiopancreatography; MRCP, magnetic resonance cholangiopancreatography; EUS, endoscopic ultrasonography.

\* Corresponding author at: General Surgery, "San Giovanni Battista Hospital", AUSL Umbria 2, Via M. Arcamone, 06034 Foligno, Perugia, Italy.

*E-mail addresses:* [rondellif@hotmail.com](mailto:rondellif@hotmail.com) (F. Rondelli), [walterbugiantella@alice.it](mailto:walterbugiantella@alice.it) (W. Bugiantella), [paolo.stella@uslumbria2.it](mailto:paolo.stella@uslumbria2.it) (P. Stella), [bonimarc@tiscali.it](mailto:bonimarc@tiscali.it) (M. Boni), [enrico.mariani@yahoo.it](mailto:enrico.mariani@yahoo.it) (E. Mariani), [fcrusco@gmail.com](mailto:fcrusco@gmail.com) (F. Crusco), [alessandrosanguinetti@gmail.com](mailto:alessandrosanguinetti@gmail.com) (A. Sanguinetti), [apolis74@yahoo.it](mailto:apolis74@yahoo.it) (A. Polistena), [nicolaavenia@libero.it](mailto:nicolaavenia@libero.it) (N. Avenia).

<http://dx.doi.org/10.1016/j.ijscr.2016.02.001>

2210-2612/© 2016 Published by Elsevier Ltd. on behalf of IJS Publishing Group Ltd. This is an open access article under the CC BY-NC-ND license (<http://creativecommons.org/licenses/by-nc-nd/4.0/>).

Please cite this article in press as: F. Rondelli, et al., Symptomatic annular pancreas in adult: Report of two different presentations and treatments and review of the literature, Int J Surg Case Rep (2016), <http://dx.doi.org/10.1016/j.ijscr.2016.02.001>

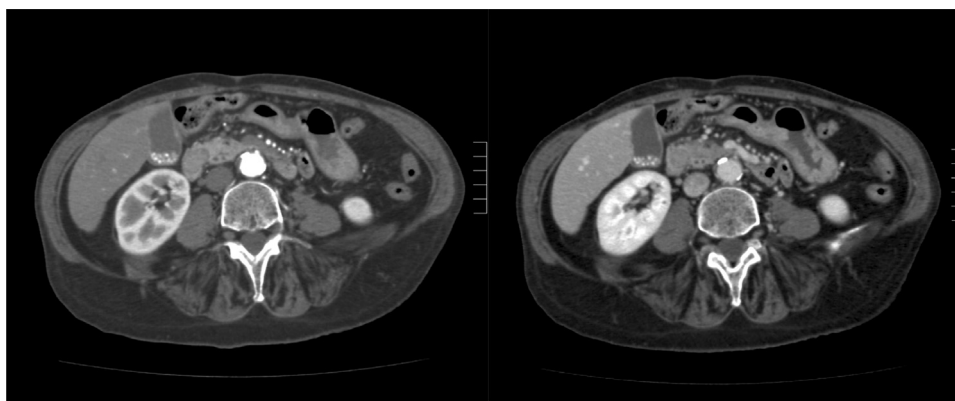

Fig. 1. Contrast enhanced CT shows annular pancreatic tissue surrounding the II duodenal portion without obstructive findings.

### 3. Results

A 53 year-old man went into ER for increasing epigastric abdominal pain and repeated vomiting during 5 h, without fever, bowel transit alteration and hematemesis. Upon the first clinical evaluation she was awake, clear headed and suffering; arterial blood pressure was 150/90 mmHg, heart rate 78 bpm rhythmic, blood O<sub>2</sub> saturation 100% in normal air. The abdomen was plain, painful at both superficial and deep palpation in the upper tract with positive Blumberg sign and peritoneal defense reaction, moderate enterocolic hypertympanism, and poor peristalsis. Thorax and heart examinations were negative, declive edemas were absent. A nasogastric tube was placed without significant stagnation. After 2 h the symptoms worsened. Abdominal ultrasonography showed distended gallbladder without stones, not dilated intra- and extra-biliary ducts, no free fluid, no relevant findings about liver, spleen, kidneys, bladder; the pancreas was not explorable. Abdominal plain radiography showed faecal stasis in the colon without pneumoperitoneum and significant hydro-air levels. Chest radiography and electrocardiogram were normal. Blood examination showed 19,100 white cells, 86.6% neutrophils, hepatic, pancreatic and renal functionality and electrolytes were normal. He was admitted in general surgery where she underwent fluid therapy, empiric antibiotic therapy and fasting. After 24 h he underwent abdominal contrast enhanced CT which showed solid pancreatic tissue surrounding the second portion of the duodenum, without obstructive findings (Fig. 1). Symptomatology progressively decreased during the following days. Five days later the bowel transit contrast radiography showed a regular passage of the contrast medium into the first digestive tract without stenosis and hydro-air levels. Upper endoscopy revealed chronic gastritis, duodenal bulbar deformation with a pseudo-diverticular sac (resulting from an old ulcer). Domperidone 20 mg was administered before the meal with benefit. The patient was discharged after 20 days in good conditions and without digestive symptoms.

A 71 year old man went into ER because of non specific abdominal pain and vomiting. Upon the first clinical evaluation he was awake, clear headed and suffering; arterial blood pressure was 135/85 mmHg, heart rate 65 bpm rhythmic, blood O<sub>2</sub> saturation 98% in normal air. The abdomen was globous, painful at deep palpation in the upper and middle tract with negative Blumberg sign, slightly positive Murphy sign, enterocolic hypertympanism, and valid peristalsis. Thorax and heart examinations were negative, declive edemas were absent. Blood examination, abdominal ultrasonography, chest radiography and electrocardiogram were normal. Abdominal plain radiography showed gastrectasia and faecal stasis in the colon without pneumoperitoneum and significant hydro-air levels. He was admitted in general surgery where he

underwent contrast enhanced CT which showed sub-stenasant complete annular pancreatic solid tissue surrounding the inferior curve of the duoenal “C”, with edemic thickening of the mucosa, stasis of ingesta (like phytobezoars) in the second duodenal portion and dilatation of the first duodenal portion and of the stomach (Fig. 2). Upper endoscopy confirmed the stenosis of the second and third portion of the duodenum not passed by the conventional endoscope. Therefore, the patient underwent gastro-jejunal anastomosis, according to Roux technique, because of the impossibility to perform the duodeno-jejunal by-pass due to the extension of the stenosis. Post-operative course was uneventful and he was discharged on the 10th post-operative day in good condition and without digestive symptoms.

### 4. Discussion

AP is a rare congenital anomaly affecting approximately 1 in 20,000 newborns [10,11]. Tiedemann first reported this congenital anomaly in 1818 and it was named “annular pancreas” by Ecker in 1862 [1]. It is due to an embryologic migration fault and has been associated with other congenital anomalies, including Down’s syndrome, tracheoesophageal fistula, intestinal atresia, pancreas divisum and pancreaticobiliary malrotation [12]. The reported incidence in adults varies from 0.005 to 0.015% [13]. AP affects both sexes equally; however a recent review has found that symptomatic adult AP is mainly concentrated in males (71 males versus 42 females) [7].

The clinical presentation in most patients occurs between ages 20 and 60, with a particular concentration in the 30–50 year old-age range. In adult patients with AP common symptoms include cramping epigastric pain, post-prandial fullness and relief with vomiting. Associated conditions include peptic ulcer diseases, acute pancreatitis, pancreatic head carcinoma, biliary obstruction with jaundice and gastric outlet obstruction [2,7,13,14]. Pancreatitis as the initial disease expression is more commonly reported among adult patients than in children [15].

Useful diagnostic modalities for the diagnosis of AP include ultrasonography or plain abdominal radiographs, which usually show the classic “double bubble” sign when a duodenal obstruction is present. Surgical management is usually required to relieve the obstruction when the diagnosis of AP is confirmed operatively. Although surgery has been considered the “gold standard” for the diagnosis of annular pancreas [13–16], non operative modalities (CT scanning, MRI, MRCP, ERCP and EUS) may all suggest the presence of pancreatic tissue encircling the duodenum [17]. MRI and CT scanning have the advantage of being non invasive, although the correct diagnosis may be overlooked by both scan techniques if

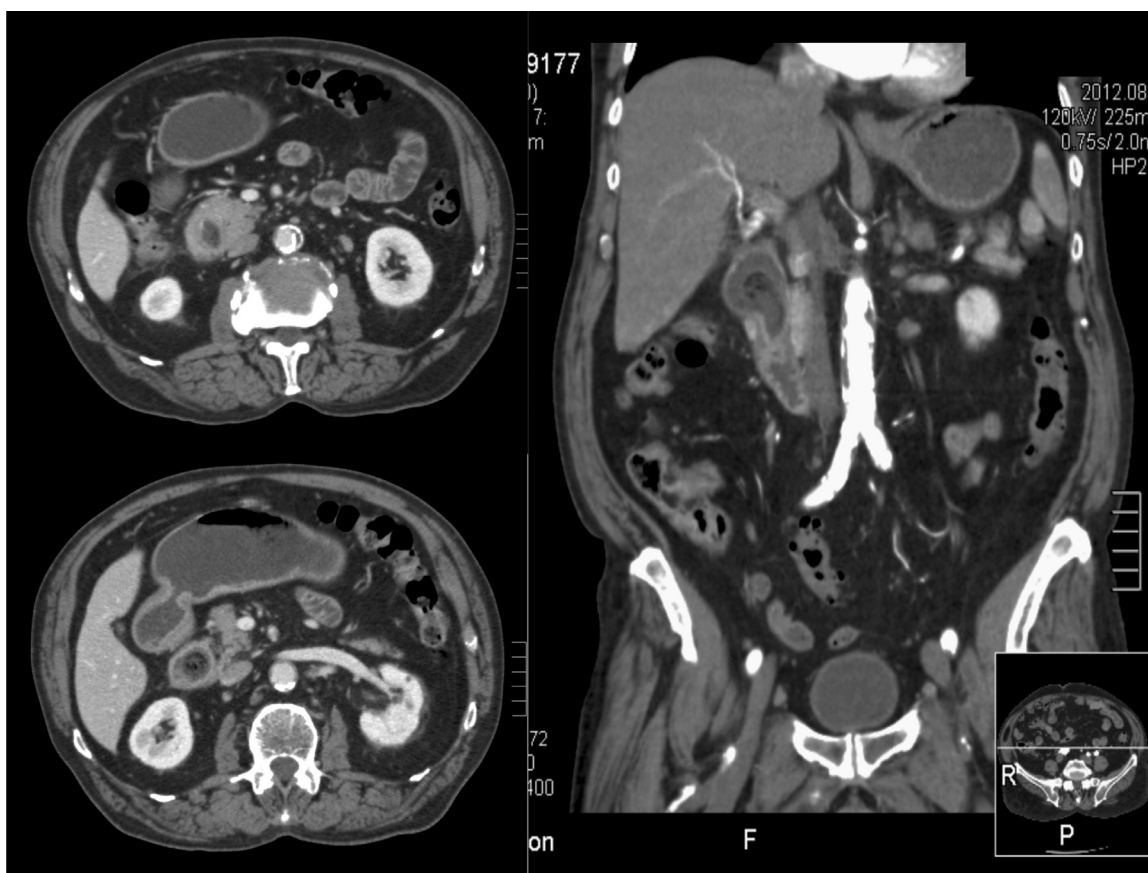

Fig. 2. Contrast enhanced CT shows annular pancreatic tissue surrounding the II and proximal III portion of the duodenum with obstructive findings.

the pancreatic tissue is present as a thin band incorporated in the duodenal wall [18].

When the AP is symptomatic and associated with an effective duodenal obstruction, the treatment of choice is the surgical procedure. The preferred treatment is a by-pass operation such as gastro-jejunostomy or duodeno-jejunostomy [19]. Resection of the annular pancreatic tissue may be also performed, on the other hand, has been associated with several complications including pancreatitis, pancreatic fistula formation, and incomplete relief of obstruction, as well as a lower rate of permanent cure [20].

## 5. Conclusion

Although the incidence of AP in adults is very low, its presence may be suspected in case of epigastric pain with unusual presentation. Advancements in imaging modalities allow to diagnose AP without the necessity of surgical exploration. No specific guidelines and protocols exist about management of AP, therefore, treatment and operative approaches must be individualized. In consideration of the possible post-operative complications, surgical treatment should be reserved in case of failure of conservative medical therapies.

## Conflict of interest

All the authors declare that they have no conflict of interests.

## Funding

All Authors have no source of funding.

## Ethical approval

Not necessary.

## Author contribution

Fabio Rondelli: Participated substantially in conception, design, and execution of the study and in the analysis and interpretation of data; also participated substantially in the drafting of the manuscript.

Walter Bugiantella: Participated substantially in conception, design, and execution of the study and in the analysis and interpretation of data; also participated substantially in the editing of the manuscript.

Paolo Stella: Participated substantially in execution of the study and in the analysis and interpretation of data.

Marcello Boni: Participated substantially in execution of the study and in the analysis and interpretation of data.

Enrico Mariani: Participated substantially in execution of the study and in the analysis and interpretation of data.

Federico Crusco: Participated substantially in conception, design, and execution of the study and in the analysis and interpretation of data.

Andrea Polistena: Participated substantially in the analysis and interpretation of data.

Alessandro Sanguinetti: Participated substantially in the analysis and interpretation of data.

Nicola Avenia: Participated substantially in conception of the study and in the editing of the manuscript.

## References

- [1] P.D. Kiernan, S.G. ReMine, P.C. Kiernan, et al., Annular pancreas, *Arch. Surg.* 115 (1980) 46–50.
- [2] W. Lloyd-Jones, J.C. Mountain, K.W. Warren, Annular pancreas in the adult, *Ann. Surg.* 176 (1972) 163–170.
- [3] B.M. Newman, E. Lebenthal, in: B.L.W. Go, J.D. Gardner, F.P. Brooks, et al. (Eds.), *Congenital Abnormalities of the Exocrine Pancreas*, Raven Press, New York, 1986, pp. 773–782.
- [4] K. Suda, Immunohistochemical and gross dissection studies of annular pancreas, *Acta Pathol. Jpn.* 4 (1990) 505–508.
- [5] J.M. McLean, Embryology of the pancreas, in: H. Sarles, H.T. Howat (Eds.), *The Exocrine Pancreas*, WB Saunders, Philadelphia, 1979, pp. 3–14.
- [6] E.N. Faerber, A.C. Friedman, M.A. Dabiezis, Annular pancreas, in: A.C. Friedman, A.H. Dachman (Eds.), *Radiology of the Liver, Biliary Tract, Pancreas*, Mosby-Year Book, St. Louis, MO, 1994, pp. 745–748.
- [7] Y.C. Chen, C.N. Yeh, J.H. Tseng, Symptomatic adult annular pancreas, *J. Clin. Gastroenterol.* 36 (2003) 446–450.
- [8] K. Dharmasathaphorn, M. Burrell, J. Dobbins, Diagnosis of annular pancreas with endoscopic retrograde cholangiopancreatography, *Gastroenterology* 77 (1979) 1109–1114.
- [9] R.D. Reinhart, J.J. Brown, R.P. Foglia, et al., MR imaging of annular pancreas, *Abdom. Imaging* 19 (1994) 301–303.
- [10] G. Paraskevas, B. Papaziogas, C. Lazaridis, P. Gigis, T. Papaziogas, Annular pancreas in adult: embryological development, morphology and clinical significance, *Surg. Radiol. Anat.* 23 (2001) 437–442.
- [11] J. Jarry, T. Wagner, A. Rault, A. Sa Cunha, D. Collet, Annular pancreas: a rare cause of acute pancreatitis, *JOP* 12 (March (2)) (2011) 155–157.
- [12] G. Mavridis, M. Soutis, D. Sakellaris, D. Keramidis, Annular pancreas, *Acta Chir Hellen* 67 (1995) 597–600.
- [13] V. Maker, J. Gerzenshtein, T. Lerner, Annular pancreas in the adult: two case reports and review of more than century of literature, *Am. Surg.* 69 (2003) 404–410.
- [14] M.C. Beachley, C.A. Lankau, Symptomatic adult annular pancreas, *Am. J. Dig. Dis.* 18 (1973) 513–516.
- [15] D. Beduya, I. Nir, G. Parasher, A 50-year-old man with post-pandrial epigastric pain, *Dig. Dis. Sci.* 59 (2014) 2653–2655.
- [16] D. Etienne, A. John, C.O. Menias, R. Ward, et al., Annular pancreas: a review of its molecular embryology, genetic basis and clinical considerations, *Ann. Anat.* 194 (2012) 422–428.
- [17] J.Y. Choi, M.J. Kim, J.H. Kim, J.S. Lim, et al., Annular pancreas: emphasis on magnetic resonance cholangiopancreatography findings, *J. Comput. Assisted Tomogr.* 28 (2004) 528–532.
- [18] K. Sandrasegaran, A. Patel, E.L. Fogel, N.J. Zyromski, H.A. Pitt, Annular pancreas in adults, *Am. J. Roentgenol.* 193 (2009) 455–460.
- [19] J.E. McGuigan, M.E. Ament, Anatomy and developmental anomalies, in: M.H. Sleisenger, J.S. Fordtran (Eds.), *Gastrointestinal Disease*, WB Saunders, Philadelphia, 1993, pp. 459–477.
- [20] S. Urayama, R. Kozarek, T. Ball, J. Brandabur, L. Traverso, J. Ryan, D. Wechter, *Am. J. Gastroenterol.* 90 (6) (1995) 995–999.

## Open Access

This article is published Open Access at [sciedirect.com](http://sciedirect.com). It is distributed under the [IJSCR Supplemental terms and conditions](#), which permits unrestricted non commercial use, distribution, and reproduction in any medium, provided the original authors and source are credited.