Secretive and proliferative tumor profile helps to select the best imaging technique to identify postoperative persistent or relapsing medullary thyroid cancer

A Faggiano, F Grimaldi¹, L Pezzullo², M G Chiofalo², C Caracò³, N Mozzillo², G Angeletti⁴, F Santeusanio⁴, G Lombardi, A Colao, N Avenia⁵ and P Ferolla⁴

Department of Molecular and Clinical Endocrinology and Oncology, 'Federico II' University of Naples, Via Sergio Pansini 5, 80131 Naples, Italy

¹Department of Endocrinology, 'S. Maria della Misericordia' Hospital, Udine, Italy

²Department of Surgery, National Cancer Institute, 'Fondazione G. Pascale', Naples, Italy

³Department of Nuclear Medicine, National Cancer Institute, 'Fondazione G. Pascale', Naples, Italy

⁴Department of Internal Medicine and Endocrine Sciences, University of Perugia, Perugia, Italy

⁵Department of Endocrine Surgery, University of Perugia, Perugia, Italy

(Correspondence should be addressed to A Faggiano; Email: afaggian@unina.it)

Abstract

In patients with postoperative persistent medullary thyroid cancer (MTC), the tumor detection rate is generally low for most of the imaging techniques now available. The aim of this study was to investigate if the clinico-biological profile of the tumor may indicate which imaging technique to perform in order to identify postoperative persistent or relapsing MTC foci. Thirty-five consecutive MTC patients with detectable and progressively increasing postoperative serum concentrations of calcitonin were enrolled in the study. The detection rates of 18F-deoxy-p-glucose (FDG)-positron emission tomography (PET), somatostatin receptor scintigraphy (SRS), and 1311-metaiodobenzylguanidine scintigraphy (MIBG) were compared in relation with calcitonin and carcinoembryonic antigen serum concentrations, Ki-67 score and results of conventional imaging techniques (CIT). FDG-PET positivity was significantly associated with calcitonin serum concentrations >400 pg/ml and Ki-67 score >2.0% (P<0.05), while SRS positivity was associated with calcitonin serum concentrations > 800 pg/ml (P < 0.05). SRS positivity significantly correlated with tumor appearance at CIT (P < 0.01), while FDG-PET was positive in nine CIT-negative patients. The secretive and proliferative tumor profile may guide the choice of the imaging technique to use in the follow-up of patients with MTC. A Ki-67 score >2.0% suggests to perform a FDG-PET in addition to conventional imaging. Calcitonin secretion predicts both FDG-PET and SRS uptake but SRS positivity is generally found only in patients with well defined MTC lesions that are also detectable at the conventional imaging examination. MIBG outcome is not predicted by any clinico-biological factors here investigated.

Endocrine-Related Cancer (2009) 16 225-231

Introduction

Medullary thyroid cancer (MTC) is a calcitoninsecreting neuroendocrine tumor arising from C cells. It represents 5–10% of all thyroid cancers. Surgery is the only curative treatment for patients with localized disease, but the cure rates account only 20–30% of the cases whenever lymph-node metastases are present (Saad *et al.* 1984, Leboulleux *et al.* 2004). In patients with post-surgical persistent calcitonin levels, the detection of tumor foci is often not achieved with conventional imaging techniques (CIT). These include: neck ultrasonography, neck mediastinum, and liver computed tomography (CT), magnetic resonance (MR), and bone scintigraphy (Shulkin & Shapiro 1990, Kebebew *et al.* 2000, Leboulleux *et al.* 2004). Different radioisotopic techniques have been also tested in order to increase the detection rate. Some of these seem more

sensitive and specific in the detection of MTC metastases while their diagnostic performance appears much lower in the detection of tumor remnant or recurrences after surgery. 131I-metaiodobenzylguanidine scintigraphy (MIBG) has been reported and able to detect tumor lesions in approximately one in every three patients with residual or recurrent disease after surgery, while 99mTcdimercaptosuccinic acid and somatostatin receptor scintigraphy (SRS) tumor detection rate ranged between 35-70% and 20-64% respectively (Udelsman et al. 1989, Hoefnagel et al. 1991, Celentano et al. 1995, Anthony et al. 1996, Baudin et al. 1996, Adams et al. 1998a, Berna et al. 1998, Arslan et al. 2001). Postoperative unsuppressed calcitonin and carcinoembryonic antigen (CEA) concentrations may persist elevated during 2-3 months after surgery due to their long halflife in the blood, while progressively increasing calcitonin and CEA concentrations after this time represent a sensitive marker of MTC persistence (Leboulleux et al. 2004). Postoperative calcitonin concentrations \leq 500 pg/ml, generally indicate a small residual disease in the neck or mediastinal lymph nodes, not easily detectable by both conventional imaging and SRS. 18F-deoxy-D-glucose (FDG)-positron emission tomography (PET) seems more sensitive than CIT and radioisotopic procedures in detecting MTC metastases (Musholt et al. 1997, Szakall et al. 2002, de Groot et al. 2004). This gain in diagnostic performance appears more evident in patients with large metastatic spread and biologically aggressive disease (Mucha et al. 2006), although the role of FDG-PET in the clinical management of MTC remain controversial.

The aim of this study is to investigate how the clinicobiological profile of the tumor may influence the sensitivity of FDG–PET, SRS, and MIBG in patients with postoperative persistent or relapsing MTC.

Patients and methods

Patients

Thirty-five consecutive MTC patients (17 males and 18 females, 32–82 years) were enrolled in this retrospective multicenter study after their informed consent had been obtained. A total thyroidectomy with central compartment lymphadenectomy was performed in all cases but two undergone prophylactic thyroidectomy only for MEN type 2A, according to the International Guidelines (Brandi *et al.* 2001). An additional unilateral or bilateral neck dissection was required to be performed in 16 cases. A diagnosis of MTC was histologically proved on surgical samples in all cases. At immunohistochemistry, all cases were positive for anti-calcitonin and negative

for anti-thyroglobulin antibodies. Calcitonin and CEA serum concentrations were measured every 3 months during the postoperative follow-up. In all patients, calcitonin serum concentrations were not undetectable after surgery and progressively increased during the follow-up. To search for the site of tumor recurrence, CIT, MIBG, SRS, and FDG-PET were performed 6-24 months after surgery. Twenty-four of the 35 MTC patients were positive at one or more imaging techniques: MTC foci were histologically demonstrated on neck lymph node lesions in 15 and on thyroid tissue residue in one of them while in the remaining 8 out of the 24 patients, the positively imaged lesions in lymph node, liver, lung, and bone were confirmed to be MTC foci by the clinical and radiological follow-up. In 11 out of the 35 MTC patients, tumor foci remained unidentified in spite of the biological activity of the disease. These 11 patients are now under investigation with recently developed nuclear medicine procedures, including 68Ga-DOTATOC-PET and 18F-DOPA-PET.

Methods

FDG-PET was performed by injecting 222-370 MBq of FDG in fasting patients. After an uptake period of 60-90 min, each patient underwent a total body scan with an acquisition time of 4 min per bed position (from the chin to the pelvis). SRS was performed by intravenously injecting 120-200 MBq of 111Indium-DTPA-Phe1-octreotide. As recommended, anterior and posterior spot views of whole body were acquired at 4, 24, and 48 h when needed (Kwekkeboom & Krenning 1996). MIBG was performed by intravenously injecting 130-185 MBq of 123I-MIBG, after pre-treatment with Lugol solution. Anterior and posterior views were acquired at 10 min, 22, and 48 h post-injection (Kaltsas et al. 2001). CIT included neck ultrasonography, neck mediastinum, abdomen spiral CT/MR imaging (MRI) scan, and bone scintigraphy.

Calcitonin and CEA measurements were measured in each center by using the same diagnostic kit: An ELISA-hCT assay (Cis Bio International Yuette, France; normal values, <12 pg/ml) was used to measure calcitonin serum concentrations; commercially available kits were used to assayed CEA serum concentrations.

In 18 cases, the Ki-67 score was immunohistochemically evaluated on MTC samples by using the Mib1 primary antibody, expressed as the percentage of positive cells over 10 high power fields.

Statistical analysis

The statistical analysis was performed by SPSS for Windows version 10 (SPSS Inc., Chicago, IL, USA). The comparison between the categorical data was performed by using the χ^2 -test with the Yates correction followed by Fisher's exact test if appropriate. Receiver operator characteristics (ROC) curves were used to find a significant calcitonin and CEA serum concentration and Ki-67 score cut-offs to predict a positive result of FDG–PET, SRS, and MIBG. P values were given for these analyses. The significance was set at 5%.

Results

FDG–PET, SRS, and MIBG detected tumor recurrence in 13/26 (50%), 9/29 (31%), and 9/22 (41%) MTC patients respectively (Table 1). As a whole, tumor foci could be identified with at least one of the imaging techniques in 24 out of 35 (69%) patients. Postoperatively identified MTC foci were located in neck and/or mediastinal lymph node in 23 cases, in liver in three and in bone and lung in one case each one, while a thyroid tumor residue was found in one other case (Table 1).

On the ROC analysis, a significant cut-off was found both for calcitonin serum concentrations (P < 0.05) and Ki-67 score (P < 0.05) according to FDG–PET result and for calcitonin serum concentration (P < 0.05) according to SRS result. Neither CIT nor MIBG were related to both calcitonin serum concentration and Ki-67 score. FDG–PET positivity was significantly associated to calcitonin serum concentrations >400 pg/ml (sensitivity 69%, specificity 77%) and Ki-67 score >2.0% (sensitivity 65%, specificity 90%; Fig. 1), while SRS positivity was associated to calcitonin serum concentrations >800 pg/ml (sensitivity 67%, specificity 85%).

By comparing FDG–PET, SRS, MIBG with CIT results, there was a significant association between SRS positivity but not FDG–PET and MIBG positivity with tumor appearance at CIT (P < 0.01). In particular, FDG–PET was able to detect tumor foci in nine CIT-negative patients (Table 1, Fig. 2) while failed to recognize a CIT-positive tumor in one case, SRS was able to detect tumor foci in three CIT-negative patients but remains negative in two CIT-positive patients, MIBG was able to detect tumor foci in five CIT-negative patients but remains negative in three CIT-negative patients (Table 1).

Discussion

The analysis of the results of this study highlights how the evaluation of the clinico-biological tumor profile may be used in order to select the imaging technique to be performed in patients with postoperative persistent or relapsing MTC. In particular, a positive correlation between FDG–PET and SRS uptake and calcitonin levels was highlighted. FDG–PET uptake was also directly correlated to proliferation index resulting negative in patients with lower Ki-67 score. On the contrary, secretory pattern and proliferation index were not correlated with MIBG uptake, suggesting in this case the involvement of peculiar biological mechanisms.

In spite of the high rate of persistent/relapsing disease after primary surgery (Saad *et al.* 1984, Leboulleux *et al.* 2004), the detection of postoperatively persistent MTC is often difficult to be achieved when only CIT are performed. Taken together CIT, including neck ultrasonography, CT, and MR of neck mediastinum, liver, and bone scintigraphy, is associated with a low detection rate in this setting since at least 50% of MTC metastatic lesions remain unidentified (Shulkin & Shapiro 1990, Shi *et al.* 1998, Kebebew *et al.* 2000, Leboulleux *et al.* 2004).

In the last years, new functional imaging techniques based on the clinical application of different radiopharmaceuticals, have been tested in MTC patients raising each time enthusiastic initial results (Ohta et al. 1984, Hoefnagel et al. 1988, Guerra et al. 1989, Troncone et al. 1989). However, for the most, initial results have not been confirmed by subsequent studies. The most difficult challenge was to find a technique with high sensitivity and specificity in detecting tumor remnant or relapse after surgery (Sasaki et al. 1992). For MIBG, 99mTc-dimercaptosuccinic acid and SRS, a proportion of patients ranging between 30-80% had unidentified lesions despite the biological evidence of postoperative disease persistence (Clarke 1988, Udelsman et al. 1989, Hoefnagel et al. 1991, Celentano et al. 1995, Anthony et al. 1996, Baudin et al. 1996, Adams et al. 1998a, Berna et al. 1998, Arslan et al. 2001). FDG-PET seems to be more informative than CIT and other functional techniques, especially in detecting postoperative persistent or relapsing MTC lesions (Musholt et al. 1997, Adams et al. 1998b, Diehl et al. 2001, Szakall et al. 2002, de Groot et al. 2004). However, the detection rate of postoperatively persistent or recurrent MTC remains low for all the imaging modalities investigated.

As emerged even in this study, not negligible proportion of MTC patients with occult postoperative disease remain unidentified even when FDG–PET, SRS, and MIBG are used. The best detection rate of MTC foci obtained in this study was 50% by using FDG–PET. However, it is interesting to note that the detection rate was increased to 70% when a combined **Table 1** Comparison between 18F-deoxy-D-glucose-positron emission tomography (FDG-PET), somatostatin receptor scintigraphy (SRS), ¹³¹I-metaiodobenzylguanidine scintigraphy (MIBG) results and conventional imaging techniques (CIT) results, in the detection of occult disease in patients with postoperative persistence of medullary thyroid cancer

Patients	FDG-PET	SRS	MIBG	СІТ	Confirmation after imaging	Therapeutic strategy after imaging
1.	Negative	M lymph node	M lymph node	Negative	Follow-up	Systemic therapy
2.	Negative	Negative	Negative	Negative	-	_
3.	Negative	Negative	Negative	Negative	-	-
4.	Negative	Negative	NE	Negative	-	-
5.	N–M lymph node, liver	N–M lymph node, liver	N–M lymph node	N–M lymph node, liver	FNC	Systemic therapy +TAE
6.	Negative	M lymph node	Negative	N–M lymph node	Follow-up	Systemic therapy
7.	Negative	Negative	NE	Negative	_	_
8.	M lymph node, liver	Negative	NE	N–M lymph node, liver	FNC	Systemic therapy
9.	M lymph node	Negative	Negative	Negative	Follow-up	Follow-up
10.	N lymph node, bone	Negative	Negative	Negative	Histology	Surgery + radio- therapy
11.	N lymph node	N lymph node	Negative	Negative	Follow-up	Systemic therapy
12.	N lymph node	Negative	Negative	Negative	Histology	Surgery
13.	Negative	Negative	Negative	Negative		_
14.	Negative	Negative	Thyroid tumor residue	Negative	FNC	Surgery
15.	N lymph node	NE	NE	N lymph node	Histology	Surgery
16.	NE	NE	N lymph node	N lymph node	FNC	Radiotherapy
17.	NE	NE	N lymph node	N lymph node	Histology	Surgery
18.	N lymph node	NE	N lymph node	Negative	Histology	Surgery
19.	N lymph node	Negative	Negative	Negative	FNC	Radiotherapy
20.	N lymph node	N lymph node	N lymph node	Negative	Histology	Surgery
21.	NE	NE	Negative	N lymph node	Histology	Surgery
22.	NE	N–M lymph node, lung	NE	N–M lymph node, lung	Follow-up	Systemic therapy
23.	Negative	Negative	Negative	Negative	-	_
24.	Negative	Negative	Negative	Negative	-	-
25.	Negative	Negative	NE	Negative	-	_
26.	Negative	Negative	Negative	Negative	-	_
27.	NE	N–M lymph node	NE	M lymph node	FNC	Systemic therapy
28.	M lymph node	Negative	NE	Negative	Follow-up	Systemic therapy
29.	NE	NE	NE	N lymph node	Follow-up	Follow-up
30.	NE	N–M lymph node	N lymph node	N–M lymph node	FNC	Systemic therapy
31.	Negative	Negative	NE	Negative	-	_
32.	N lymph node	Negative	N lymph node	Negative	Follow-up	Radiotherapy
33.	NE	Negative	NE	N lymph node	Histology	Surgery
34.	NE	Negative	NE	Negative	-	-
35.	N lymph node, liver	N lymph node, liver	NE	N–M lymph node	FNC	Radiotherapy

N, neck; M, mediastinum; NE, not evaluated; FNC, fine-needle cytology; TAE, transarterial embolization of liver metastases.

use of different imaging techniques was performed. However, the use of a large panel of imaging techniques in MTC is limited by the cost analysis (Kwekkeboom *et al.* 1996). In this view, the biology of the tumor may help to guide the choice of the technique that is expected to have the best diagnostic performance. Of consequence, in patients with persistent calcitonin secretion after surgery, a radiopharmaceutical imaging procedure may be unhelpful if calcitonin levels are under 400 pg/ml. A low-moderate calcitonin hypersecretion is related to a very small tumor mass that is difficult to be detected by any imaging technique (Baudin *et al.* 1996). An appropriate follow-up might be limited in this case to periodically perform measurements of calcitonin and CEA serum levels as well as conventional imaging procedures. The increase of calcitonin secreting activity is correlated to an increase of sensitivity both for FDG–PET and SRS

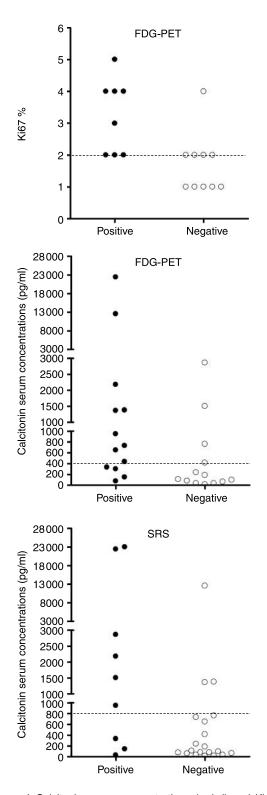

Figure 1 Calcitonin serum concentrations (pg/ml) and Ki-67 scores (%) according to the outcome of FDG–PET in patients with postoperative persistent medullary thyroid cancer. The dashed line indicates the cutoff fixed at 400 pg/ml for calcitonin and 2% for Ki-67.

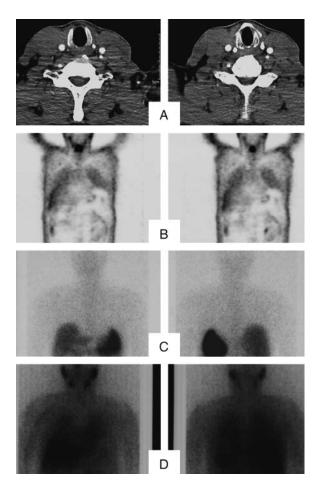

Figure 2 Neck lymph node metastasis in a patient with postsurgical persistent medullary thyroid cancer (no. 12), (B) positive at 18F-deoxy-D-glucose (FDG)-positron emission tomography and (A) negative at CT, (C) somatostatin receptor scintigraphy and (D) 131I-metaiodobenzylguanidine scintigraphy.

(Berna *et al.* 1998, Szakall *et al.* 2002, Khan *et al.* 2005). However, the different calcitonin cut-off we found in the current study for FDG–PET and SRS seems to indicate that FDG–PET is less limited than SRS by tumor size.

In case of progressive increase of calcitonin levels during the follow-up, if MTC lesions remain unrecognized after the employment of conventional imaging, a helpful tool to guide the choice between different radio-isotopic procedures is to consider the proliferation activity of the tumor. A recent study has underlined that the gain of diagnostic performance obtained by FDG–PET in MTC is predominant in patients with large metastatic spread and aggressive disease (Mucha *et al.* 2006). In the current study, a Ki-67 score above 2% predicted a FDG–PET uptake. It is likely that postoperatively persistent tumor lesions from MTC with Ki-67 score equal or below 2% are slowly growing tumors that can remain confined for long time to micro-lesions unidentifiable to all imaging procedures. This finding strongly suggests to systematically immunostain Ki-67 in MTC samples in order to select patients who are expected to be positive at the FDG-PET. As far as MIBG is concerned, its uptake was found to be unrelated to tumor mass and calcitonin secreting activity as well as it was independent by tumor proliferation activity as expressed by Ki-67 score, confirming that MIBG uptake in MTC is unreliable and unpredictable (Poston et al. 1986). The degree of incorporation of amine precursors seems to be the only mechanism explaining the positive MIBG uptake in a subgroup of MTC (Oishi et al. 1986).

In conclusion, the secretive and proliferative tumor profile may guide the choice of the imaging technique to use in the follow-up of patients with MTC. In case of progressively increasing calcitonin levels after surgery, FDG–PET should be added to the conventional imaging work-up when the Ki-67 tumor score is higher than 2.0%. Calcitonin secretion predicts both FDG–PET and SRS uptake but SRS positivity is generally found only in patients with well defined MTC lesions that are also detectable at the conventional imaging examination. MIBG outcome is not predicted by any clinicobiological factors investigated here.

Declaration of interest

No competing financial interests exist.

Funding

This research did not receive any specific grant from any funding agency in the public, commercial or not-for-profit sector. The Department of Molecular and Clinical Endocrinology and Oncology receives unrestricted grants from Ferring, Ipsen, Italfarmaco, Novartis, Pfizer, Serono, and the Italian Minister of Research and University in Rome.

Author contribution statement

The study was conceived by A Faggiano and designed by A Faggiano and P Ferolla. Acquisition of data was performed by A Faggiano, F Grimaldi, L Pezzullo, M Chiofalo, C Caracò, P Ferolla. Statistical analysis and data interpretation were performed by A Faggiano, F Grimaldi, P Ferolla, G Angeletti, A Colao. Text manuscript was prepared by A Faggiano, F Grimaldi, P Ferolla and critically revised and supervised by N Mozzillo, G Angeletti, F Santeusanio, G Lombardi, A Colao, N Avenia for important intellectual contributions.

Acknowledgements

We thank Prof Marco Salvatore, Prof Silvana Del Vecchio (Biomorphological and Functional Sciences, 'Federico II' University of Naples), Dr Secondo Lastoria, Dr Luigi Aloi (Nuclear Medicine, National Cancer Institute, Naples), Dr Massimo Eugenio Dottorini, Prof Piero Toraldo (Nuclear Medicine 1, 'Azienda Ospedaliera Santa Maria della Misericordia di Perugia'), Prof Renato Palumbo, Nuclear Medicine, University of Perugia, Perugia), Dr Onelio Geatti, (Nuclear Medicine, 'Azienda Ospedaliero-Universitaria Santa Maria della Misericordia di Udine') who performed all radioisotopic procedures described in this study.

We also thank the Association "Vivere la Speranza Amici di Emanuele Cicio" for their support.

References

- Adams S, Baum RP, Hertel A, Schumm-Draeger PM, Usadel KH & Hor G 1998a Comparison of metabolic and receptor imaging in recurrent medullary thyroid carcinoma with histopathological findings. *European Journal of Nuclear Medicine* **25** 1277–1283.
- Adams S, Baum R, Rink T, Schumm-Drager PM, Usadel KH & Hor G 1998b Limited value of fluorine-18 fluorodeoxyglucose positron emission tomography for the imaging of neuroendocrine tumours. *European Journal of Nuclear Medicine* 25 79–83.
- Anthony LB, Martin W, Delbeke D & Sandler M 1996 Somatostatin receptor imaging: predictive and prognostic considerations. *Digestion* 57 50–53.
- Arslan N, Ilgan S, Yuksel D, Serdengecti M, Bulakbasi N, Ugur O & Ozguven MA 2001 Comparison of In-111 octreotide and Tc-99m (V) DMSA scintigraphy in the detection of medullary thyroid tumor foci in patients with elevated levels of tumor markers after surgery. *Clinical Nuclear Medicine* **26** 683–688.
- Baudin E, Lumbroso J, Schlumberger M, Leclere J, Giammarile F, Gardet P, Roche A, Travagli JP & Parmentier C 1996 Comparison of octreotide scintigraphy and conventional imaging in medullary thyroid carcinoma. *Journal of Nuclear Medicine* **37** 912–916.
- Berna L, Chico A, Matias-Guiu X, Mato E, Catafau A, Alonso C, Mora J, Mauricio D, Rodriguez-Espinosa J, Mari C et al. 1998 Use of somatostatin analogue scintigraphy in the localization of recurrent medullary thyroid carcinoma. European Journal of Nuclear Medicine 25 1482–1488.
- Brandi ML, Gagel RF, Angeli A, Bilezikian JP, Beck-Peccoz P, Bordi C, Conte-Devolx B, Falchetti A, Gheri RG, Libroia A *et al.* 2001 Guidelines for diagnosis and therapy of MEN type 1 and type 2. *Journal of Clinical Endocrinology and Metabolism* **86** 5658–5671.
- Celentano L, Sullo P, Klain M, Lupoli G, Cascone E & Salvatore M 1995 111In-pentetreotide scintigraphy in the post-thyroidectomy follow-up of patients with medullary thyroid carcinoma. *Quarterly Journal of Nuclear Medicine* **39** 131–133.

Clarke SE 1988 Radionuclide imaging in thyroid cancer. Nuclear Medicine Communications **9** 79–82.

Diehl M, Risse JH, Brandt-Mainz K, Dietlein M, Bohuslavizki KH, Matheja PA, Lange H, Bredow J, Korber C & Grunwald F 2001 Fluorine-18 fluorodeoxyglucose positron emission tomography in medullary thyroid cancer: results of a multicentre study. *European Journal of Nuclear Medicine* 28 1671–1676.

de Groot JW, Links TP, Jager PL, Kahraman T & Plukker JT 2004 Impact of 18F-fluoro-2-deoxy-D-glucose positron emission tomography (FDG–PET) in patients with biochemical evidence of recurrent or residual medullary thyroid cancer. *Annals of Surgical Oncology* **11** 786–794.

Guerra UP, Pizzocaro C, Terzi A, Giubbini R, Maira G, Pagliaini R & Bestagno M 1989 New tracers for the imaging of the medullary thyroid carcinoma. *Nuclear Medicine Communications* **10** 285–295.

Hoefnagel CA, Delprat CC, Zanin D & van der Schoot JB 1988 New radionuclide tracers for the diagnosis and therapy of medullary thyroid carcinoma. *Clinical Nuclear Medicine* 13 159–165.

Hoefnagel CA, Delprat CC & Valdes Olmos RA 1991 Role of [1311]metaiodobenzylguanidine therapy in medullary thyroid carcinoma. *Journal of Nuclear Biology and Medicine* 35 334–336.

Kaltsas G, Korbonits M, Heintz E, Mukherjee JJ, Jenkins PJ, Chew SL, Reznek R, Monson JP, Besser GM, Foley R *et al.* 2001 Comparison of somatostatin analog and metaiodobenzylguanidine radionuclides in the diagnosis and localization of advanced neuroendocrine tumors. *Journal of Clinical Endocrinology and Metabolism* **86** 895–902.

Kebebew E, Ituarte PH, Siperstein AE, Duh QY & Clark OH 2000 Medullary thyroid cancer: clinical characteristics, treatment, prognostic factors, and a comparison of staging systems. *Cancer* **88** 1139–1148.

Khan N, Oriuchi N, Higuchi T & Endo K 2005 Review of fluorine-18-2-fluoro-2-deoxy-D-glucose positron emission tomography (FDG–PET) in the follow-up of medullary and anaplastic thyroid carcinomas. *Cancer Control* **12** 254–260.

Kwekkeboom DJ & Krenning EP 1996 Somatostatin receptor scintigraphy in patients with carcinoid tumors. World Journal of Surgery 20 157–161.

Kwekkeboom DJ, Lamberts SW, Habbema JD & Krenning EP 1996 Cost-effectiveness analysis of somatostatin receptor scintigraphy. *Journal of Nuclear Medicine* **37** 886–892.

Leboulleux S, Baudin E, Travagli JP & Schlumberger M 2004 Medullary thyroid cancer. *Clinical Endocrinology* **61** 299–310.

Mucha SA, Kunert-Radek J & Pomorski L 2006 Positron emission tomography (18FDG–PET) in the detection of medullary thyroid carcinoma metastases. *Endokrynologia Polska* 57 452–455. Musholt TJ, Musholt PB, Dehdashti F & Moley JF 1997 Evaluation of fluorodeoxyglucose-positron emission tomographic scanning and its association with glucose transporter expression in medullary thyroid carcinoma and pheochromocytoma: a clinical and molecular study. *Surgery* **122** 1049–1060 (discussion 1060-1).

Ohta H, Yamamoto K, Endo K, Mori T, Hamanaka D, Shimazu A, Ikekubo K, Makimoto K, Iida Y & Konosha J 1984 A new imaging agent for medullary carcinoma of the thyroid. *Journal of Nuclear Medicine* **25** 323–325.

Oishi S, Sasaki M, Sato T, Hirota Y & Takahashi M 1986 Imaging and uptake mechanism of 131I-meta-iodobenzylguanidine in medullary thyroid carcinoma. *Endocrinologia Japonica* **33** 309–315.

Poston GJ, Thomas AM, Macdonald DW, Karvounaris D, Henderson BL, George P, Lynn JA & Lavender JP 1986 Imaging of metastatic medullary carcinoma of the thyroid with 131I-meta-iodobenzyl guanidine. *Nuclear Medicine Communications* **7** 215–221.

Saad MF, Ordonez NG, Rashid RK, Guido JJ, Hill CS Jr, Hickey RC & Samaan NA 1984 Medullary carcinoma of the thyroid. A study of the clinical features and prognostic factors in 161 patients. *Medicine* 63 319–342.

Sasaki Y, Kubo A, Kusakabe K, Masaki H, Endo K, Yamashita M, Nakajo M & Kaneko M 1992 The assessment of clinical usefulness of 131I-MIBG scintigraphy for localization of tumors of sympathetic and adrenomedullary origin-a report of multicenter phase III clinical trials. *Kaku Igaku* **29** 1083–1098.

Shi W, Johnston CF, Buchanan KD, Ferguson WR, Laird JD, Crothers JG & McIlrath EM 1998 Localization of neuroendocrine tumours with [1111n] DTPA-octreotide scintigraphy (Octreoscan): a comparative study with CT and MR imaging. *Quarterly Journal of Medicine* 91 295–301.

Shulkin BL & Shapiro B 1990 The role of imaging tests in the diagnosis of thyroid carcinoma. *Endocrinology and Metabolism Clinics of North America* **19** 523–543.

Szakall S Jr, Esik O, Bajzik G, Repa I, Dabasi G, Sinkovics I, Agoston P & Tron L 2002 18F-FDG PET detection of lymph node metastases in medullary thyroid carcinoma. *Journal of Nuclear Medicine* 43 66–71.

Troncone L, Rufini V, De Rosa G & Testa A 1989 Diagnostic and therapeutic potential of new radiopharmaceutical agents in medullary thyroid carcinoma. *Henry Ford Hospital Medical Journal* **37** 178–184.

Udelsman R, Mojiminiyi OA, Soper ND, Buley ID, Shepstone BJ & Dudley NE 1989 Medullary carcinoma of the thyroid: management of persistent hypercalcitonaemia utilizing [99mTc] (v) dimercaptosuccinic acid scintigraphy. *British Journal of Surgery* **76** 1278–1281.