



**Figure 5.** Postoperative facial photograph and cone-beam computed tomography image. Limited postoperative swelling is seen 3 days after the surgery.



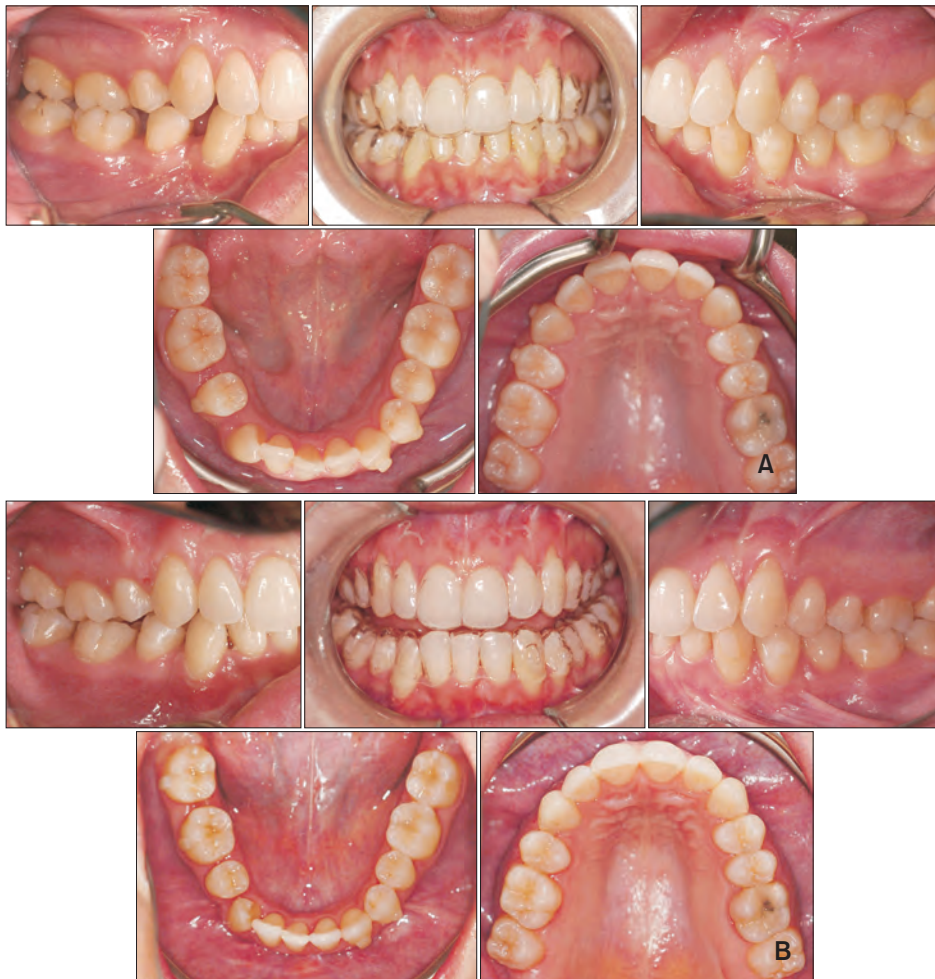

**Figure 6.** Intraoral photographs. A, At 2 months of treatment; B, at 4 months of treatment.