

SCIENTIFIC REPORTS

OPEN

Virtual histological assessment of the prenatal life history and age at death of the Upper Paleolithic fetus from Ostuni (Italy)

Alessia Nava^{1,2}, Alfredo Coppa¹, Donato Coppola^{3,4}, Lucia Mancini⁵, Diego Dreossi⁵, Franco Zanini⁵, Federico Bernardini^{6,7}, Claudio Tuniz^{6,7,8} & Luca Bondioli²

The fetal remains from the Ostuni 1 burial (Italy, ca 27 ka) represent a unique opportunity to explore the prenatal biological parameters, and to reconstruct the possible patho-biography, of a fetus (and its mother) in an Upper Paleolithic context. Phase-contrast synchrotron X-ray microtomography imaging of two deciduous tooth crowns and microfocus CT measurements of the right hemimandible of the Ostuni 1b fetus were performed at the SYRMEP beamline and at the TomoLab station of the Elettra - Sincrotrone laboratory (Trieste, Italy) in order to refine age at death and to report the enamel developmental history and dental tissue volumes for this fetal individual. The virtual histology allowed to estimate the age at death of the fetus at 31–33 gestational weeks. Three severe physiological stress episodes were also identified in the prenatal enamel. These stress episodes occurred during the last two months and half of pregnancy and may relate to the death of both individuals. Compared with modern prenatal standards, Os1b's skeletal development was advanced. This cautions against the use of modern skeletal and dental references for archaeological finds and emphasizes the need for more studies on prenatal archaeological skeletal samples.

Hominin dental development can offer important insights into hominin evolutionary trajectories^{1–10}. Studies of fetal and perinatal individuals can shed light on the life history - in its broadest sense, the history of biological events in someone's life - of both the mother and the child during gestation. However, studies focusing on prenatal dental development are rare in the palaeoanthropological literature.

Fetal or neonatal remains of fossil hominins are rarely found. Even the anatomically modern human fossil record includes a relatively scant number of fetal or neonatal specimens¹¹. Neonates have been collected from Cro-Magnon¹² (France, ca 27 ka), Kostenki¹³ (Russia, 23–29 ka), Krems-Wachtberg¹⁴ (Austria, 26–27 ka), Neuwied-Irlich¹⁵ (Germany, ca 12 ka), Qafzeh¹⁶ (Israel, 90–120 ka), Wilczyce¹⁷ (Poland, ca 13 ka). Nazlet Khater¹⁸ (Upper Egypt, ca 37 ka), Ostuni 1b^{19,20} (Os1b, Apulia, Italy, ca 27 ka), and possibly Nataruk²¹ (Turkana Lake, Kenya, ca 10.5–9.5 ka) represent the only known Upper Paleolithic fetuses. All three of these fetuses were found inside their mother's pelvis.

The Upper Paleolithic funerary complex at Ostuni was discovered in 1991 in the Santa Maria di Agnano cave (Ostuni, Apulia, Italy). To date, two primary burials, Ostuni 1 and Ostuni 2, have been discovered at the site. Ostuni 1 grave contained the skeleton of a young woman (Os1). She was 20 years of age or younger and in the advanced stages of pregnancy at time of death^{22,23}. Her skeleton was discovered in an excellent state of preservation, and was richly adorned with hundreds of perforated shells around her wrists and covering her head. The shells covering her head were pasted together with red ochre²². She was buried lying on her left side, in a crouched

¹Dipartimento di Biologia Ambientale, Università di Roma "La Sapienza", Rome, Italy. ²Servizio di Bioarcheologia, Museo delle Civiltà, Rome, Italy. ³Università degli Studi di Bari "Aldo Moro", Bari, Italy. ⁴Museo di Civiltà Preclassiche della Murgia Meridionale, Ostuni, Italy. ⁵Elettra - Sincrotrone Trieste S.C.p.A., Basovizza, Trieste, Italy. ⁶Centro Fermi, Museo Storico della Fisica e Centro di Studi e Ricerche "Enrico Fermi", Piazza del Viminale 1, 00184, Roma, Italy. ⁷Multidisciplinary Laboratory, The "Abdus Salam" International Centre for Theoretical Physics, Strada Costiera 11, 34014, Trieste, Italy. ⁸Centre for Archaeological Science, University of Wollongong, Northfields Ave, Wollongong, NSW 2522, Australia. Correspondence and requests for materials should be addressed to A.N. (email: alessia.nava@uniroma1.it)

Received: 21 March 2017

Accepted: 31 July 2017

Published online: 25 August 2017

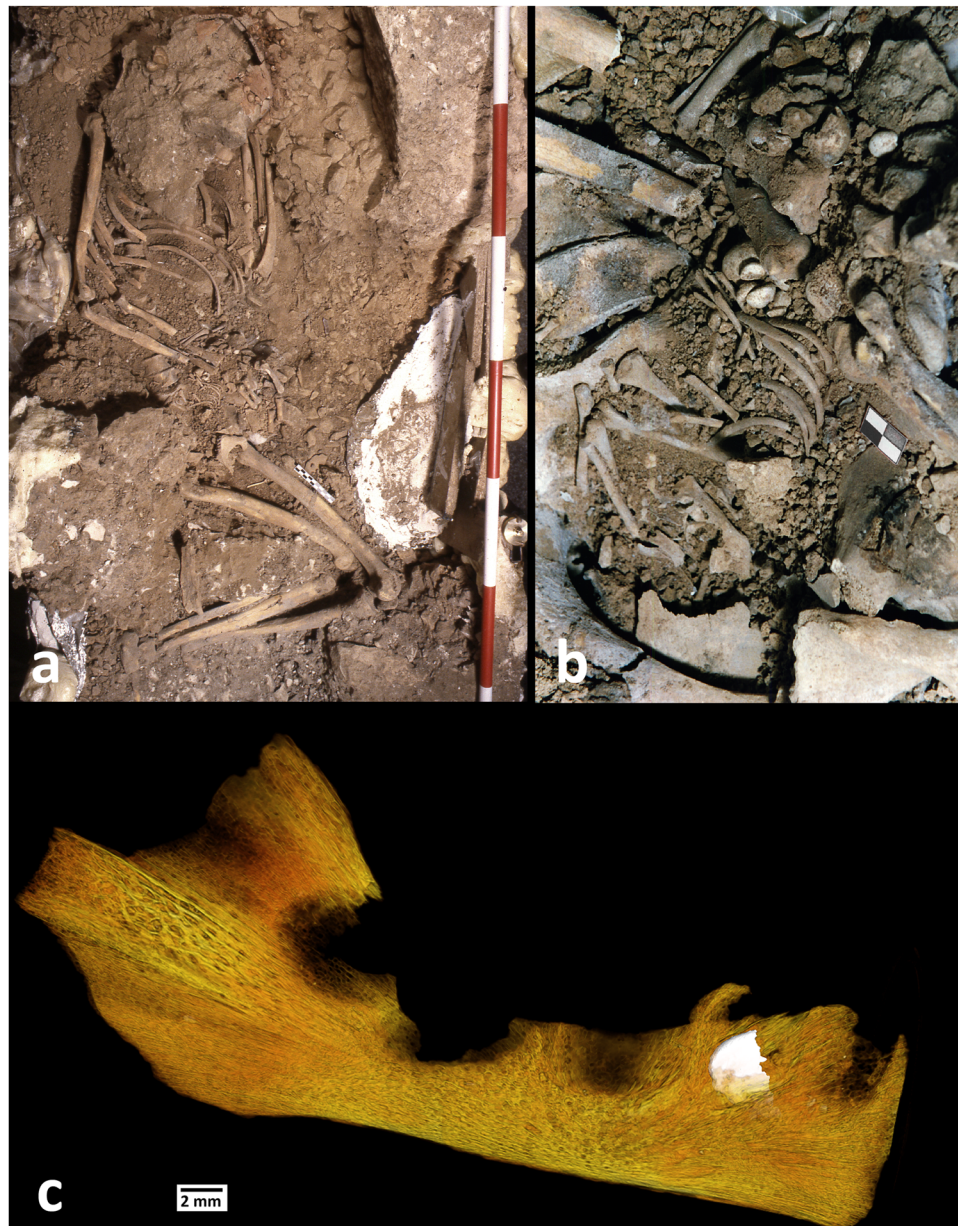

Figure 1. The Ostuni 1 burial in the Santa Maria di Agnano cave: (a) the burial during excavation (photograph by E. Vacca); (b) an enlargement of the pelvic region of Os1 with the fetus Os1b taken during excavation (photograph by E. Vacca); (c) Virtual volume rendering of the right hemimandible of Os1b in lateral view. The lower right lateral deciduous incisor (LRi2) is visible through the bone transparency.

position, with her right forearm obliquely placed on her abdomen (Fig. 1a). Os1 showed no macroscopic signs of stress or trauma, aside from slight periodontitis and a small amount of dental calculus on the anterior lower dentition²³. Os1 individual has been dated to 27,810–27,430 cal BP²⁰. An almost complete fetus (Os1b) was found inside the pelvic region of Os1 (Fig. 1b). Os1b was also found in an excellent state of preservation. The remains included the partially formed crowns of six *in situ* or isolated anterior deciduous incisors²³. The placement of the fetus was consistent with the position typically seen during pregnancy. Os1b's head was located inside the small pelvis while all of its postcranial remains were found, articulated, inside the great pelvis²³. The Ostuni 2 grave contained the skeleton (Os2) of an unsexed adult, in a crouched position. Os2 was poorly preserved. This paper will focus on the dental remains of Os1b, with the express purpose to report the enamel developmental history and dental tissue volumes for this individual as well as to refine its age at death.

Previous study of Os1b was carried out by Vacca and coworkers²³, based on gross skeletal and dental analyses compared with age at death standards from modern collections²⁴ (Supplementary Table S1). A significant amount of variability (between 28 and 38 fetal weeks) in developmental stages was observed across the different anatomical regions, with the most frequent estimation being between 30–38 weeks of age. The cranial bones seem to be in an earlier developmental stage than the appendicular skeleton²³. Furthermore, the analysis of the relative limb

proportions could be suggestive of an earlier developmental stage, thus highlighting some discordance with modern skeletal series. Vacca and coworkers' conclusions suggest a final age at death estimate of 34 to 36 gestational weeks, with a high likelihood of true age being closer to 36 gestational weeks²³.

Vacca and coworkers' morphological study of Osb1²³ did not include dental histological analyses due to the destructive nature of dental sectioning. Access to high resolution synchrotron light microtomography now allows for non-destructive histological analysis of the mineralized tissues (virtual histology)^{8, 10, 25–27}. This approach provides direct estimate of the enamel chronologies, allowing for accurate assessment of age at death in individual still growing at the moment of death^{1, 4, 28}. This technique of incremental ageing, which relies on individual physiological rhythmicity, has the advantage to overcome the use of skeletal indirect methods, that are necessarily based on reference populations' growth standards.

Here we report the virtual histomorphometry and the virtual volume rendering of three of the anterior deciduous crowns of Os1b: the upper left deciduous central incisor (ULi1), the lower right deciduous central incisor (LRi1) and the lower right deciduous lateral incisor (LRi2). The lower right deciduous lateral incisor is still embedded inside the body of the mandible (Fig. 1c). The aim of this study is to enrich our knowledge of the prenatal biology and the patho-biography of this fetus (and consequently of its mother as well) and to refine its age at death estimate.

Results

Two virtual histological sections passing through the bucco-lingual plane at the tip of the dentine horn of the ULi1 and LRi1 have been selected from the synchrotron X-ray microtomography (SR μ CT) measurements and are shown in Fig. 2a,b. The enamel prisms are discernible as faint structures, and their orientation is well defined in different portions of the crowns. In the enamel of both central deciduous incisors, three clear Accentuated Lines (ALs marked as AL 1, AL 2 and AL 3; Fig. 2c,d), representing episodes of severe physiological stress^{29, 30}, have been detected on the buccal side of the teeth. Some of these ALs are also present, but less visible, on the lingual side of the teeth.

Table 1 reports the measurements along the enamel prisms from the Enamel Dentine Junction (EDJ) to the ALs, the estimated time represented by each distance in days and weeks, and the total Crown Formation Time (CFT). These estimates were created using the regression formula developed by Nava and coworkers³¹. The time interval between AL 1 and AL 3 is identical and sums to 46 days in both crowns. The relative chronology of AL 2 differs by only 1 day between the two teeth. The Enamel Extension Rate (EER, i.e. the rate of differentiation of secretory ameloblasts, or the speed at which ameloblasts on the secretory front are recruited along the EDJ³²) has been calculated by dividing the lengths of the four segments along the EDJ by the corresponding number of days. The EER is also reported in Table 1. The EER of both teeth decelerates towards the cervix except in the last portion of enamel. This evidence contradicts the expectation of a decrease of EER values in the last forming enamel³². It is possible that a portion of the last secreted enamel has been lost post-deposition due to its poor mineralization. To estimate how much enamel is missing in both crowns, the EERs of the third segments were used (see Supplementary Methods).

The CFT variation with reference to the EDJ length of the Os1b mandibular and maxillary deciduous central incisors can be seen in Fig. 3, together with the CFTs and EDJ lengths reported by Nava *et al.*³¹ for the Roman imperial series of Velia³³ (Campania, Italy), which includes a number of preterm individuals. The CFTs and EDJ lengths profiles of Os1b fall within the range of variation observed for Velia and follow the same trajectories.

The crown tissue volumes and the EDJ surface areas of Os1b's deciduous teeth are presented in Table 2. Here they are compared with the fully developed deciduous dental crowns of extant human^{34, 35} (EH) and with Lagar Velho³⁵ (early Upper Paleolithic) and La Madeleine³⁴ (late Upper Paleolithic) specimens. Enamel thickness topographic variation is shown in Fig. 2e–h. The chromatic scale, increasing from dark blue to red, shows that the upper incisor has thicker cuspal enamel in reference to LRi1. The distribution of the enamel thickness is partially altered by minor erosions on the enamel surface.

The dental tissue proportions of Os1b represent the fraction of the crown formed *in utero* before the death of the individual. The two central incisors are roughly comparable in terms of relative crown formation. The observed differences are attributable to their different morphology, as well as to some loss of enamel on the lateral and cuspal portions of the buccal aspect of the lower tooth (Fig. 2b). The lower volume attainment of LRi2 reflects the later initiation of this crown's mineralization in respect to the mineralization times of the central incisors^{36, 37}. The EDJ surface of LRi1 and ULi1 is close to 80% of the final area of the modern reference sample, thus suggesting that the two teeth were close to the end of the recruitment of new ameloblasts along the EDJ.

Discussion

The raw results of the CFT calculations show a difference of ca 3 days between the crowns of the two central incisors, with the upper crown taking the longest time to form (Table 1). A detailed overview of the time elapsed between each of the accentuated incremental lines (indicative of periods of systemic stress; labeled AL 1, AL 2, and AL 3 respectively) highlights a strong correspondence in time span between the three ALs in the two crowns (see Table 1 and Fig. 4). Therefore, the three ALs can be considered as fixed cross-references between the two crowns, representing the same set of stress events in the fetus' life, and allow a reliable reconstruction of the crowns' chronology (Table 1 and Fig. 4).

After the alignment of the ALs (Fig. 4), and after the correction of the CFTs (see Supplementary Methods) the ULi1 starts to form 10 days before the LRi1. Looking at the last formed enamel, a difference of 10 days between the two crowns is observable between AL 3 and the end of the formation of the enamel. Because the end of crown formation represents the death of the individual, this difference should be nil or zero. The most plausible explanation is that the crown of ULi1 lost an additional portion of the cervical enamel (Fig. 4) due to post-depositional processes^{28, 38}. Consequently, the total CFT of the ULi1 can be adjusted to 108 days and the total CFT of the LRi1

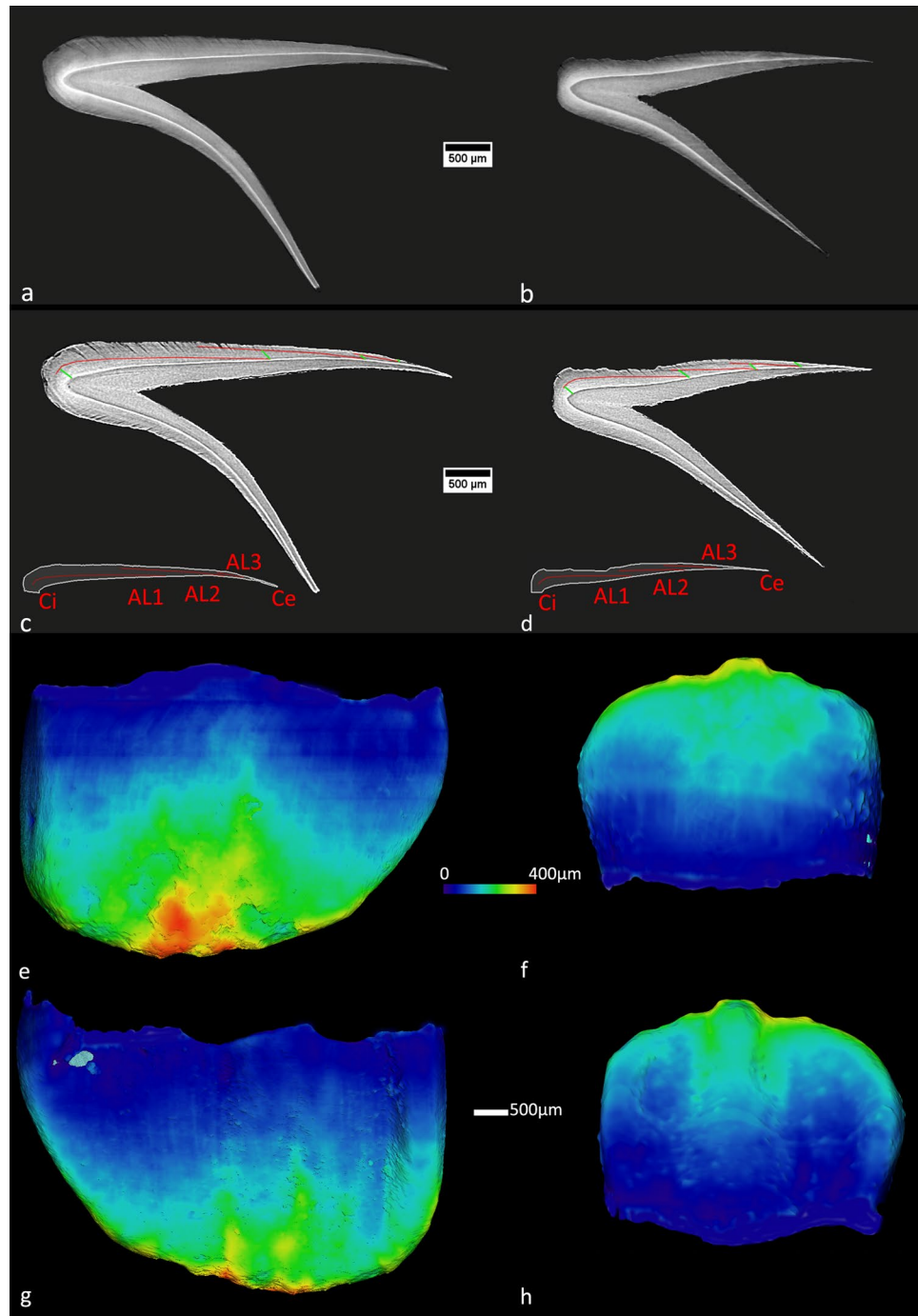

Figure 2. Virtual histology and volume rendering of Os1b's ULi1 and LRi1: (a,b) virtual histological sections of ULi1 (a) and LRi1 (b) crowns; (c,d) digitally enhanced sections of the ULi1 (c) and LRi1 (d) crowns. The ALs are highlighted in red and the prism paths in green; (e-h) virtual 3-D reconstruction of the two deciduous central incisors. Enamel thickness topographical variation is rendered by a chromatic scale from dark blue to red. ULi1 labial (e) and lingual (g) views; LRi1 labial (f) and lingual (h) views.

to 98 days (Table 1, Fig. 4, Supplementary Methods online). Therefore, the most parsimonious assessment of the chronology of the three stress events, in days before death, is 28 days for AL 3, 45–46 days for AL 2, and 74 days for AL 1.

The AL that forms at birth, known as the Neonatal Line (NL)³⁹, is generally used as a reference point when reconstructing dental chronologies²⁸. In a fetal individual, however, the absence of this biological marker inhibits the direct assessment of the Crown Initiation Time (CIT). Birch⁴⁰ and Birch and Dean³⁷ offer a detailed review of known CITs in the deciduous dentition and conclude that the 95% confidence interval for initial mineralization for the mandibular central incisors is between 17 and 19 gestational weeks post-fertilization, assuming a mean full-term gestation length of 39 weeks (figures for the central maxillary incisors are not provided by the same

Tooth	Landmarks	Prism Length (μm)	Length on the EDJ (μm)	Prediction from regression (days)	EER	95% upper limit	95% lower limit	Prediction from regression (weeks)	95% upper limit	95% lower limit
Li1R	Ci - AL 1	109.3	1313.9	24	56.2	26	23	3.4	3.7	3.2
	AL 1 - AL 2	130.9	721.5	28	25.8	31	27	4.0	4.5	3.9
	AL 2 - AL 3	84.4	500.8	18	27.7*	20	18	2.6	2.9	2.5
	AL 3 - Ce	90.1	762.7	19	40.1	21	19	2.8	3.1	2.7
	CFT			89		98	87	12.7	14.0	12.4
	Adjusted CFT			98		107	96	14.0	15.3	13.7
Ui1L	Ci - AL 1	156.3	2201.7	34	65.8	37	33	4.8	5.3	4.6
	AL 1 - AL 2	132.1	1031.9	29	36.5	31	27	4.1	4.5	3.9
	AL 2 - AL 3	79.0	386.9	17	22.9*	19	16	2.4	2.7	2.3
	AL 3 - Ce	49.7	590.3	11	53.7	12	10	1.5	1.7	1.5
	CFT			91		99	86	13.0	14.1	12.3
		Adjusted CFT			108		116	103	15.4	16.6	14.7

Table 1. Measurements in μm along the prisms from the EDJ to the ALs and transformation in days and weeks estimated applying the Nava and coworkers³¹ regression formula. The 95% confidence intervals limits are shown. See text and Supplementary Methods online for the estimate of the adjusted crown formation time. Ci = Crown initiation, Ce = Crown end, EER = Enamel Extension Rate. *Values of EER used to correct the final age at death, see the text and Supplementary Methods online for detail.

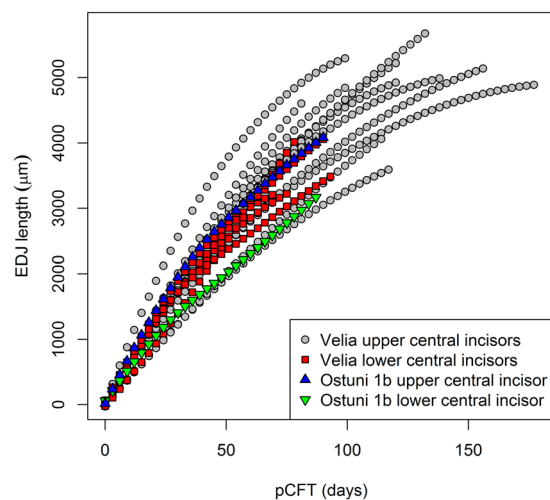

Figure 3. CFT variation with reference to the EDJ length of the Os1b mandibular (green triangles) and maxillary (blue triangles) deciduous central incisors. Same data reported by Nava *et al.*³¹ for the Roman imperial series of Velia (grey circles and red squares). Each profile was calculated with a locally weighted polynomial regression fit. See methods section for details.

authors). Therefore, in order to derive the age at death of Os1b, the CFT of the LRi1 has been added to the Birch and Dean³⁷ reported CIT. We consider this latter to be the most reliable CIT estimate available in the literature based on dental enamel histology. Thus, the age at death of Os1b can be framed in the interval of 31 (17 for the time prior to mineralization + 14 weeks of CFT) and 33 (19 weeks for the time prior to mineralization + 14 weeks of CFT) gestational weeks. Based on other published crown initiation times for the mandibular central deciduous incisors (Supplementary Table S2, values from Birch and Dean³⁷), the chronological age at death estimate for Os1b never exceeds the 33 weeks.

The skeletal age at death estimate for Os1b ranges between 34 and 36 gestational weeks²³. If the skeletal age was correct, the mineralization of the LRi1 should have been initiated between 34 – 14 = 20 and 36 – 14 = 22 gestational weeks. These values are outside the known ranges reported in the literature³⁷ (in which the latest crown initiation time = 19 weeks). Moreover, even if there are no comparative data, as far as we know, for the volumes of incomplete deciduous crowns, the rather small percentage of crown tissue volumes measured in Os1b (Table 2) reinforces the reliability of the present results. The observed 80% of EDJ surface already formed at death apparently contradicts these results. However, given the expected deceleration of the enamel extension rate in the cervical region³¹, the remaining 20% of EDJ surface to complete the crown would correspond to a larger proportion of the total CFT. Data collected via virtual histology suggest a 95% confidence interval of Os1b age at death between 30.7 and 34.3 gestational weeks (see Table 1 and Supplementary Table S2). Conversely, the skeletal age at death assessment by Vacca and coworkers²³ has a 95% confidence interval of 32–38 gestational weeks (Supplementary

		ULi1	%	LRi1	%	LRi2	%
¹ Ve	Ostuni 1b	6.63		3.16		2.23	
	Lagar Velho ⁺	28.78	23.0%	—	—	21.92	10.2%
	La Madeleine ^{*†}	—	—	10.16	31.1%	15.34	14.5%
	EH ^{†*}	26.15	25.4%	10.37	30.5%	17.87	12.5%
² Vcd	Ostuni 1b	4.62		2.44		1.17	
	Lagar Velho	79.46	5.8%	—	—	33.50	3.5%
	La Madeleine [*]	—	—	17.50	13.9%	22.73	5.1%
	EH	46.02	10.0%	14.72	16.6%	18.12	6.5%
³ Vc	Ostuni 1b	28.99		12.91		8.55	
	Lagar Velho	116.52	24.9%	—	—	59.19	14.4%
	La Madeleine [*]	—	—	29.10	44.4%	39.74	21.5%
	EH	77.84	37.2%	27.12	47.6%	38.20	22.4%
⁴ Sedj	Ostuni 1b	52.81		27.87		14.02	
	Lagar Velho	80.83	65.3%	—	—	49.41	28.4%
	La Madeleine [*]	—	—	31.66	88.0%	44.75	31.3%
	EH	68.05	77.6%	34.07	81.8%	42.37	33.1%

Table 2. Crown tissues volumes and EDJ surface of the Os1b teeth compared to extant human (EH) values and to the Lagar Velho (Early Upper Paleolithic) and La Madeleine (Late Upper Paleolithic); the percentages represent the relative amount of dental tissues of the Os1b in reference to the comparative available values.

¹Ve = Volume of the enamel cap, mm³; ²Vcd = Volume of the coronal dentine, mm³; ³Vc = total volume of the crown, mm³; ⁴Sedj = surface area of the enamel-dentine junction, mm²; ⁺Bayle *et al.*³⁵; [†]Bayle *et al.*³⁴; *estimates affected by occlusal wear³⁴.

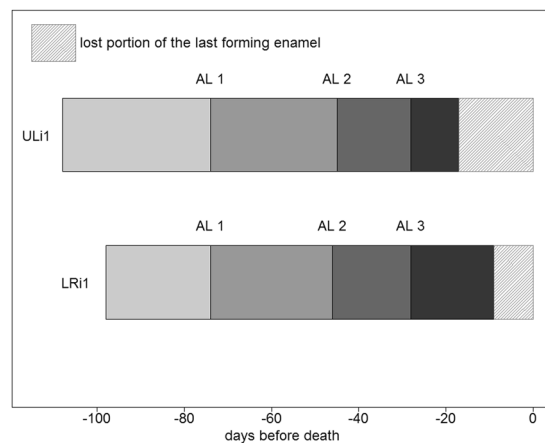

Figure 4. Schematic representation of the time elapsed between each of the biological landmarks (AL 1, AL 2, and AL 3) in the two central incisors of the Os1b individual. The three Accentuated Lines are aligned in order to estimate more precisely the prenatal Crown Formation Time. See text and Supplementary information online for further details.

Table S1). Even considering the potential for error, the difference between these two estimates is large from a gestational (early developmental) perspective. This discrepancy suggests that there is a substantive difference between these two estimators. This conclusion is further supported by the fact that the age at death estimates derived from Os1b's crown heights^{41,42} (34–38 gestational weeks; Supplementary Table S1), based on modern references, are comparable to the age at death estimates derived from modern skeletal standards.

The estimate for age at death for Os1b through virtual histology describes an individual in a preterm developmental stage⁴³. These results lower the age at death of the fetus in respect to the near term gross morphological estimate by Vacca and coworkers²³. The discrepancy between the two assessments suggests that modern fetal skeletal growth standards^{24,44} are less accurate than the dental chronologies method adopted in this paper^{28,31}. The almost exact match of the relative chronologies for the ALs in the two central incisors of Os1b, reinforces the idea that this histological age at death estimate is accurate. Consequently, it is plausible to conclude that the difference observed between the osteological²³ and the chronological age of Os1b, suggests a fetal developmental timing for this Upper Paleolithic individual that is slightly faster than in modern fetal individuals²⁴, although pathological conditions accelerating the fetal skeletal growth⁴⁵ or decelerating the enamel secretion cannot be excluded.

Variations between skeletal, dental and chronological age have been observed through the whole Pleistocene^{46,47}. Os1b shows a skeletal and dental development (Supplementary Table S1) that is more advanced than a modern fetus of the same gestational age, as derived from the present contribution. This evidence reinforces the hypothesis that developmental rates have varied through time⁴⁷. Collectively, these findings support the idea that modern growth standards may be inadequate when analyzing archaeological remains.

The virtual histomorphometric analyses of the prenatal enamel of Os1b highlight the presence of three physiological stress events, which rarely occur during the sheltered life *in utero*. The chronology of these stress events reveals three severe episodes that disrupted the enamel development of the fetus during the last two and half months of life. However, the stress events did not influence the dental growth trajectories, which remained constant (Fig. 3).

The Ostuni 1 burial represents an exceptional finding, which directly speaks to the death of both a mother and a fetus during pregnancy. This is only rarely observable in the paleoanthropological record. Human childbirth is known to be difficult and risky in many cases. The so-called obstetrical dilemma is invoked as a major problem in the evolution of human childbirth. To date, a combination of anatomical, physiological, developmental⁴⁸, evolutionary⁴⁹, and cultural phenomena⁵⁰ have been used to explain the multifactorial complications associated with childbirth. It is worth noting that the antero-posterior and transverse diameters of the pelvic inlet of Os1 (110 mm and 129 mm respectively²³) are comparable with current modern and archaeological pelvic inlet measurements⁵⁰, thus excluding the pelvic dimensions as a factor complicating the Os1 pregnancy. Moreover, intrauterine growth restriction (i.e. when the fetus does not reach its growth potential; this is a condition that is associated with perinatal morbidity and mortality and, if the Barker Hypothesis is correct, with the development of diseases later in life^{51–53}) should be excluded as a possible cause of death for Os1b, as indicated by its fast skeletal growth²³ and by its normal dental growth trajectories (Fig. 3). The presence of three enamel ALs (Fig. 2c,d and Table 1) suggest that both the Ostuni 1 mother and fetus were under severe physiological stress during the last two and half months of pregnancy. These stressors possibly resulted in the death of both the mother and the child.

This paper suggests that the use of modern reference standards²⁴ in the osteological analysis of human pre-industrial fetal remains is potentially misleading and highlights the need to find new skeletal and dental standard references targeted for archaeological, and paleoanthropological, specimens. The (virtual-) histological approach, paired with osteological analyses, offers a methodology to create new population-specific standards aimed at partly overcoming the possible discrepancy between biological and chronological age at death estimates.

Methods

Virtual histomorphometry of dental enamel. Tooth crowns permanently record growth information, allowing for the reconstruction of precise tooth crown formation times. In addition to this, they record physiological stress events experienced during development. In infants whose deciduous teeth and/or first permanent molars are still forming, age at death can also be determined^{28,37,54}. Dental ontogenetic studies in primates rely on the rhythmic growth of enamel, which produces short and long period incremental markings, visible at the microscopic level^{55,56}. The secretion of the enamel matrix is subject to inner biological rhythms. Consequently, dental enamel thin sections can be used to examine circadian growth markers (cross striations) along the enamel prisms, as well as long period markers (regular Retzius lines or brown striae) with circaseptan (6–12 days in humans^{57,58}) periodicity (see the extensive literature review on enamel increments given in Hillson⁵⁵).

Severe physiological stress can produce a disruption of the matrix secretion in the corresponding position of the developing ameloblast front, corresponding to accentuated brown striae, known as Accentuated Lines⁵⁵. The Neonatal line (NL) is generally the first AL, characterizing all the deciduous teeth and the first permanent molars of individuals that survive the perinatal stage; this birth marker separates the tissues formed prenatally from those growing after birth^{39,59}, and can be used as an indicator of birth survival and as a reference point for deciduous crown formation chronologies²⁸.

The enamel developmental parameters are generally estimated destructively through histological analyses of thin sections^{32,37,60,61}. Recently, there has been an exponential increase in, and technological development of, high resolution (both spatial and contrast) tomographic techniques – such as phase-contrast SR μ CT^{8,10,25–27,62} and also μ MRI^{63,64} – for the estimate of crown and root formation times in fossil specimens.

The spatial resolution achieved for the Os1b teeth SR μ CT measurement (pixel size = 7.7 μ m) does not allow for the visualization of the daily cross striations, which range between 2.4–5.7 μ m^{31,65,66}. The prenatal Crown Formation Time (CFT) and the chronology of the ALs in Os1b were calculated following the method described by Guatelli-Steinberg *et al.*³² and by Birch and Dean³⁷, where the CFT is derived from a sequence of prism lengths measured across isochronic biological landmarks. The Nava and coworkers³¹ regression formula, targeted for the prenatal enamel of the central deciduous incisors and derived from the pre-industrial skeletal series of Velia, was adopted to estimate the prenatal CFT from the prism lengths.

The prenatal CFT variation profiles with reference to the EDJ, shown in Fig. 3, were calculated with a locally weighted polynomial regression⁶⁷ fit of the lengths on the EDJ against the prenatal CFTs (data from Table 1 and from Nava *et al.*³¹).

All data analyses and graphs were performed using the R statistical package version 3.3.2⁶⁸.

Synchrotron X-ray μ CT data acquisition. The tooth crowns of the ULi1 and the LRi1 were imaged by means of SR μ CT at the SYRMEP beamline⁶⁹ of the Elettra - Sincrotrone Trieste laboratory in Basovizza (Trieste, Italy). Sample radiographs (1440 projections over a 180° total scan) were acquired using a water-cooled, 16 bit, 2048 × 2048 CCD camera with an effective pixel size of 3.85 μ m. We employed a monochromatic X-ray beam with an energy of 30 KeV, a sample-to-detector distance of 150 mm, an exposure time/projection of 3 sec applying a binning = 2 × 2 to the detector pixels. Axial slices were reconstructed with an isotropic voxel size of 7.7 μ m using the filtered backprojection algorithm through the SYRMEP Tomo Project (STP) software⁷⁰. The final

dataset used to generate the virtual histological slices (77 μm thick) was produced applying a single-distance, phase-retrieval algorithm⁷¹ to the sample projections setting the δ/β ratio to 40. A sharpening filter was applied to the projections before to start the reconstruction procedure.

The whole right hemimandible containing the LRi2 tooth was imaged by microfocus X-ray CT (focal spot size of the source: 5 μm) at the TomoLab station of Elettra⁷². A set of 1800 projections over a 360° total scan were acquired using a water-cooled, 12 bit, 4008 \times 2672 CCD camera with an effective pixel size of 12.5 μm . The scan was carried out with a polychromatic X-ray source (Voltage: 90 kV, current: 88 μA), a source-to-sample distance of 300 mm, a source-to-detector distance of 400 mm, an exposure time/projection of 8 sec applying a binning = 2 \times 2 to the detector pixels. The whole sample has been imaged in two separate scans and the reconstructed axial slices were then stitched. The slice reconstruction was done with an isotropic voxel size of 18.7 μm by the commercial software COBRA (Exxim, USA). The same software was used for beam hardening artifacts correction. The *Pore3D* software⁷³ was applied to the reconstructed axial slice for ring artifacts removal.

References

- Bromage, T. G. & Dean, M. C. Re-evaluation of the age at death of immature fossil hominids. *Nature* **317**, 525–527 (1985).
- Dean, M. C. Progress in understanding hominoid dental development. *J. Anat.* **197**, 77–101 (2000).
- Dean, M. C. Tooth microstructure tracks the pace of human life-history evolution. *Proc. R. Soc. B* **273**, 2799–2808 (2006).
- Dean, M. C. Retrieving chronological age from dental remains of early fossil hominins to reconstruct human growth in the past. *Phil. Trans. R. Soc. B* **365**, 3397–3410 (2010).
- Dean, M. C. & Cole, T. J. Human life history evolution explains dissociation between the timing of tooth eruption and peak rates of root growth. *PLoS ONE* **8**, e54534 (2013).
- Guatelli-Steinberg, D. *What Teeth Reveal about Human Evolution*. (Cambridge University Press, 2016).
- Kelley, J. & Smith, T. M. Age at first molar emergence in early Miocene *Afropithecus turkanensis* and life-history evolution in the Hominoidea. *J. Hum. Evol.* **44**, 307–329 (2003).
- Le Cabec, A., Tang, N. & Tafforeau, P. Accessing developmental information of fossil hominin teeth using new synchrotron microtomography-based visualization techniques of dental surfaces and interfaces. *PLoS ONE* **10**, e0123019 (2015).
- Smith, T. M. Incremental dental development: methods and applications in hominoid evolutionary studies. *J. Hum. Evol.* **54**, 205–224 (2008).
- Smith, T. M. *et al.* Dental ontogeny in pliocene and early pleistocene hominins. *PLoS ONE* **10**, e0118118 (2015).
- Pettitt, P. *The Palaeolithic origins of human burial*. (Routledge, 2013).
- Henry-Gambier, D. Les fossiles de Cro-Magnon (Les Eyzies-de-Tayac, Dordogne). Nouvelles données sur leur position chronologique et leur attribution culturelle. *Paleo* **14**, 201–204 (2002).
- Sinitsyn, A. Les sépultures de Kostienki: Chronologie, attribution culturelle, rite funéraire in *La Spiritualité* (ed. Otte, M.) 237–244 (Actes du Colloque international de Liège, ERAUL, 2004).
- Einwögerer, T., Händel, M., Neugebauer-Maresch, C., Simon, U. & Teschler-Nicola, M. The gravettian infant burials from Krems-Wachtberg, Austria. *Babies reborn: infant/child burials in Pre-and Protohistory 15–19* (BAR International Series, 2008).
- Street, M., Terberger, T. & Orschiedt, J. A critical review of the German Paleolithic hominin record. *J. Hum. Evol.* **51**, 551–579 (2006).
- Vandermeersch, B. *Les hommes fossiles de Gafzeh, Israël*. (Centre National de la Recherche Scientifique, 1981).
- Irish, J. D. *et al.* A late Magdalenian perinatal human skeleton from Wilczyce, Poland. *J. Hum. Evol.* **55**, 736–740 (2008).
- Vermeersch, P. Two upper palaeolithic burials at Nazlet Khater in *Palaeolithic Quarrying sites in Upper and Middle Egypt* (ed. Vermeersch, P. M.) 273–282 (Leuven: Egyptian Prehistory Monographs 4, 2002).
- Coppola, D. Nota preliminare sui rinvenimenti nella grotta di S. Maria di Agnano (Ostuni, Brindisi): i seppellimenti paleolitici ed il luogo di culto. *Rivista di Scienze Preistoriche* **44**, 211–227 (1992).
- Fu, Q. *et al.* The genetic history of Ice Age Europe. *Nature* **534**, 200–205 (2016).
- Lahr, M. M. *et al.* Inter-group violence among early Holocene hunter-gatherers of West Turkana, Kenya. *Nature* **529**, 394–398 (2016).
- Vacca, E. & Coppola, D. The Upper Paleolithic burials at the cave of Santa Maria di Agnano (Ostuni, Brindisi): preliminary report. *Rivista di Antropologia* **71**, 275–284 (1993).
- Vacca, E., Formicola, V., Pesce Delfino, V. & Coppola, D. I resti scheletrici umani delle sepolture paleolitiche di Grotta Santa Maria d'Agnano – Ostuni (Br) in *Il Riparo di Agnano nel Paleolitico superiore* (ed. Coppola, D.) 201–364 (Università di Roma Tor Vergata, 2012).
- Fazekas, I. G. & Kósa, F. *Forensic fetal osteology*. (Budapest: Akadémiai Kiadó, 1978).
- Tafforeau, P. *et al.* Applications of X-ray synchrotron microtomography for non-destructive 3D studies of paleontological specimens. *Appl. Phys. A Mater. Sci. Process.* **83**, 195–202 (2006).
- Tafforeau, P., Zermeno, J. P. & Smith, T. M. Tracking cellular-level enamel growth and structure in 4D with synchrotron imaging. *J. Hum. Evol.* **62**, 424–428 (2012).
- Tafforeau, P. & Smith, T. M. Nondestructive imaging of hominoid dental microstructure using phase contrast X-ray synchrotron microtomography. *J. Hum. Evol.* **54**, 272–278 (2008).
- Witzel, C. Echoes from birth – Mutual benefits for physical and forensic anthropology by applying increment counts in enamel of deciduous teeth for aging. *Anthropol. Anz.* **71**, 87–103 (2014).
- Witzel, C., Kierdorf, U., Schultz, M. & Kierdorf, H. Insights from the inside: histological analysis of abnormal enamel microstructure associated with hypoplastic enamel defects in human teeth. *Am. J. Phys. Anthropol.* **136**, 400–414 (2008).
- Goodman, A. H. & Rose, J. C. Assessment of systemic physiological perturbations from dental enamel hypoplasias and associated histological structures. *Am. J. Phys. Anthropol.* **33**, 59–110 (1990).
- Nava, A. *et al.* New Regression Formula to Estimate the Prenatal Crown Formation Time of Human Deciduous Central Incisors Derived from a Roman Imperial Sample (Velia, Salerno, I-II cent. CE). *PLoS ONE* **12**, e0180104, doi:10.1371/journal.pone.0180104 (2017).
- Guatelli-Steinberg, D., Floyd, B. A., Dean, M. C. & Reid, D. J. Enamel extension rate patterns in modern human teeth: two approaches designed to establish an integrated comparative context for fossil primates. *J. Hum. Evol.* **63**, 475–486 (2012).
- Fiammenghi, C. *La Necropoli di Elea-Velia: qualche osservazione preliminare*. (Pozzuoli: Naus, 2003).
- Bayle, P., Braga, J., Mazurier, A. & Macchiarelli, R. Brief communication: High-resolution assessment of the dental developmental pattern and characterization of tooth tissue proportions in the late Upper Paleolithic child from La Madeleine, France. *Am. J. Phys. Anthropol.* **138**, 493–498 (2009).
- Bayle, P. *et al.* Dental maturational sequence and dental tissue proportions in the early Upper Paleolithic child from Abrigo do Lagar Velho, Portugal. *Proc. Natl. Acad. Sci. USA* **107**, 1338–1342 (2010).
- AlQahtani, S. J., Hector, M. & Liversidge, H. Brief communication: the London atlas of human tooth development and eruption. *Am. J. Phys. Anthropol.* **142**, 481–490 (2010).
- Birch, W. & Dean, M. A method of calculating human deciduous crown formation times and of estimating the chronological ages of stressful events occurring during deciduous enamel formation. *J. Forensic Leg. Med.* **22**, 127–144 (2014).

38. Antoine, D., Hillson, S. & Dean, C. The developmental clock of dental enamel: a test for the periodicity of prism cross-striations in modern humans and an evaluation of the most likely sources of error in histological studies of this kind. *J. Anat.* **214**, 45–55 (2009).
39. Sabel, N. *et al.* Neonatal lines in the enamel of primary teeth – a morphological and scanning electron microscopic investigation. *Arch. Oral Biol.* **53**, 954–963 (2008).
40. Birch, W. *Incremental growth of deciduous tooth enamel*. PhD Thesis, University College London (2011).
41. Deutsch, D., Tam, O. & Stack, M. Postnatal changes in size, morphology and weight of developing postnatal deciduous anterior teeth. *Growth* **49**, 207–217 (1984).
42. Olivares, J. I., Aguilera, I. A., Badal, J. V., De Luca, S. & López, M. C. B. Evaluation of the maximum length of deciduous teeth for estimation of the age of infants and young children: proposal of new regression formulas. *Int. J. Legal Med.* **128**, 345–352 (2014).
43. Davidoff, M. J. *et al.* Changes in the gestational age distribution among US singleton births: impact on rates of late preterm birth, 1992 to 2002. *Semin. Perinatol.* **30**, 8–15 (2006).
44. Scheuer, L. & Black, S. *Developmental juvenile osteology*. (Academic Press, 2000).
45. Barnes, N. Excessive growth. *Arch. Dis. Child.* **58**, 845–846 (1983).
46. Tompkins, R. L. Relative dental development of Upper Pleistocene hominids compared to human population variation. *Am. J. Phys. Anthropol.* **99**, 103–118 (1996).
47. Šešelj, M. Brief communication: An analysis of dental development in Pleistocene Homo using skeletal growth and chronological age. *Am. J. Phys. Anthropol.* **163**, 531–541 (2017).
48. Huseynov, A. *et al.* Developmental evidence for obstetric adaptation of the human female pelvis. *Proc. Natl. Acad. Sci. USA* **113**, 5227–5232 (2016).
49. Mitteroecker, P., Huttegger, S. M., Fischer, B. & Pavlicev, M. Cliff-edge model of obstetric selection in humans. *Proc. Natl. Acad. Sci. USA* **113**, 14680–14685 (2016).
50. Stone, P. K. Biocultural perspectives on maternal mortality and obstetrical death from the past to the present. *Yearb. Phys. Anthropol.* **159**, S150–S171 (2016).
51. Almond, D. & Currie, J. Killing me softly: The fetal origins hypothesis. *J. Econ. Perspect.* **25**(3), 153–172 (2011).
52. Cosmi, E., Fanelli, T., Visentin, S., Trevisanuto, D. & Zanardo, V. Consequences in infants that were intrauterine growth restricted. *J. Pregnancy* **2011** (2011).
53. Armelagos, G. J., Goodman, A. H., Harper, K. N. & Blakey, M. L. Enamel hypoplasia and early mortality: Bioarchaeological support for the Barker hypothesis. *Evol. Anthropol.* **18**, 261–271 (2009).
54. Smith, P. & Avishai, G. The use of dental criteria for estimating postnatal survival in skeletal remains of infants. *J. Archaeol. Sci.* **32**, 83–89 (2005).
55. Hillson, S. *Tooth development in human evolution and bioarchaeology*. (Cambridge University Press, 2014).
56. Smith, T. M. & Tafforeau, P. New visions of dental tissue research: tooth development, chemistry, and structure. *Evol. Anthropol.* **17**, 213–226 (2008).
57. FitzGerald, C. Do enamel microstructures have regular time dependency? Conclusions from the literature and a large-scale study. *J. Hum. Evol.* **35**, 371–386 (1998).
58. Reid, D. J. & Ferrell, R. J. The relationship between number of striae of Retzius and their periodicity in imbricational enamel formation. *J. Hum. Evol.* **50**, 195–202 (2006).
59. Zanolli, C., Bondioli, L., Manni, F., Rossi, P. & Macchiarelli, R. Gestation length, mode of delivery, and neonatal line-thickness variation. *Hum. Biol.* **83**, 695–713 (2011).
60. FitzGerald, C., Saunders, S., Bondioli, L. & Macchiarelli, R. Health of infants in an Imperial Roman skeletal sample: perspective from dental microstructure. *Am. J. Phys. Anthropol.* **130**, 179–189 (2006).
61. Macchiarelli, R. *et al.* How Neanderthal molar teeth grew. *Nature* **444**, 748 (2006).
62. Smith, T. M. *et al.* Dental evidence for ontogenetic differences between modern humans and Neanderthals. *Proc. Natl. Acad. Sci. USA* **107**, 20923–20928 (2010).
63. Bondioli, L. *et al.* *Dentine growth patterns in human fossil teeth assessed by high resolution magnetic resonance micro-imaging*. Third Annual Meeting of the in European Society for the study of Human Evolution (ESHE), Vienna. http://www.eshe.eu/static/eshe/files/ESHE_Vienna_2013_Abstracts.pdf (2013).
64. Zanolli, C. *et al.* The late early pleistocene human dental remains from Uadi Aalad and Mulhuli-Amo (Buia), Eritrean Danakil macromorphology and microstructure. *J. Hum. Evol.* **74**, 96–113 (2014).
65. Birch, W. & Dean, M. C. Rates of enamel formation in human deciduous teeth. *Front. Oral Biol.* **13**, 116–120 (2009).
66. Mahoney, P. Incremental enamel development in modern human deciduous anterior teeth. *Am. J. Phys. Anthropol.* **147**, 637–651 (2012).
67. Cleveland, W. S., Grosse, E. & Shyu, W. M. Local regression models. *Statistical Models in S 2*, 309–376 (1992).
68. R-Core-Team. R: A language and environment for statistical computing. <http://www.R-project.org/> (2017).
69. Tromba, G. *et al.* The SYRMEP beamline of Elettra: clinical mammography and bio-medical applications. *AIP Conference Proceedings* **1266**, 18–23 (2010).
70. Brun, F. *et al.* Enhanced and flexible software tools for X-ray computed tomography at the Italian synchrotron radiation facility ELETTRA. *Fundam. Inform.* **141**, 233–243 (2015).
71. Paganin, D., Mayo, S., Gureyev, T. E., Miller, P. R. & Wilkins, S. W. Simultaneous phase and amplitude extraction from a single defocused image of a homogeneous object. *J. Microsc.* **206**, 33–40 (2002).
72. Zandomenighi, D. *et al.* Quantitative analysis of X-ray microtomography images of geomaterials: Application to volcanic rocks. *Geosphere* **6**, 793–804 (2010).
73. Brun, F. *et al.* Pore3D: A software library for quantitative analysis of porous media. *Nucl. Instrum. Methods Phys. Res. A* **615**, 326–332 (2010).

Acknowledgements

We thank the Elettra laboratory for providing access to the beamtime at the SYRMEP beamline and to the TomoLab instrument. We want to thank Eligio Vacca for the specimens' pictures, Clément Zanolli for his help in performing the microtomographic measures, and for the segmentation of the microtomographic volumes. Clément Zanolli and Alessandra Sperduti provided many hints on earlier stages of the manuscript. We thank Leigh Oldershaw for improving the language and for helpful suggestions. We thank Christopher Dean for his comments on the manuscript. We want to thank Roberto Macchiarelli for his support and for his participation in conceiving and designing the general research. We thank the “Museo di Civiltà Preclassiche della Murgia Meridionale”, Ostuni, Italy, and the “Soprintendenza per i Beni Archeologici della Puglia”, Italian Ministry for Cultural Heritage, for granting access to the specimens and for authorizing the microtomographic analysis (auth. prot. 6414/2012). This research was partially funded by the PhD School of Sapienza University of Rome. Networking support was also provided by the EXTREMA COST Action MPI207.

Author Contributions

A.C., A.N., L.B., and C.T. conceived and designed the general research. L.M., D.D., F.Z., designed and conducted the synchrotron-based and conventional X-ray microtomographic measures at Elettra. D.C. coordinated the archaeological excavation and provided samples. L.B., A.C., F.B., C.T. participated to the experiment. L.M., D.D., F.Z., F.B., C.T. facilitated the research and provided access to infrastructures. L.M. and A.N. performed the tomographic image reconstruction. A.N. performed the virtual histology. A.N. and L.B. performed the statistical analysis. A.N. and L.B. wrote the manuscript and L.M. contributed to it. All authors reviewed the manuscript.

Additional Information

Supplementary information accompanies this paper at doi:[10.1038/s41598-017-09773-2](https://doi.org/10.1038/s41598-017-09773-2)

Competing Interests: The authors declare that they have no competing interests.

Publisher's note: Springer Nature remains neutral with regard to jurisdictional claims in published maps and institutional affiliations.



Open Access This article is licensed under a Creative Commons Attribution 4.0 International License, which permits use, sharing, adaptation, distribution and reproduction in any medium or format, as long as you give appropriate credit to the original author(s) and the source, provide a link to the Creative Commons license, and indicate if changes were made. The images or other third party material in this article are included in the article's Creative Commons license, unless indicated otherwise in a credit line to the material. If material is not included in the article's Creative Commons license and your intended use is not permitted by statutory regulation or exceeds the permitted use, you will need to obtain permission directly from the copyright holder. To view a copy of this license, visit <http://creativecommons.org/licenses/by/4.0/>.

© The Author(s) 2017