



Contents lists available at ScienceDirect

## Radiotherapy and Oncology

journal homepage: [www.thegreenjournal.com](http://www.thegreenjournal.com)

## Original Article

## ESTRO-EANO guideline on target delineation and radiotherapy details for glioblastoma



Maximilian Niyazi<sup>a,b,c,\*</sup>, Nicolaus Andratschke<sup>d</sup>, Martin Bendszus<sup>e</sup>, Anthony J Chalmers<sup>f</sup>, Sara C Erridge<sup>g</sup>, Norbert Galldiks<sup>h,i,j</sup>, Frank J Lagerwaard<sup>k</sup>, Pierina Navarria<sup>l</sup>, Per Munck af Rosenschöld<sup>m</sup>, Umberto Ricardi<sup>n</sup>, Martin J van den Bent<sup>o</sup>, Michael Weller<sup>p</sup>, Claus Belka<sup>a,b,c</sup>, Giuseppe Minniti<sup>q,r</sup>

<sup>a</sup> Department of Radiation Oncology, University Hospital, LMU Munich; <sup>b</sup> German Cancer Consortium (DKTK), partner site Munich; <sup>c</sup> Bavarian Cancer Research Center (BZKF), Munich, Germany; <sup>d</sup> Department of Radiation Oncology, University Hospital Zurich, University of Zurich, Zurich, Switzerland; <sup>e</sup> Department of Neuroradiology, University Hospital Heidelberg, Heidelberg, Germany; <sup>f</sup> School of Cancer Sciences, University of Glasgow, Glasgow G61 1QH; <sup>g</sup> Edinburgh Centre for Neuro-Oncology, University of Edinburgh, Western General Hospital, Edinburgh EH4 1EU, UK; <sup>h</sup> Department of Neurology, Faculty of Medicine, University Hospital Cologne, University of Cologne, Cologne; <sup>i</sup> Institute of Neuroscience and Medicine (INM-3), Research Center Juelich, Juelich; <sup>j</sup> Center for Integrated Oncology (CIO), Universities of Aachen, Bonn, Cologne, and Duesseldorf, Germany; <sup>k</sup> Department of Radiation Oncology, Amsterdam UMC location Vrije Universiteit Amsterdam, the Netherlands; <sup>l</sup> Radiotherapy and Radiosurgery Department, IRCCS, Humanitas Research Hospital, Rozzano, MI, Italy; <sup>m</sup> Radiation Physics, Department of Hematology, Oncology and Radiation Physics, Skåne University Hospital, and Lund University, Lund, Sweden; <sup>n</sup> Department of Oncology, University of Turin, Turin, Italy; <sup>o</sup> Erasmus MC Cancer Institute, Rotterdam, the Netherlands; <sup>p</sup> Department of Neurology, Clinical Neuroscience Center, University Hospital and University of Zurich, Zurich, Switzerland; <sup>q</sup> Dept. of Medicine, Surgery and Neuroscience, University of Siena, Siena; and <sup>r</sup> IRCCS Istituto Neurologico Mediterraneo Neuromed, Pozzilli, Italy

## ARTICLE INFO

## Article history:

Received 3 March 2023

Received in revised form 23 March 2023

Accepted 29 March 2023

Available online 13 April 2023

## Keywords:

Glioblastoma  
Target volume  
Delineation  
Radiotherapy  
ESTRO  
EANO

## ABSTRACT

**Background and Purpose:** Target delineation in glioblastoma is still a matter of extensive research and debate. This guideline aims to update the existing joint European consensus on delineation of the clinical target volume (CTV) in adult glioblastoma patients.

**Material and Methods:** The ESTRO Guidelines Committee identified 14 European experts in close interaction with the ESTRO clinical committee and EANO who discussed and analysed the body of evidence concerning contemporary glioblastoma target delineation, then took part in a two-step modified Delphi process to address open questions.

**Results:** Several key issues were identified and are discussed including i) pre-treatment steps and immobilisation, ii) target delineation and the use of standard and novel imaging techniques, and iii) technical aspects of treatment including planning techniques and fractionation. Based on the EORTC recommendation focusing on the resection cavity and residual enhancing regions on T1-sequences with the addition of a reduced 15 mm margin, special situations are presented with corresponding potential adaptations depending on the specific clinical situation.

**Conclusions:** The EORTC consensus recommends a single clinical target volume definition based on post-operative contrast-enhanced T1 abnormalities, using isotropic margins without the need to cone down. A PTV margin based on the individual mask system and IGRT procedures available is advised; this should usually be no greater than 3 mm when using IGRT.

© 2023 The Authors. Published by Elsevier B.V. Radiotherapy and Oncology 184 (2023) 109663 This is an open access article under the CC BY-NC-ND license (<http://creativecommons.org/licenses/by-nc-nd/4.0/>).

**Abbreviations:** 3D-CRT, 3-dimensional conformal radiotherapy; ACROP, (ESTRO)-Advisory Committee on Radiation Oncology Practice; ADC, Apparent diffusion coefficient (ADC); BTV, Biological tumour volume; CTV, Clinical target volume; CSF, Cerebrospinal fluid; DWI/DTI, Diffusion-weighted/diffusion tensor imaging; EORTC, European Organisation for Research and Treatment of Cancer; ESTRO, European Society for Radiotherapy & Oncology; EUD, Equivalent uniform dose; FDG, [<sup>18</sup>F]-2-fluoro-2-deoxy-D-glucose; FET, O (2 [<sup>18</sup>F] fluoroethyl)-L tyrosine; FLAIR, Fluid-attenuated inversion recovery; FDOPA, 3,4 dihydroxy 6 [<sup>18</sup>F] fluoro-L phenylalanine; GHG, Global harmonisation group; GTV, Gross tumour volume; IGRT, Image-guided radiotherapy; IMRT, Intensity-modulated radiotherapy; MET, [<sup>11</sup>C methyl]-L-methionine; MRI, Magnetic resonance imaging; OS, Overall survival; PET, Positron-emission tomography; PFS, Progression-free survival; PTV, Planning tumour volume; PRV, Planning organ at risk volume; ROI, Region-of-interest; RT, Radiotherapy; RTOG, Radiation Therapy Oncology Group; SIB, Simultaneous integrated boost; TBR, Tumour-to-background ratio; VMAT, Volumetric intensity-modulated arc therapy.

\* Corresponding author at: Department of Radiation Oncology, University Hospital, LMU Munich Marchioninstr. 1581377 Munich, Germany.

E-mail address: [Maximilian.Niyazi@med.uni-muenchen.de](mailto:Maximilian.Niyazi@med.uni-muenchen.de) (M. Niyazi).

<https://doi.org/10.1016/j.radonc.2023.109663>

0167-8140/© 2023 The Authors. Published by Elsevier B.V.

This is an open access article under the CC BY-NC-ND license (<http://creativecommons.org/licenses/by-nc-nd/4.0/>).

Radiotherapy is a core treatment modality in the management of glioblastomas [1]; several studies have demonstrated that it provides improved overall survival compared to supportive care alone [2–4]. These studies used simple 2D and 3D radiotherapy techniques that expose sizeable volumes of normal brain to moderate to high doses of radiation, thus increasing the risk of acute and late neurotoxicity [5].

More sophisticated radiotherapy planning and delivery approaches have been widely adopted over the past decade, principally intensity-modulated radiotherapy (IMRT) especially using volumetric modulated arc therapy (VMAT). These enable the volume of normal brain receiving moderate to high radiation doses to be minimised [6] thus reducing the adverse effects of treatment. Modern radiotherapy techniques also enable dose distributions to be sculpted around critical brain structures such as optic chiasm and brainstem. Hence, accurate delineation of tumour volumes and organs at risk is crucial.

Along with the development of more accurate radiotherapy (RT) planning and delivery methods, imaging techniques have been developing which can aid target delineation. Amongst these, magnetic resonance imaging (MRI) has become mandatory while functional imaging using a variety of positron emission tomography (PET) tracers remains under investigation.

These guidelines present current ‘best practice’ with regard to target delineation and RT delivery for glioblastoma with the aim of standardised management in both routine clinical practice and clinical trials.

## Methods and materials

A systematic literature search was conducted in MEDLINE PubMed that evaluated adults with glioblastoma. The search focused on randomised, prospective and retrospective trials published in English (all sample sizes were considered). Both MeSH terms and text words were used and the following search strategy was applied: (“Glioblastoma/radiotherapy” [MeSH] OR “glioblastoma” OR “malignant glioma” OR high-grade glioma) AND ((delineation) OR (target volume) OR (CTV) OR (PTV) OR (margin) OR (recurrence pattern) OR (contouring) OR (organs at risk)).

The final literature review was conducted in April 2022 and 1,013 abstracts were retrieved, from which 51 studies providing data on target delineation and radiation therapy details for glioblastoma were selected for evaluation. In parallel, abstracts presented at the ESTRO and ASTRO conferences between 2015 and 2021 were analysed separately. These sources were not included within this guideline, but were reviewed to ensure that no practice changing trials had been conducted in the meantime.

The ESTRO Guidelines Committee identified 14 European experts who discussed and analysed the body of evidence concerning glioblastoma target delineation. Subgroups were defined who contributed sections to the overall guideline. The results of the literature search were included if appropriate. Open questions were identified and decisions made according to a modified Delphi process – 11 out of 14 experts took part in two predefined rounds in which 65% agreement was defined as ‘consensus’ and 80% as ‘strong consensus’; three additional experts were invited from EANO (MvdB, MW and NG) to participate in drafting the manuscript.

## Results

### Preparation

To ensure accurate re-positioning, the patient’s head should be immobilised using an individually adapted 3-point single layer thermoplastic mask system. This is the most widely used system,

and enables masks to be prepared at the same appointment as the planning CT. In centres using surface guided systems, open-face mask immobilisation may be considered to improve patient comfort and positioning accuracy, especially in claustrophobic patients. A flat position with the head in neutral is the most widely accepted practice as it is the most comfortable for the patient. A CT scan should be obtained with a maximum of 2 mm slice thickness from the vertex to the lower border of the C3 vertebral body. The CT simulation is then fused with post-operative contrast-enhanced MRI to aid target delineation. Postoperative MRI scans are generally obtained within 72 hours of surgery so an additional scan is required around the time of CT simulation usually applying a limited MR protocol (see next section). For all patients, a new MRI is recommended within 2 weeks prior to the RT start date due to the high risk of tumor increase or resection cavity volume changes. A new MRI is mandatory for patients who underwent subtotal or partial resection. If MRI cannot be obtained or is contraindicated, intravenous contrast should be administered during the planning CT scan to help identify residual disease. If amino acid PET/CT or PET/MRI is used to provide additional information for target definition, the same maximum interval of two weeks between imaging and RT start date is advised.

Image registration is an important step of the treatment planning process. Performing MRI in the treatment position with an immobilisation mask could reduce errors due to non-rigid tissue deformation and uncertainties related to image registration; however, similar high registration accuracy can be obtained using planning CT and MR images with a thin (1 mm) slice thickness while maintaining the head and neck in a neutral position. Registration between MRI and CT should be carefully reviewed; in the presence of different degrees of head extension, registration accuracy can be increased by using the region of interest instead of the whole head. Alternatively, if treatment is to be delivered on a hybrid MR linear accelerator, an MRI-only process may be considered [6].

### Imaging techniques

Target delineation should be performed using contrast-enhanced 3D T1-weighted and T2/FLAIR sequences (3D sequences can be useful in cases of residual non-enhancing tumor). The MRI protocol should provide adequate image quality and spatial resolution [7]. However, caution should be advocated when using T2/FLAIR sequences for planning purposes. First, these signals are not specific, and may represent oedema, inflammation, postoperative ischemic changes or gliosis, rather than tumour infiltration. They can also fluctuate substantially over short time periods depending on tumour mass-effect, postoperative oedema and steroid dose. Second, using the entire T2/FLAIR hyperintense signal to define the CTV (if not using a sequential reduced boost volume) often translates into a large target volume that might exceed the tolerance of the normal brain. Nevertheless, T2/FLAIR signal changes may be helpful in identifying regions of suspected tumour infiltration. T2/FLAIR signal abnormalities associated with tumour infiltration include infiltration of the cortex or deep grey nuclei, mass effect (as determined by gyral thickening and sulcal effacement), ventricular compression and/or thickening of the corpus callosum. Oedema, in contrast, tends to follow natural white matter tracts, respects the cortex and is closer to CSF signal than tumour, which is more compact [8].

While the use of conventional MRI sequences (T1, T2, and FLAIR) permits definition of the volumetric boundaries of the tumour (i.e., structural imaging), perfusion- and diffusion-weighted MRI can add information about regional blood volume and microstructural architecture. MR spectroscopy may provide additional molecular and metabolic information. However, the roles of functional and metabolic MR imaging in target delineation

of glioblastoma remain ill-defined and currently these modalities should only be used within the framework of prospective trials and are not recommended for routine delineation of glioblastoma.

In addition to MRI, metabolic PET imaging is increasingly entering clinical practice. In contrast to [<sup>18</sup>F]-2-fluoro-2-deoxy-D-glucose (FDG), which is frequently used for staging of extracranial cancers, radiolabeled amino acids exhibit low uptake in normal brain, enabling improved delineation of brain tumours, particularly gliomas. Frequently used amino acid tracers are [<sup>11</sup>C methyl]-L methionine (MET), O (2 [<sup>18</sup>F] fluoroethyl)-L tyrosine (FET), 3,4 dihydroxy 6 [<sup>18</sup>F] fluoro-L phenylalanine (FDOPA), and anti-1-amino-3-[<sup>18</sup>F]fluorocyclobutane-1-carboxylic acid (fluciclovine). An important feature of these tracers is their ability to cross the intact blood-brain barrier, mostly via the transport system L for large neutral amino acids; this is particularly helpful for delineation of glioma regions that are non-enhancing on MRI [9]. These tracers may therefore be suitable for RT planning. The panel agreed that the current evidence supports the use of FET PET as a valuable additional tool for target delineation (Delphi consensus, 73%) while acknowledging that it is still under investigation and that logistical and financial factors may limit its use in routine practice.

In terms of their ability to define metabolically active tumour volumes, the amino acid PET tracers MET, FET, and FDOPA appear to be similar [10–12]. Furthermore, previous reports provide additional evidence for the value of FET PET [13–18] and MET PET [11] in target volume delineation and as prognostic biomarkers [19].

If used, the GTV (PET) should be auto-contoured in three dimensions, with tumour tissue defined by uptake above a threshold of 1.6–1.8 of mean SUV (standardized uptake value) in the background region-of-interest (ROI) (Delphi agreement 90%). The recommended threshold value is derived from a biopsy-controlled study in glioma patients in which a lesion-to-brain ratio of 1.6 provided the best separation of tumoural from peritumoural tissue [20]. Other centres use a threshold of 1.8 × background activity for estimation of the biological tumour volume (BTV) [21]. To increase specificity, PET scans should be obtained at least two weeks after neurosurgery (Delphi agreement, 90%). Review and manual editing with respect to the MRI is required and should be performed by a physician with nuclear medicine experience.

The advent of hybrid PET/MR scanners allows simultaneous acquisition such that amino acid PET, conventional and advanced MRI sequences (e.g., perfusion-weighted MRI) can easily be acquired in a single session. Besides optimizing co-registration of brain images, this technique increases convenience for patients by reducing scanning time and avoiding exposure to the additional radiation doses associated with PET/CT. Of note, however, MRI-based attenuation correction may be challenging [22].

#### General target delineation strategy

Although the European Organization for Research and Treatment of Cancer (EORTC) and the Radiotherapy and Oncology Group (RTOG) have adopted different approaches to delineating target volumes in glioblastoma, both groups have previously recommended a volumetric GTV expansion of 2 cm to generate the CTV. This margin was applied to encompass areas of potential microscopic tumour infiltration, and was adjusted to respect anatomical borders, as reported in our previous glioblastoma target delineation guideline [23]. In Europe, where RT is typically delivered in a single phase and the GTV was defined as the resection cavity plus any residual enhancing tumour on contrast-enhanced T1-weighted MRI, this approach is based largely on data showing that more than 80% of tumour recurrences occur within 2 cm of the GTV [24–31].

More recently, retrospective and prospective studies using reduced GTV-to-CTV margins of 0.5–1.5 cm to treat glioblastoma

with either conventionally fractionated or hypofractionated radiation schedules have shown overall survival, progression-free survival times and recurrence patterns similar to those observed in studies applying current target delineation recommendations [32–38]. Table 1 provides a summary of analyses of recurrence patterns. Indeed, one small randomised trial (N = 50) suggested improved survival and reduced toxicity when smaller margins were applied [39], although imbalances in patient characteristics and missing molecular information severely limits its interpretation. With the aim of maintaining treatment efficacy while limiting the risk of treatment-related neurocognitive toxicity, a reduction of GTV-to-CTV margin to 1.5 cm is recommended (90% agreement on Delphi) and the following target volume approach is proposed:

- In resected tumours, GTV delineation should be based on the resection cavity (if present) plus any residual enhancing tumour on contrast-enhanced T1 weighted MRI, without inclusion of peri-tumoural oedema. GTV should include all postoperative contrast-enhancing areas; however, some regions of contrast enhancement may represent post-surgical infarction or gliosis. These areas may be excluded from the GTV after careful review of pre- and immediate post-resection MRI scans.
- Although there are no data to suggest that inclusion of perifocal oedema in the target volume improves outcomes, T2/FLAIR changes may represent areas of tumour infiltration, as described in the imaging section and the latest ‘RANO resect’ report [40]. Preoperative T2/FLAIR can also help to distinguish residual tumour margins from postoperative vascular changes or oedema (Fig. 2). Distinguishing infiltrating non-enhancing tumour from oedema on T2/FLAIR can be challenging. The expert panel agreed that it is not necessary to include all T2/FLAIR signal abnormality where these are felt to represent oedema. It was agreed that if changes were felt to represent non-enhancing tumour they should be encompassed in the CTV. However, based on currently available evidence, no consensus could be reached regarding the margin that should be added to the T2/FLAIR volume. Experts on the panel recommended margins ranging from 0 – 15 mm.
- The use of perfusion- and diffusion-weighted MRI and amino acid PET tracers MET, FET, and FDOPA may help to identify areas of tumour infiltration beyond conventional MRI, and may specifically be helpful to define suspected non-enhancing tumour [41]. Although PET is not part of standard imaging for target delineation of glioblastoma, its use is recommended based on results from some early phase clinical trials, and the available data support its use to improve target delineation. While there was insufficient agreement to recommend changes in margins when amino acid PET is used (Delphi: 64% agreement), it was agreed that FET PET may in the future prove to be useful in reducing CTV margins [42]. As an example, the WHO 2021 classification identifies a subgroup of diffuse gliomas that should be treated as glioblastomas according to their molecular profile, even in the absence of typical histological characteristics, such as microvascular proliferation or necrosis [43,44]. Specifically, IDH-wildtype diffuse astrocytic tumours without mutations in histone H3 genes that exhibit one or more of three genetic markers (*TERT* promoter mutation, *EGFR* gene amplification, combined gain of entire chromosome 7 and loss of entire chromosome 10 [+7/–10]) should now be classified as glioblastoma [45]. Because most of these tumours appear as non-enhancing lesions on MRI, GTV should include the resection cavity plus any residual tumour visible as either contrast-enhancing on T1-weighted or hyperintense on T2/FLAIR MRI.
- The Clinical Target Volume (CTV) is defined as the GTV plus a margin to account for microscopic spread. Based on studies of recurrence pattern and tumour infiltration (see above),

**Table 1**

Selected publications relevant to target delineation of glioblastoma with focus on progression-free survival and/or recurrence pattern analyses.

Authors	No pts	Study	GTV	CTV	PTV	Dose [Gy]/fx	Recurrence pattern	mPFS, 95% CI [months]	mOS, 95% CI [months]
Gebhart BJ [32]	95	retrospective	first phase: T1 enhancing and non-enhancing tumour volume (T2 or FLAIR) boost: T1 enhancing tumour volume	GTV <sub>1,2</sub> + 5 mm	CTV <sub>1,2</sub> + 3–5 mm	46/23 14/7	81% in-field 6% marginal 28% distant	8 (3–46)	NR
Azoulay M [34]	30	ph 1/2	tumour resection cavity, residual enhancing tumour, and nodular non-enhancing tumour	GTV + 5 mm	CTV + 0 mm	25/5 30/5 35/5 40/5	NR	8.2 (4.6–10.5)	14.8 (10.9–19.9)
Navarria P [33]	164	PSM	tumour resection cavity + residual enhancing tumour	GTV + 0 mm	CTV + 5 mm	60/15 60/30	NR	10 (8.2–11.8) 12.3 (8.7–15.9)	16.7 (14.5–18.9) 17.9 (16–19.9)
Kumar N [39]	50	rand ph 2	RTOG protocol tumour resection cavity + residual enhancing tumour MDACC protocol tumour resection cavity + residual enhancing tumour	Initial phase GTV + oedema + 20 mm boost GTV + 25 mm	CTV + 5 mm CTV + 5 mm CTV + 5 mm	40/20 20/10 40/20 20/10	87% in-field* 12.5% marginal 0% distant 87% in field* 6.2% marginal 6.2% distant	6.1 8.8	12 17
Brown PD [57]	67	rand ph 2	tumour cavity and any residual T1 tumour enhancement	GTV + 20 mm	CTV + 3–5 mm GTV + 3–5 mm	50/60 /30 IMRT 50/60 /30 protons	NR	8.9 6.6	21.2 24.5
Tu Z [68]	68	retrospective	tumour resection cavity + residual enhancing tumour	GTV + 20 mm	CTV + 5 mm	60/30	100% within 2 cm from GTV, 94.8% within 1 cm	7 (1–78)	13 (3–92)
Zheng L [69]	55	retrospective	tumour resection cavity + residual enhancing tumour	GTV + 10 mm GTV + 20 mm	CTV1 + 3 mm CTV2 + 3 mm	60/30 54/30	44pts central 2pts in-field 1pt marginal 1pt distant	7	17.7
Perry JR [36]	562 (elderly)	rand ph 3	tumour resection cavity + residual enhancing tumour	GTV + 15 mm	CTV + 5 mm	40/15	NR	5.3 RT + TMZ 3.9 RT	9.3 RT + TMZ 7.6 RT
Guram K [35]	267	retrospective	first phase: T1 enhancing and non-enhancing tumour volume (T2 or FLAIR) boost: T1 enhancing tumour volume	GTV + 15 mm	GTV <sub>1,2</sub> + 10 mm GTV <sub>1,2</sub> + 4 mm GTV + 2–3 cm	45/25 16.2/9	NR	10.7 10.2	19.1 19.3
<b>Amino acid PET guided approaches</b>									
Fleischmann DF [42]	36	retrospective	Tumour cavity and any residual T1 enhancement/ FET-PET based biological tumour volume	GTV + BTV + 15 mm GTV + 20 mm	CTV + 3 mm CTV + 3 mm	60/30 60/30	34 in-field* 2 out of field 0 marginal 34 in-field* 2 out of field 0 marginal	NR	NR
Laack NN [70]	75	ph 2	surgical cavity plus any residual CE, metabolic target volume (MTV) on DOPA-PET	GTV + 10 mm	CTV + 3 mm GTV + 3 mm	60/30 76/30	NR	8.8	16
Pessina F [71]	93	ph 2	surgical cavity plus the residual tumour and MET-PET uptake	GTV + 0 mm	GTV + 5 mm	60/15	NR	10	16

**Legend.**

\*including central recurrences.

#recurrence patterns evaluation.

\*\* <sup>18</sup>F-FET-PET employed for recurrence pattern analysis.

PSM = propensity score matched analysis.

NR = not reported.

fx = fraction.

ph = phase.

rand = randomised.

TMZ = temozolomide.





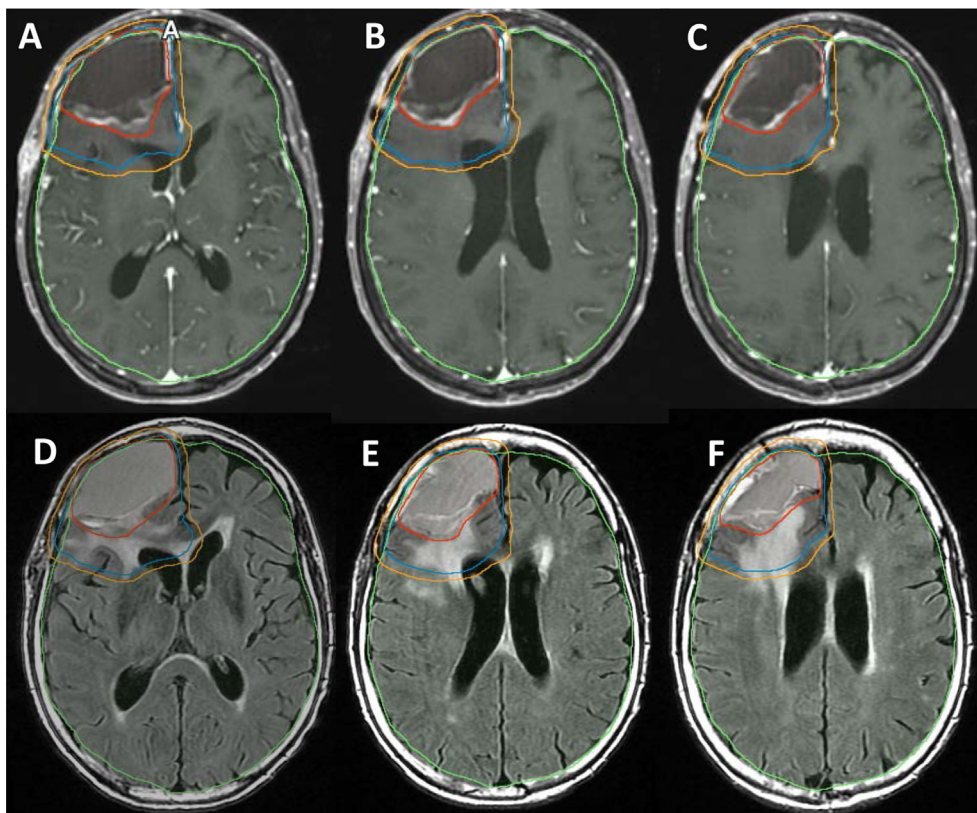

**Fig. 1. A-F:** 65 year old patient with a right frontal glioblastoma. The GTV (red contour) was expanded by 1.5 cm to generate the CTV (blue contour) and constrained at anatomical barriers (bone, falx), whereas no correction was applied at the genu corporis callosi. No further CTV expansion was applied and the FLAIR abnormalities visible in the right frontal lobe were not included (panels E, F). The PTV (orange) was generated by a 3 mm geometric expansion of the CTV (orange).

15 mm is the recommended margin to be applied in all directions of likely tumour spread. While preliminary studies have suggested that inclusion within the CTV of glioma stem cell niches in the subventricular zones might improve outcomes [46], additional clinical studies are needed to validate this hypothesis. There is currently consensus that the subventricular zone should not be intentionally included in the CTV (Delphi: 82% voted against inclusion). Margins should be reduced at anatomical barriers such as the skull (0 mm, using bone window), ventricles (5 mm), falx (0 mm), tentorium cerebelli (0 mm), visual pathways/optic chiasm and brainstem (each 0 mm), provided the tumour is distant from the white matter tracts extending to these regions (e. g. midbrain) (Delphi consensus: 91%; Fig. 1). No margin reduction should be applied at the corpus callosum, cerebral and cerebellar peduncles. In 'molecularly defined' glioblastomas, similar margins should be applied in the range of 10–15 mm; however, the optimal GTV-to-CTV margin strategy for these tumours needs to be better defined in future studies.

#### Organs at risk

Critical organs at risk (OAR) that should be delineated as a minimum requirement include the optic nerves, optic chiasm, eyes, lenses, brain and brainstem, all of which should be taken into consideration during the planning process and might result in compromised PTV coverage. Non-critical OARs may include the cochleas, lacrimal glands, pituitary gland, hypothalamus and hippocampi. For these latter structures, dose constraints may be used as guidance during plan optimisation, but explicit PTV compromise is dis-

couraged unless critical dose constraints cannot otherwise be met, such as for the brainstem or optical system.

Hippocampal sparing has received considerable attention recently, but neurocognition data to support its use when planning radiotherapy for glioblastoma patients is currently lacking. Bilateral dose-sparing of uninvolved hippocampi was reported to be safe in a large cohort study [47]. In a small prospective observational study of 18 adult patients with benign or low-grade brain tumours treated with conventionally fractionated stereotactic radiotherapy, Gondi and colleagues [15] produced a dose-response model where 2 Gy per fraction equivalent doses greater than 7.3 Gy to 40% of the bilateral hippocampi volume were associated with long-term memory impairment when comparing formal neurocognitive testing at 18 months follow-up to baseline. The model was rather uncertain, however, and interpreting 7.3 Gy as a 'hard' threshold is not supported. Nonetheless, a consensus was reached in the group that, while ipsilateral sparing should be discouraged, contralateral hippocampal dose reduction was acknowledged as being of potential value as long as target coverage was preserved (level of agreement: 91%).

Contouring of OAR should follow the Global Harmonisation Group (GHG) consensus guidelines [48]. In addition to the GHG delineation guidance for the brain, it is recommended to subtract the GTV from the brain OAR contour for proper dosimetric assessment (level of agreement: 91%). Although no evidence based recommendation for a brain dose constraint exists, the use of dose objectives for treatment plan optimization and assessment is encouraged, e.g. mean brain dose, V30/40/45 Gy or equivalent uniform dose (EUD) with parameter  $a = 9$  [49]. For large or multifocal lesions, margins or prescription dose may be reduced according to experience and cumulative brain exposure, for example if V45Gy



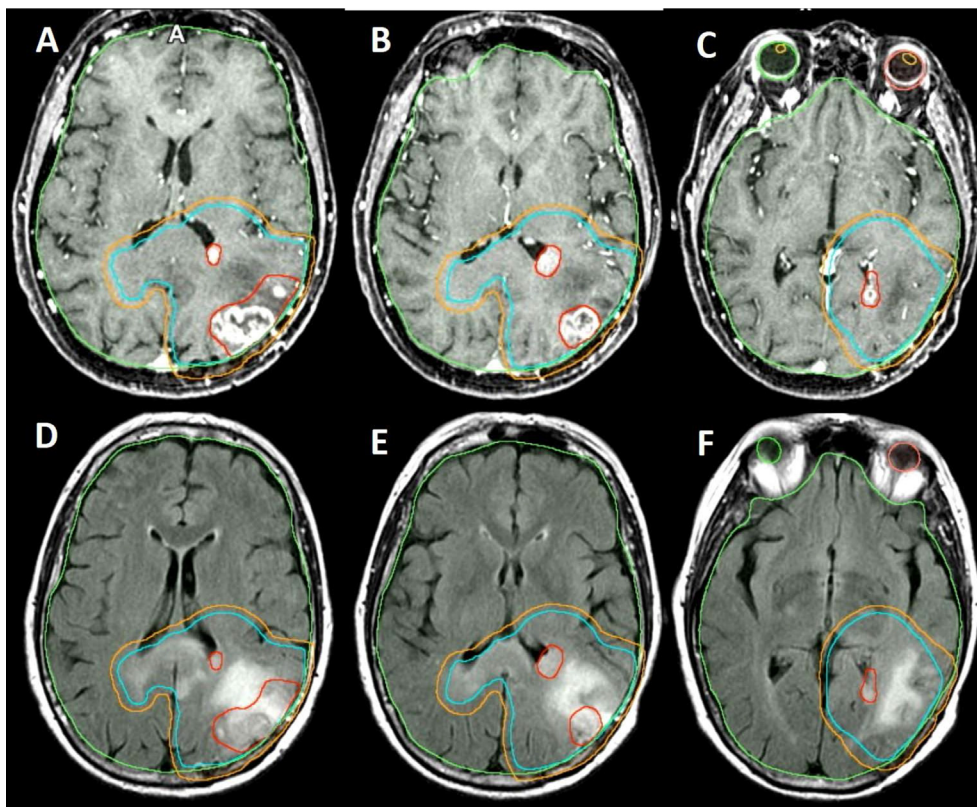

**Fig. 2. A-F:** 56 year old patient with a left occipito-parietal glioblastoma. The GTV (red contour) was expanded by 1.5 cm to generate the CTV and constrained at anatomical barriers (bone, falx). The CTV (blue contour) was enlarged to include the abnormalities of the splenium corporis callosi (thickening and hyperintensity in FLAIR sequence) that were suspicious of tumour infiltration (panels E, F). The PTV (orange) was generated by a 3 mm geometric expansion of CTV (blue). No further margins were applied after inclusion of FLAIR abnormalities.

(brain) is  $\geq 50\%$  [50] or CTV volume exceeds 350 cc (personal communication within expert panel, level of agreement: 80%). Some specific OAR considerations may be appropriate for the few patients treated with proton beam therapy [51].

Expansion of OARs to create a planning risk volume (PRV) for each OAR is encouraged, especially for the optic system and brainstem (level of agreement: 91%) and the margin should reflect the accuracy of daily set-up. Nevertheless, there is no robust data to transfer current OAR constraints directly to their respective PRV, i.e. the experts would accept higher doses to the PRV as compared to the OAR hard constraint.

#### PTV margin concepts

The PTV should take into account geometric uncertainties of treatment delivery, CT-slice thickness including CT-MRI fusion, patient setup, IGRT and radiation delivery precision. Thermoplastic mask systems in combination with daily IGRT are recommended, along with 6D corrections (translations and rotations) if available. Surface imaging has shown promise as a tool for replacing closed-faced masks with open-faced masks, both for improved patient comfort and real-time motion monitoring of the patient to ensure treatment accuracy. Surface-guided radiotherapy in combination with X-ray imaging has shown sub-millimetric accuracy in several studies [52]. The definitive CTV-PTV margin should be based on the institutional fixation technique and local quality assurance measurements [53,54]. Ideally, each department should audit their set up results and apply the margin indicated by the data. As a guide, daily IGRT and modern treatment machines enable PTV margin reduction in order to spare surrounding normal tissue. A PTV margin of 3 mm is recommended (Delphi: strong consensus,

100%), but 2–5 mm is acceptable depending on the respective IGRT program. Use of a 2 mm PTV margin, daily IGRT and VMAT produced similar progression-free (PFS) and overall survival (OS) to 3D-CRT and wide margins in a large cohort of glioblastoma patients, suggesting that a margin of 2 mm may be adequate at some institutions [47].

#### Planning details and treatment delivery

While 3D-CRT has for many years been a standard technique for glioblastoma treatments, IMRT/VMAT is increasingly being used to achieve superior high-dose conformity around the PTV. IMRT/VMAT can provide superior solutions for tumours in close proximity to critical OARs such as the brainstem or optic system (e.g. temporal or insular tumours), or which have irregular shapes [55,56]. VMAT is generally preferred to fixed-field IMRT techniques because it combines similar or better conformality with faster planning and delivery. GTV and CTV target delineation should not be influenced by the radiation technique used (3D-CRT, fixed-field IMRT or VMAT), the type of fractionation (standard versus hypofractionation), or the use of concurrent chemotherapy. Since particle therapy has not been proven to be superior to IMRT, the panel does not recommend its use in primary glioblastoma treatment (agreement 100%) [57].

Radiation dose prescription and planning should be performed according to ICRU guidelines (ICRU50, 62 and 83 reports). Prescription to the reference point should ensure that at least 95% of the PTV is encompassed by the 95% isodose surface, that the median dose to the PTV is close to the prescription dose, and that the D2% should be less than 107% (Delphi: strong agreement, 90%). Meeting hard constraints for critical OARs (e.g. brainstem and chi-

asm) necessitates compromise of the PTV dose coverage. In terms of radiation exposure of OAR, the recommendations from the current best-practice parameters should be followed (see Table 2). The best dosimetry is usually achieved with at least two coplanar or (often preferably) non-coplanar VMAT arcs [58]. There may be a future role for online MR-guided radiotherapy which enables detection of anatomical changes during therapy and may enable the use of protocols with adapted fractionation and/or margins, but evidence on these issues is currently insufficient and it remains an area of research [59–61].

**Fractionation**

The gold standard fractionation scheme for fit, younger patients is a dose of 60 Gy delivered in 30 fractions of 2 Gy each with concurrent daily oral temozolomide [62]. In the NORDIC trial [63] of patients aged 60 years and above, those treated with 60 Gy experienced inferior outcomes than those treated with a shorter, hypofractionated regimen. In frail/elderly patients (>65–70 years) or those with poor prognosis, hypofractionated schedules are appropriate, such as 40.05 Gy delivered in 15 fractions of 2.67 Gy [36,64] or 34 Gy in 10 fractions of 3.4 Gy [63,64], with the goal of completing treatment in 2–3 weeks. Alternatively, a shorter fractionation schedule of 25 Gy in 5 fractions may be considered for elderly and/or frail patients with smaller tumours [62].

**Conclusions**

More accurate and precise target delineation guidelines for glioblastoma should help to promote standardisation and uniformity (see Figs. 1 and 2 for two example cases, with additional images within the supplementary material and a flowchart in Fig. 3). Currently, while some aspects of the delineation technique are evidence based [65,66], many arise from consensus practice. Alternative research methods, including the use of large image data sets and machine learning technologies, are currently being explored with a view to optimising target delineation. These meth-

**Table 2**

Selected OAR dose limits for glioblastoma patients receiving conventional dose and fractionation RT - individual adaptation may be necessary according to the clinical situation. Some experts advocate the use of PRVs (mainly in critical serial structures such as chiasm or brainstem) applying the constraints mentioned below, others do not. \*Most protocols allow ipsilateral cochlea to receive 60 Gy rather than compromise dose. \*\*according to the EORTC 1709 trial <https://clinicaltrials.gov/ct2/show/NCT03345095> and respective RTQA recommendations. \*\*\*more than 1 cc rather discouraged. ALARA – as low as reasonably achievable.

OAR	Objective(s)
<b>BRAINSTEM</b>	D ≤ 54 Gy [72] D <sub>0.03cc</sub> ≤ 56 Gy** 1–10 cc*** < 59 Gy (periphery) [72] Surface D <sub>0.03cc</sub> ≤ 60 Gy [73]** Interior D <sub>0.03cc</sub> ≤ 54 Gy [73]
<b>CHIASM</b>	D <sub>max</sub> < 55 Gy [72] D <sub>0.03cc</sub> ≤ 55 Gy [73]**
<b>COCHLEA</b>	Ideally one side mean < 45 Gy [74] ALARA
<b>EYES</b>	Macula < 45 Gy [75] Eye balls D <sub>max</sub> ≤ 40 Gy** (low priority)
<b>LACRIMAL GLANDS</b>	D <sub>max</sub> < 40 Gy [76] Mean ≤ 25 Gy [73] ALARA
<b>LENS</b>	Ideally < 6 Gy Max 10 Gy [76]
<b>OPTIC NERVES</b>	D <sub>max</sub> ≤ 54 Gy [77] D <sub>max</sub> < 55 Gy [72]
<b>PITUITARY</b>	D <sub>0.03cc</sub> ≤ 56 Gy** D <sub>max</sub> < 50 Gy [78] ALARA

ods require validation in prospective trials before being adopted into clinical practice [67].

While recognising that there is a range of approaches to defining the target volume in glioblastoma patients, the ESTRO-EANO guideline committee proposes the following pragmatic algorithm. Changes from the previous ESTRO-ACROP guideline [23] are listed in Table 3:

- Immobilisation with a thermoplastic mask system; planning CT with 1–2 mm slice thickness
- Fusion with postoperative MRI (+/- novel MRI sequences) acquired within two weeks of the RT start date; postoperative MRI within 72 h after surgery can be used for assessment of



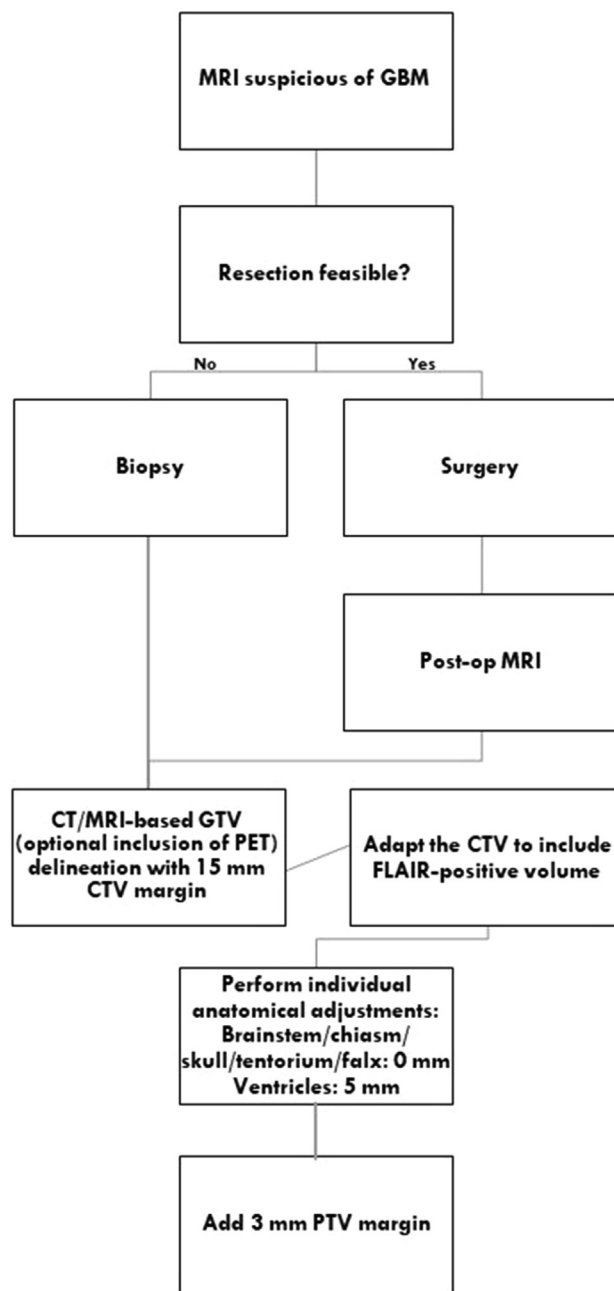

**Fig. 3.** Flowchart illustrating how to delineate CTV and PTV: FLAIR-positive tumour should be distinguished from vasogenic oedema, and should be included with a variable margin (no consensus has been reached, dependent on clinical case and whether differentiation from oedema feasible).



**Table 3**  
Changes from previous guideline.

Topic	Guideline 2016	Current guideline
GTV	Cavity + contrast-enhanced T1	Cavity + T1 contrast enhancement, optionally PET-based BTV, or FLAIR alteration clearly visualized as tumour
Role of FLAIR	Optional inclusion of oedema	Exclude vasogenic oedema, if FLAIR indicates presence of non contrast-enhancing tumour, include with variable/no margin
Role of PET	Lack of definite evidence	Amino acid PET is a valuable tool for target delineation
CTV margin	20 mm	15 mm
PTV margin	3–5 mm, audit own IGRT capabilities	3 mm advised
Anatomical adaptations	falx/tentorium 5 mm	falx/tentorium 0 mm
Histology	Classical glioblastoma	Novel WHO 2021 classification, molecular types considered as well

extent of resection and preoperative MRI may help with interpretation of postoperative images and provide information on pre-operative tumour extent.

- GTV defined as T1 contrast-enhancing tumour (for biopsy only patients) and/or resection cavity plus residual contrast-enhancing tumour, if present
- A 15 mm margin around the GTV should be applied in three dimensions to generate the CTV, edited to take account of anatomical barriers to tumour spread
- Inclusion of T2 abnormalities (oedema) within CTV is not advised
- Non-enhancing areas may represent a component of glioblastoma, as defined in the new WHO brain tumour classification; in such cases, consideration should be given to including regions of high T2/FLAIR signal intensity within the GTV in addition to contrast enhancing tumour, and to adapting or decreasing GTV to CTV margins
- CTV to PTV margin is department-specific based on measured patient relocation accuracy and other unavoidable errors. It is determined by the accuracy of the fixation system and setup verification. In the absence of department values, 3 mm is advised and this can be reduced if regular, high precision IGRT techniques are employed.
- The standard dose in good performance adult patients is 60 Gy in 2 Gy fractions; for elderly patients a hypofractionated schedule should be regarded as current standard (using the same CTV/PTV definitions).

### Preparation of the guideline

The guideline was prepared following the ESTRO SOP for guidelines and is an expert guideline. The writing committee consisted of the following experts: MN and GM coordinated the guideline panel and drafted the manuscript. NA, CB, MB, AC, SCE, FJL, PN, PMAR and UR were part of the expert panel, took part in the modified Delphi process and participated in the preparation of the manuscript. NG, MvdB and MW were EANO liaison persons and contributed neuro-oncological input/imaging paragraphs. All authors read and approved the final manuscript. The reviewing of the guideline was performed by Neil Burnet, Vinai Gondi, and Jonathan Yang - their advice is highly appreciated.

### Guideline update

This guideline is planned to be updated within a 4 years-time frame unless there are fundamental scientific changes which require an earlier update. Amendments will be made if changes are minor but of clinical significance.

### Disclaimer

ESTRO cannot endorse all statements or opinions made on the guidelines. Regardless of the vast professional knowledge and scientific expertise in the field of radiation oncology that ESTRO possesses, the Society cannot inspect all information to determine the truthfulness, accuracy, reliability, completeness or relevancy thereof. Under no circumstances will ESTRO be held liable for any decision taken or acted upon as a result of reliance on the content of the guidelines.

The component information of the guidelines is not intended or implied to be a substitute for professional medical advice or medical care. The advice of a medical professional should always be sought prior to commencing any form of medical treatment. To this end, all component information contained within the guidelines is done so for solely educational and scientific purposes. ESTRO and all of its staff, agents and members disclaim any and all warranties and representations with regards to the information contained on the guidelines. This includes any implied warranties and conditions that may be derived from the aforementioned guidelines.

### Declaration of Competing Interest

The authors declare that they have no known competing financial interests or personal relationships that could have appeared to influence the work reported in this paper.

### Appendix A. Supplementary material

Supplementary data to this article can be found online at <https://doi.org/10.1016/j.radonc.2023.109663>.

### References

- [1] Weller M, van den Bent M, Preusser M, Le Rhun E, Tonn JC, Minniti G, et al. EANO guidelines on the diagnosis and treatment of diffuse gliomas of adulthood. *Nat Rev Clin Oncol* 2021;18:170–86.
- [2] Keime-Guibert F, Chinot O, Taillandier L, Cartalat-Carel S, Frenay M, Kantor G, et al. Radiotherapy for glioblastoma in the elderly. *N Engl J Med* 2007;356:1527–35.
- [3] Walker MD, Green SB, Byar DP, Alexander Jr E, Batzdorf U, Brooks WH, et al. Randomized comparisons of radiotherapy and nitrosoureas for the treatment of malignant glioma after surgery. *N Engl J Med* 1980;303:1323–9.
- [4] Kristiansen K, Hagen S, Kollevold T, Torvik A, Holme I, Nesbakken R, et al. Combined modality therapy of operated astrocytomas grade III and IV. Confirmation of the value of postoperative irradiation and lack of potentiation of bleomycin on survival time: a prospective multicenter trial of the Scandinavian Glioblastoma Study Group. *Cancer* 1981;47:649–52.
- [5] Swennen MH, Bromberg JE, Witkamp TD, Terhaard CH, Postma TJ, Taphoorn MJ. Delayed radiation toxicity after focal or whole brain radiotherapy for low-grade glioma. *J Neurooncol* 2004;66:333–9.
- [6] Tseng CL, Stewart J, Whitfield G, Verhoeff JJC, Bovi J, Soliman H, et al. Glioma consensus contouring recommendations from a MR-Linac International



- Consortium Research Group and evaluation of a CT-MRI and MRI-only workflow. *J Neurooncol* 2020;149:305–14.
- [7] Ellingson BM, Bendszus M, Boxerman J, Barboriak D, Erickson BJ, Smits M, et al. Consensus recommendations for a standardized Brain Tumor Imaging Protocol in clinical trials. *Neuro Oncol* 2015;17:1188–98.
- [8] Wen PY, Macdonald DR, Reardon DA, Cloughesy TF, Sorensen AG, Galanis E, et al. Updated response assessment criteria for high-grade gliomas: response assessment in neuro-oncology working group. *J Clin Oncol* 2010;28:1963–72.
- [9] Langen KJ, Galldiks N, Hattingen E, Shah NJ. Advances in neuro-oncology imaging. *Nat Rev Neurol* 2017;13:279–89.
- [10] Becherer A, Karanikas G, Szabó M, Zettinig G, Asenbaum S, Marosi C, et al. Brain tumour imaging with PET: a comparison between [18F]fluorodopa and [11C]methionine. *Eur J Nucl Med Mol Imaging* 2003;30:1561–7.
- [11] Grosu AL, Astner ST, Riedel E, Nieder C, Wiedenmann N, Heinemann F, et al. An interindividual comparison of O-(2-[18F]fluoroethyl)-L-tyrosine (FET)- and L-[methyl-11C]methionine (MET)-PET in patients with brain gliomas and metastases. *Int J Radiat Oncol Biol Phys* 2011;81:1049–58.
- [12] Kratochwil C, Combs SE, Leotta K, Afshar-Oromieh A, Rieken S, Debus J, et al. Intra-individual comparison of <sup>18</sup>F-FET and <sup>18</sup>F-DOPA in PET imaging of recurrent brain tumors. *Neuro Oncol* 2014;16:434–40.
- [13] Niyazi M, Geisler J, Siefert A, Schwarz SB, Ganswindt U, Garny S, et al. FET-PET for malignant glioma treatment planning. *Radiother Oncol* 2011;99:44–8.
- [14] Rieken S, Habermehl D, Giesel FL, Hoffmann C, Burger U, Rief H, et al. Analysis of FET-PET imaging for target volume definition in patients with gliomas treated with conformal radiotherapy. *Radiother Oncol* 2013;109:487–92.
- [15] Weber DC, Zilli T, Buchegger F, Casanova N, Haller G, Rouzaud M, et al. [(18)F] Fluoroethyltyrosine- positron emission tomography-guided radiotherapy for high-grade glioma. *Radiat Oncol* 2008;3:44.
- [16] Gotz I, Grosu AL. [(18)F]FET-PET imaging for treatment and response monitoring of radiation therapy in malignant glioma patients - a review. *Front Oncol* 2013;3:104.
- [17] Galldiks N, Niyazi M, Grosu AL, Kocher M, Langen KJ, Law I, et al. Contribution of PET imaging to radiotherapy planning and monitoring in glioma patients - a report of the PET/RANO group. *Neuro Oncol* 2021;23:881–93.
- [18] Munk Af Rosenschold P, Costa J, Engelholm SA, Lundemann MJ, Law I, Ohlhues L, et al. Impact of [18F]-fluoro-ethyl-tyrosine PET imaging on target definition for radiation therapy of high-grade glioma. *Neuro Oncol* 2015;17:757–63.
- [19] Poulsen SH, Urup T, Grunnet K, Christensen IJ, Larsen VA, Jensen ML, et al. The prognostic value of FET PET at radiotherapy planning in newly diagnosed glioblastoma. *Eur J Nucl Med Mol Imaging* 2017;44:373–81.
- [20] Pauleit D, Floeth F, Hamacher K, Riemenschneider MJ, Reifenberger G, Müller HW, et al. O-(2-[18F]fluoroethyl)-L-tyrosine PET combined with MRI improves the diagnostic assessment of cerebral gliomas. *Brain J Neurol* 2005;128:678–87.
- [21] Jansen NL, Suchorska B, Wenter V, Eigenbrod S, Schmid-Tannwald C, Zwergal A, et al. Dynamic 18F-FET PET in newly diagnosed astrocytic low-grade glioma identifies high-risk patients. *J Nucl Med : Offic Publication, Soc Nucl Med* 2014;55:198–203.
- [22] Ladefoged CN, Law I, Anazodo U, St Lawrence K, Izquierdo-García D, Catana C, et al. A multi-centre evaluation of eleven clinically feasible brain PET/MRI attenuation correction techniques using a large cohort of patients. *Neuroimage* 2017;147:346–59.
- [23] Niyazi M, Brada M, Chalmers AJ, Combs SE, Erridge SC, Fiorentino A, et al. ESTRO-ACROP guideline “target delineation of glioblastomas”. *Radiother Oncol : J Eur Soc Therap Radiol Oncol* 2016;118:35–42.
- [24] Chang EL, Akyurek S, Avalos T, Rebuena N, Spicer C, Garcia J, et al. Evaluation of peritumoral edema in the delineation of radiotherapy clinical target volumes for glioblastoma. *Int J Radiat Oncol Biol Phys* 2007;68:144–50.
- [25] Oppitz U, Maessen D, Zunterer H, Richter S, Flentje M. 3D-recurrence-patterns of glioblastomas after CT-planned postoperative irradiation. *Radiother Oncol : J Eur Soc Therap Radiol Oncol* 1999;53:53–7.
- [26] Hochberg FH, Pruitt A. Assumptions in the radiotherapy of glioblastoma. *Neurology* 1980;30:907–11.
- [27] Wallner KE, Galicich JH, Krol G, Arbit E, Malkin MG. Patterns of failure following treatment for glioblastoma multiforme and anaplastic astrocytoma. *Int J Radiat Oncol Biol Phys* 1989;16:1405–9.
- [28] Gaspar LE, Fisher BJ, Macdonald DR, LeBer DV, Halperin EC, Schold Jr SC, et al. Supratentorial malignant glioma: patterns of recurrence and implications for external beam local treatment. *Int J Radiat Oncol Biol Phys* 1992;24:55–7.
- [29] Lee SW, Fraass BA, Marsh LH, Herbort K, Gebarski SS, Martel MK, et al. Patterns of failure following high-dose 3-D conformal radiotherapy for high-grade astrocytomas: a quantitative dosimetric study. *Int J Radiat Oncol Biol Phys* 1999;43:79–88.
- [30] Hess CF, Schaaf JC, Kortmann RD, Schabet M, Bamberg M. Malignant glioma: patterns of failure following individually tailored limited volume irradiation. *Radiother Oncol : J Eur Soc Therap Radiol Oncol* 1994;30:146–9.
- [31] Aydin H, Sillenberg I, von Lieven H. Patterns of failure following CT-based 3-D irradiation for malignant glioma. *Strahlenther Onkol : Organ Deutschen Rontgengesellschaft [et al]* 2001;177:424–31.
- [32] Gebhardt BJ, Döbelbower MC, Ennis WH, Bag AK, Markert JM, Fiveash JB. Patterns of failure for glioblastoma multiforme following limited-margin radiation and concurrent temozolomide. *Radiat Oncol* 2014;9:130.
- [33] Navarria P, Pessina F, Franzese C, Tomatis S, Perrino M, Cozzi L, et al. Hypofractionated radiation therapy (HFRT) versus conventional fractionated radiation therapy (CRT) for newly diagnosed glioblastoma patients: a propensity score matched analysis. *Radiother Oncol* 2018;127:108–13.
- [34] Azoulay M, Chang SD, Gibbs IC, Hancock SL, Pollom EL, Harsh GR, et al. A phase I/II trial of 5-fraction stereotactic radiosurgery with 5-mm margins with concurrent temozolomide in newly diagnosed glioblastoma: primary outcomes. *Neuro Oncol* 2020;22:1182–9.
- [35] Guram K, Smith M, Ginader T, Bodeker K, Pelland D, Pennington E, et al. Using Smaller-Than-Standard Radiation Treatment Margins Does Not Change Survival Outcomes in Patients with High-Grade Gliomas. *Pract Radiat Oncol* 2019;9:16–23.
- [36] Perry JR, Laperriere N, O’Callaghan CJ, Brandes AA, Menten J, Phillips C, et al. Short-course radiation plus temozolomide in elderly patients with glioblastoma. *N Engl J Med* 2017;376:1027–37.
- [37] Paulsson AK, McMullen KP, Peiffer AM, Hinson WH, Kearns WT, Johnson AJ, et al. Limited margins using modern radiotherapy techniques does not increase marginal failure rate of glioblastoma. *Am J Clin Oncol* 2014;37:177–81.
- [38] Minniti G, Tini P, Giraffa M, Capone L, Raza G, Russo I, et al. Feasibility of clinical target volume reduction for glioblastoma treated with standard chemoradiation based on patterns of failure analysis. *Radiother Oncol* 2022;181:109435.
- [39] Kumar N, Kumar R, Sharma SC, Mukherjee A, Khandelwal N, Tripathi M, et al. Impact of volume of irradiation on survival and quality of life in glioblastoma: a prospective, phase 2, randomized comparison of RTOG and MDACC protocols. *Neuro-Oncol Pract* 2020;7:86–93.
- [40] Karschnia P, Young JS, Dono A, Häni L, Sciortino T, Bruno F, et al. Prognostic validation of a new classification system for extent of resection in glioblastoma: a report of the RANO resect group. *Neuro Oncol* 2022.
- [41] Hayes AR, Jayamanne D, Hsiao E, Schembri GP, Bailey DL, Roach PJ, et al. Utilizing 18F-fluoroethyltyrosine (FET) positron emission tomography (PET) to define suspected nonenhancing tumor for radiation therapy planning of glioblastoma. *Pract Radiat Oncol* 2018;8:230–8.
- [42] Fleischmann DF, Unterrainer M, Schön R, Corradini S, Maihöfer C, Bartenstein P, et al. Margin reduction in radiotherapy for glioblastoma through (18)F-fluoroethyltyrosine PET? - a recurrence pattern analysis. *Radiother Oncol* 2020;145:49–55.
- [43] Brat DJ, Aldape K, Colman H, Holland EC, Louis DN, Jenkins RB, et al. cIMPACT-NOW update 3: recommended diagnostic criteria for “Diffuse astrocytic glioma, IDH-wildtype, with molecular features of glioblastoma, WHO grade IV”. *Acta Neuropathol* 2018;136:805–10.
- [44] Tesileanu CMS, Dirven L, Wijnga MMJ, Koekoek JAF, Vincent A, Dubbink HJ, et al. Survival of diffuse astrocytic glioma, IDH1/2 wildtype, with molecular features of glioblastoma, WHO grade IV: a confirmation of the cIMPACT-NOW criteria. *Neuro Oncol* 2020;22:515–23.
- [45] Louis DN, Perry A, Wesseling P, Brat DJ, Cree IA, Figarella-Branger D, et al. The 2021 WHO classification of tumors of the central nervous system: a summary. *Neuro Oncol* 2021;23:1231–51.
- [46] Lee P, Eppinga W, Lagerwaard F, Cloughesy T, Slotman B, Nghiemphu PL, et al. Evaluation of high ipsilateral subventricular zone radiation therapy dose in glioblastoma: a pooled analysis. *Int J Radiat Oncol Biol Phys* 2013;86:609–15.
- [47] Munk Af Rosenschold P, Law I, Engelholm S, Engelholm SA, Muhic A, Lundemann MJ, et al. Influence of volumetric modulated arc therapy and FET-PET scanning on treatment outcomes for glioblastoma patients. *Radiother Oncol : J Eur Soc Therap Radiol Oncol* 2019;130:149–55.
- [48] Mir R, Kelly SM, Xiao Y, Moore A, Clark CH, Clementel E, et al. Organ at risk delineation for radiation therapy clinical trials: Global Harmonization Group consensus guidelines. *Radiother Oncol : J Eur Soc Therap Radiol Oncol* 2020;150:30–9.
- [49] Niyazi M, Niemierko A, Paganetti H, Sohn M, Schapira E, Goldberg S, et al. Volumetric and actuarial analysis of brain necrosis in proton therapy using a novel mixture cure model. *Radiother Oncol : J Eur Soc Therap Radiol Oncol* 2020;142:154–61.
- [50] Fleischmann DF, Schön R, Corradini S, Bodensohn R, Hadi I, Hofmaier J, et al. Multifocal high-grade glioma radiotherapy safety and efficacy. *Radiat Oncol (London, England)* 2021;16:165.
- [51] Eekers DBP, Di Perri D, Roelofs E, Postma A, Dijkstra J, Ajithkumar T, et al. Update of the EPTN atlas for CT- and MR-based contouring in Neuro-Oncology. *Radiother Oncol* 2021;160:259–65.
- [52] Al-Hallaq HA, Cerviño L, Gutierrez AN, Havnen-Smith A, Higgins SA, Kügele M, et al. AAPM task group report 302: Surface-guided radiotherapy. *Med Phys* 2022;49:e82–e112.
- [53] Boda-Heggemann J, Walter C, Rahn A, Wertz H, Loeb I, Lohr F, et al. Repositioning accuracy of two different mask systems-3D revisited: comparison using true 3D/3D matching with cone-beam CT. *Int J Radiat Oncol Biol Phys* 2006;66:1568–75.
- [54] Rosenfelder NA, Corsini L, McNair H, Pennert K, Aitken A, Lamb CM, et al. Comparison of setup accuracy and intrafraction motion using stereotactic frame versus 3-point thermoplastic mask-based immobilization for fractionated cranial image guided radiation therapy. *Pract Radiat Oncol* 2013;3:171–9.
- [55] Lorentini S, Amelio D, Giri MG, Fellin F, Meliadi G, Rizzotti A, et al. IMRT or 3D-CRT in glioblastoma? a dosimetric criterion for patient selection. *Technol Cancer Res Treat* 2013;12:411–20.
- [56] Amelio D, Lorentini S, Schwarz M, Amichetti M. Intensity-modulated radiation therapy in newly diagnosed glioblastoma: a systematic review on clinical and

- technical issues. *Radiother Oncol : J Eur Soc Therap Radiol Oncol* 2010;97:361–9.
- [57] Brown PD, Chung C, Liu DD, McAvoy S, Grosshans D, Al Feghali K, et al. A prospective phase II randomized trial of proton radiotherapy vs intensity-modulated radiotherapy for patients with newly diagnosed glioblastoma. *Neuro Oncol* 2021;23:1337–47.
- [58] Munck Af Rosenschöld P, Engelholm S, Ohlhues L, Law I, Vogelius I, Engelholm SA. Photon and proton therapy planning comparison for malignant glioma based on CT, FDG-PET, DTI-MRI and fiber tracking. *Acta oncologica (Stockholm, Sweden)*. 2011;50:777–83.
- [59] Bernchou U, Arnold TST, Axelsen B, Klüver-Kristensen M, Mahmood F, Harbo FSG, et al. Evolution of the gross tumour volume extent during radiotherapy for glioblastomas. *Radiother Oncol : J Eur Soc Therap Radiol Oncol* 2021;160:40–6.
- [60] Corradini S, Alongi F, Andratschke N, Belka C, Boldrini L, Cellini F, et al. MR-guidance in clinical reality: current treatment challenges and future perspectives. *Radiat Oncol (London, England)* 2019;14:92.
- [61] Hassanzadeh C, Rudra S, Ma S, Brenneman R, Huang Y, Henke L, et al. Evaluation of interim MRI changes during limited-field radiation therapy for glioblastoma and implications for treatment planning. *Radiother Oncol : J Eur Soc Therap Radiol Oncol* 2021;158:237–43.
- [62] Roa W, Kepka L, Kumar N, Sinaika V, Matiello J, Lomidze D, et al. International atomic energy agency randomized phase III study of radiation therapy in elderly and/or frail patients with newly diagnosed glioblastoma multiforme. *J Clin Oncol* 2015;33:4145–50.
- [63] Malmstrom A, Gronberg BH, Marosi C, Stupp R, Frappaz D, Schultz H, et al. Temozolomide versus standard 6-week radiotherapy versus hypofractionated radiotherapy in patients older than 60 years with glioblastoma: the Nordic randomised, phase 3 trial. *Lancet Oncol* 2012;13:916–26.
- [64] Roa W, Brasher PM, Bauman G, Anthes M, Bruera E, Chan A, et al. Abbreviated course of radiation therapy in older patients with glioblastoma multiforme: a prospective randomized clinical trial. *J Clin Oncol* 2004;22:1583–8.
- [65] Cabrera AR, Kirkpatrick JP, Fiveash JB, Shih HA, Koay EJ, Lutz S, et al. Radiation therapy for glioblastoma: executive summary of an American Society for Radiation Oncology Evidence-Based Clinical Practice Guideline. *Pract Radiat Oncol* 2016;6:217–25.
- [66] Kruser TJ, Bosch WR, Badiyan SN, Bovi JA, Ghia AJ, Kim MM, et al. NRG brain tumor specialists consensus guidelines for glioblastoma contouring. *J Neurooncol* 2019;143:157–66.
- [67] Unkelbach J, Bortfeld T, Cardenas CE, Gregoire V, Hager W, Heijmen B, et al. The role of computational methods for automating and improving clinical target volume definition. *Radiother Oncol* 2020;153:15–25.
- [68] Tu Z, Xiong H, Qiu Y, Li G, Wang L, Peng S. Limited recurrence distance of glioblastoma under modern radiotherapy era. *BMC Cancer* 2021;21:720.
- [69] Zheng L, Zhou ZR, Yu Q, Shi M, Yang Y, Zhou X, et al. The definition and delineation of the target area of radiotherapy based on the recurrence pattern of glioblastoma after temozolomide chemoradiotherapy. *Front Oncol* 2020;10:615368.
- [70] Laack NN, Pafundi D, Anderson SK, Kaufmann T, Lowe V, Hunt C, et al. Initial results of a phase 2 trial of (18)F-DOPA PET-guided dose-escalated radiation therapy for glioblastoma. *Int J Radiat Oncol Biol Phys* 2021;110:1383–95.
- [71] Pessina F, Navarria P, Clerici E, Bellu L, Franzini A, Milani D, et al. Role of 11C Methionine Positron Emission Tomography (11CMETPET) for surgery and radiation therapy planning in newly diagnosed glioblastoma patients enrolled into a phase II clinical study. *J Clin Med* 2021;10.
- [72] Mayo C, Yorke E, Merchant TE. Radiation associated brainstem injury. *Int J Radiat Oncol Biol Phys* 2010;76:S36–41.
- [73] Lambrecht M, Eekers DBP, Alapetite C, Burnet NG, Calugaru V, Coremans IEM, et al. Radiation dose constraints for organs at risk in neuro-oncology; the European Particle Therapy Network consensus. *Radiother Oncol : J Eur Soc Therap Radiol Oncol* 2018;128:26–36.
- [74] Pan CC, Eisbruch A, Lee JS, Snorrason RM, Ten Haken RK, Kileny PR. Prospective study of inner ear radiation dose and hearing loss in head-and-neck cancer patients. *Int J Radiat Oncol Biol Phys* 2005;61:1393–402.
- [75] Parsons JT, Bova FJ, Fitzgerald CR, Mendenhall WM, Million RR. Radiation retinopathy after external-beam irradiation: analysis of time-dose factors. *Int J Radiat Oncol Biol Phys* 1994;30:765–73.
- [76] Jeganathan VS, Wirth A, MacManus MP. Ocular risks from orbital and periorbital radiation therapy: a critical review. *Int J Radiat Oncol Biol Phys* 2011;79:650–9.
- [77] Hoppe BS, Stegman LD, Zelefsky MJ, Rosenzweig KE, Wolden SL, Patel SG, et al. Treatment of nasal cavity and paranasal sinus cancer with modern radiotherapy techniques in the postoperative setting—the MSKCC experience. *Int J Radiat Oncol Biol Phys* 2007;67:691–702.
- [78] Pai HH, Thornton A, Katznelson L, Finkelstein DM, Adams JA, Fullerton BC, et al. Hypothalamic/pituitary function following high-dose conformal radiotherapy to the base of skull: demonstration of a dose-effect relationship using dose-volume histogram analysis. *Int J Radiat Oncol Biol Phys* 2001;49:1079–92.