



## ESTRO ACROP consensus recommendation on the target volume definition for radiation therapy of macroscopic prostate cancer recurrences after radical prostatectomy

Piet Dirix<sup>a,\*</sup>, Alan Dal Pra<sup>b,c</sup>, Vincent Khoo<sup>d</sup>, Christian Carrie<sup>e</sup>, Cesare Cozzarini<sup>f</sup>, Valérie Fonteyne<sup>g</sup>, Pirus Ghadjar<sup>h</sup>, Alfonso Gomez-Iturriaga<sup>i</sup>, Nina-Sophie Schmidt-Hegemann<sup>j</sup>, Valeria Panebianco<sup>k</sup>, Almudena Zapatero<sup>l</sup>, Alberto Bossi<sup>m</sup>, Thomas Wiegel<sup>n</sup>

<sup>a</sup> Department of Radiation Oncology, Iridium Network, Antwerp, Belgium

<sup>b</sup> Department of Radiation Oncology, University of Miami Miller School of Medicine, Miami, USA

<sup>c</sup> University of Bern, Bern University Hospital, Bern, Switzerland

<sup>d</sup> Department of Clinical Oncology, The Royal Marsden NHS Foundation Trust and Institute of Cancer Research, London, UK

<sup>e</sup> Radiotherapy Department, Leon Bérard Center, Lyon, France

<sup>f</sup> Department of Radiotherapy, IRCCS San Raffaele Scientific Institute, Milan, Italy

<sup>g</sup> Department of Radiotherapy-Oncology, Ghent University Hospital, Ghent, Belgium

<sup>h</sup> Department of Radiation Oncology, Charité – Universitätsmedizin Berlin, Corporate Member of Freie Universität Berlin and Humboldt-Universität zu Berlin, Germany

<sup>i</sup> Radiation Oncology, Biocruces Bizkaia Health Research Institute, Cruces University Hospital, Barakaldo, Spain

<sup>j</sup> Department of Radiation Oncology, University Hospital, LMU Munich, Germany

<sup>k</sup> Department of Radiological Sciences, Oncology and Pathology, Sapienza University of Rome, Rome, Italy

<sup>l</sup> Department of Radiation Oncology, La Princesa University Hospital, Health Research Institute Princesa, Madrid, Spain

<sup>m</sup> Radiation Oncology, Centre Charlebourg, La Garenne Colombe, France

<sup>n</sup> Department of Radiation Oncology, University Hospital Ulm, Ulm, Germany

### ARTICLE INFO

#### Keywords:

Prostate cancer  
Postoperative radiotherapy  
Local recurrence  
Target volume delineation

### ABSTRACT

**Background:** The European Society for Radiotherapy & Oncology (ESTRO) Advisory Committee for Radiation Oncology Practice (ACROP) panel on prostate bed delineation reflected on macroscopic local recurrences in patients referred for postoperative radiotherapy (PORT), a challenging situation without standardized approach, and decided to propose a consensus recommendation on target volume selection and definition.

**Methods:** An ESTRO ACROP contouring consensus panel consisting of 12 radiation oncologists and one radiologist, all with subspecialty expertise in prostate cancer, was established. Participants were asked to delineate the prostate bed clinical target volumes (CTVs) in two separate clinically relevant scenarios: a local recurrence at the seminal vesicle bed and one apically at the level of the anastomosis. Both recurrences were prostate-specific membrane antigen (PSMA)-avid and had an anatomical correlate on magnetic resonance imaging (MRI). Participants also answered case-specific questionnaires addressing detailed recommendations on target delineation. Discussions via electronic mails and videoconferences for final editing and consensus were performed.

**Results:** Contouring of the two cases confirmed considerable variation among the panelists. Finally, however, a consensus recommendation could be agreed upon. Firstly, it was proposed to always delineate the entire prostate bed as clinical target volume and not the local recurrence alone. The panel judged the risk of further microscopic disease outside of the visible recurrence too high to safely exclude the rest of the prostate bed from the CTV. A focused, “stereotactic” approach should be reserved for re-irradiation after previous PORT. Secondly, the option of a focal boost on the recurrence was discussed.

**Conclusion:** Radiation oncologists are increasingly confronted with macroscopic local recurrences visible on imaging in patients referred for postoperative radiotherapy. It was recommended to always delineate and irradiate the entire prostate bed, and not the local recurrence alone, whatever the exact location of that recurrence. Secondly, specific dose-escalation on the macroscopic recurrence should only be considered if an anatomic correlate is visible. Such a focal boost is probably feasible, provided that OAR constraints are prioritized. Possible

\* Corresponding author.

E-mail address: [piet.dirix@gza.be](mailto:piet.dirix@gza.be) (P. Dirix).

<https://doi.org/10.1016/j.ctro.2023.100684>

Received 22 September 2023; Accepted 22 September 2023

Available online 23 September 2023

2405-6308/© 2023 The Authors. Published by Elsevier B.V. on behalf of European Society for Radiotherapy and Oncology. This is an open access article under the CC BY-NC-ND license (<http://creativecommons.org/licenses/by-nc-nd/4.0/>).

dose is also dependent on the location of the recurrence. Its potential benefit should urgently be investigated in prospective clinical trials.

## Introduction

A European Society for Radiotherapy & Oncology (ESTRO) panel recently proposed an Advisory Committee for Radiation Oncology Practice (ACROP) guideline regarding prostate bed delineation for postoperative radiotherapy (PORT) in prostate cancer [1]. This guideline was based on three common scenarios (adjuvant PORT, salvage PORT because of persistent prostate-specific antigen (PSA), and salvage PORT because of initially undetectable but rising PSA), with various clinical risk factors for local recurrence but without evidence of macroscopic disease. Simultaneously, the panel envisioned another scenario that is becoming more frequent, i.e., a macroscopic local recurrence identified on imaging.

Multi-parametric magnetic resonance imaging (mpMRI), typically with diffusion-weighted (DW) and/or diffusion contrast-enhanced (DCE) sequences, is the gold standard for local re-staging after radical prostatectomy, with a sensitivity and specificity above 90% [2]. Indeed, the Prostate Imaging for Recurrence Reporting (PI-RR) assessment system has been recently proposed to standardize the acquisition, interpretation, and reporting of mpMRI for prostate cancer recurrence detection, both after radical prostatectomy and radiation therapy [3]. This system demonstrated a promising diagnostic accuracy for the diagnosis of local tumor recurrence, with high inter-reader agreement [4]. The opportunity to undertake a MRI in the treatment position would enable accurate identification of recurrent lesions and aid treatment planning by avoiding a geographical miss and/or permitting a treatment boost [5,6].

Additionally, position emission tomography (PET) is emerging as an innovative imaging modality in the restaging of prostate cancer. In the postoperative setting, choline-PET is inferior to mpMRI regarding specificity and especially sensitivity for the detection of local recurrences [7]. Prostate-specific membrane antigen (PSMA)-PET/computed tomography (CT) has a higher detection rate than choline-PET, especially at lower PSA levels, but still misses about half of local lesions identified on mpMRI performed in the setting of PORT [8–10].

Nonetheless, PSMA-PET/CT is being increasingly used in the case of biochemical recurrence after radical prostatectomy, especially to exclude lymph node or distant metastases, where its detection rate is much higher [11].

Furthermore, radical prostatectomy is being used more frequently for high risk or locally advanced stages, resulting in an accompanying increase in PORT [12–15]. This might arguably also contribute to the contemporary occurrences of biochemical progression with macroscopic disease found in the prostatectomy bed, with earlier identification using improved imaging methods outlined above. Because such recurrences are a fairly recent phenomenon, there is insufficient data to define an evidence-based approach [16]. In view of a lack of agreement regarding radiation treatment in this situation, the panel decided to propose a consensus recommendation on target volume selection and definition.

## Methods

The ACROP committee, in close interaction with the ESTRO clinical committee, selected twelve European radiation oncologists (PD, AD, VK, CC, CC, VF, PG, AGI, NSH, AZ, AB, TW) and one radiologist (VP) to develop a consensus recommendation. The consensus generating process was previously described in detail and consisted of:

1. Contouring exercises via the FALCON (Fellowship in Anatomic deLineation and CONtouring) platform from ESTRO and the software EduCase™ (EduCase - Home) from RadOnc eLearning Center, Inc. Fremont, CA, USA [17]. This is a web-based contouring and analysis tool that has a graphical user interface for the management, storage and publishing of contouring of clinical cases. The software allows image fusion of the simulation CT scan with PET and/or MRI, as well as an integrated analysis on contouring proficiency. Delineations were analyzed qualitatively using heatmaps which provided a visual assessment of controversial regions and quantitatively analyzed using Sorensen-Dice (SD) similarity coefficients.



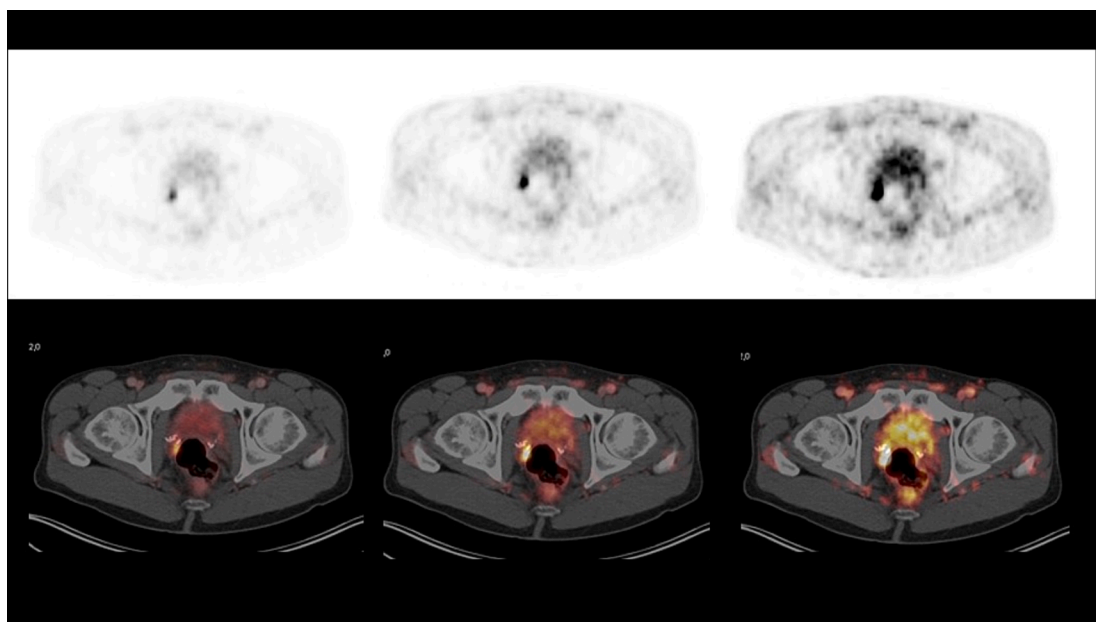

**Fig. 1.**  $^{68}\text{Ga}$ - PSMA & CT images of a suspect lesion at the right seminal vesicle bed (case 1). First row with Standardized Uptake Value (SUV) 0–10; second row with SUV 0–5 (standard), and third row with SUV 0–2.5. Images provided by Ulm University, Department of Nuclear Medicine.

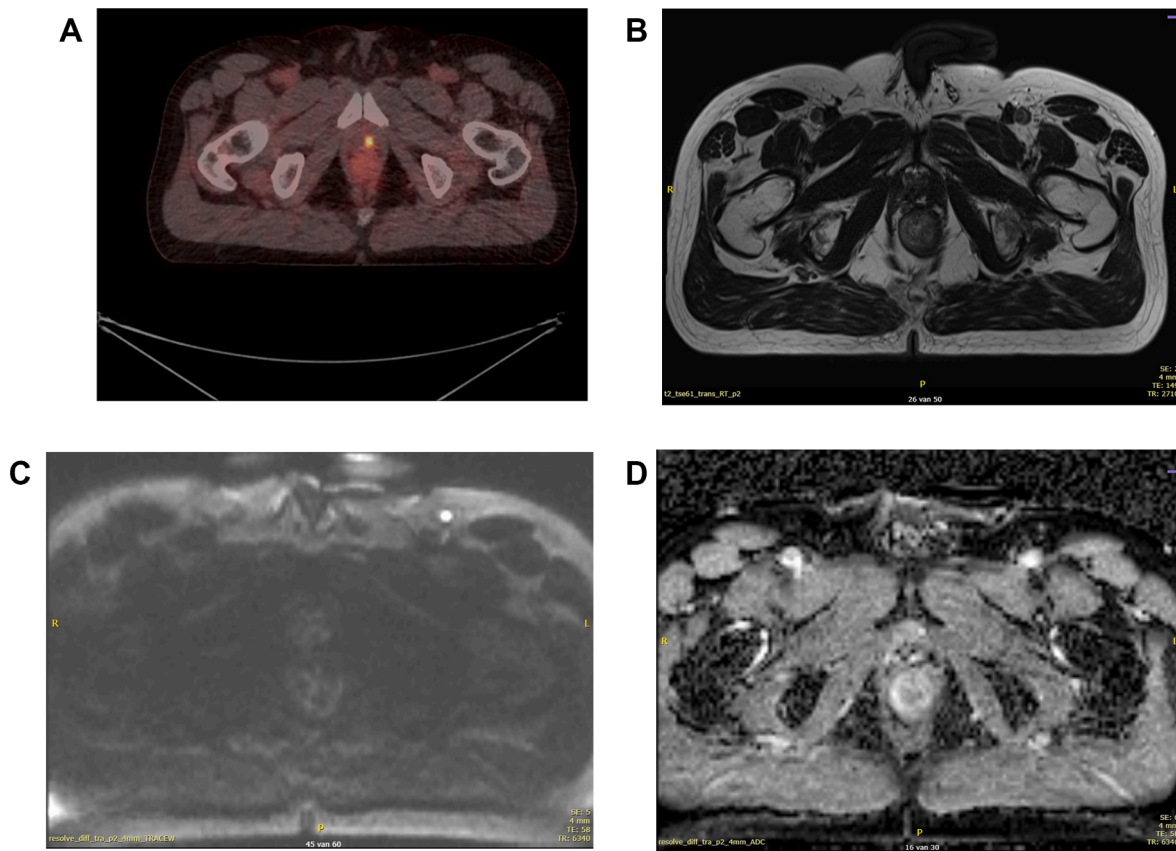

**Fig. 2.** Suspect lesion to the left of the anastomosis (case 2). Images provided by GZA Hospitals, Department of Radiation Oncology. 2A. <sup>68</sup>PSMA-PET image. 2B. MRI T2-weighted image. 2C. MRI diffusion-weighted (DW) image. 2D. MRI apparent diffusion coefficient (ADC) map.

2. Case-specific questions addressing detailed recommendations on target volume delineation (Supplementary Table). For each question, the quality of consensus in terms of percentage of agreement was measured and documented. Consensus was defined when 75% or more agreement were achieved for each recommendation as per the German S3 guidelines [18].
3. Multiple discussions by electronic mail and videoconferences, from June 2018 to March 2021, with minutes sent out and approved after each meeting.

All discussions, questionnaires and meetings were based on two representative clinical cases focusing on prostate cancer patients with biochemical recurrence and/or persistence after radical prostatectomy referred for postoperative radiotherapy after re-staging with PSMA-PET/CT showed a local recurrence (confirmed on MRI) without any other (nodal or metastatic) evidence of disease.

1. Case 1: patient underwent a robotic-assisted laparoscopic radical prostatectomy (RALP) with extensive lymph node dissection (eLND),



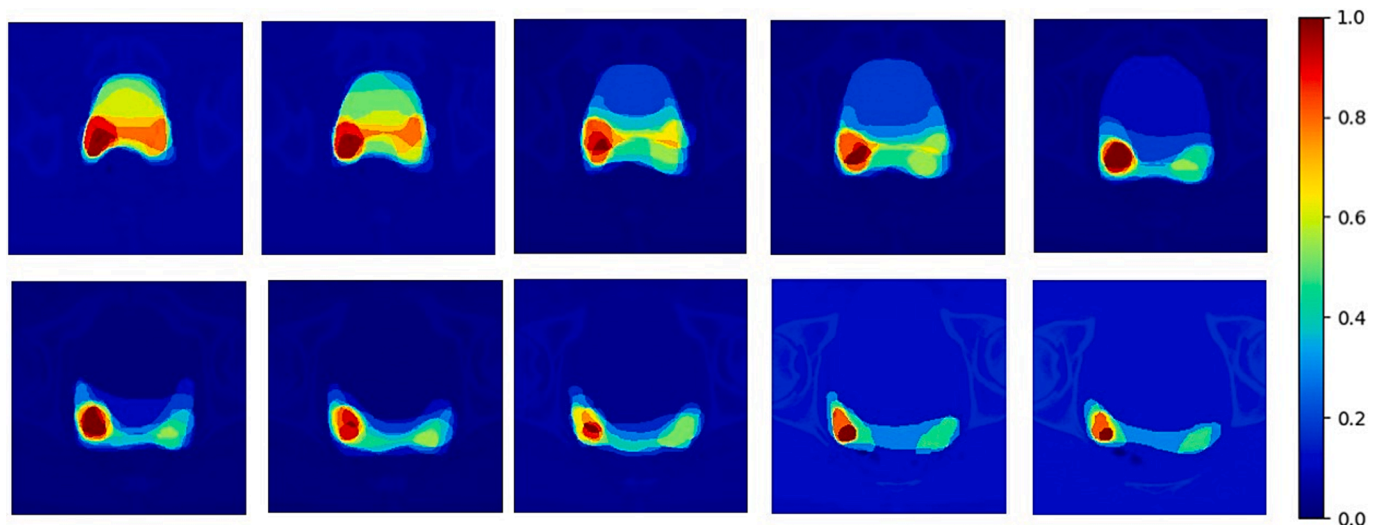

**Fig. 3.** Heatmaps showing the initial contouring of case 1 by the consensus panel. The mean volume was 57.64 cc with 40.26 cc standard deviation and coefficient of variability of 0.70.

15 lymph nodes removed) for pathologic pT2 pN0 R0, Gleason score 5 + 4 = 9 prostate cancer. A biochemical recurrence (PSA of 0.058 µg/L) was observed at approximately 1 year after surgery and rose to 0.34 µg/L after another 6 years. A <sup>68</sup>Ga-PSMA-PET/CT was performed and showed a suspect lesion at the right seminal vesicle (bed), confirmed on mpMRI (see Fig. 1).

- Case 2: patient underwent a RALP with eLND (22 lymph nodes removed) for a pathologic pT3a pN0, Gleason score 5 + 4 = 9 prostate cancer. Pathology revealed extracapsular extension at the left apex with 5 mm positive focal surgical margin at this level (R1). His PSA was undetectable (<0.01 µg/L) at 6 months after surgery but rose to 0.2 µg/L at 12 months after surgery. A PSMA-PET/CT was performed and showed a suspect lesion to the left of the anastomosis, confirmed on mpMRI (see Fig. 2).

In both cases, the gross tumor volume (GTV), i.e., the macroscopic local recurrence itself, was already provided and participants were asked to only contour the clinical target volume (CTV). Also, the organs at risk (OAR) were already provided, as they fell outside the scope of the current paper [1]. Similarly, the indication and delineation of elective pelvic nodes fell outside the scope of this exercise [1].

## Results

All but one panelist delineated the entire prostate bed as CTV in both cases. One panelist delineated only a small expansion around the GTV as CTV. This was consistent with the results of the questionnaires: all but one panelist answered “yes” to the first question (“Do you contour the entire prostate bed in the setting of a macroscopic recurrence?”). Moreover, the prostate bed delineations differed considerably between panelists (see for instance Fig. 3). However, it should be noted that these initial delineations were made before the consensus on prostate bed delineation for postoperative radiotherapy in prostate cancer were agreed between the panel [1]. Consequently, further deliberations were initiated, and a consensus gradually emerged.

First of all, an unanimous agreement developed among the panel that the entire prostate bed should be delineated as CTV in both cases. Limiting the radiation therapy to the GTV (with or without a certain (an) isotropic margin) was unequivocally discouraged. The experts judged the risk of further microscopic disease outside of the visible recurrence too high to safely exclude the rest of the prostate bed from the CTV.

It was moreover suggested to consistently delineate the prostate bed according to the recent ESTRO ACROP guideline [1]. The only distinction between the delineation of both cases was regarding the superior margin. For the first case (right seminal vesicle (bed) recurrence), it was encouraged to include the entire seminal vesicles (bed) and include all cranial surgical clips (if present). For the second case (apical recurrence), the CTV can be limited to the region of the seminal vesicles base (lower third), i.e., up to the level of cut end of vas deferens, as there was no initial seminal vesicle invasion.

Secondly, it was discussed to boost the GTV with a supplementary dose. There was a unanimous agreement that this should only be contemplated if a clear correlate was visible on anatomical imaging. A suspect lesion on PSMA-PET/CT alone was regarded as insufficient for targeted dose-escalation. If a convincing anatomical correlate was visible on MRI or diagnostic CT, a focal boost on the GTV could be considered, preferably in the context of a clinical trial. Delineation of the GTV should be based on the anatomical imaging, and not on the PSMA-avid region as there are currently no validated gradient- or threshold-based segmentation methods [19]. This poses a risk of underestimating or overestimating the size of the tumor, with consequent dosing errors and a potential impact on tumor control as well as toxicity. A majority would use an isotropic 3–5 mm margin around the GTV towards a “boost” CTV. However, a substantial minority would boost the GTV directly so no clear consensus was achieved on this issue.

Outside a clinical trial, a majority of the panel would boost the

macroscopic recurrence to a higher dose. Regarding suggested total dose, a large variation existed, with a median suggested dose of 74.0 Gy (range, 70.0 Gy–76.0 Gy) in conventional (i.e. 1.8 to 2.0 Gy per fraction) fractionation. However, the proposed dose was dependent on localization, with a higher dose suggested for case 1 (seminal vesicle bed) than for case 2 (near the anastomosis). Whatever the prescribed dose, OAR constraints should always be prioritized over the focal boost.

The role of androgen-deprivation therapy (ADT) was not explicitly addressed for both cases, but the panel would recommend discussing the use of ADT with the patients [20–22]. The ESTRO ACROP recommendations for evidence-based use of ADT in combination with external-beam radiotherapy in prostate cancer have been recently published [23].

## Discussion

While the intent of postoperative radiotherapy for prostate cancer is to encompass supposed microscopic disease, recent implementation of innovative imaging as well as broader use of radical prostatectomy for high-risk or even locally advanced prostate cancer is increasingly confronting radiation oncologists with the presence of a suspected macroscopic local recurrence. Salvage PORT is most effective when initiated early, preferably before PSA reaches 0.2 µg/L [11]. Even if conventional imaging is currently recommended to detect local recurrence, it still has inherent diagnostic limitations at such low PSA levels [3,4]. However, PSMA-PET can already detect disease recurrence in approximately one third of such patients and MRI and the used PI-RR score equally showed a strong accuracy in detecting local recurrence [3,4,9,24]. When patients are referred at higher PSA levels, the detection rate of PSMA-PET/CT increases significantly [25].

Although a macroscopic local recurrence is the exact situation that postoperative radiotherapy is intended to avoid, it is nonetheless a clinical reality that radiation oncologists sometimes are required to address. As often in such developing indications, the scientific evidence lags behind the clinical incidence [16]. While there is no standardized approach, consensus recommendations can be useful in guiding treatment and the design of trials [26]. Therefore, the ESTRO ACROP panel on prostate bed delineation for postoperative radiotherapy decided to also address this particular situation.

The findings of the initial contouring exercises on both clinical cases confirmed a wide variation among the panel. This further emphasized the urgent need to define a consensus for this situation [16,26]. Therefore, additional deliberations were initiated through questionnaires and video conferencing and a proposal was agreed upon.

First of all, the major recommendation of the panel was to always delineate and irradiate the entire prostate bed, whatever the exact location of the local recurrence. While specificity is typically acceptable for both PSMA-PET/CT and mpMRI, their sensitivity is lower [7–10]. In other words, the possibility of microscopic disease outside the area of suspected macroscopic disease is too high to allow focal irradiation of the GTV. This is consistent with a retrospective analysis by Francolini and colleagues from 3 Italian institutes which showed only 43% complete biochemical response (PSA nadir < 0.2 µg/L) rate in 90 patients treated with stereotactic salvage radiotherapy on a macroscopic prostate bed recurrence only [27]. However, it should be noted that patients had adverse features, foremost a pre-radiotherapy PSA of 2.3 µg/L, as is to be expected [27]. Another Italian prospective multicenter study (STARR, NCT05455736) recently reported preliminary results (up to 3 months after treatment) in the first 19 patients treated with stereotactic radiotherapy alone (so no ADT was allowed) to a Choline- or PSMA-PET/CT detected local recurrence only [28]. Again, a complete biochemical response was only observed in a minority (26.3% on this case) of patients. However, overall biochemical response was 58% and no significant (Grade 3 or higher) toxicity was observed in the short follow-up [28]. Clearly, more mature results of this interesting prospective trial will have to be awaited before any definitive conclusions can be made.

But it is notable that in a recent systematic review such a focused, “stereotactic” approach was typically reserved for re-irradiation after previous PORT [29].

In consensus, it was recommended to continue delineating the entire postoperative CTV as outlined in the recent ESTRO ACROP guideline by the same authors [1]. Only the superior border should be adapted to the location of the suspected local recurrence: if located at the seminal vesicles (bed), it was suggested to include the entire region independent of initial seminal vesicle invasion. Otherwise, it is sufficient to include only the base of the seminal vesicles (i.e. up to the level of cut end of vas deferens), unless of course there was initial seminal vesicle invasion [1]. This approach is similar to the recent multicentric, prospective, observational POPART trial, testing extreme hypofractionation in patients with biochemical and/or clinical relapse [30]. Even when a local relapse was visible on PSMA PET/CT or mpMRI (in 26% of patients), the entire prostate bed was (albeit stereotactically) irradiated.

Secondly, the feasibility and desirability of dose-escalation on the macroscopic lesion was discussed. The FLAME trial indicated a biochemical disease-free survival, local control and distant metastasis-free survival benefit with mpMRI-guided, iso-effective dose-escalation on the GTV in the primary setting [31,32]. It can therefore be hypothetically assumed that macroscopic prostate cancer needs higher doses than microscopic disease, although evidence in the postoperative setting is currently lacking [33,34]. However, much depends on the certainty that the suspected recurrence indeed harbors macroscopic disease. In that regard, the positive predictive value of PET with any tracer remains inferior to mpMRI [7–10]. Therefore, the panel strictly advised to only consider dose-escalation or focal boosting if an anatomical correlate was visible. Obviously, pathology validation would be best, but the suspect areas are typically very small and the biopsy yield is consequently very low [2].

The presence of an anatomical correlate does obviously not automatically substantiate the need for dose-escalation [35]. Therefore, it was suggested to evaluate this option in prospective clinical trials. However, few of such trials are currently running. In fact, a recent search on <https://www.clinicaltrials.gov> only identified NCT05328505 and NCT01411345. At the moment, the clinical experience is also limited and mostly retrospective [36–44]. A similar approach was used in the recent phase 2, dual-center, open-label, single-arm SCIMITAR trial, testing extreme hypofractionation in patients with biochemical and/or clinical relapse [45]. When a local relapse was visible on preradiation imaging (in 27% of patients), it was contoured as gross tumor volume (GTVboost) and irradiated to 40 Gy in 5 fractions. A current multicentre retrospective study across 16 European centres of 363 patients with a macroscopic recurrence identified on functional imaging showed that when the prescribed dose on the lesion was  $\geq 72$  Gy, an improvement in 5-year progression-free survival could be observed (72.8% (95 %CI 64.6–79.4) versus 60.3% (95 %CI 48.4; 70.3;  $P = 0.03$ ), with an acceptable toxicity profile [46]. Ultimately, most of the panel would consider a moderate dose-escalation on the GTV, irrespective of the fractionation regimen for standard to hypofractionation, provided that OAR constraints were prioritized over the focal boost. Ideally this should be best undertaken within a clinical trial.

## Conclusion

Radiation oncologists are increasingly confronted with macroscopic local recurrences visible on imaging in patients referred for postoperative radiotherapy, a challenging situation with no standardized approach. An ESTRO ACROP consensus panel on prostate bed delineation therefore addressed this clinical reality. Initial contouring of two clinical cases showed important variation between delineations, significantly higher than was observed in the postoperative cases without evidence of disease. This further emphasized the urgent need to define a recommendation on this situation. Through additional deliberations, a consensus was agreed upon. First of all, it was recommended to always

delineate and irradiate the entire prostate bed, and not the local recurrence alone, whatever the exact location of that recurrence. Secondly, specific dose-escalation on the macroscopic recurrence should only be considered if an anatomic correlate is visible. Such a focal boost is probably feasible, provided that OAR constraints are prioritized. Possible dose is probably also dependent on the location of the recurrence. Its potential benefit should urgently be investigated in prospective clinical trials.

## Disclaimer

ESTRO cannot endorse all statements or opinions made on the guidelines. Regardless of the vast professional knowledge and scientific expertise in the field of radiation oncology that ESTRO possesses, the Society cannot inspect all information to determine the truthfulness, accuracy, reliability, completeness or relevancy thereof. Under no circumstances will ESTRO be held liable for any decision taken or acted upon as a result of reliance on the content of the guidelines.

The component information of the guidelines is not intended or implied to be a substitute for professional medical advice or medical care. The advice of a medical professional should always be sought prior to commencing any form of medical treatment. To this end, all component information contained within the guidelines is done so for solely educational and scientific purposes. ESTRO and all of its staff, agents and members disclaim any and all warranties and representations with regards to the information contained on the guidelines. This includes any implied warranties and conditions that may be derived from the aforementioned guidelines.

## CRediT authorship contribution statement

**Piet Dirix:** Conceptualization, Methodology, Validation, Formal analysis, Investigation, Resources, Writing – original draft, Visualization, Project administration. **Alan Dal Pra:** Conceptualization, Methodology, Validation, Formal analysis, Investigation, Resources, Writing – review & editing, Visualization, Supervision. **Vincent Kho:** Validation, Investigation, Resources, Writing – review & editing, Supervision. **Christian Carrie:** Validation, Investigation, Resources, Writing – review & editing, Supervision. **Cesare Cozzarini:** Validation, Investigation, Resources, Writing – review & editing, Supervision. **Valérie Fonteyne:** Validation, Investigation, Resources, Writing – review & editing, Supervision. **Pirus Ghadjar:** Validation, Investigation, Resources, Writing – review & editing, Supervision. **Alfonso Gomez-Iturriaga:** Validation, Investigation, Resources, Writing – review & editing, Supervision. **Nina-Sophie Schmidt-Hegemann:** Validation, Investigation, Resources, Writing – review & editing, Supervision. **Valeria Panebianco:** Validation, Investigation, Resources, Writing – review & editing, Supervision. **Almudena Zapatero:** Validation, Investigation, Resources, Writing – review & editing, Supervision. **Alberto Bossi:** Validation, Investigation, Resources, Writing – review & editing, Supervision. **Thomas Wiegel:** Conceptualization, Methodology, Validation, Formal analysis, Investigation, Resources, Writing – review & editing, Visualization, Supervision.

## Declaration of Competing Interest

The authors declare that they have no known competing financial interests or personal relationships that could have appeared to influence the work reported in this paper.

## Acknowledgements

We thank Eralda Azizaj from ESTRO for the administrative support. We also thank Miika Palmu from ESTRO for providing organizational and technical support for using the FALCON platform and EduCase™ software. Finally, we acknowledge the comprehensive review of these

recommendations by Prof. Pierfrancesco Franco, Prof. Barbara Jereczek-Fossa, Prof. Paul Sargos and Prof. Uulke van der Heide. We sincerely appreciate their valuable comments and suggestions, which helped improving the quality of the manuscript.

## Appendix A. Supplementary data

Supplementary data to this article can be found online at <https://doi.org/10.1016/j.ctro.2023.100684>.

## References

- Dal Pra A, Dirix P, Khoo V, Carrie C, Cozzarini C, Fonteyne V, et al. ESTRO ACROP guideline on prostate bed delineation for postoperative radiotherapy in prostate cancer. *Clin Transl Radiat Oncol* 2023;41:100638.
- Renard-Penna R, Zhang-Yin J, Montagne S, Aupin L, Bruguière E, Labidi M, et al. Targeting local recurrence after surgery with MRI imaging for prostate cancer in the setting of salvage radiation therapy. *Front Oncol* 2022;12:775387.
- Panebianco V, Villeirs G, Weinreb JC, Turkbey BI, Margolis DJ, Richenberg J, et al. Prostate Magnetic Resonance Imaging for local Recurrence Reporting (PI-RR): international consensus-based guidelines on multiparametric magnetic resonance imaging for prostate cancer recurrence after radiation therapy and radical prostatectomy. *Eur Urol Oncol* 2021;4(6):868–76.
- Pecoraro M, Turkbey B, Puryško AS, Girometti R, Giannarini G, Villeirs G, et al. Diagnostic accuracy and observer agreement of the MRI prostate imaging for recurrence reporting assessment score. *Radiology* 2022;304(2):342–50.
- Dirix P, van Walle L, Deckers F, Van Mieghem F, Buelens G, Meijnders P, et al. Proposal for magnetic resonance imaging-guided salvage radiotherapy for prostate cancer. *Acta Oncol* 2017;56(1):27–32.
- Sharma V, Nehra A, Colicchia M, Westerman ME, Kawashima A, Froemming AT, et al. Multiparametric magnetic resonance imaging is an independent predictor of salvage radiotherapy outcomes after radical prostatectomy. *Eur Urol* 2018;73(6): 879–87.
- Sandgren K, Westerlinck P, Jonsson JH, et al. Imaging for detection of locoregional recurrences in biochemical progression after radical prostatectomy – a systematic review. *Eur Urol Focus* 2019;5(4):550–60.
- Radzina M, Tirane M, Roznere L, et al. Accuracy of 68Ga-PSMA-11 PET/CT and multiparametric MRI for the detection of local tumor and lymph node metastases in early biochemical recurrence of prostate cancer. *Am J Nucl Med Mol Imaging* 2020;10(2):106–18.
- Miksch J, Bottke D, Krohn T, Thamm R, Bartkowiak D, Solbach C, et al. Interobserver variability, detection rate, and lesion patterns of 68Ga-PSMA-11-PET/CT in early-stage biochemical recurrence of prostate cancer after radical prostatectomy. *Eur J Nucl Med Mol Imaging* 2020;47(10):2339–47.
- Faiella A, Sciuto R, Giannarelli D, et al. A prospective study assessing the post-prostatectomy detection rate of a presumed local failure at mpMRI with either <sup>64</sup>CuCl<sub>2</sub> or <sup>64</sup>CuPSMA PET/CT. *Cancers (Basel)* 2021;12(21):5564.
- Cornford P, van den Bergh RCN, Briers E, Van den Broeck T, Cumberbatch MG, De Santis M, et al. EAU-EANM-ESTRO-ESUR-SIOG guidelines on prostate cancer. Part II – 2020 update: treatment of relapsing and metastatic prostate cancer. *Euro Urol* 2021;79(2):263–82.
- Ploussard G, Grabia A, Beauval J-B, Barret E, Brureau L, Dariane C, et al. A 5-year contemporary nationwide evolution of the radical prostatectomy landscape. *Eur Urol Open Sci* 2021;34:1–4.
- Würnschimmel C, Kachanov M, Wenzel M, Mandel P, Karakiewicz PI, Maurer T, et al. Twenty-year trends in prostate cancer stage and grade migration in a large contemporary German radical prostatectomy cohort. *Prostate* 2021;81(12): 849–56.
- Vaculik K, Luu M, Howard LE, Aronson W, Terris M, Kane C, et al. Time trends in use of radical prostatectomy by tumor risk and life expectancy in a national Veterans affairs cohort. *JAMA Network Open* 2021;4(6):e2112214.
- Kaps B, Leapman M, An Y. Trends in prostatectomy utilization: increasing upfront prostatectomy and postprostatectomy radiotherapy for high-risk prostate cancer. *Cancer Med* 2020;9(23):8754–64.
- Dal Pra A, Panje C, Zilli T, Arnold W, Brouwer K, Garcia H, et al. Salvage radiotherapy for macroscopic local recurrences after radical prostatectomy: a national survey on patterns of practice. *Salvage-Radiotherapie bei makroskopischen Lokalrezidiven nach radikaler Prostatektomie: Nationale Umfrage zu Behandlungsmustern. Strahlentherapie und Onkologie* 2018;194(1):9–16.
- Eriksen JG, Salembier C, Rivera S, De Bari B, Berger D, Mantello G, et al. Four years with FALCON – an ESTRO educational project: achievements and perspectives. *Radiother Oncol* 2014;112(1):145–9.
- <https://www.krebsgesellschaft.de/gcs/german-cancer-society/guidelines.html>.
- Lau YC, Chen S, Ho CL, Cai J. Reliability of gradient-based segmentation for measuring metabolic parameters influenced by uptake time on 18F-PSMA-1007 PET/CT for prostate cancer. *Front Oncol* 2022;12:897700.
- Shipley WU, Seiferheld W, Lukka HR, Major PP, Heney NM, Grignon DJ, et al. Radiation with or without anti-androgen therapy in recurrent prostate cancer. *New Engl J Med* 2017;376(5):417–28.
- Carrie C, Magné N, Burban-Provost P, et al. Short-term androgen deprivation therapy combined with radiotherapy as salvage treatment after radical prostatectomy for prostate cancer (GETUG-AFU 16): a 112-month follow-up of a phase 3, randomized trial. *Lancet Oncol* 2019;20:1740–9.
- Pollack A, Karrison TG, Balogh AG, Gomella LG, Low DA, Bruner DW, et al. The addition of androgen deprivation therapy and pelvic lymph node treatment to prostate bed salvage radiotherapy (NRG Oncology/RTOG 0534 SPPORT): an international, multicentre, randomised phase 3 trial. *Lancet* 2022;399(10338): 1886–901.
- Schmidt-Hegemann N.-S., Zamboglou C., Mason M., et al. ESTRO-ACROP recommendations for evidence-based use of androgen deprivation therapy in combination with external-beam radiotherapy in prostate cancer. *Radiother Oncol* 2023; E-pub ahead of print (doi: 10.1016/j.radonc.2023.109544).
- Farolfi A, Ceci F, Castellucci P, et al. <sup>68</sup>Ga-PSMA-11 PET/CT in prostate cancer patients with biochemical recurrence after radical prostatectomy and PSA < 0.5 ng/ml. Efficacy and impact on treatment strategy. *Eur J Nucl Med Mol Imaging* 2019;46(1):11–9.
- Pozdnyakov A, Kulanthaivelu R, Bauman G, Ortega C, Veit-Haibach P, Metser Ur. The impact of PSMA PET on the treatment and outcomes of men with biochemical recurrence of prostate cancer: a systematic review and meta-analysis. *Prostate Cancer Prostatic Dis* 2023;26(2):240–8.
- Lin D, Lapen K, Sherer MV, et al. A systematic review of contouring guidelines in radiation oncology: an analysis of frequency, methodology, and delivery of consensus recommendations. *Int J Radiat Oncol Biol Phys* 2020;107(4):827–35.
- Francolini G, Jereczek-Fossa BA, Di Cataldo V, Simontacchi G, Marvaso G, Zerella MA, et al. Stereotactic radiotherapy for prostate bed recurrence after prostatectomy, a multicentric series. *BJU Int* 2020;125(3):417–25.
- Francolini G., Garlatti P., Di Cataldo V., et al. Three months' PSA and toxicity from a prospective trial investigating STereotactic sAlvage Radiotherapy for macroscopic prostate bed Recurrence after prostatectomy—STARR (NCT05455736). *Cancers (Basel)* 2023; 15(3): 992.
- Schröder C, Tang H, Windisch P, Zwahlen DR, Buchali A, Vu E, et al. Stereotactic radiotherapy after radical prostatectomy in patients with prostate cancer in the adjuvant or salvage setting: a systematic review. *Cancers (Basel)* 2022;14(3):696.
- Lucchini R, Franzese C, Vukcaj S, Purrello G, Panizza D, Faccenda V, et al. Acute toxicity and quality of life in a post-prostatectomy ablative radiation therapy (POPART) multicentric trial. *Curr Oncol* 2022;29(12):9349–56.
- Kerkmeijer LGW, Groen VH, Pos FJ, Hausermans K, Monnikhof EM, Smeenk RJ, et al. Focal boost to the intraprostatic tumor in external beam radiotherapy for patients with localized prostate cancer: results from the FLAME randomized phase III trial. *J Clin Oncol* 2021;39(7):787–96.
- Groen VH, Hausermans K, Pos FJ, Draulans C, Isebaert S, Monnikhof EM, et al. Patterns of failure following external beam radiotherapy with or without an additional focal boost in the randomized controlled FLAME trial for localized prostate cancer. *Eur Urol* 2022;82(3):252–7.
- Qi X, Li H-Z, Gao X-S, Qin S-B, Zhang M, Li X-M, et al. Toxicity and biochemical outcomes of dose-intensified postoperative radiation therapy for prostate cancer: results of a randomized phase III trial. *Int J Radiat Oncol Biol Phys* 2020;106(2): 282–90.
- Ghadjar P, Hayoz S, Bernhard J, et al. Dose-intensified versus conventional-dose salvage radiotherapy for biochemical recurrent prostate cancer after prostatectomy: the SAKK 09/10 randomized phase 3 trial. *Eur Urol* 2021;80(3): 306–15.
- Schmidt-Hegemann N-S, Zamboglou C, Thamm R, Eze C, Kirste S, Spohn S, et al. A multi-institutional analysis of prostate cancer patients with or without 68Ga-PSMA PET/CT prior to salvage radiotherapy of the prostatic fossa. *Front Oncol* 2021;11:723536.
- Wahart A, Guy J-B, Vallard A, Geissler B, Ben Mrad M, Falk AT, et al. Intensity-modulated salvage radiotherapy with simultaneous integrated boost for local recurrence of prostate carcinoma: a pilot study on the place of PET-choline for guiding target volume delineation. *Br J Radiol* 2016;89(1058):20150579.
- Zilli T, Jorcano S, Peguret N, Caparrotti F, Hidalgo A, Khan HG, et al. Results of dose-adapted salvage radiotherapy after radical prostatectomy based on an endorectal MRI target definition model. *Am J Clin Oncol* 2017;40(2):194–9.
- Bruni A, Ingrassio G, Trippa F, et al. Macroscopic locoregional relapse from prostate cancer: which role for salvage radiotherapy? *Clin Transl Oncol* 2019;21(11): 1532–7.
- Schmidt-Hegemann N-S, Stief C, Kim T-H, et al. Outcome after PSMA PET/CT based salvage radiotherapy in patients with biochemical recurrence after radical prostatectomy: a bi-institutional retrospective analysis. *J Nucl Med* 2019;60(2): 227–33.
- Zaine H, Vandendorpe B, Bataille B, Lacornerie T, Wallet J, Mirabel X, et al. Salvage radiotherapy for macroscopic local recurrence following radical prostatectomy. *Front Oncol* 2021;11:669261.
- Lee S.U., Cho K.H., Kim J.H., et al. Clinical outcome of salvage radiotherapy for locoregional clinical recurrence after radical prostatectomy. *Technol Cancer Res Treat* 2021; 20: 15330338211041212.
- Vogel MME, Dewes S, Sage EK, Devecka M, Eitz KA, Gschwend JE, et al. Feasibility and outcome of PSMA-PET-based dose-escalated salvage radiotherapy versus conventional salvage radiotherapy for patients with recurrent prostate cancer. *Front Oncol* 2021;11:715020.
- Tamihardja J, Zehner L, Hartrampf PE, Cirsì S, Wegener S, Buck AK, et al. Dose-escalated salvage radiotherapy for macroscopic local recurrence of prostate cancer in the prostate-specific membrane antigen positron emission tomography era. *Cancers (Basel)* 2022;14(19):4956.

- [44] Ozyigit G, Onal C, Beduk Esen CS, Tilki B, Hurmuz P. Treatment outcomes of postoperative ultra-hypofractionated stereotactic body radiotherapy in prostate cancer. *Urol Oncol* 2023;41(5):252.e1–8.
- [45] Ma TM, Ballas LK, Wilhalme H, et al. Quality-of-life outcomes and toxicity profile among patients with localized prostate cancer after radical prostatectomy treated with stereotactic body radiation: the SCIMITAR multicentre phase 2 trial. *Int J Radiat Oncol Biol Phys* 2023;115(1):142–52.
- [46] Benziene-Ouaritini N, Zilli T, Giraud A, Ingrassio G, Di Staso M, Trippa F, et al. Prostatectomy bed image-guided dose-escalated salvage radiotherapy (SPIDER): an international multicenter retrospective study. *Eur Urol Oncol* 2023;6(4):390–8.