Platelet-rich plasma and platelet-rich fibrin in oral surgery: A narrative review

Dominika Egierska^{1,B–D}, Michał Perszke^{1,A–D}, Marta Mazur^{2,D,E}, Irena Duś-Ilnicka^{1,A,E,F}

¹ Department of Oral Pathology, Wroclaw Medical University, Poland

² Department of Oral and Maxillofacial Sciences, Sapienza University of Rome, Italy

A – research concept and design; B – collection and/or assembly of data; C – data analysis and interpretation; D – writing the article; E – critical revision of the article; F – final approval of the article

Dental and Medical Problems, ISSN 1644-387X (print), ISSN 2300-9020 (online)

Dent Med Probl. 2023;60(1):177-186

Address for correspondence Irena Duś-Ilnicka E-mail: irena.dus-ilnicka@umed.wroc.pl

Funding sources None declared

Conflict of interest None declared

Acknowledgements None declared

Received on July 20, 2021 Reviewed on September 27, 2021 Accepted on March 11, 2022

Published online on March 31, 2023

Abstract

Platelet-rich plasma (PRP) and platelet-rich fibrin (PRF) are biological products derived from the plasma fraction of autologous blood that have a platelet concentration above that of the original blood. Cytokines and growth factors are present in platelet-based preparations, and their application has gained great attention in dentistry. The aim of this review was to comprehensively examine the latest scientific evidence on the use of PRF and PRP in oral surgery, and to describe current operational protocols. Platelet-rich fibrin is used after third molar extractions, in the treatment of alveolar osteitis and trismus, and in implant surgery. Platelet-rich plasma is utilized in sinus lift procedures, after tooth extractions, and in patients undergoing the treatment of bisphosphonate-related osteonecrosis of the jaw. Based on this review, plenty of data indicates that the PRF-PRP usage in oral surgery shows promising results. However, no consistent protocols have been presented in the analyzed articles. Further research is needed to provide clinicians with evidence-based clinical recommendations and to develop protocols on the use of these preparations in dental surgery.

Keywords: dental surgery, platelet-rich plasma, platelet-rich fibrin, operative protocols

Cite as

Egierska D, Perszke M, Mazur M, Duś-Ilnicka I. Platelet-rich plasma and platelet-rich fibrin in oral surgery: A narrative review. *Dent Med Probl.* 2023;60(1):177–186. doi:10.17219/dmp/147298

DOI

10.17219/dmp/147298

Copyright

Copyright by Author(s) This is an article distributed under the terms of the Creative Commons Attribution 3.0 Unported License (CC BY 3.0) (https://creativecommons.org/licenses/by/3.0/).

Introduction

In terms of the general use of platelet-rich plasma (PRP) and platelet-rich fibrin (PRF) in the field of dentistry, these biological products are widely used in oral surgery.^{1–3} The potential of these biomaterials in dentistry is based on the presence of cytokines and growth factors in platelet-based preparations that support the healing process.^{1,4} There is, however, no consistency in the laboratory preparation of these materials, and clinical protocols for the use of PRP and PRF in dental patients are diverse (Fig. 1).³

The aim of this article is to present the latest reports on the use of PRF in oral surgery, which is currently a subject of interest to the medical community. In recent years, many questions have been asked about the relevance of using PRF in several dental surgical procedures, including third molar extractions, dental implantology, and in patients undergoing bisphosphonate (BP) therapy. This review intends to synthesize the current knowledge and show the possible advantages and limitations of the use of PRF during surgical procedures in the maxillofacial region.



winsgates and needles for blood collection



PRF extracted from the test tubes



PRF collection test tube after blood clotting and centrifugation



Fig. 1. Laboratory preparation of platelet-rich fibrin (PRF)

Table 1. Properties of particular platelet concentrates (PCs)

Methods

PubMed and Google Scholar were searched using the terms "platelet-rich plasma", "platelet-rich fibrin", "PRF", "PRP", AND "oral surgery". The abstracts resulting from the searches underwent an initial review to see whether they fit with the search requirements. Articles were selected based upon their relevancy to general medicine, prioritizing original works, case reports, clinical trials, and clinical practice guidelines based upon the quality of the journal and the authors' experience in the area.

Types of platelet concentrates

In 2009, Dohan et al. proposed a classification system for platelet concentrates (PCs) based on the method of preparation, differences in content, and the properties of the received fibrin network.⁵ The authors distinguished four groups of PCs:

- pure PRP/leukocyte-poor PRP (PPP/P-PRP);
- leucocyte and PRP (L-PRP);
- pure PRF/leucocyte-poor PRF (P-PRF); and
- leucocyte and PRF (L-PRF).

The properties of each concentrate are dependent on the preparation technique and are presented in Table 1. Table 2 presents the comparison between some clinical and laboratory parameters used in surgery research with PRF.

Use of PRF after mandibular third molar surgery

Removal of the third molars is one of the most frequently performed procedures in oral surgery.^{1,4} PRF is widely used to facilitate the healing process after tooth extraction, as postoperative wound healing is a multi-stage complex process that aims to re-establish tissue integrity and functional efficiency.⁶ Although PRF is commonly used after

РС Туре	Protocol	Method	Anticoagulant	Centrifugion	Time	Cost	Platelet content	Leucocyte content	Fibrin density
P-PRP	automated	Vivostat ⁴	+	heavy	long	expensive	++	-	low
		Cell separator PRP ⁵	+	heavy	very long	very expensive	+++	-	low
P-PRP	manual	Anuita's PRGF ⁶	+	heavy/light	long	cheap	+	-	low
		Nahita PRP ⁷	+	heavy/light	long	cheap	+	-	low
	automated	PCCS PRP ³	+	heavy	long	expensive	++	+	low
L-PRP		Magellan PRP ⁸	+	heavy	long	expensive	++	+	low
L-PKP	manual	Ace PRP ⁷	+	heavy/light	long	expensive	++	+	low
		Cursan PRP ⁵	+	heavy/light	long	expensive	++	+	low
P-PRF	manual	Fibrinet PRFM ⁴	+	heavy/light	long	expensive	++	-	high
L-PRF	manual	Choukroun's PRF9-11	-	light	short	very cheap	+++	+	high

P-PRP – pure platelet-rich plasma (PRP)/leukocyte-poor PRP; L-PRP – leucocyte- and platelet-rich plasma; P-PRF – pure platelet-rich fibrin (PRF)/leukocyte-poor PRF; L-PRF – leucocyte- and platelet-rich fibrin.

third molar extractions, the outcomes in terms of postsurgical difficulties remain unknown, and randomized controlled trials to vindicate its use are lacking.^{1,7–9}

Influence of PRF on postoperative pain and swelling

In a study conducted by Singh et al., 20 patients underwent bilateral extraction of the third molars followed by the application of PRF into only one extraction pocket (study site), while the other site was left untreated (control site).¹⁰ The results showed that there was less pain and that soft tissue healing was better in the PRF pocket.¹⁰

Ozgul et al.¹¹ performed a study on 56 patients after bilateral third molar extractions, followed by the application of PRF to only one pocket (the same process as in the study performed by Singh et al. cited above).¹⁰ It was reported that, on the first and third days post-surgery, horizontal swelling, measured from the tragus to the commissure, was significantly decreased. However, in the work of Gülşen and Şentürk performed on 30 patients, the results showed no statistically significant difference in postsurgical pain between the study and the control groups.¹²

Trybek et al. performed a study involving 90 patients with impacted lower third molars.¹³ All surgical procedures were performed under an antibiotic cover of 600 mg clindamycin administered one hour before the surgery. The results showed that patients from the study group (with PRF application in the extraction pocket) reported a lower pain intensity at 6 hours, 1 day, and 3 days after surgery. In addition, body temperature was significantly higher in the control group than in the study group on day 2 postoperatively. The authors also observed that trismus was significantly lower in the study group than in the control group at 1, 2, and 7 days after surgery. However, PRF application did not significantly affect the intensity of swelling. The authors claimed that the application of PRF may lead to less traumatic treatment and faster recovery.

Impact of PRF on alveolar osteitis

Alveolar osteitis (AO) is observed in 0.5–5% of patients after routine dental extractions.¹⁴ However, the incidence of AO following the extraction of mandibular third molars is reported to range from 3.9–29.6%.^{15,16}

Yüce and Kümerik conducted a study of 40 patients with positively diagnosed and untreated AO within 3 days after extraction of a mandibular third molar.¹⁵ The participants were divided into two groups of 20 patients. The patients from the control group had their extraction pockets curetted and rinsed with saline, while the patients from the study group underwent the same procedure and had PRF applied to the pockets. All patients were examined on days 1, 3, 7, and 15, and 1, 2, and 3 months after the procedure. The soft tissue healing process was evaluated postoperatively using the Wound Healing Index of Landry (Turnbull and Howley). There was a statistically significant difference in the timing of the epithelialization process observed between the groups. The healing rates were significantly faster in the PRF group compared to the control group on every day of examination. Pain was evaluated using the Visual Analogue Scale, and it was found that the pain scores in the study group on the first, third, fifth, and seventh postoperative days were significantly lower than in the control group. It was concluded that the application of PRF might improve and accelerate the therapeutic process of tissue regeneration and may have a positive effect on pain reduction in the management of AO. In addition, the trials conducted by Eshghpour et al.¹⁷ and Al-Hamed et al.¹⁸ both confirmed a significant decrease in the occurrence of AO after the application of PRF to the extraction pocket.

Osteoblastic activity after PRF application

Currently, two studies have evaluated the effects of PRF on osteoblast activity.¹ According to Baslarli et al.¹⁹ and Gürbüzer et al.,²⁰ there were no statistically significant differences in the activity of osteoblasts between the case (extractions followed by application of PRF) and the control groups (traditional extractions). In both studies, the results were estimated using bone scintigraphy based on the uptake of technetium-99m methylene diphosphonate in the extraction pocket.

Effect of PRF use on trismus

Trismus is a spasm that is a frequent problem in oral and maxillofacial surgical practice. The causes of this condition may be generally classified as articular or extra-articular. Shires et al. have defined trismus as a lengthened tetanic spasm of the masticatory muscles, which restricts mouth opening.^{21,22} However, it is often used as a synonym for a decreased range of mouth opening ascribed to extra-articular causes.²³ Trismus is one of the most common complications that occur after removal of mandibular third molars.^{24,25}

Uyanik et al.²⁶ initially performed 40 extractions of impacted mandibular third molars in 20 patients, and repeated their study in 2016 on a group of 56 patients (21 bilateral extractions and 38 unilateral extractions).²⁷ Both studies showed statistically significant differences in the extent of trismus between the study group (extractions followed by application of the PRF) and the control group (traditional extractions), only on day 1 after the surgery. They did not observe any statistically significant differences between groups on later days.

In sum, recent studies have shown a positive effect of PRF in reducing postoperative pain and swelling, and decreasing the incidence of AO. However, the beneficial effects of PRF on osteoblastic activity, trismus, and soft tissue healing have not been clearly demonstrated and require further research.^{1,7}

	Clinical outcome	a significant decrease in the occurrence of AO (OD = 0.44; p < 0.05)	a significant decrease in the pain score in the group of patients with PRF application on the 1st, 5th and 7th post-operative day (p = 0.000; p < 0.05)	a significant difference in the occurrence of trismus on the 1st day: between group 1 – 25.61% and 2 – 9.03% (p = 0.011), group 1 – 25.61% and group 3 – 9.3% (p = 0.019), group 2 and group 4 – 26.16% (p = 0.019), and group 3 and group 4 (p = 0.043); no significant differences between the groups on other days	(cuu) (p > cuus) no significant differences in the occurrence of trismus between the control group (group 1) and other groups	the stability after 1 week and 1 month was higher for the test group (p ≤ 0.002); the mean marginal bone resorption difference was significantly lower in the group with the applied PRF (p ≤ 0.05)	neoangiogenesis was observed after 8 days. After 4 weeks, the tissue changed from thin to thick and the acceptable coverage of implant surfaces was noticed	the results suggest that PRF reduces the healing time and accelerates the process of bone cicatrization	the results showed slight improvement in post- operative complications in the L-PRF group; however, the differences were not statistically significant (p > 0.05)	no statistically significant difference was observed between β-TCP alone and in combination with PRP or PRF (p > 0.05); the percentage of new bone formation: 33.40 ±10.43% in the control group, 34.83 ±10.12% in the P-PRP group, and 32.03 ±6.34% in the PRF group
-	Disintectants used before the surgery	povidone iodine applied in the oral cavity, pockets irrigated with 100 mL normal saline solution	20 mL 0.9% saline a solution into the of galveolus	a s sterile physiological th saline solution into (p the post-extraction a residual cavity a	sterile physiological saline solution into no the post-extraction bet residual cavity	th saline solution into th the alveolus r	disinfection of the n implant with 0.12% w chlorhexidine ac	th no information	oF information	povidone-iodine be solution applied on PR the skin surface at 33 the perioral region th
	Technique performed	10 mL of venous blood centrifuged at 3,000 rpm for 10 min surgical extractions in patients with bilaterally impacted lower third molars with the PRF application into one of the two pockets	9-mL blood sample centrifuged at 1,300 rpm for 8 min PRF application into the post-extraction pockets in patients suffering from AO	10-mL blood sample centrifuged at 3,000 rpm for 10 min traditional extractions in group 1 (n = 10), traditional extractions and PRF application in group 2 (n = 10), piezosurgery and PRF application in group 3 (n = 10), in group 4 (n = 10)	10-mL blood sample centrifuged at 3,000 rpm for 10 min traditional osteotomies in group 1 ($n = 20$), traditional osteotomies and PRF application in group 2 ($n = 20$), piezosurgery in group 3 ($n = 20$), piezosurgery and PRF application in group 4 ($n = 20$)	9-mL blood sample centrifuged at 2,700 rpm for 12 min extractions of teeth, placing the implant with PRF application into one pocket and without PRF application into the other pocket	10-mL blood sample centrifuged at 2,700 rpm for 12 min implantoplasty and the application of 2 PRF membranes to cover 3 implants in the 3rd quadrant, after healing, the same procedure was performed on the other two implants	10-mL blood sample centrifuged at 3,000 rpm for 10 min piezosurgery was performed, and in the lifting procedure, authors used deproteinized bovine bone (Bio-Oss®) itself (control group) or in combination with PRF (study group)	10-mL blood sample centrifuged at 2,700 rpm for 12 min piezosurgery was performed; in the study group, an allogenous bone graft mixed with L-PRF was used as a grafting material, covered with the L-PRF membrane; in the control group, only allogenous bone was used, covered with a resorbable collacen membrane	PRP: 10-mL blood sample centrifuged at 1,000 rpm for 10 min PRF: 10-mL blood sample centrifuged at 3,000 rpm for 10 min modified Caldwell-Luc technique was performed; lifting procedures: cavities were grafted with β-TCP (the control group), P-PRP-mixed β-TCP (the P-PRP group) and PRF-mixed β-TCP (the PRF group)
Diagnosis at	the beginning of the treatment	bilaterally impacted lower third molars	untreated AO at 3 days after extractions	bilaterally impacted lower third molars	bilaterally or unilaterally vertically impacted lower third molars	condition after the extraction and surgical preparation of the implant pocket		atrophy of the maxillary bone requiring sinus lift procedure	<5 mm of alveolar bone in the posterior maxilla	<7 mm residual bone crest height
	Number of patients	78 study group: 78 control group: 78 (156 impacted third molars)	40 study group: 20 control group: 20	20 study group: 20 control group: 20 (40 impacted third molars)	59 study group: 20 control group: 20 (80 impacted molars, 21 bilateral extractions and 38 unilateral extractions)	26 study group: 30 control group: 30 (60 immediate implantations)	1 (5 implants)	60 study group: 42 control group: 30 (72 sinus lift procedures)	24 study group: 12 control group: 12	26 PRP study group: 8 PRF study group: 9 control group: 9
	Reference	2014 Eshghpour et al. ¹⁷	2019 Yüce and Kümerik ⁷	2015 Uyanik et al. ²⁶	2016 Bilginaylar and Uyanik ²⁷	2019 Öncü and Erbeyoğlu ³⁷	2017 Rashmi Shah et al. ²²	2012 Tatullo et al. ⁴⁹	2016 Gurler and Delilbasi ⁵⁴	2017 Cömert et al. ²⁸
	PKF Impact on:	Alveolar osteitis (AO)		ŀ	SUMSTI	Immediate implantation	Periimplantitis		Sinus lift procedure	

Table 2. Comparison between some clinical and laboratory parameters used in surgery research with platelet-rich fibrin (PRF)

 β -TCP – beta-tricalcium phosphate; OD – odds ratio.

Use of PRF in dental implantology

Immediate dental implants

Over the years, immediate implant placement has gained popularity due to its numerous advantages (Fig. 2).²⁸⁻³⁰ It has been shown that this method minimizes the period of the treatment and the number of surgical visits, which has a positive effect on the patient's comfort.^{31,32} Some concerns have been reported regarding immediate implant placements in the molar area, and it has been suggested that large molar roots may result in an unsatisfactory bone quantity. To overcome this, the standard procedure is guided bone regeneration, which leads to an augmentation of bone around the implant. The literature reports that PRF is a useful source of growth factors, such as bone morphogenetic protein (BMP), insulin-like growth factor (IGF), platelet-derived growth factor (PDGF), vascular endothelial growth factor (VEGF), and transforming growth factor (TGF), and that it allows the regeneration of adjacent tissues.²⁸ In addition to this, PRF, being an autologous biomaterial, stimulates cell proliferation, migration and angiogenesis, and prevents infection.33,34

After an extraction, the wound area goes through many physiological processes, such as bone resorption and gingival remodeling.^{35,36} It has been proposed to place an implant soon after the extraction to protect the osseous complex. Healing of the bone next to the implant starts with the formation of a fibrin clot. The implant surface activates the platelets stuck to the fibrin. Other authors have claimed that platelets are an excellent source of the previously mentioned growth factors, and that the application of PRF leads to better bone regeneration and faster osseointegration of titanium implants.^{37,38}

Öncü E et al. studied 26 patients (16 men and 10 women) who underwent 60 immediate implantations (study group: 30 implantations with a PRF clot, control group: 30 implantations without a PRF clot).³⁷ The procedure consisted of a crestal incision followed by luxation and extraction of the teeth. Following this, the pockets were cleaned, and the granulation tissue was removed. Subsequently, the areas for the implants were prepared, and PRF was

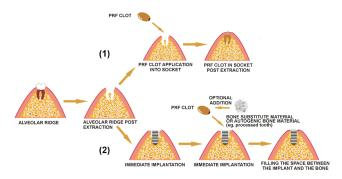

Fig. 2. Applications of platelet-rich fibrin (PRF)

applied to one of the implant pockets. In the other pocket, the implant was inserted without a PRF membrane. The flaps were sutured after bringing them back to their original position. Changes in bone loss on periapical radiographs were observed 7 days, and 1, 3, and 12 months after surgery. Resonance frequency was also measured using the Osstell^{*} device, which establishes the stiffness of the bone–implant complex. The implant stability quotient measurements were expressed as numerical values from 1 to 100.³⁸ The results showed that the stability after 1 week and 1 month was significantly higher for the test group. In addition, the difference in mean marginal bone resorption was significant between groups (0.5–0.7 mm for the test group and 0.6–1.3 mm for the control group).

Peri-implantitis

Studies on peri-implantitis have shown that peri-implant complications are not rare, and the fact that an implant survives does not always mean that it was a successful implantation.^{39,40} Peri-implant diseases may manifest in two forms: peri-implant mucositis, which is a lesion in the soft tissue around the implant with no signs of bone loss but with bone remodeling, and peri-implantitis, which causes bone loss.^{41–43} Various treatment strategies have been proposed for this condition, including pharmaceutical therapy, mechanical debridement, and surgical procedures (e.g., decontamination, smoothing the implant surface, resection, or bone regeneration).^{44,45} Modern medicine also allows for the opportunity to use PRF.⁴⁶

Boora et al., in their study on the influence of PRF on peri-implant soft tissue and crestal bone level in a onestage implant placement procedure, reported heterogeneity in their results.⁴⁷ In this study, 20 patients were divided into two groups of 10 people each. The test group had their implants placed with an application of L-PRF, and the control group had theirs placed without it. The participants underwent clinical and radiographic examination at the time of implant placement, and at 1 month and 3 months postoperatively. Less initial marginal bone loss was observed in the test group at the mesial and distal sites of the implants at 1 and 3 months. However, there were no statistically significant differences in pocket probing depth or bleeding on probing between the test and control groups at all time points. The implant survival rate was 100% in both groups.

Hehn et al. examined the effects of PRF on soft-tissue thickening and initial marginal bone loss around implants.⁴⁸ This study involved 31 patients, each of whom underwent an implantation procedure in the lower mandible using a split-flap technique. Ten implants were placed with soft tissue augmentation using a L-PRF membrane (test group), and 21 implants were placed without the use of L-PRF (control group). Tissue thickness was measured at the time of implant placement and at 3 months follow-up. Radiographic evaluation was carried out at the time

of implant placement, and at 3 and 6 months postoperatively. A statistically significant thickness loss at the crest was observed in the PRF group compared to the control group. There was no statistically significant difference in bone loss observed between the mesial and the distal sides in the control group. The authors concluded that soft tissue augmentation with a L-PRF membrane combined with the split-flap technique cannot be recommended for the thickening of thin mucosa.

Role of PRP in sinus lift procedures

Resorption of the maxilla is becoming a more common clinical condition and requires patient-specific procedures that allow for a reduction in intraoperative timing and maximization of postoperative compliance.^{49,50} Focal or generalized atrophy may be caused by multiple factors, but edentulism plays a primary role.^{49,51,52}

The idea of maxillary sinus floor augmentation was first described by Tatum (1977) and first published by Boyne and James (1980). In many cases, the procedure is essential to achieve correct placement and positioning of an implant.⁵³

In 2012, Tatullo et al. performed a study on 60 patients to investigate, both clinically and histologically, the potential use of PRF combined with deproteinized bovine bone as grafting materials in a sinus lift for severe maxillary atrophy.49 The results were based on comparisons with a control group, which received only deproteinized bovine bone as a grafting material. In this study, a total of 72 sinus lift procedures were performed. Twelve patients had bilateral atrophy of the maxillary cortex, and the procedures were performed on both of their sinuses, with each of them being applied differently. One side served as the control group and the other as the study group. In addition, patients were divided into three groups according to the length of time between the sinus lift procedure and implant surgery (106 days, 120 days, and 150 days). Before placement of the implant, a transcortical bone sample was obtained from the area of the performed sinus lift procedure, which was subjected to histological and histomorphometric analyses. All treated cases were successful, including both the reconstructive surgery and subsequent rehabilitation with implants. Histological analysis showed that the samples treated with PRF that were collected after 106 days consisted of lamellar bone tissue with interposed stroma that appeared richly vascularized. These results suggest that PRF reduces healing time and accelerates the process of bone cicatrization. According to the authors, it is possible to obtain good stability of endosseous implants placed 106 days after a sinus lift procedure.

A similar study was conducted by Gurler et al.⁵⁴ This trial included 28 patients, but data from only 24 were evaluated. The patients were divided into two groups: a control group that had a sinus lift procedure performed

using only an allogenous bone graft, and a study group that additionally had a L-PRF membrane used to close a lateral window created during surgery. The results showed a slight improvement in postoperative complications, such as pain, swelling, and the quality and possibility of sleep and eating, in the L-PRF group; although the differences were not statistically significant (p > 0.05).

Comparable results were obtained by Cömert et al.⁵⁵ and Gassling et al.⁵³ Both of these studies showed that the use of PRF in sinus lift procedures did not have a statistically significant impact on the success of the surgery, and indicated that further evaluation is needed.

Administration of PRF to patients undergoing bisphosphonate therapy

Bone metabolism disorders, such as osteoporosis and bone metastasis, require therapy with the use of BPs, which are bone-antiresorptive agents.^{56,57} Their mechanism of action involves inhibiting osteoclast functions. However, BPs also have a negative influence on fibroblasts and osteoblasts in terms of disabled proliferation.^{57–59} There are reports that show a significant correlation between the use of these drugs and an increased risk of osteonecrosis of the jaw, particularly after a local injury (e.g., a tooth extraction).^{60–62}

Tooth extraction

Pispero et al. conducted a study in which a 70-year-old woman needed observation of the upper right second premolar (15) tooth due to a suspected fracture.⁵⁶ In the medical history, it was reported that she was on an alendronate based therapy for 12 years (one 70 mg tablet per week). The patient went through a professional hygienization a week before the planned surgery. On the day of the extraction, 20 mL of blood was taken from the patient and centrifuged to obtain a PRF clot. Anesthesia and atraumatic extraction of the root of the 15 teeth were carried out. Following this, the pocket was rinsed with a sterile saline solution and closed with two layers of PRF membrane (one in the alveolar pocket and the other above the alveolar pocket). It was decided to continue antibiotic therapy for a further 14 days, along with the application of a 1% chlorhexidine gel to the surgical area three times daily. When the mucosa had regenerated at the end of the second week after the surgery, the sutures were removed. Two months later, at a follow-up visit, no signs of inflammation or exposed bone were reported.

Scoletta et al. carried out a follow-up study that included 63 patients with 202 extractions performed.⁶³ All of the patients had a history of intravenous therapy with BPs for at least 2 months. Minimally invasive extractions were performed under antibiotic cover (amoxicillin with clavulanic acid 600 mg, 3x per day for 6 days). Post-extraction, the alveolar sockets were cleaned with ultrasonic surgical devices. The pockets were filled with autologous plasma rich in growth factors (PRGF) and sealed with autologous fibrin. At the follow-up, the oral mucosa showed complete healing in most patients (98.41%) and did not differ from that expected in healthy patients. Computed tomographic scans showed normal alveolar bone healing. At the most recent follow-up visit, all patients had unimpaired mucosa and no signs of inflammation. The authors pointed to the significant differences in the duration of the surgical procedures between the present and previous protocols (the previous protocol used a vestibular flap.) Surgical time proved significantly shorter using the current approach.

PRGF may be an important factor in the successful treatment of patients undergoing BP therapy to restore the osteoblast–osteoclast homeostatic cycles via autologous cytokines.⁶⁴ Moreover, PRGF can be helpful in shortening the time for recovery from surgical procedures while ensuring good treatment results.⁶³ It seems that patients who have undergone BP therapy may benefit significantly from using autologous concentrates during surgical procedures, but this subject needs further research and more randomized trials.

Bisphosphonate-related osteonecrosis of the jaw

Kim et al. studied the utility of PRF for the treatment of bisphosphonate-related osteonecrosis of the jaw (BRNOJ).⁶⁵ This study included a total of 34 patients. All patients were at first treated conservatively with antibiotics, analgesics, an antibacterial mouth rinse, and daily irrigation with 0.12% chlorhexidine. Surgical protocols included the complete resection of all infected and necrotic tissues, intensive irrigation with antibiotics, the application of L-PRF, and primary closure. The results showed a complete resolution in 26 patients (77%), while 6 (18%) had a delayed resolution, and 2 (6%) showed no response to the treatment. The authors indicated that the treatment of BRONJ with PRF is very promising. However, they emphasized the need for further research using randomized prospective trials.

Gönen et al. performed a study on a 77-year-old male patient who complained about pain and swelling on the left side of his face.⁶⁶ In the medical history, it was reported that the patient had prostate cancer and was receiving zoledronic acid for the treatment of secondary hypercalcemia due to the malignancy. Stage 3 BRONJ was diagnosed. Minimal sequestrectomy down to freshly bleeding bone was performed, and a thin layer of necrotic tissue was left to protect the inferior alveolar nerve. Due to the lack of acceptable gingival tissue to close the operative area, a PRF membrane was used to cover the wound. Two layers of PRF were obtained from the patient's blood. In addition, an acellular plasma injection was performed around the wound. In the second week after surgery, epithelialization was observed with no infection or inflammation. In the fourth week postoperatively, new gingival tissue was reported. There was no paresthesia observed. Three months later, total coverage of the bone with new gingiva formation was accomplished. The follow-up lasted for 18 months and no exposure or recurrence was observed. The authors suggested that PRF may be an effective tool for closing exposed bone and promoting tissue healing in patients with BRONJ. However, this subject will need further research on a larger group of patients.

Discussion

PRF and PRP are currently widely used in oral surgery.¹ Third molar surgery is the most common procedure using PRF^{1,4,7}, and researchers continue to study its influences on postoperative pain and swelling.13 Recent studies have shown potentially successful outcomes following the use of PRF in extraction pockets, including a reduction in pain and swelling, a lowering of body temperature, and reduced trismus after surgery^{10,11,13}; although other clinicians have not observed significant differences.¹² There are also studies confirming that the healing process after PRF application may be faster in patients with AO.17,67 Significant decreases have also been reported in the extent of trismus after third mandibular molar surgery followed by PRF application^{26,27}; although, there are insufficient studies on this topic. It has not been confirmed whether the use of PRF has an impact on osteoblastic activity after extraction.^{19,20}

PRF is widely used in the dental implantology field because of its delivery of growth factors that stimulate cell proliferation and angiogenesis.^{28,33} It has been shown that PRF application immediately after implantation significantly increases implant stability and decreases bone resorption.³⁷ There have also been studies on the use of PRF in peri-implantitis treatment, but the results are not consistent and more research on this topic is needed.^{47,48}

The application of PRF may be promising in the sinus lift procedure. Studies have shown a reduced healing time, rich vascularization, and faster bone cicatrization.⁴⁹ One study has suggested that postoperative pain and swelling may be minimized by using a PRF membrane; however, the observed differences in this study were not statistically significant.^{53–55}

There is a significant correlation between using BPs and an increase in the risk of osteonecrosis of the jaw. Researchers are still looking for ways to avoid this complication.^{60–62} Several studies have provided encouraging results for the use of PRGF in patients undergoing BP therapy. In the overwhelming majority of cases, proper healing of the mucosa and no bone exposure after dental extraction were

observed in the treatment group.^{56,63} It has also been demonstrated that this surgical approach may shorten the time for recovery from surgical procedures compared to traditional surgical extraction in patients at risk of BRONJ.⁶³ Furthermore, the application of PRF may be helpful in the treatment of BRONJ. PRF stimulates the creation of new gingival tissue, decreases the time for healing, and may be a useful tool to help to close the wound after sequestrectomy. However, this topic still requires further studies that incorporate a large group of patients.

Conclusions

Currently, there are many case studies and meta-analyses on the use of PRF in oral surgery. The literature mostly favors the use of PRF and numerous studies have shown promising results. However, this subject needs further research because of the limitations in the previous work. Presently, there are no standard PRF protocols. In order to make the research more reliable, a single standard protocol should be created. It is certain that the successful use of a PRF product depends on the clinician's skill and their understanding of the preparation technology. The growing popularity of centrifuges and the simplicity of the procedures at the dental office present an opportunity for the more widespread use of PRF in oral surgeries.

Ethics approval and consent to participate

Not applicable.

Data availability

All data generated and/or analyzed during this study is included in this published article.

Consent for publication

Not applicable.

ORCID iDs

Dominika Egierska [©] https://orcid.org/0000-0002-0465-5982 Michał Perszke [®] https://orcid.org/0000-0002-8836-1462 Marta Mazur [©] https://orcid.org/0000-0002-0525-681X Irena Duś-Ilnicka [®] https://orcid.org/0000-0002-4745-2560

References

- 1. Xiang X, Shi P, Zhang P, Shen J, Kang J. Impact of platelet-rich fibrin on mandibular third molar surgery recovery: A systematic review and meta-analysis. *BMC Oral Health*. 2019;19(1):1–10. doi:10.1186/s12903-019-0824-3
- Harba AN, Harfoush M. Evaluation of the participation of hyaluronic acid with platelet-rich plasma in the treatment of temporomandibular joint disorders. *Dent Med Probl.* 2021;58(1):81–88. doi:10.17219/dmp/127446
- Pietruszka P, Chruścicka I, Duś-Ilnicka I, Paradowska-Stolarz A. PRP and PRF – subgroups and divisions when used in dentistry. J Pers Med. 2021;11(10):994. doi:10.3390/jpm11100944

- 4. Daugela P, Grimuta V, Sakavicius D, Jonaitis J, Juodzbalys G. Influence of leukocyte- and platelet-rich fibrin (L-PRF) on the outcomes of impacted mandibular third molar removal surgery: A split-mouth randomized clinical trial. *Quintessence Int (Berl)*. 2018;49(5):377–388. doi:10.3290/j.qi.a40113
- Dohan Ehrenfest DM, Rasmusson L, Albrektsson T. Classification of platelet concentrates: From pure platelet-rich plasma (P-PRP) to leucocyte- and platelet-rich fibrin (L-PRF). *Trends Biotechnol.* 2009;27(3):158–167. doi:10.1016/j.tibtech.2008.11.009
- Ritto FG, Pimentel T, Canellas JVS, Junger B, Cruz M, Medeiros PJ. Randomized double-blind clinical trial evaluation of bone healing after third molar surgery with the use of leukocyte- and platelet-rich fibrin. *Int J Oral Maxillofac Surg.* 2019;48(8):1088–1093. doi:10.1016/j.ijom.2019.01.020
- 7. Canellas JV, Ritto FG, Medeiros PJ. Evaluation of postoperative complications after mandibular third molar surgery with the use of plateletrich fibrin: a systematic review and meta-analysis. *Int J Oral Maxillofac Surg.* 2017;46(9):1138–1146. doi:10.1016/j.ijom.2017.04.006
- Gupta N, Agarwal S. Advanced-PRF: Clinical evaluation in impacted mandibular third molar sockets. *J Stomatol Oral Maxillofac Surg.* 2021;122(1):43–49. doi:10.1016/j.jormas.2020.04.008
- Kumar N, Prasad K, Ramanujam L, Ranganath R, Dexith J, Chauhan A. Evaluation of treatment outcome after impacted mandibular third molar surgery with the use of autologous platelet-rich fibrin: A randomized controlled clinical study. J Oral Maxillofac Surg. 2015;73(6):1042–1049. doi:10.1016/j.joms.2014.11.013
- Singh A, Kohli M, Gupta N. Platelet rich fibrin: A novel approach for osseous regeneration. J Maxillofac Oral Surg. 2012;11(4):430–434. doi:10.1007/s12663-012-0351-0
- Ozgul O, Senses F, Er N, et al. Efficacy of platelet rich fibrin in the reduction of the pain and swelling after impacted third molar surgery: Randomized multicenter split-mouth clinical trial. *Head Face Med.* 2015;11(1):1–5. doi:10.1186/s13005-015-0094-5
- Gülşen U, Şentürk MF. Effect of platelet rich fibrin on edema and pain following third molar surgery: A split mouth control study. BMC Oral Health. 2017;17(1):1–6. doi:10.1186/s12903-017-0371-8
- Trybek G, Rydlińska J, Aniko-Włodarczyk M, Jaroń A. Effect of platelet-rich fibrin application on non-infectious complications after surgical extraction of impacted mandibular third molars. *Int J Environ Res Public Health.* 2021;18(16):8249. doi:10.3390/ijerph18168249
- Vincente Rodrigues MT, Cardoso CL, Perri de Carvalho PS, et al. Experimental alveolitis in rats: Microbiological, acute phase response and histometric characterization of delayed alveolar healing. J Appl Oral Sci. 2011;19(3):260–268. doi:10.1590/S1678-77572011000300015
- Yilmaz S, Calikoglu EO, Kosan Z. For an uncommon neurosurgical emergency in a developing country. *Niger J Clin Pract*. 2019;22:1070–1077. doi:10.4103/njcp.njcp
- Upadhyaya C, Humagain M. Prevalence of dry socket following extraction of permanent teeth at Kathmandu University Teaching Hospital (KUTH), Dhulikhel, Kavre, Nepal: A study. *Kathmandu Univ Med J.* 2010;8(29):18–24. doi:10.3126/kumj.v8i1.3216
- Eshghpour M, Dastmalchi P, Nekooei AH, Nejat A. Effect of plateletrich fibrin on frequency of alveolar osteitis following mandibular third molar surgery: A double-blinded randomized clinical trial. *J Oral Maxillofac Surg.* 2014;72(8):1463–1467. doi:10.1016/j.joms.2014.03.029
- Al-Hamed FS, Tawfik MAM, Abdelfadil E. Clinical effects of plateletrich fibrin (PRF) following surgical extraction of lower third molar. *Saudi J Dent Res.* 2017;8(1–2):19–25. doi:10.1016/j.sjdr.2016.05.002
- Baslarli O, Tumer C, Ugur O, Vatankulu B. Evaluation of osteoblastic activity in extraction sockets treated with platelet-rich fibrin. *Med Oral Patol Oral Cir Bucal*. 2015;20(1):e111–e116. doi:10.4317/medoral.19999
- Gürbüzer B, Pikdöken L, Tunali M, Urhan M, Küçükodaci Z, Ercan F. Scintigraphic evaluation of osteoblastic activity in extraction sockets treated with platelet-rich fibrin. J Oral Maxillofac Surg. 2010;68(5):980–989. doi:10.1016/j.joms.2009.092
- Florjanski W, Malysa A, Orzeszek S, et al. Evaluation of biofeedback usefulness in masticatory muscle activity management – a systematic review. J Clin Med. 2019;8(6):766. doi:10.3390/jcm8060766
- 22. Shires PM, Chow G. Trismus in the paediatric population. *Dev Med Child Neurol*. 2015;57(4):339–343. doi:10.1111/dmcn.12636
- Bansal V, Kumar S, Mowar A. Unusual causes of trismus: A report of two cases. J Maxillofac Oral Surg. 2009;8(4):377–380. doi:10.1007/s12663-009-0091-y

- Sayed N, Bakathir A, Pasha M, Al-Sudairy S. Complications of third molar extraction: A retrospective study from a tertiary healthcare centre in oman. *Sultan Qaboos Univ Med J.* 2019;19(3):e230–e235. doi:10.18295/squmj.2019.19.03.009
- Cho H, Lynham AJ, Hsu E. Postoperative interventions to reduce inflammatory complications after third molar surgery: Review of the current evidence. *Aust Dent J.* 2017;62(4):412–419. doi:10.1111/adj.12526
- Uyanik LO, Bilginaylar K, Etikan I. Effects of platelet-rich fibrin and piezosurgery on impacted mandibular third molar surgery outcomes. *Head Face Med.* 2015;11(1):1–7. doi:10.1186/s13005-015-0081-x
- Bilginaylar K, Uyanik LO. Evaluation of the effects of platelet-rich fibrin and piezosurgery on outcomes after removal of impacted mandibular third molars. *Br J Oral Maxillofac Surg.* 2016;54(6):629–633. doi:10.1016/j.bjoms.2016.03.016
- Sun XL, Mudalal M, Qi ML, et al. Flapless immediate implant placement into fresh molar extraction socket using platelet-rich fibrin: A case report. World J Clin Cases. 2019;7(19):3153–3159. doi:10.12998/wjcc.v7.i19.3153
- Chen J, Cai M, Yang J, Aldhohrah T, Wang Y. Immediate versus early or conventional loading dental implants with fixed prostheses: A systematic review and meta-analysis of randomized controlled clinical trials. *J Prosthet Dent*. 2019;122(6):516–536. doi:10.1016/j.prosdent.2019.05.013
- Al-Johany SS, Al Amri MD, Alsaeed S, Alalola B. Dental implant length and diameter: A proposed classification scheme. J Prosthodont. 2017;26(3):252–260. doi:10.1111/jopr.12517
- Zhou J, Li X, Sun X, et al. Bone regeneration around immediate placed implant of molar teeth with autologous platelet-rich fibrin: Two case reports. *Med (United States)*. 2018;97(44):e13058. doi:10.1097/MD.00000000013058
- Clementini M, Tiravia L, De Risi V, Orgeas GV, Mannocci A, de Sanctis M. Dimensional changes after immediate implant placement with or without simultaneous regenerative procedures: A systematic review and meta-analysis. *J Clin Periodontol*. 2015;42(7):666–677. doi:10.1111/jcpe.12423
- Bielecki T, Dohan Ehrenfest DM, Everts PA, Wiczkowski A. The role ofleukocytes from L-PRP/L-PRF in wound healing and immune defense: New perspectives. *Curr Pharm Biotechnol.* 2012;13(7):1153–1162. doi:10.2174/138920112800624373
- Dohle E, El Bagdadi K, Sader R, Choukroun J, Kirkpatrick CJ, Ghanaati S. Platelet-rich fibrin-based matrices to improve angiogenesis in an in vitro co-culture model for bone tissue engineering. *J Tissue Eng Regen Med*. 2018;12(3):598–610. doi:10.1002/term.2475
- 35. Chappuis V, Araújo MG, Buser D. Clinical relevance of dimensional bone and soft tissue alterations post-extraction in esthetic sites. *Periodontol 2000.* 2017;73(1):73–83. doi:10.1111/prd.12167
- Barone A, Ricci M, Tonelli P, Santini S, Covani U. Tissue changes of extraction sockets in humans: A comparison of spontaneous healing vs. ridge preservation with secondary soft tissue healing. *Clin Oral Implants Res.* 2013;24(11):1231–1237. doi:10.1111/j.1600-0501.2012.02535.x
- Öncü E, Erbeyoğlu A. Enhancement of immediate implant stability and recovery using platelet-rich fibrin. *Int J Periodontics Restorative Dent*. 2019;39(2):e58–e63. doi:10.11607/prd.2505
- Blaszczyszyn A, Heinemann F, Gedrange T, Kawala B, Gerber H, Dominiak M. Immediate loading of an implant with fine threaded neck – bone resorption and clinical outcome of single tooth restorations in the maxilla. *Biomed Tech*. 2012;57(1):3–9. doi:10.1515/bmt-2011-0037
- Fu JH, Wang HL. Can periimplantitis be treated? *Dent Clin North Am*. 2015;59(4):951–980. doi:10.1016/j.cden.2015.06.004
- Hussain RA, Miloro M, Cohen JB. An update on the treatment of periimplantitis. *Dent Clin North Am.* 2021;65(1):43-56. doi:10.1016/j.cden.2020.09.003
- Lang NP, Berglundh T; Working Group 4 of Seventh European Workshop on Periodontology. Periimplant diseases: Where are we now? – Consensus of the Seventh European Workshop on Periodontology. J Clin Periodontol. 2011;38(Suppl 11):178–181. doi:10.1111/j.1600-051X.2010.01674.x
- Jepsen S, Berglundh T, Genco R, et al. Primary prevention of periimplantitis: Managing peri-implant mucositis. J Clin Periodontol. 2015;42(S16):S152–S157. doi:10.1111/jcpe.12369
- Smeets R, Henningsen A, Jung O, Heiland M, Hammächer C, Stein JM. Definition, etiology, prevention and treatment of peri-implantitis – a review. *Head Face Med*. 2014;10(1):1–13. doi:10.1186/1746-160X-10-34

- 44. Wang CW, Renvert S, Wang HL. Nonsurgical treatment of periimplantitis. Implant Dent. 2019;28(2):155–160. doi:10.1097/ID.00000000000846
- Keeve PL, Koo KT, Ramanauskaite A, et al. Surgical treatment of periimplantitis with non-augmentative techniques. *Implant Dent*. 2019;28(2):177–186. doi:10.1097/ID.0000000000000838
- 46. Simonpieri A, Del Corso M, Vervelle A, et al. Current knowledge and perspectives for the use of platelet-rich plasma (PRP) and platelet-rich fibrin (PRF) in oral and maxillofacial surgery part 2: Bone graft, implant and reconstructive surgery. *Curr Pharm Biotechnol*. 2012;13(7):1231–1256. doi:10.2174/138920112800624472
- Boora P, Rathee M, Bhoria M. Effect of platelet rich fibrin (PRF) on peri-implant soft tissue and crestal bone in one-stage implant placement: A randomized controlled trial. J Clin Diagnostic Res. 2015;9(4):ZC18–ZC21. doi:10.7860/JCDR/2015/12636.5788
- Hehn J, Schwenk T, Striegel M, Schlee M. The effect of PRF (platelet-rich fibrin) inserted with a split-flap technique on soft tissue thickening and initial marginal bone loss around implants: Results of a randomized, controlled clinical trial. *Int J Implant Dent*. 2016;2(1):13. doi:10.1186/s40729-016-0044-4
- 49. Tatullo M, Marrelli M, Cassetta M, et al. Platelet rich fibrin (P.R.F.) in reconstructive surgery of atrophied maxillary bones: Clinical and histological evaluations. *Int J Med Sci.* 2012;9(10):872–880. doi:10.7150/ijms.5119
- Al-Dajani M. Recent trends in sinus lift surgery and their clinical implications. *Clin Implant Dent Relat Res.* 2016;18(1):204–212. doi:10.1111/cid.12275
- Gallucci G, Avrampou M, Taylor J, Elpers J, Thalji G, Cooper L. Maxillary implant-supported fixed prosthesis: A survey of reviews and key variables for treatment planning. *Int J Oral Maxillofac Implants*. 2017;31(Suppl):s192–s197. doi:10.11607/jomi.16suppl.g5.3
- 52. Urban IA, Monje A, Lozada JL, Wang HL. Long-term evaluation of peri-implant bone level after reconstruction of severely atrophic edentulous maxilla via vertical and horizontal guided bone regeneration in combination with sinus augmentation: A case series with 1 to 15 years of loading. *Clin Implant Dent Relat Res.* 2017;19(1):46–55. doi:10.1111/cid.12431
- Gassling V, Purcz N, Braesen JH, et al. Comparison of two different absorbable membranes for the coverage of lateral osteotomy sites in maxillary sinus augmentation: A preliminary study. J Cranio-Maxillofacial Surg. 2013;41(1):76–82. doi:10.1016/j.jcms.2012.10.015
- Gurler G, Delilbasi C. Effects of leukocyte-platelet rich fibrin on postoperative complications of direct sinus lifting. *Minerva Stomatol.* 2016;65(4):207–212. PMID:27374360.
- 55. Kılıç SC, Güngörmüş M, Parlak SN. Histologic and histomorphometric assessment of sinus-floor augmentation with beta-tricalcium phosphate alone or in combination with pure-platelet-rich plasma or platelet-rich fibrin: A randomized clinical trial. *Clin Implant Dent Relat Res.* 2017;19(5):959–967. doi:10.1111/cid.12522
- Pispero A, Bancora I, Khalil A, Scarnò D, Varoni EM. Use of platelet rich fibrin (PRF)-based autologous membranes for tooth extraction in patients under bisphosphonate therapy: A case report. *Biomedicines*. 2019;7(4):89. doi:10.3390/biomedicines7040089
- 57. Steller D, Herbst N, Pries R, Juhl D, Hakim SG. Positive impact of platelet-rich plasma and platelet-rich fibrin on viability, migration and proliferation of osteoblasts and fibroblasts treated with zoledronic acid. *Sci Rep.* 2019;9(1):8310. doi:10.1038/s41598-019-43798-z
- Jung J, Park JS, Righesso L, et al. Effects of an oral bisphosphonate and three intravenous bisphosphonates on several cell types in vitro. *Clin Oral Investig.* 2018;22(7):2527–2534. doi:10.1007/s00784-018-2349-6
- Biggin A, Munns CF. Long-term bisphosphonate therapy in osteogenesis imperfecta. *Curr Osteoporos Rep.* 2017;15(5):412–418. doi:10.1007/s11914-017-0401-0
- Giudice A, Barone S, Giudice C, Bennardo F, Fortunato L. Can platelet-rich fibrin improve healing after surgical treatment of medication-related osteonecrosis of the jaw? A pilot study. Oral Surg Oral Med Oral Pathol Oral Radiol. 2018;126(5):390–403. doi:10.1016/j. 0000.2018.06.007
- Rollason V, Laverrière A, MacDonald LC, Walsh T, Tramèr MR, Vogt-Ferrier NB. Interventions for treating bisphosphonate-related osteonecrosis of the jaw (BRONJ). *Cochrane Database Syst Rev.* 2016;2(2):CD008455. doi:10.1002/14651858.CD008455.pub2
- 62. Khan AA, Morrison A, Hanley DA, et al. Diagnosis and management of osteonecrosis of the jaw: A systematic review and international consensus. *J Bone Miner Res*. 2015;30(1):3–23. doi:10.1002/jbmr.2405

- 63. Scoletta M, Arata V, Arduino PG, et al. Tooth extractions in intravenous bisphosphonate-treated patients: A refined protocol. *J Oral Maxillofac Surg*. 2013;71(6):994–999. doi:10.1016/j.joms.2013.01.006
- 64. Mozzati M, Carossa S. A dental extraction protocol with plasma rich in growth factors (PRGF) in patients on intravenous bisphosphonate therapy: A case-control study. *Joint Bone Spine*. 2011;78(6):648–649. doi:10.1016/j.jbspin.2011.04.017
- 65. Kim JW, Kim SJ, Kim MR. Leucocyte-rich and platelet-rich fibrin for the treatment of bisphosphonate-related osteonecrosis of the jaw: A prospective feasibility study. Br J Oral Maxillofac Surg. 2014;52(9):854–859. doi:10.1016/j.bjoms.2014.07.256
- Gönen ZB, Asan CY. Treatment of bisphosphonate-related osteonecrosis of the jaw using platelet-rich fibrin. *Cranio*. 2017;35(5):332–336. doi:10.1080/08869634.2016.1203093
- 67. Yuce E, Kömerik N. Potential effects of advanced platelet rich fibrin as a wound-healing accelerator in the management of alveolar osteitis: A randomized clinical trial. *Niger J Clin Pract*. 2019;22(9):1189–1195. doi:10.4103/njcp.njcp_27_19