



## Review

## Seizures in the neonate: A review of etiologies and outcomes

Francesco Pisani<sup>a</sup>, Carlotta Spagnoli<sup>b</sup>, Raffaele Falsaperla<sup>c</sup>, Lakshmi Nagarajan<sup>d</sup>,  
Georgia Ramantani<sup>e,\*</sup>

<sup>a</sup> Child Neuropsychiatry Unit, Medicine and Surgery Department, University of Parma, Italy

<sup>b</sup> Child Neurology Unit, Department of Pediatrics, Azienda USL-IRCCS, Reggio Emilia, Italy

<sup>c</sup> Neonatal Intensive Care Unit, University-Hospital Policlinico Vittorio Emanuele, Catania, Italy

<sup>d</sup> Children's Neuroscience Service, Department of Neurology, Perth Children's Hospital, Australia

<sup>e</sup> Department of Neuropediatrics, University Children's Hospital Zurich, Switzerland



## ARTICLE INFO

## Keywords:

Neonatal seizures  
Acute symptomatic  
Provoked seizures  
Neonatal epilepsies  
Epileptogenesis

## ABSTRACT

Neonatal seizures occur in their majority in close temporal relation to an acute brain injury or systemic insult, and are accordingly defined as acute symptomatic or provoked seizures. However less frequently, unprovoked seizures may also present in the neonatal period as secondary to structural brain abnormalities, thus corresponding to structural epilepsies, or to genetic conditions, thus corresponding to genetic epilepsies. Unprovoked neonatal seizures should be thus considered as the clinical manifestation of early onset structural or genetic epilepsies that often have the characteristics of early onset epileptic encephalopathies. In this review, we address the conundrum of neonatal seizures including acute symptomatic, remote symptomatic, provoked, and unprovoked seizures, evolving to post-neonatal epilepsies, and neonatal onset epilepsies. The different clinical scenarios involving neonatal seizures, each with their distinct post-neonatal evolution are presented. The structural and functional impact of neonatal seizures on brain development and the concept of secondary epileptogenesis, with or without a following latent period after the acute seizures, are addressed. Finally, we underline the need for an early differential diagnosis between an acute symptomatic seizure and an unprovoked seizure, since it is associated with fundamental differences in clinical evolution. These are crucial aspects for neonatal management, counselling and prognostication. In view of the above aspects, we provide an outlook on future strategies and potential lines of research in this field.

## 1. Introduction

Seizures are the most frequent neurological sign observed in the neonatal intensive care unit and occur in their majority in close temporal relation to an acute brain injury or systemic insult, with or without identifiable structural abnormalities [1]. These events are defined as acute symptomatic or provoked seizures. Although these two terms are often used interchangeably, acute symptomatic seizures are in fact defined as resulting from an acute brain injury, such as stroke, trauma or brain infection, whereas provoked seizures are defined as resulting from transient and reversible brain alterations of metabolic or toxic origin [2].

Though less frequently, unprovoked seizures may also present in the

neonatal period [3]. These are defined as seizures occurring in the absence of a potentially causative clinical condition or beyond the interval estimated for the occurrence of acute symptomatic seizures [4]. Unprovoked seizures can be secondary to structural brain abnormalities, such as malformations of cortical development and prenatal ischemic lesions [5,6], thus corresponding to structural epilepsies, or to genetic conditions, such as ion channel and vitamin-dependent disorders, thus corresponding to genetic epilepsies [7]. Of note, the latest, multi-parametric and non-mutually exclusive etiologic classification of the epilepsies by the ILAE [7], has included the increasingly appreciated genetically-determined structural epilepsies, at the interface of genetics and focal, surgically remediable epilepsy [8].

**Abbreviations:** ILAE, International League Against Epilepsy; aEEG, amplitude-integrated EEG; CDG, congenital disorders of glycosylation; HIE, hypoxic-ischemic encephalopathy; HSV, herpes simplex virus; JAK/STAT, Janus kinase/signal transducer and activator of transcription; mTORC, mammalian target of rapamycin; trkB, tyrosine receptor kinase B; PLCc1, phospholipase Cc1; TLR4, Toll-like receptor 4; HFO, high-frequency oscillations.

\* Corresponding author at: University Children's Hospital Zurich, Steinwiesstrasse 75, 8032 Zurich, Switzerland.

E-mail address: [georgia.ramantani@kispi.uzh.ch](mailto:georgia.ramantani@kispi.uzh.ch) (G. Ramantani).

<https://doi.org/10.1016/j.seizure.2020.12.023>

Received 12 July 2020; Received in revised form 24 December 2020; Accepted 26 December 2020

Available online 4 January 2021

1059-1311/© 2020 The Author(s). Published by Elsevier Ltd on behalf of British Epilepsy Association. This is an open access article under the CC BY license

(<http://creativecommons.org/licenses/by/4.0/>).

## 2. Overall incidence of neonatal seizures

Irrespective of their classification as acute symptomatic events or as manifestations of a neonatal-onset epilepsy, neonatal seizures occur with an estimated incidence of 1/1000 to 5/1000 live births in population-based studies [9–14] but a 8.6/1000 rate in a NICU-based study [15], with considerably higher rates for preterms. In addition, the incidence of neonatal seizures is hard to define, since the majority of epidemiological studies derive from clinical observation alone [9,10,16] that is known to be often unreliable [17]. Recently, in an epidemiological study considering only EEG-confirmed neonatal seizures [18], a 5.0/1000 incidence was reported for neonates of 31–36 weeks of gestation, 54.9/1.000 for those of 28–30 weeks of gestation, and 85.6/1000 for neonates of <28 weeks of gestation. Furthermore, the risk of neonatal seizures is increasing with decreasing birth weight [19]. It should be noted that the discrepancy in the incidence rates of neonatal seizures between different studies is due not only to disparities in the gestational age and birth weight of affected neonates, but also to disparities in the applied diagnostic criteria.

## 3. Limits in diagnosing neonatal seizures

Many studies, particularly in the past decades, lack the verification of video-EEG recordings for the diagnosis of neonatal seizures [20,21]. However, EEG-confirmation is absolutely mandatory to avoid misdiagnosis, particularly in preterm infants with their wide spectrum of uncoordinated movements especially in sick term neonates, considering the frequently subtle seizure semiology [22–24]. The high rate of uncoupling, with an abundance of electrographic only seizures in affected neonates, adds to this challenge [25–27]. The majority of neonatal seizures are subclinical and thus only identified by their EEG signatures [3].

Continuous EEG monitoring is clearly the only means to reliably detect neonatal seizures, promptly initiate their treatment, and monitor treatment success [28]. EEG traces with clear and sustained discharges of >10 s duration indicate electrical or electro-clinical seizures [29] and ictal EEG patterns are often focal in origin, while not necessarily corresponding to an underlying focal pathology [30]. An integrative approach to neuromonitoring in high-risk neonates with simultaneous video-EEG recording and, ideally, a multicamera setup instead of the standard single-camera, can significantly increase diagnostic accuracy [31]. However, continuous EEG monitoring is expensive, time-consuming, and moderately invasive, while its real-time interpretation is prohibitive, since it would require particularly skilled medical personnel to be available around-the-clock in neonatal intensive care units [32].

In light of these limitations, amplitude-integrated EEG (aEEG) has gained ground in the last decade, as it is readily available, less invasive, easy to set-up, and enables prolonged recordings. aEEG is very effective in the detection of prolonged seizures and status epilepticus [33], but may miss brief and focal seizures as well as those associated with low-amplitude ictal EEG patterns that constitute a significant proportion of neonatal seizures, particularly in preterms [34–36]. In addition, recently developed seizure detection algorithms deriving from EEG and EKG data [37], from EEG data alone [38–40], or from movement analysis [29,41–43], have the potential to overcome the hurdles of continuous EEG monitoring interpretation, and facilitate as well as expedite the diagnosis of neonatal seizures by providing a real-time decision support. Overall, automated seizure detection is promising, but still requires validation for use in everyday clinical practice.

## 4. Acute symptomatic seizures

Acute events leading to brain injury, such as hypoxic-ischemic encephalopathy (HIE), cerebral infarction, and haemorrhage, are responsible for the vast majority of acute symptomatic seizures in neonates,

accounting for approximately 75 % of cases in term neonates [44–46]. Intraventricular haemorrhage represents the most frequent aetiology in preterms, ranging from 16 % to 45 % of cases. Acute, transient brain dysfunction is the underlying cause of seizures in neonates with drug-related side-effects, acute withdrawal from toxic drugs or transient metabolic disorders, though these cases have drastically decreased in the last decades due to improvements in neonatal care [47].

In 84 % of term neonates, acute symptomatic seizures occur within the first three days of life [44]. The *condicio sine qua non* in these clinical scenarios is the presence of an identifiable aetiology which is temporally related to the seizure onset. In fact, the distinction between acute and remote seizures is based on the time of seizure onset with respect to the causal event: while acute seizures have an onset up to one week after a known event, remote seizures occur later on [4]. However, this temporal distinction between acute and remote seizures in neonates is particularly challenging, as structural or metabolic neonatal epilepsies can also present with a seizure onset in the first week of life. It should be noted that, although neonates with acute brain injury have an increased risk of developing post-neonatal epilepsy due to secondary epileptogenesis [48, 49], by definition acute symptomatic seizures are unlikely to recur, unless the underlying acute causal condition recurs [50].

## 5. Neonatal epilepsy vs. remote symptomatic seizures

While the majority of neonatal seizures is related to acute brain injury, about 15 % of neonates feature neonatal epilepsy syndromes, due to either congenital brain malformations in 41 %, or to genetic aetiologies in 42 % of this subgroup, with a 9% overlap between structural and genetic aetiologies [51]. In this light, unprovoked neonatal seizures should be considered as the clinical manifestation of early onset epilepsy, of structural or genetic origin that have the characteristics of epileptic encephalopathies. High-resolution neuroimaging in the first weeks of life [52], together with a thorough biochemical screening [53] and genetic workup [54] are essential for the identification of the underlying aetiology, the initiation of the optimal treatment, and for counselling and prognostication in neonatal epilepsies [3].

The two epilepsy syndromes with neonatal onset recognized by the ILAE [7], early infantile epileptic encephalopathy with burst-suppression (Ohtahara syndrome) and early myoclonic encephalopathy, are of structural or genetic/metabolic origin, with Ohtahara syndrome most usually attributable to structural and early myoclonic encephalopathy to genetic/metabolic causes. These neonatal epilepsy syndromes present with distinct EEG patterns and seizure types, they are highly refractory, and carry an adverse prognosis [55–58]. Early-onset electroclinical syndromes of genetic origin are overall relatively rare, accounting for up to 6% of neonatal seizures [51], but they are invariably associated with a high seizure burden, poor response to treatment, mortality, and significant morbidity with severe neurodevelopmental outcomes. Only the so-called benign, self-limiting familial neonatal epilepsy [59–62], associated with pathogenic variants in two potassium channel subunit genes, is expected to resolve within the first year of life. Most patients with benign familial neonatal epilepsy develop normally, although some affected individuals develop intellectual disability that becomes noticeable in early childhood [63].

Inborn errors of metabolism, such as antequitin- and PNPO-deficiency, congenital hypophosphatasia, molybdenum cofactor deficiency, isolated sulfite oxidase deficiency, neonatal non-ketotic hyperglycinemia, organoacidurias, congenital disorders of glycosylation (CDG), Zellweger syndrome, and adenylosuccinate lyase deficiency [3] present with seizures in early life that should be appreciated in the context of early-onset genetic epilepsies with a neurometabolic origin. Early diagnosis according to a standardised diagnostic algorithm is crucial, since it enables specific treatment in some of these metabolic early onset neonatal epilepsies [3,64], otherwise seizures are commonly drug-resistant and outcome is often adverse [65–67].

Structural epilepsies on the ground of neuronal migration disorders,

such as tuberous sclerosis, focal cortical dysplasia, hemimegalencephaly, lissencephaly, subcortical band heterotopia, periventricular nodular heterotopia, schizencephaly and polymicrogyria, have been increasingly recognised as neonatal seizure substrates due to advanced neuroimaging [68] and account for 5–9 % in contemporary cohorts [44,51]. These patients feature catastrophic drug-resistant epilepsies with high morbidity and mortality rates and should be identified at an early stage based on seizure semiology, EEG findings and high-resolution neuroimaging, since they may be excellent candidates for epilepsy surgery [6,69–71]. Early presurgical evaluation and surgical intervention for structural epilepsies in this age group is crucial [54], since, beyond seizure freedom in the majority of children, treatment success translates in optimal cognitive development [72].

It should be noted that one third of neonates with brain malformations as their primary seizure aetiology may also feature acute brain insults, such as HIE or cerebral infection, that in turn predispose to acute symptomatic seizures [51]. This observation underlines the need for comprehensive diagnostics in neonates with seizures, in order to differentiate neonatal onset epilepsies from acute and, later, remote symptomatic seizures. Neuroimaging, together with pre- and perinatal history, electroclinical features and neurological examination, can play an important role in the differential diagnosis [73,74], as it can highlight the pattern and extent of brain injury, characterize it as either pre-, peri- or postnatal, suggest its nature as acquired, congenital (i.e. cortical malformations), or genetic.

## 6. Clinical scenarios in the neonatal period

Neonatal seizures are a frequent clinical manifestation in the neonatal period and they can present within the framework of four clinical scenarios, each with a distinct post-neonatal evolution (Fig. 1). In scenarios A, C, and D, neonatal seizures correspond to acute symptomatic seizures that may be self-limiting (A), initially stop but eventually evolve after a latent period in post-neonatal epilepsy (C), or never stop, but directly evolve to post-neonatal epilepsy (D), whereas in scenario B, neonatal seizures correspond to the first manifestation of early-onset structural or genetic epilepsy.

It should be noted that, although these four scenarios for neonatal seizure presentation are conceptually useful, in practice the categorization of patients into the scenarios A, B, C or D may not be possible until well into the post-neonatal period. In addition, the same aetiology (e.g. HIE), can result in different clinical expressions depending on the injury severity, other co-morbidities, or underlying genetic factors.

**A. Acute symptomatic seizures clearly related to an acute brain insult and thus self-limiting.** In particular, neonatal seizures occurring up to 72 h

after birth are predominantly acute symptomatic, and may be associated with stroke, bacterial meningitis, intrauterine infection, intraventricular haemorrhage in preterm neonates, drug withdrawal, and metabolic perturbances [75]. These neonatal seizures usually stop a few days after their onset, i.e. a few days after the acute brain insult, regardless of the therapeutic intervention. Early identification of the precipitating insult (s) is mandatory and the required treatment should be started promptly. These neonates do not have an enduring predisposition to recurrent seizures, therefore prolonged treatment, after the acute stage, is not required [76].

**B. Unprovoked seizures/remote symptomatic seizures, secondary to structural brain abnormalities or to a genetic condition.** These neonatal seizures correspond to structural or genetic epilepsies with onset in the first days of life. They usually respond poorly to antiseizure-drugs that cannot be withdrawn at discharge in most cases. These epilepsies are defined by the ILAE as occurring in the absence of a potentially responsible acute clinical condition or beyond the interval estimated for the occurrence of acute symptomatic seizures [7]. In fact, epilepsy is defined by the ILAE as “a disorder characterized by enduring predisposition to generate epileptic seizures” [77]. In addition to structural and genetic epilepsies, seizures occurring due to a brain insult secondary to a congenital cytomegalovirus infection or other congenital infections are also considered remote symptomatic [4].

**C. Acute symptomatic seizures initially stopping within a few days or weeks, but eventually evolving after a latent period of variable duration in post-neonatal epilepsy.** About 18–33 % of survivors from neonatal seizures present unprovoked, remote symptomatic seizures, most of them within the first year of life [48,49,78,79]. Usually, unprovoked epileptic seizures in these children coincide with other significant disabilities such as cerebral palsy and cognitive impairment [19,80]. In conditions such as perinatal arterial ischemic stroke, the risk of developing post-neonatal epilepsy is rather high, with a latency of over a decade from the acute brain insult to the post-neonatal epilepsy [81]. In children with perinatal arterial ischemic stroke, the incidence of active epilepsy during the first decade of life is 54 % for those with a history of neonatal seizures, and neonatal seizures themselves have been acknowledged as the only independent predictor of remote seizures in this population [82].

**D. Acute symptomatic seizures that never stop, but directly evolve to post-neonatal epilepsy.** In these neonates, the acute aetiology has induced a particularly severe brain injury resulting in unprovoked seizures in close temporal proximity with the acute seizure onset, without a latent (seizure-free) period. In this scenario, the severe acute brain injury gives rise to impaired plasticity due to a significant rearrangement of neuronal networks in early developmental stages [83], so that the temporal

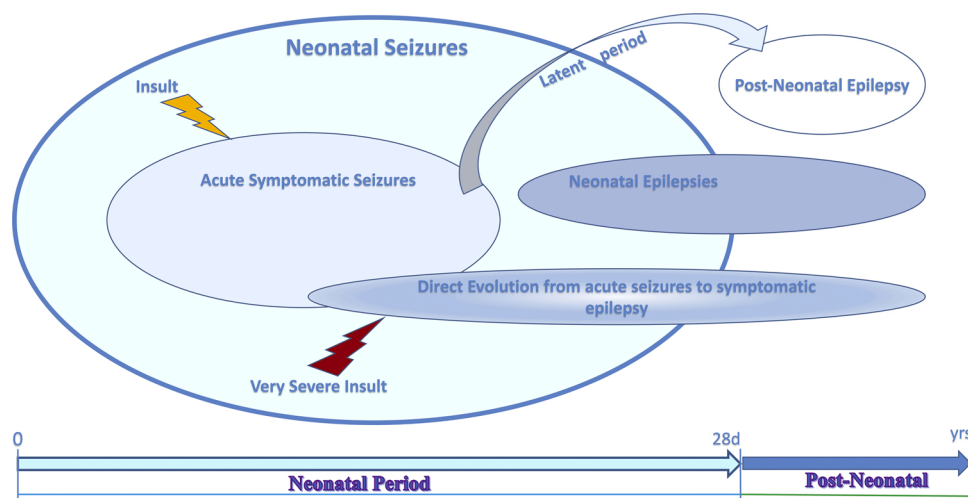

Fig. 1. Different clinical scenarios involving seizures in the neonatal period and their distinct post-neonatal evolution.

distinction between acute-stage seizures and remote ones is not clearly discernible. This last clinical scenario is rare, but may be encountered more often in (1) infectious encephalitis [84], (2) severe hypoxic ischemic encephalopathy (HIE) [85,86], and (3) neonatal hypoglycaemia [87]. It should, however, be noted that all three aetiologies may under certain circumstances potentially result in scenarios A and C, i.e. in acute symptomatic seizures that are either self-limiting or initially stop and later evolve into post-neonatal epilepsy after a latent period.

### 6.1. Examples of specific etiologies

#### 6.1.1. Viral encephalitis, HIE and hypoglycemia

Viral encephalitis is a common aetiology of seizures in all age groups, including neonates, and herpes simplex is the most common cause of sporadic encephalitis [84,88]. The estimated incidence of herpes encephalitis is 1/250 000–500 000 per year, concerning children and adolescents in one-third of cases, with a particularly high risk for severe neurological sequelae in very young children [89]. The necrotizing impact of the herpes simplex virus results in cortical scars that give rise to post-infectious epilepsy following encephalitis arises from regions with that are usually well-discernible in MRI [89]. Over 90 % of herpes encephalitis cases are linked to HSV-1 [90]. In HSV-1 encephalitis, brain damage can be widespread and severe, usually involving the frontal and temporal lobes as well as the insular cortex [89], and seizures occur in more than half of patients [91,92], with a significant seizure burden already at an early stage. Remote unprovoked seizures occur in 42–60 % of patients after HSV-1 encephalitis and are often intractable [93]. The processes of epileptogenesis involved in the generation of acute and remote seizures have not been fully understood so far [94–96]. Experimental studies in encephalitis-induced epilepsy have documented an activation of Toll-like receptors as a result of a brain affection by neurotropic viruses, although further studies will be needed to further clarify the mechanisms underlying epileptogenesis in these patients [97].

#### 6.1.2. Viral encephalitis, HIE and hypoglycemia

In severe HIE, acute seizures themselves may augment injury to the developing brain additional to that caused by the underlying aetiology [3,96,98], eventually evolving into structural epilepsy, with a high propensity for seizure recurrence. HIE represents the most important aetiology of neonatal seizures [47] and is responsible for 15–20 % of neonatal mortality as well as for major disabilities in the survivors, including epilepsy in 9–33 % [99]. Neonates with seizures in the context of HIE have a higher seizure burden, directly related to the severity of brain injury [83,100]. Those with a more severe brain injury, particularly those with involvement of the basal ganglia or watershed areas, have a higher risk of post-neonatal epilepsy [101,102]. The exact mechanisms of epileptogenicity are yet not completely understood but these may be partly related to a synaptic reorganization as a result of the neuronal injury [103,104] that culminates in particularly hyper-excitable cortical-brainstem neuronal networks, potentially modulated by basal ganglia disinhibition [105]. These changes lead to the occurrence of unprovoked, recurrent seizures, usually after a seizure-free latent period, as evidenced in clinical and experimental studies [86,106,107]. However, in particularly severe cases, this latent period may not be present, and acute symptomatic seizures may be directly followed by recurrent unprovoked seizures without evidence of a seizure-free period [106,108].

#### 6.1.3. Hypoglycemia

Neonates with HIE are at increased risk of depleting their energy stores and developing hypoglycaemia [109] that, in turn, has been acknowledged as an independent predictor of mortality, seizures, and severity of encephalopathy in HIE [110–113]. Irrespective of HIE, hypoglycaemia is a common issue in neonates, presenting in one third of those with neonatal encephalopathy [110,111]. In addition to visual

impairment [114], and cognitive deficits [115,116], neonatal hypoglycaemia has been associated with focal epilepsy [117,118]. In fact, several studies have demonstrated an occipital pattern of brain injury [73,114], with haemorrhagic lesions in the acute stage giving way to gliosis and atrophy in later stages [118] that, eventually give rise to posterior cortex epilepsies [119]. Occipital lobe epilepsies secondary to neonatal hypoglycaemia are refractory to treatment and carry a high risk of status epilepticus in the first years of life, even though some cases may enter remission in late childhood and adolescence [117]. HIE in term infants may also lead to posterior cortex epilepsy, adding to the complexity of differential diagnostics, particularly since HIE and hypoglycaemia may coexist, adding to the brain injury caused by each of the two conditions alone [120].

## 7. Epileptogenesis in the developing brain

The notion that neonatal seizures beget seizures is of paramount importance for seizure management in neonates, although the precise mechanisms of secondary epileptogenesis in the neonatal brain have not been conclusively clarified [121–123]. Experimental evidence supports that neonatal seizures lead to an increased susceptibility to seizures later in life [124]. Neonatal seizures in animal models, particularly when recurrent or prolonged, have been shown to augment seizure susceptibility depending on the age at insult [125] and on pre-existing brain damage, i.e. in the context of HIE [126]. The processes of secondary epileptogenesis are complex and can include loss of GABAergic interneurons, a shift back from the expression of the chloride exporter KCC2 to the chloride importer NKCC1, neuroinflammation with microglial activation and astrogliosis, and alterations in various signalling pathways, including the Janus kinase/signal transducer and activator of transcription (JAK/STAT), the mammalian target of rapamycin complex (mTORC), the BDNF/tyrosine receptor kinase B (trkB)/phospholipase Cc1 (PLCc1), and the IL-1R1/Toll-like receptor 4 (TLR4) pathways [97, 127–131]. On the other hand, clinical evidence supports that neonatal seizures, particularly when recurrent or prolonged, increase the risk for postneonatal epilepsy [132], whereas their effect is linked to the specific stage in brain development, with preterm neonates at higher risk [133].

The distinction between the clinical scenarios C and D, i.e. of secondary epileptogenesis with or without a latent period following the acute symptomatic seizures, is supported by both extensive experimental data in neonatal animal models and growing clinical evidence. Between the acute symptomatic seizures and the onset of recurrent unprovoked seizures [107], a latent period of further molecular and structural changes occurs, ultimately rendering the brain hyperexcitable and able to chronically generate seizures. Several types of brain insults occurring in the perinatal period, including stroke, severe HIE and cerebral infections, can promote such processes. Whether the cascades of molecular, structural and cellular mechanisms involved in secondary epileptogenesis differ according to the distinct transient epileptogenic insults and to what extent is yet unclear. However, different aetiologies seem to share common pathways [97]. The duration of the latent period can vary widely in both human and experimental models, ranging from days to months or years, possibly depending on the severity or nature of the process [127,128,134].

Interestingly, the universality of the concept of a “latent period” has been called into question and the presence of a latent period should no longer be considered a necessary prerequisite for or a global precursor of secondary epileptogenesis. Recent data both from animal models and from scalp and invasive EEG recordings in intensive care patients with brain injury suggest that subclinical and clinical seizures beginning during the acute phase of brain injury continue without significant interruption into the chronic epilepsy phase [134].

Although the precise mechanisms of epileptogenesis is yet unknown, it may be hypothesized that initial focal subclinical discharges in the context of a minimally injured brain may face inhibition to seizure spread that is bound to delay the appearance of clinical seizures and lead



to the clinical scenario C, with unprovoked seizures following a latent period after acute symptomatic seizures. However, if the initial damage is more severe and affects key brain structures such as the thalamus and basal ganglia [101,102], even the earliest focal discharges will be able to spread and produce clinical seizures [135]. In this light, the latent period corresponds to a process towards a gradually decreasing seizure threshold, as in kindling models, that leads to the recruitment of further brain areas along the maturation of epileptic networks [136,137]. The duration of this process is bound to vary according to the age of the patient as well as to the localization and severity of brain injury. However, despite recent advances in related research fields, the appreciation of the aetiology-specific progress of epileptogenicity remains an enigma [127].

## 8. Clinical management and prognosis

Current evidence supports the need for an early differential diagnosis between an acute symptomatic seizure and an unprovoked seizure, as this has significant implications in guiding patient management, counselling and prognostication, since it is associated with differences in clinical evolution.

Despite a mere 50–64 % response rate over the first 48 h after seizure onset in neonates [138,139], phenobarbital is still the drug of first choice for the management of acute symptomatic neonatal seizures [140], due to an older randomized controlled trial comparing phenobarbital to phenytoin [138] and a more recent randomized controlled trial comparing phenobarbital to levetiracetam [139] as well as due to the clinical experience accumulated over the last decades [141]. On the other hand, several anti-seizure medications, such as levetiracetam [21, 142,143] and topiramate [144], have emerged as viable alternatives with the potential to address age-specific mechanisms and challenges, whereas other anti-seizure drugs such as lidocaine and bumetanide are still under scrutiny due to cardiotoxicity [145–147] and ototoxicity [148,149] concerns.

Most clinical studies have been performed in the context of acute symptomatic seizures and rarely in remote symptomatic epilepsies, whereas for some genetic epilepsies, evidence supporting the use of more tailored pharmacological approaches has only recently become available [150–154]. In benign familial neonatal epilepsy, associated in >80 % of patients with mutations in KCNQ2 or KCNQ3, which regulate a potassium current, early diagnosis and treatment with oral carbamazepine is the key for rapidly attaining seizure freedom and normal cognitive development [150]. In the same line, patients with SCN1A mutations and early epilepsy onset in the first weeks of life may profit from treatment with sodium channel blockers, whereas other anti-seizure drugs are less effective [154]. Interestingly, this favourable response to sodium channel blockers clinically has been linked to gain-of-function mutations.

Clinical observations suggest that neonatal seizures usually abate after a few days, independent of therapeutic intervention [155], allowing withdrawal of antiseizure medications before discharge [156], although neither specific guidelines nor uniform duration treatment strategy yet exist [157]. Furthermore, there is no evidence that a protracted treatment can have a role in preventing the risk of recurrent unprovoked seizures later in life, as reportedly occurring in 18–25 % of cases [80]. On the contrary, there is evidence that prolonged treatment with phenobarbital may have deleterious effects on the developing brain [158–160].

At present, while we are able to correctly identify neonates at high risk for epilepsy and for an unfavourable outcome [132,161,162], we still do not have the therapeutic tools necessary to prevent the development of epilepsy following acute symptomatic seizures, as early prophylaxis with high doses of phenobarbital does not suffice to avert later seizure occurrence [163]. On the other hand, the increasingly available genetic testing for neonates with seizures together with a growing body of evidence regarding the optimal pharmacologic

treatment of genetic epilepsies may offer a window of opportunity for these particular subgroup of neonates [164,165].

## 9. Future strategies

Numerous potential lines of research arise from the topics addressed in this review. Does structural brain damage, as in cerebral haemorrhage, represent an epiphenomenon of an underlying genetic cause or does it actually contribute to secondary epileptogenesis [94]? Do electrographic seizures and periodic epileptic discharges documented in EEG during the acute brain insult predict later epilepsy? What is the role of high-frequency oscillations (HFO) in predicting epileptogenesis following brain injury in humans [166–169]? Will these arise as potent predictors of post-insult epilepsy, as demonstrated in animal models [170,171]? Will we succeed in designing antiepileptogenic drugs [107] and in reducing the severity of acute brain injury so as to avert its detrimental impact on the developing brain [127]? Clinical studies have an important role in further identifying the electroclinical and neuroimaging features that are associated with different temporal patterns of evolution from acute symptomatic seizures to later epilepsy. Advances in pattern recognition are expected to not only improve our theoretical understanding regarding this evolution, but also to facilitate the accurate classification and therefore the optimal management of neonatal seizures in the future.

## Declaration of Competing Interest

We the undersigned declare that the manuscript “The Conundrum of Neonatal Seizures: Acute Symptomatic, Remote Symptomatic, Provoked, Unprovoked Seizures, evolving to Post-neonatal Epilepsies, and Neonatal Onset Epilepsies” is original, has not been published before and is not currently being considered for publication elsewhere.

We confirm that all authors have participated in (a) conception and design; (b) drafting the article or revising it critically for important intellectual content; and (c) approval of the final version and that there are no other persons who satisfied the criteria for authorship but are not listed. We further confirm that the order of authors listed in the manuscript has been approved by all of us.

We understand that the Corresponding Author is the sole contact for the Editorial process. She is responsible for communicating with the other authors about progress, submissions of revisions and final approval of proofs.

The authors have no affiliation with any organization with a direct or indirect financial interest in the subject matter discussed in the manuscript

## References

- [1] Volpe JJ. *Neurology of the newborn*. 5th edition. Philadelphia: Elsevier Ltd, Oxford; 2008.
- [2] Gunawardane N, Fields M. Acute symptomatic seizures and provoked seizures: to treat or not to treat? *Curr Treat Options Neurol* 2018;20:41. <https://doi.org/10.1007/s11940-018-0525-2>.
- [3] Ramantani G, Schmitt B, Plecko B, Pressler RM, Wohlrab G, Klebermass-Schrehof K, et al. Neonatal seizures-are we there yet? *Neuropediatrics* 2019;50: 280–93. <https://doi.org/10.1055/s-0039-1693149>.
- [4] Beghi E, Carpio A, Forsgren L, Hesdorffer DC, Malmgren K, Sander JW, et al. Recommendation for a definition of acute symptomatic seizure. *Epilepsia* 2010; 51:671–5. <https://doi.org/10.1111/j.1528-1167.2009.02285.x>.
- [5] Kadish NE, Bast T, Reuner G, Wagner K, Mayer H, Schubert-Bast S, et al. Epilepsy surgery in the first 3 years of life: predictors of seizure freedom and cognitive development. *Neurosurgery* 2019;84:E368–77. <https://doi.org/10.1093/neuros/nyy376>.
- [6] Ramantani G, Kadish NE, Strobl K, Brandt A, Stathi A, Mayer H, et al. Seizure and cognitive outcomes of epilepsy surgery in infancy and early childhood. *Eur J Paediatr Neurol* 2013;17:498–506. <https://doi.org/10.1016/j.ejpn.2013.03.009>.
- [7] Scheffer IE, Berkovic S, Capovilla G, Connolly MB, French J, Guilhoto L, et al. ILAE classification of the epilepsies: position paper of the ILAE commission for classification and terminology. *Epilepsia* 2017;58:512–21. <https://doi.org/10.1111/epi.13709>.

- [8] Stevelink R, Sanders MWC, Tuinman MP, Brilstra EH, Koeleman BPC, Jansen FE, et al. Epilepsy surgery for patients with genetic refractory epilepsy: a systematic review. *Epileptic Disord* 2018;20:99–115. <https://doi.org/10.1684/epd.2018.0959>.
- [9] Glass HC, Pham TN, Danielsen B, Towner D, Glidden D, Wu YW. Antenatal and intrapartum risk factors for seizures in term newborns: a population-based study, California 1998–2002. *J Pediatr* 2009;154:24–8. <https://doi.org/10.1016/j.jpeds.2008.07.008>. e1.
- [10] Saliba RM, Annegers JF, Waller DK, Tyson JE, Mizrahi EM. Incidence of neonatal seizures in Harris County, Texas, 1992–1994. *Am J Epidemiol* 1999;150:763–9. <https://doi.org/10.1093/oxfordjournals.aje.a010079>.
- [11] Ronen GM, Penney S, Andrews W. The epidemiology of clinical neonatal seizures in Newfoundland: a population-based study. *J Pediatr* 1999;134:71–5. [https://doi.org/10.1016/s0022-3476\(99\)70374-4](https://doi.org/10.1016/s0022-3476(99)70374-4).
- [12] Holden KR, Mellits ED, Freeman JM. Neonatal seizures. I. Correlation of prenatal and perinatal events with outcomes. *Pediatrics* 1982;70:165–76.
- [13] Lanska MJ, Lanska DJ. Neonatal seizures in the United States: results of the national hospital discharge survey, 1980–1991. *Neuroepidemiology* 1996;15:117–25. <https://doi.org/10.1159/000109898>.
- [14] Lanska MJ, Lanska DJ, Baumann RJ, Kryscio RJ. A population-based study of neonatal seizures in Fayette County, Kentucky. *Neurology* 1995;45:724–32.
- [15] Sheth RD, Hobbs GR, Mullett M. Neonatal seizures: incidence, onset, and etiology by gestational age. *J Perinatol Off J Calif Perinat Assoc* 1999;19:40–3. <https://doi.org/10.1038/sj.jp.7200107>.
- [16] Hall DA, Wadwa RP, Goldenberg NA, Norris JM. Maternal risk factors for term neonatal seizures: population-based study in Colorado, 1989–2003. *J Child Neurol* 2006;21:795–8. <https://doi.org/10.1177/08830738060210092001>.
- [17] Malone A, Ryan CA, Fitzgerald A, Burgoyne L, Connolly S, Boylan GB. Interobserver agreement in neonatal seizure identification. *Epilepsia* 2009;50:2097–101. <https://doi.org/10.1111/j.1528-1167.2009.02132.x>.
- [18] Pisani F, Facini C, Bianchi E, Giussani G, Piccolo B, Beghi E. Incidence of neonatal seizures, perinatal risk factors for epilepsy and mortality after neonatal seizures in the province of Parma, Italy. *Epilepsia* 2018;59:1764–73. <https://doi.org/10.1111/epi.14537>.
- [19] Uria-Avellanal C, Marlow N, Rennie JM. Outcome following neonatal seizures. *Semin Fetal Neonatal Med* 2013;18:224–32. <https://doi.org/10.1016/j.siny.2013.01.002>.
- [20] Fürwentsches A, Bussmann C, Ramantani G, Ebinger F, Philipp H, Pöschl J, et al. Levetiracetam in the treatment of neonatal seizures: a pilot study. *Seizure* 2010;19:185–9. <https://doi.org/10.1016/j.seizure.2010.01.003>.
- [21] Ramantani G, Ikonomidou C, Walter B, Rating D, Dinger J. Levetiracetam: safety and efficacy in neonatal seizures. *Eur J Paediatr Neurol EJPN Off J Eur Paediatr Neurol Soc* 2011;15:1–7. <https://doi.org/10.1016/j.ejpn.2010.10.003>.
- [22] Orivoli S, Facini C, Pisani F. Paroxysmal nonepileptic motor phenomena in newborn. *Brain Dev* 2015. <https://doi.org/10.1016/j.braindev.2015.01.002>.
- [23] Facini C, Spagnoli C, Pisani F. Epileptic and non-epileptic paroxysmal motor phenomena in newborns. *J Matern Fetal Neonatal Med* 2016;29:3652–9. <https://doi.org/10.3109/14767058.2016.1140735>.
- [24] Lloyd RO, O'Toole JM, Pavlidis E, Filan PM, Boylan GB. Electrographic seizures during the early postnatal period in preterm infants. *J Pediatr* 2017;187:18–25. <https://doi.org/10.1016/j.jpeds.2017.03.004>. e2.
- [25] Boylan GB, Stevenson NJ, Vanhatalo S. Monitoring neonatal seizures. *Semin Fetal Neonatal Med* 2013;18:202–8. <https://doi.org/10.1016/j.siny.2013.04.004>.
- [26] Weiner SP, Painter MJ, Geva D, Guthrie RD, Scher MS. Neonatal seizures: electroclinical dissociation. *Pediatr Neurol* 1991;7:363–8. [https://doi.org/10.1016/0887-8994\(91\)90067-u](https://doi.org/10.1016/0887-8994(91)90067-u).
- [27] Scher MS, Alvin J, Gaus L, Minnigh B, Painter MJ. Uncoupling of EEG-clinical neonatal seizures after antiepileptic drug use. *Pediatr Neurol* 2003;28:277–80.
- [28] Shellhaas RA, Chang T, Tsuchida T, Scher MS, Riviello JJ, Abend NS, et al. The American clinical neurophysiology society's guideline on continuous electroencephalography monitoring in neonates. *J Clin Neurophysiol* 2011;28:611–7.
- [29] Pisani F, Spagnoli C, Pavlidis E, Facini C, Kouamou Ntonfo GM, Ferrari G, et al. Real-time automated detection of clonic seizures in newborns. *Clin Neurophysiol* 2014;125:1533–40. <https://doi.org/10.1016/j.clinph.2013.12.119>.
- [30] Nagarajan L, Ghosh S, Palumbo L. Ictal electroencephalograms in neonatal seizures: characteristics and associations. *Pediatr Neurol* 2011;45:11–6.
- [31] Pisani F, Pavlidis E, Cattani L, Ferrari G, Raheli R, Spagnoli C. Optimizing detection rate and characterization of subtle paroxysmal neonatal abnormal facial movements with multi-camera video-electroencephalogram recordings. *Neuropediatrics* 2016;47:169–74. <https://doi.org/10.1055/s-0036-1582245>.
- [32] Nagarajan L, Ghosh S. Role of the video EEG in neonates with seizures. *Neonatal seizures curr. Manag. Future chall.* London, UK: Mac Keith Press; 2016. p. 1–11.
- [33] Mastrangelo M, Fiocchi I, Fontana P, Gorgone G, Lista G, Belcastro V. Acute neonatal encephalopathy and seizures recurrence: a combined aEEG/EEG study. *Seizure* 2013;22:703–7. <https://doi.org/10.1016/j.seizure.2013.05.006>.
- [34] Pisani F, Pavlidis E. The role of electroencephalogram in neonatal seizure detection. *Expert Rev Neurother* 2018;18:95–100. <https://doi.org/10.1080/14737175.2018.1413352>.
- [35] Rakshashbuvankar A, Paul S, Nagarajan L, Ghosh S, Rao S. Amplitude-integrated EEG for detection of neonatal seizures: a systematic review. *Seizure* 2015;33:90–8. <https://doi.org/10.1016/j.seizure.2015.09.014>.
- [36] Rakshashbuvankar A, Rao S, Palumbo L, Ghosh S, Nagarajan L. Amplitude integrated electroencephalography compared with conventional video EEG for neonatal seizure detection: a diagnostic accuracy study. *J Child Neurol* 2017;32:815–22. <https://doi.org/10.1177/0883073817707411>.
- [37] Greene BR, Boylan GB, Reilly RB, de Chazal P, Connolly S. Combination of EEG and ECG for improved automatic neonatal seizure detection. *Clin Neurophysiol* 2007;118:1348–59.
- [38] Deburghgraeve W, Cherian PJ, De Vos M, Swarte RM, Blok JH, Visser GH, et al. Automated neonatal seizure detection mimicking a human observer reading EEG. *Clin Neurophysiol* 2008;119:2447–54.
- [39] Cherian PJ, Deburghgraeve W, Swarte RM, De Vos M, Govaert P, Van Huffel S, et al. Validation of a new automated neonatal seizure detection system: a clinician's perspective. *Clin Neurophysiol* 2011;122:1490–9.
- [40] Mathieson SR, Stevenson NJ, Low E, Marnane WP, Rennie JM, Temko A, et al. Validation of an automated seizure detection algorithm for term neonates. *Clin Neurophysiol* 2016;127:156–68.
- [41] Karayiannis NB, Xiong Y, Tao G, Frost JD, Wise MS, Hrachovy RA, et al. Automated detection of videotaped neonatal seizures of epileptic origin. *Epilepsia* 2006;47:966–80.
- [42] Karayiannis NB, Tao G, Frost JD, Wise MS, Hrachovy RA, Mizrahi EM. Automated detection of videotaped neonatal seizures based on motion segmentation methods. *Clin Neurophysiol* 2006;117:1585–94.
- [43] Kouamou Ntonfo GM, Ferrari G, Raheli R, Pisani F. Low-complexity image processing for real-time detection of neonatal clonic seizures. *IEEE Trans Inf Technol Biomed* 2012;16:375–82. <https://doi.org/10.1109/TITB.2012.2186586>.
- [44] Tekgul H, Gauvreau K, Soul J, Murphy L, Robertson R, Stewart J, et al. The current etiologic profile and neurodevelopmental outcome of seizures in term newborn infants. *Pediatrics* 2006;117:1270–80.
- [45] Soul JS. Acute symptomatic seizures in term neonates: etiologies and treatments. *Semin Fetal Neonatal Med* 2018;23:183–90.
- [46] Pisani F, Spagnoli C. Acute symptomatic neonatal seizures in preterm neonates: etiologies and treatments. *Semin Fetal Neonatal Med* 2018;23:191–6. <https://doi.org/10.1016/j.siny.2017.12.003>.
- [47] Vasudevan C, Levene M. Epidemiology and aetiology of neonatal seizures. *Semin Fetal Neonatal Med* 2013;18:185–91. <https://doi.org/10.1016/j.siny.2013.05.008>.
- [48] Andreoli A, Turco EC, Pedrazzi G, Beghi E, Pisani F. Incidence of epilepsy after neonatal seizures: a population-based study. *Neuroepidemiology* 2019;52:144–51.
- [49] Pisani F, Facini C, Pavlidis E, Spagnoli C, Boylan G. Epilepsy after neonatal seizures: literature review. *Eur J Paediatr Neurol* 2015;19:6–14. <https://doi.org/10.1016/j.ejpn.2014.10.001>.
- [50] Hesdorffer DC, Logroscino G, Cascino G, Annegers JF, Hauser WA. Risk of unprovoked seizure after acute symptomatic seizure: effect of status epilepticus. *Ann Neurol* 1998;44:908–12.
- [51] Shellhaas RA, Wusthoff CJ, Tsuchida TN, Glass HC, Chu CJ, Massey SL, et al. Profile of neonatal epilepsies: characteristics of a prospective US cohort. *Neurology* 2017. <https://doi.org/10.1212/WNL.0000000000004284>.
- [52] Gaillard WD, Chiron C, Cross JH, Harvey AS, Kuzniecky R, Hertz-Pannier L, et al. Guidelines for imaging infants and children with recent-onset epilepsy. *Epilepsia* 2009;50:2147–53. <https://doi.org/10.1111/j.1528-1167.2009.02075.x>.
- [53] Dulac O, Plecko B, Gataullina S, Wolf NI. Occasional seizures, epilepsy, and inborn errors of metabolism. *Lancet Neurol* 2014;13:727–39. [https://doi.org/10.1016/S1474-4422\(14\)70110-3](https://doi.org/10.1016/S1474-4422(14)70110-3).
- [54] McTague A, Howell KB, Cross JH, Kurian MA, Scheffer IE. The genetic landscape of the epileptic encephalopathies of infancy and childhood. *Lancet Neurol* 2016;15:304–16. [https://doi.org/10.1016/S1474-4422\(15\)00250-1](https://doi.org/10.1016/S1474-4422(15)00250-1).
- [55] Ohtahara S, Yamatogi Y, Ohtahara S. Syndrome with special reference to its developmental aspects for differentiating from early myoclonic encephalopathy. *Epilepsy Res* 2006;70(Suppl. 1):S58–67. <https://doi.org/10.1016/j.epilepsyres.2005.11.021>.
- [56] Djukic A, Lado FA, Shinnar S, Moshé SL. Are early myoclonic encephalopathy (EME) and the Ohtahara syndrome (EIEE) independent of each other? *Epilepsy Res* 2006;70(Suppl. 1):S68–76. <https://doi.org/10.1016/j.epilepsyres.2005.11.022>.
- [57] Yamatogi Y, Ohtahara S. Early-infantile epileptic encephalopathy with suppression-bursts, Ohtahara Syndrome; its overview referring to our 16 cases. *Brain Dev* 2002;24:13–23.
- [58] Beal JC, Cherian K, Moshe SL. Early-onset epileptic encephalopathies: ohtahara syndrome and early myoclonic encephalopathy. *Pediatr Neurol* 2012;47:317–23. <https://doi.org/10.1016/j.pediatrneurol.2012.06.002>.
- [59] Grinton BE, Heron SE, Pelekanos JT, Zuberi SM, Kivity S, Afawi Z, et al. Familial neonatal seizures in 36 families: clinical and genetic features correlate with outcome. *Epilepsia* 2015;56:1071–80. <https://doi.org/10.1111/epi.13020>.
- [60] Watanabe K. Seizures in the newborn and young infants. *Folia Psychiatr Neurol Jpn* 1981;35:275–80.
- [61] Van Hove JLK, Lohr NJ. Metabolic and monogenic causes of seizures in neonates and young infants. *Mol Genet Metab* 2011;104:214–30. <https://doi.org/10.1016/j.jymgme.2011.04.020>.
- [62] Ronen GM, Rosales TO, Connolly M, Anderson VE, Leppert M. Seizure characteristics in chromosome 20 benign familial neonatal convulsions. *Neurology* 1993;43:1355–60.
- [63] Pisano T, Numis AL, Heavin SB, Weckhuysen S, Angriman M, Suls A, et al. Early and effective treatment of KCNQ2 encephalopathy. *Epilepsia* 2015;56:685–91. <https://doi.org/10.1111/epi.12984>.
- [64] Campistol J, Plecko B. Treatable newborn and infant seizures due to inborn errors of metabolism. *Epileptic Disord Int Epilepsy J Videotape* 2015;17:229–42. <https://doi.org/10.1684/epd.2015.0754>.

- [65] Sharma S, Prasad AN. Inborn errors of metabolism and epilepsy: current understanding, diagnosis, and treatment approaches. *Int J Mol Sci* 2017;18:1384. <https://doi.org/10.3390/ijms18071384>.
- [66] Campistol J. Epilepsy in inborn errors of metabolism with therapeutic options. *Semin Pediatr Neurol* 2016;23:321–31. <https://doi.org/10.1016/j.spen.2016.11.006>.
- [67] Wilson MP, Plecko B, Mills PB, Clayton PT. Disorders affecting vitamin B6 metabolism. *J Inher Metab Dis* 2019;0. <https://doi.org/10.1002/jimd.12060>.
- [68] Barkovich AJ, Guerrini R, Kuzniecky RI, Jackson GD, Dobyns WB. A developmental and genetic classification for malformations of cortical development: update 2012. *Brain J Neurol* 2012;135:1348–69. <https://doi.org/10.1093/brain/aww019>.
- [69] Kadish NE, Bast T, Reuner G, Wagner K, Mayer H, Schubert-Bast S, et al. Epilepsy surgery in the first 3 years of life: predictors of seizure freedom and cognitive development. *Neurosurgery* 2019;84:E368–77. <https://doi.org/10.1093/neuros/nyy376>.
- [70] Honda R, Kaido T, Sugai K, Takahashi A, Kaneko Y, Nakagawa E, et al. Long-term developmental outcome after early hemispherotomy for hemimegalencephaly in infants with epileptic encephalopathy. *Epilepsy Behav* 2013;29:30–5. <https://doi.org/10.1016/j.yebeh.2013.06.006>.
- [71] Maillard LG, Tassi L, Bartolomei F, Catenioix H, Dubeau F, Szurhaj W, et al. Stereoelectroencephalography and surgical outcome in polymicrogyria-related epilepsy: a multicentric study. *Ann Neurol* 2017;82:781–94. <https://doi.org/10.1002/ana.25081>.
- [72] Ramantani G, Reuner G. Cognitive development in pediatric epilepsy surgery. *Neuropediatrics* 2018;49:93–103. <https://doi.org/10.1055/s-0037-1609034>.
- [73] Ferriero DM. The vulnerable newborn brain: imaging patterns of acquired perinatal injury. *Neonatology* 2016;109:345–51. <https://doi.org/10.1159/00044896>.
- [74] Weeke LC, Groenendaal F, Toet MC, Benders MJNL, Nivelstein RAJ, van Rooij LGM, et al. The aetiology of neonatal seizures and the diagnostic contribution of neonatal cerebral magnetic resonance imaging. *Dev Med Child Neurol* 2015;57:248–56. <https://doi.org/10.1111/dmcn.12629>.
- [75] Ramantani G, Schmitt B, Plecko B, Pressler RM, Wohlrab G, Klebermass-Schrehof K, et al. Neonatal seizures—are we there yet? *Neuropediatrics* 2019;50:280–93. <https://doi.org/10.1055/s-0039-1693149>.
- [76] Fitzgerald MP, Kessler SK, Abend NS. Early discontinuation of antiseizure medications in neonates with hypoxic-ischemic encephalopathy. *Epilepsia* 2017;58:1047–53. <https://doi.org/10.1111/epi.13745>.
- [77] Fisher RS, van Emde Boas W, Blume W, Elger C, Genton P, Lee P, et al. Epileptic seizures and epilepsy: definitions proposed by the International League Against Epilepsy (ILAE) and the International Bureau for Epilepsy (IBE). *Epilepsia* 2005;46:470–2. <https://doi.org/10.1111/j.0013-9580.2005.66104.x>.
- [78] Ellenberg JH, Hirtz DG, Nelson KB. Age at onset of seizures in young children. *Ann Neurol* 1984;15:127–34.
- [79] Nagarajan L, Palumbo L, Ghosh S. Neurodevelopmental outcomes in neonates with seizures: a numerical score of background encephalography to help prognosticate. *J Child Neurol* 2010;25:961–8. <https://doi.org/10.1177/0883073809355825>.
- [80] Pisani F, Spagnoli C. Neonatal seizures: a review of outcomes and outcome predictors. *Neuropediatrics* 2015;47:12–9. <https://doi.org/10.1055/s-0035-1567873>.
- [81] Pisani F, Pavlidis E, Facini C, La Morgia C, Fusco C, Cantalupo G. A 15-year epileptogenic period after perinatal brain injury. *Funct Neurol* 2017;32:49–53. <https://doi.org/10.11138/FNeur/2017.32.1.049>.
- [82] Fox CK, Glass HC, Sidney S, Smith SE, Fullerton HJ. Neonatal seizures triple the risk of a remote seizure after perinatal ischemic stroke. *Neurology* 2016;86:2179–86. <https://doi.org/10.1212/WNL.0000000000002739>.
- [83] Kline-Fath BM, Horn PS, Yuan W, Merhar S, Venkatesan C, Thomas CW, et al. Conventional MRI scan and DTI imaging show more severe brain injury in neonates with hypoxic-ischemic encephalopathy and seizures. *Early Hum Dev* 2018;122:8–14. <https://doi.org/10.1016/j.earlhumdev.2018.05.008>.
- [84] Pinninti SG, Kimberlin DW. Neonatal herpes simplex virus infections. *Semin Perinatol* 2018;42:168–75. <https://doi.org/10.1053/j.semperi.2018.02.004>.
- [85] Inoue T, Shimizu M, Hamano S-I, Murakami N, Nagai T, Sakuta R. Epilepsy and West syndrome in neonates with hypoxic-ischemic encephalopathy. *Pediatr Int Off J Jpn Pediatr Soc* 2014;56:369–72. <https://doi.org/10.1111/ped.12257>.
- [86] Pisani F, Orsini M, Braibanti S, Copioli C, Sisti L, Turco EC. Development of epilepsy in newborns with moderate hypoxic-ischemic encephalopathy and neonatal seizures. *Brain Dev* 2009;31:64–8. <https://doi.org/10.1016/j.braindev.2008.04.001>.
- [87] Gataullina S, Delonay P, Lemaire E, Boddart N, Bulteau C, Soufflet C, et al. Seizures and epilepsy in hypoglycaemia caused by inborn errors of metabolism. *Dev Med Child Neurol* 2015;57:194–9. <https://doi.org/10.1111/dmcn.12574>.
- [88] De Tiège X, Rozenberg F, Des Portes V, Lobut JB, Lebon P, Ponsot G, et al. Herpes simplex encephalitis relapses in children: differentiation of two neurologic entities. *Neurology* 2003;61:241–3.
- [89] Ramantani G, Holthausen H. Epilepsy after cerebral infection: review of the literature and the potential for surgery. *Epileptic Disord* 2017;19:117–36.
- [90] Baringer JR. Herpes simplex infections of the nervous system. *Neurol Clin* 2008;26:657–74. <https://doi.org/10.1016/j.necl.2008.03.005>.
- [91] Ward KN, Ohrling A, Bryant NJ, Bowley JS, Ross EM, Verity CM. Herpes simplex serious neurological disease in young children: incidence and long-term outcome. *Arch Dis Child* 2012;97:162–5. <https://doi.org/10.1136/adc.2010.204677>.
- [92] Singh TD, Fugate JE, Hocker S, Wijdicks EFM, Aksamit AJ, Rabinstein AA. Predictors of outcome in HSV encephalitis. *J Neurol* 2016;263:277–89. <https://doi.org/10.1007/s00415-015-7960-8>.
- [93] Elbers JM, Bitun A, Richardson SE, Ford-Jones EL, Tellier R, Wald RM, et al. A 12-year prospective study of childhood herpes simplex encephalitis: is there a broader spectrum of disease? *Pediatrics* 2007;119:e399–407. <https://doi.org/10.1542/peds.2006-1494>.
- [94] Singhi P. Infectious causes of seizures and epilepsy in the developing world. *Dev Med Child Neurol* 2011;53:600–9. <https://doi.org/10.1111/j.1469-8749.2011.03928.x>.
- [95] Ghosh S. Development of the neonatal cerebral cortex. *Neonatal seizures curr. Manag. Future chall.* London, UK: Mac Keith Press; 2016. p. 1–11.
- [96] Kadam S, Yu X, Johnston M. Neuroprotective strategies for neonates with seizures. *Neonatal seizures curr. Manag. Future chall.* London, UK: Mac Keith Press; 2016. p. 173–91.
- [97] Klein P, Dingleline R, Aronica E, Bernard C, Blümcke I, Boison D, et al. Commonalities in epileptogenic processes from different acute brain insults: do they translate? *Epilepsia* 2018;59:37–66. <https://doi.org/10.1111/epi.13965>.
- [98] Ramantani G. Neonatal epilepsy and underlying aetiology: to what extent do seizures and EEG abnormalities influence outcome? *Epileptic Disord Int Epilepsy J Videotape* 2013;15:365–75. <https://doi.org/10.1684/epd.2013.0619>.
- [99] Xu Q, Chau V, Sanguanersmri C, Muir KE, Tam EWY, Miller SP, et al. Pattern of brain injury predicts long-term epilepsy following neonatal encephalopathy. *J Child Neurol* 2019;34:199–209. <https://doi.org/10.1177/0883073818822361>.
- [100] Björkman ST, Miller SM, Rose SE, Burke C, Colditz PB. Seizures are associated with brain injury severity in a neonatal model of hypoxia-ischemia. *Neuroscience* 2010;166:157–67. <https://doi.org/10.1016/j.neuroscience.2009.11.067>.
- [101] Glass HC, Hong KJ, Rogers EE, Jeremy RJ, Bonifacio SL, Sullivan JE, et al. Risk factors for epilepsy in children with neonatal encephalopathy. *Pediatr Res* 2011;70:535–40. <https://doi.org/10.1203/PDR.0b013e3182224c7>.
- [102] Martinez-Biarge M, Diez-Sebastian J, Rutherford MA, Cowan FM. Outcomes after central grey matter injury in term perinatal hypoxic-ischaemic encephalopathy. *Early Hum Dev* 2010;86:675–82. <https://doi.org/10.1016/j.earlhumdev.2010.08.013>.
- [103] Holmes GL. Effects of seizures on brain development: lessons from the laboratory. *Pediatr Neurol* 2005;33:1–11. <https://doi.org/10.1016/j.pediatrneurol.2004.12.003>.
- [104] Ben-Ari Y, Holmes GL. Effects of seizures on developmental processes in the immature brain. *Lancet Neurol* 2006;5:1055–63. [https://doi.org/10.1016/S1474-4422\(06\)70626-3](https://doi.org/10.1016/S1474-4422(06)70626-3).
- [105] Pellock JM, Hrachovy R, Shinnar S, Baram TZ, Bettis D, Dlugos DJ, et al. Infantile spasms: a U.S. consensus report. *Epilepsia* 2010;51:2175–89. <https://doi.org/10.1111/j.1528-1167.2010.02657.x>.
- [106] Pisani F, Piccolo B, Cantalupo G, Copioli C, Fusco C, Pelosi A, et al. Neonatal seizures and postneonatal epilepsy: a 7-y follow-up study. *Pediatr Res* 2012;72:186–93. <https://doi.org/10.1038/pr.2012.66>.
- [107] Dingleline R, Varvel NH, Dudek FE. When and how do seizures kill neurons, and is cell death relevant to epileptogenesis? *Adv Exp Med Biol* 2014;813:109–22. [https://doi.org/10.1007/978-94-017-8914-1\\_9](https://doi.org/10.1007/978-94-017-8914-1_9).
- [108] Pisani F, Barilli AL, Sisti L, Bevilacqua G, Seri S. Preterm infants with video-EEG confirmed seizures: outcome at 30 months of age. *Brain Dev* 2008;30:20–30. <https://doi.org/10.1016/j.braindev.2007.05.003>.
- [109] Basu P, Som S, Choudhuri N, Das H. Contribution of the blood glucose level in perinatal asphyxia. *Eur J Pediatr* 2009;168:833–8. <https://doi.org/10.1007/s00431-008-0844-5>.
- [110] Wong DST, Poskitt KJ, Chau V, Miller SP, Roland E, Hill A, et al. Brain injury patterns in hypoglycemia in neonatal encephalopathy. *AJNR Am J Neuroradiol* 2013;34:1456–61. <https://doi.org/10.3174/ajnr.A3423>.
- [111] Tam EWY, Hausslein LA, Bonifacio SL, Glass HC, Rogers EE, Jeremy RJ, et al. Hypoglycemia is associated with increased risk for brain injury and adverse neurodevelopmental outcome in neonates at risk for encephalopathy. *J Pediatr* 2012;161:88–93. <https://doi.org/10.1016/j.jpeds.2011.12.047>.
- [112] Salhab WA, Wyckoff MH, Laptook AR, Perlman JM. Initial hypoglycemia and neonatal brain injury in term infants with severe fetal acidemia. *Pediatrics* 2004;114:361–6. <https://doi.org/10.1016/j.peds.114.2.361>.
- [113] Nadeem M, Murray DM, Boylan GB, Dempsey EM, Ryan CA. Early blood glucose profile and neurodevelopmental outcome at two years in neonatal hypoxic-ischaemic encephalopathy. *BMC Pediatr* 2011;11:10. <https://doi.org/10.1186/1471-2431-11-10>.
- [114] Tam EWY, Widjaja E, Blaser SI, Macgregor DL, Satodia P, Moore AM. Occipital lobe injury and cortical visual outcomes after neonatal hypoglycemia. *Pediatrics* 2008;122:507–12. <https://doi.org/10.1542/peds.2007-2002>.
- [115] Goode RH, Rettiganti M, Li J, Lyle RE, Whiteside-Mansell L, Barrett KW, et al. Developmental outcomes of preterm infants with neonatal hypoglycemia. *Pediatrics* 2016;138. <https://doi.org/10.1542/peds.2016-1424>.
- [116] Wickström R, Skiöld B, Petersson G, Stephansson O, Altman M. Moderate neonatal hypoglycemia and adverse neurological development at 2-6 years of age. *Eur J Epidemiol* 2018;33:1011–20. <https://doi.org/10.1007/s10654-018-0425-5>.
- [117] Montassir H, Maegaki Y, Ohno K, Ogura K. Long term prognosis of symptomatic occipital lobe epilepsy secondary to neonatal hypoglycemia. *Epilepsy Res* 2010;88:93–9. <https://doi.org/10.1016/j.eplepsyres.2009.10.001>.
- [118] Caraballo RH, Sakr D, Mozzi M, Guerrero A, Adi JN, Cersósimo RO, et al. Symptomatic occipital lobe epilepsy following neonatal hypoglycemia. *Pediatr Neurol* 2004;31:24–9. <https://doi.org/10.1016/j.pediatrneurol.2003.12.008>.
- [119] Aaberg KM, Surén P, Soraas CL, Bakken IJ, Lossius MI, Stoltzenberg C, et al. Seizures, syndromes, and etiologies in childhood epilepsy: The International



- League Against Epilepsy 1981, 1989, and 2017 classifications used in a population-based cohort. *Epilepsia* 2017;(58):1880–91. <https://doi.org/10.1111/epi.13913>.
- [120] Oguni H, Sugama M, Osawa M. Symptomatic parieto-occipital epilepsy as sequela of perinatal asphyxia. *Pediatr Neurol* 2008;38:345–52. <https://doi.org/10.1016/j.pediatrneurol.2007.10.016>.
- [121] Katsarou A-M, Galanopoulou AS, Moshé SL. Epileptogenesis in neonatal brain. *Semin Fetal Neonatal Med* 2018;23:159–67. <https://doi.org/10.1016/j.siny.2017.12.004>.
- [122] Holmes GL. Epilepsy in the developing brain: lessons from the laboratory and clinic. *Epilepsia* 1997;38:12–30. <https://doi.org/10.1111/j.1528-1157.1997.tb01074.x>.
- [123] Sankar R, Rho JM. Do seizures affect the developing brain? Lessons from the laboratory. *J Child Neurol* 2007;22. <https://doi.org/10.1177/0883073807303072>. 21S-9S.
- [124] Jensen FE, Holmes GL, Lombroso CT, Blume HK, Firkusny IR. Age-dependent changes in long-term seizure susceptibility and behavior after hypoxia in rats. *Epilepsia* 1992;33:971–80. <https://doi.org/10.1111/j.1528-1157.1992.tb01746.x>.
- [125] Leonard AS, Hyder SN, Kolls BJ, Arehart E, Ng KCW, Veerapandian A, et al. Seizure predisposition after perinatal hypoxia: effects of subsequent age and of an epilepsy predisposing gene mutation. *Epilepsia* 2013;54:1789–800. <https://doi.org/10.1111/epi.12347>.
- [126] Wirrell EC, Armstrong EA, Osman LD, Yager JY. Prolonged seizures exacerbate perinatal hypoxic-ischemic brain damage. *Pediatr Res* 2001;50:445–54. <https://doi.org/10.1203/00006450-200110000-00005>.
- [127] Löscher W, Hirsch LJ, Schmidt D. The enigma of the latent period in the development of symptomatic acquired epilepsy - Traditional view versus new concepts. *Epilepsy Behav* 2015;52:78–92. <https://doi.org/10.1016/j.yebeh.2015.08.037>.
- [128] Becker AJ. Review: animal models of acquired epilepsy: insights into mechanisms of human epileptogenesis. *Neuropathol Appl Neurobiol* 2018;44:112–29. <https://doi.org/10.1111/nan.12451>.
- [129] Sanchez RM, Jensen FE. Maturation aspects of epilepsy mechanisms and consequences for the immature brain. *Epilepsia* 2001;42:577–85. <https://doi.org/10.1046/j.1528-1157.2001.12000.x>.
- [130] Stafstrom CE, Sutula TP. Models of epilepsy in the developing and adult brain: implications for neuroprotection. *Epilepsy Behav* 2005;7(Suppl. 3):S18–24. <https://doi.org/10.1016/j.yebeh.2005.08.005>.
- [131] Sankar R, Shin D, Liu H, Wasterlain C, Mazarati A. Epileptogenesis during development: injury, circuit recruitment, and plasticity. *Epilepsia* 2002;43(Suppl. 5):47–53. <https://doi.org/10.1046/j.1528-1157.43.s.5.11.x>.
- [132] Pisani F, Cerminara C, Fusco C, Sisti L. Neonatal status epilepticus vs recurrent neonatal seizures: clinical findings and outcome. *Neurology* 2007;69. <https://doi.org/10.1212/01.wnl.0000295674.34193.9e>.
- [133] Ronen GM, Buckley D, Penney S, Streiner DL. Long-term prognosis in children with neonatal seizures: a population-based study. *Neurology* 2007;69:1816–22. <https://doi.org/10.1212/01.wnl.0000279335.85797.2c>.
- [134] Mazzuferi M, Kumar G, Rospo C, Kaminski RM. Rapid epileptogenesis in the mouse pilocarpine model: Video-EEG, pharmacokinetic and histopathological characterization. *Exp Neurol* 2012;238:156–67. <https://doi.org/10.1016/j.expneurol.2012.08.022>.
- [135] Bumanglag AV, Sloviter RS. Minimal latency to hippocampal epileptogenesis and clinical epilepsy after perforant pathway stimulation-induced status epilepticus in awake rats. *J Comp Neurol* 2008;510:561–80. <https://doi.org/10.1002/cne.21801>.
- [136] Sloviter RS, Bumanglag AV. Defining “epileptogenesis” and identifying “antiepileptogenic targets” in animal models of acquired temporal lobe epilepsy is not as simple as it might seem. *Neuropharmacology* 2013;69:3–15. <https://doi.org/10.1016/j.neuropharm.2012.01.022>.
- [137] Sloviter RS, Bumanglag AV, Schwarcz R FM. Abnormal dentate gyrus network circuitry in temporal lobe epilepsy. In: Noebels JL, Avoli M, Rogawski MA, Olsen RWD-EA, editors. *Jaspers basic mechanisms epilepsies*. 4th ed. New York: Oxford University Press; 2012. p. 454–69.
- [138] Painter MJ, Scher MS, Stein AD, Armatti S, Wang Z, Gardiner JC, et al. Phenobarbital compared with phenytoin for the treatment of neonatal seizures. *N Engl J Med* 1999;341:485–9. <https://doi.org/10.1056/NEJM199908123410704>.
- [139] Sharpe C, Reiner GE, Davis SL, Nespeca M, Gold JJ, Rasmussen M, et al. Levetiracetam versus phenobarbital for neonatal seizures: a randomized controlled trial. *Pediatrics* 2020;145:e20193182. <https://doi.org/10.1542/peds.2019-3182>.
- [140] Guidelines on neonatal seizures. Geneva: World Health Organization; 2011.
- [141] Spagnoli C, Pavlidis E, Pisani F. Neonatal seizures therapy: we are still looking for the efficacious drug. *Ital J Pediatr* 2013;39. <https://doi.org/10.1186/1824-7288-39-37>.
- [142] Rao LM, Hussain SA, Zaki T, Cho A, Chanlaw T, Garg M, et al. A comparison of levetiracetam and phenobarbital for the treatment of neonatal seizures associated with hypoxic-ischemic encephalopathy. *Epilepsy Behav* 2018;88:212–7. <https://doi.org/10.1016/j.yebeh.2018.09.015>.
- [143] Thibault C, Naim MY, Abend NS, Licht DJ, Gaynor JW, Xiao R, et al. A retrospective comparison of phenobarbital and levetiracetam for the treatment of seizures following cardiac surgery in neonates. *Epilepsia* 2020;61:627–35. <https://doi.org/10.1111/epi.16469>.
- [144] Glass HC, Poulin C, Shevell MI. Topiramate for the treatment of neonatal seizures. *Pediatr Neurol* 2011;44:439–42. <https://doi.org/10.1016/j.pediatrneurol.2011.01.006>.
- [145] Weeke LC, Toet MC, van Rooij LGM, Groenendaal F, Boylan GB, Pressler RM, et al. Lidocaine response rate in aEEG-confirmed neonatal seizures: retrospective study of 413 full-term and preterm infants. *Epilepsia* 2016;57:233–42. <https://doi.org/10.1111/epi.13286>.
- [146] Weeke LC, Schalkwijk S, Toet MC, van Rooij LGM, de Vries LS, van den Broek MPH. Lidocaine-associated cardiac events in newborns with seizures: incidence, symptoms and contributing factors. *Neonatology* 2015;108:130–6. <https://doi.org/10.1159/000430767>.
- [147] van den Broek MPH, Rademaker CMA, van Straaten HLM, Huitema AD, Toet MC, de Vries LS, et al. Anticonvulsant treatment of asphyxiated newborns under hypothermia with lidocaine: efficacy, safety and dosing. *Arch Dis Child Fetal Neonatal Ed* 2013;98:F341–345. <https://doi.org/10.1136/archdischild-2012-302678>.
- [148] Pressler RM, Boylan GB, Marlow N, Blennow M, Chiron C, Cross JH, et al. Bumetanide for the treatment of seizures in newborn babies with hypoxic ischaemic encephalopathy (NEMO): an open-label, dose finding, and feasibility phase 1/2 trial. *Lancet Neurol* 2015;14:469–77. [https://doi.org/10.1016/S1474-4422\(14\)70303-5](https://doi.org/10.1016/S1474-4422(14)70303-5).
- [149] Pressler RM, Boylan GB, Marlow N, de Vries LS, Blennow M, Chiron C, et al. Bumetanide for neonatal seizures-back from the cotside. *Nat Rev Neurol* 2015;11:724. <https://doi.org/10.1038/nrneurol.2015.116>.
- [150] Sands TT, Balestri M, Bellini G, Mulkey SB, Danhaive O, Bakken EH, et al. Rapid and safe response to low-dose carbamazepine in neonatal epilepsy. *Epilepsia* 2016;57:2019–30. <https://doi.org/10.1111/epi.13596>.
- [151] Pisano T, Numis AL, Heavin SB, Weckhuysen S, Angriman M, Suls A, et al. Early and effective treatment of KCNQ2 encephalopathy. *Epilepsia* 2015;56:685–91. <https://doi.org/10.1111/epi.12984>.
- [152] Cornet M-C, Sands TT, Cilio MR. Neonatal epilepsies: clinical management. *Semin Fetal Neonatal Med* 2018;23:204–12. <https://doi.org/10.1016/j.siny.2018.01.004>.
- [153] Gardella E, Becker F, Möller RS, Schubert J, Lemke JR, Larsen LHG, et al. Benign infantile seizures and paroxysmal dyskinesia caused by a SCN8A mutation. *Ann Neurol* 2016;79:428–36. <https://doi.org/10.1002/ana.24580>.
- [154] Wolff M, Johannesen KM, Hedrich UBS, Masnada S, Rubboli G, Gardella E, et al. Genetic and phenotypic heterogeneity suggest therapeutic implications in SCN2A-related disorders. *Brain* 2017;140:1316–36. <https://doi.org/10.1093/brain/awx054>.
- [155] Carmo KB, Barr P. Drug treatment of neonatal seizures by neonatologists and paediatric neurologists. *J Paediatr Child Health* 2005;41:313–6. <https://doi.org/10.1111/j.1440-1754.2005.00638.x>.
- [156] Hellström-Westas L, Blennow G, Lindroth M, Rosén I, Svenningsen NW. Low risk of seizure recurrence after early withdrawal of antiepileptic treatment in the neonatal period. *Arch Dis Child Fetal Neonatal Ed* 1995;72:F97–101. <https://doi.org/10.1136/fn.72.2.f97>.
- [157] Shellhaas RA, Chang T, Wusthoff CJ, Soul JS, Massey SL, Chu CJ, et al. Treatment duration after acute symptomatic seizures in neonates: a multicenter cohort study. *J Pediatr* 2017;181:298–301. <https://doi.org/10.1016/j.jpeds.2016.10.039>. e1.
- [158] Bhardwaj SK, Forcelli PA, Palchik G, Gale K, Srivastava LK, Kondratyev A. Neonatal exposure to phenobarbital potentiates schizophrenia-like behavioral outcomes in the rat. *Neuropharmacology* 2012;62:2337–45. <https://doi.org/10.1016/j.neuropharm.2012.02.001>.
- [159] Jiff DM, Aldenkamp AP. Cognitive side-effects of antiepileptic drugs in children. *Handb Clin Neurol* 2013;111:707–18. <https://doi.org/10.1016/B978-0-444-52891-9.00073-7>.
- [160] Bittigau P, Siffringer M, Genz K, Reith E, Pospischil D, Govindarajulu S, et al. Antiepileptic drugs and apoptotic neurodegeneration in the developing brain. *Proc Natl Acad Sci U S A* 2002;99:15089–94. <https://doi.org/10.1073/pnas.222550499>.
- [161] Pisani F, Sisti L, Seri S. A scoring system for early prognostic assessment after neonatal seizures. *Pediatrics* 2009;124. <https://doi.org/10.1542/peds.2008-2087>.
- [162] Glass HC, Grinspan ZM, Shellhaas RA. Outcomes after acute symptomatic seizures in neonates. *Semin Fetal Neonatal Med* 2018;23:218–22. <https://doi.org/10.1016/j.siny.2018.02.001>.
- [163] Booth D, Evans DJ. Anticonvulsants for neonates with seizures. *Cochrane Database Syst Rev* 2004. <https://doi.org/10.1002/14651858.CD004218.pub2>.
- [164] Pisani F, Percepepe A, Spagnoli C. Genetic diagnosis in neonatal-onset epilepsies: back to the future. *Eur J Paediatr Neurol* 2019;23:100–10. <https://doi.org/10.1016/j.ejpn.2018.02.006>.
- [165] Ma X, Yang F, Hua Z. Genetic diagnosis of neonatal-onset seizures. *Genes Dis* 2019;6:441–7. <https://doi.org/10.1016/j.gendis.2019.02.002>.
- [166] Bernardo D, Nariai H, Hussain SA, Sankar R, Salamon N, Krueger DA, et al. Visual and semi-automatic non-invasive detection of interictal fast ripples: a potential biomarker of epilepsy in children with tuberous sclerosis complex. *Clin Neurophysiol* 2018;129:1458–66. <https://doi.org/10.1016/j.clinph.2018.03.010>.
- [167] Nagarajan L, Ghosh S, Palumbo L, Akiyama T, Otsubo H. Fast activity during EEG seizures in neonates. *Epilepsy Res* 2011;97:162–9. <https://doi.org/10.1016/j.eplepsyres.2011.08.003>.
- [168] Fedele T, Ramantani G, Sarntinoran J. High frequency oscillations as markers of epileptogenic tissue - End of the party? *Clin Neurophysiol Off J Int Fed Clin Neurophysiol* 2019;130:624–6. <https://doi.org/10.1016/j.clinph.2019.01.016>.



- [169] Boran E, Sarnthein J, Krayenbühl N, Ramantani G, Fedele T. High-frequency oscillations in scalp EEG mirror seizure frequency in pediatric focal epilepsy. *Sci Rep* 2019;9:16560. <https://doi.org/10.1038/s41598-019-52700-w>.
- [170] Bragin A, Li L, Almajano J, Alvarado-Rojas C, Reid AY, Staba RJ, et al. Pathologic electrographic changes after experimental traumatic brain injury. *Epilepsia* 2016; 57:735–45. <https://doi.org/10.1111/epi.13359>.
- [171] Reid AY, Bragin A, Giza CC, Staba RJ, Engel Jr J. The progression of electrophysiologic abnormalities during epileptogenesis after experimental traumatic brain injury. *Epilepsia* 2016;57:1558–67. <https://doi.org/10.1111/epi.13486>.