



Cytokine storm and histopathological findings in 60 cases of COVID-19-related death: from viral load research to immunohistochemical quantification of major players IL-1 β , IL-6, IL-15 and TNF- α

Paolo Frisoni¹ · Margherita Neri¹ · Stefano D'Errico² · Letizia Alfieri¹ · Diana Bonuccelli³ · Mariano Cingolani⁴ · Marco Di Paolo⁵ · Rosa Maria Gaudio⁶ · Maurizio Lestani⁷ · Matteo Marti⁶ · Massimo Martelloni³ · Carlo Moreschi⁸ · Alessandro Santurro⁹ · Matteo Scopetti⁹ · Ombretta Turriziani¹⁰ · Martina Zanon² · Roberto Scendoni⁴ · Paola Frati⁹ · Vittorio Fineschi⁹

Accepted: 27 July 2021
© The Author(s) 2021

Abstract

This study involves the histological analysis of samples taken during autopsies in cases of COVID-19 related death to evaluate the inflammatory cytokine response and the tissue localization of the virus in various organs. In all the selected cases, SARS-CoV-2 RT-PCR on swabs collected from the upper (nasopharynx and oropharynx) and/or the lower respiratory (trachea and primary bronchi) tracts were positive. Tissue localization of SARS-CoV-2 was detected using antibodies against the nucleoprotein and the spike protein. Overall, we tested the hypothesis that the overexpression of proinflammatory cytokines plays an important role in the development of COVID-19-associated pneumonia by estimating the expression of multiple cytokines (IL-1 β , IL-6, IL-10, IL-15, TNF- α , and MCP-1), inflammatory cells (CD4, CD8, CD20, and CD45), and fibrinogen. Immunohistochemical staining showed that endothelial cells expressed IL-1 β in lung samples obtained from the COVID-19 group ($p < 0.001$). Similarly, alveolar capillary endothelial cells showed strong and diffuse immunoreactivity for IL-6 and IL-15 in the COVID-19 group ($p < 0.001$). TNF- α showed a higher immunoreactivity in the COVID-19 group than in the control group ($p < 0.001$). CD8 + T cells were more numerous in the lung samples obtained from the COVID-19 group ($p < 0.001$). Current evidence suggests that a cytokine storm is the major cause of acute respiratory distress syndrome (ARDS) and multiple organ failure and is consistently linked with fatal outcomes.

Keywords COVID-19 related-death · Autopsy · SARS-CoV-2 · RT-PCR · Pneumonia · Cytokines · Immunohistochemistry

Introduction

On December 2019 the China Health Authority alerted the World Health Organization (WHO) about several cases of pneumonia with unknown etiology [1–5]. Laboratory diagnosis of a new disease, termed coronavirus disease 2019 (COVID-19), was performed using throat swab samples of 41 patients hospitalized on January 2, 2020 [6–12].

On March 11, 2020, the WHO characterized the COVID-19 outbreak as a pandemic on the basis of its alarming spread and severity [13–16]. The WHO classified the causal agent of COVID-19, called the severe acute respiratory syndrome coronavirus 2 (SARS-CoV-2). Taxonomically, SARS-CoV-2 has been classified as a member of the species SARS-related coronavirus (SARSr-CoV) in the genus betacoronavirus (β CoV) of the family Coronaviridae [17]. A closely related SARSr-CoV genome sequence, RaTG13, which shares a 96% whole-genome sequence identity with SARS-CoV-2, has been identified [18]. The SARS-CoV-2 genetic sequence showed about 79% and 50% similarity with severe acute respiratory syndrome coronavirus and Middle East respiratory syndrome-related coronavirus, respectively [19]. The occurrence of infections between families supported the idea that

These authors contributed equally: Margherita Neri, Stefano D'Errico

✉ Vittorio Fineschi
vittorio.fineschi@uniroma1.it

Extended author information available on the last page of the article

droplets, contact, and aerosols were the probable routes of person-to-person transmission; transmission via the gastrointestinal system was also proposed as a possible route [20, 21]. Human lung epithelial cells have been indicated as a major target of the coronavirus. The receptor-binding domain of the viral spike protein interacts with the receptor of cellular angiotensin-converting enzyme 2 (ACE-2) [22–24]. In the early stages of the infection, patients are asymptomatic or mildly symptomatic, wherein they exhibit symptoms of fever, cough, fatigue, headache, hemoptysis, and diarrhea triggered by the initial local inflammatory response. In this phase, the virus infiltrates and damages the lung parenchyma progressively, and when the host inflammatory response continues to amplify, systemic inflammation damages other organs, leading to conditions such as acute kidney injury [25]. A cascade of biomolecular events occurs in an intricate network after exposure infection of SARS-CoV-2 including the production of interleukins 1 β , 6, 10 (IL-1 β , IL-6, IL-10, MCP-1), and tumor necrosis factor- α (TNF- α). These molecules have a various set of functions. A proinflammatory behavior is reported for TNF- α , IL-1 β and IL-6, which are important mediators of acute inflammatory response, such as for the recruitment of neutrophil leukocytes. Other molecules recognized with an immunosuppressant role include IL-10, which inhibits cytokine production and receptor expression.

Autopsy has been used as the gold standard for identifying the cause of death in COVID-19 cases [26–31], and several techniques have been recommended for the safety of pathologists and to reduce the risk of infection during autopsy [32–39]. Despite these recommendations, autopsies in COVID-19 cases are often limited to biopsies or minimally invasive thoracotomies [40–46]. Craniotomies, and dissection of the central nervous system is generally avoided to minimize the risk of exposure to aerosols [47–49]. Finally, only a few cases of complete postmortem investigations in these cases have been reported [50–80].

The aim of this study was to clarify the correlation between infection due to SARS-CoV-2 and the inflammatory response, and to investigate the expression of cytokines such as TNF- α , IL-1 β , IL-6, MCP-1, IL-10, IL-15, and leukocyte marker (CD 4, CD 8, CD20, CD 45), in an attempt to verify and define the role and expression of cytokines and mechanisms of cell death triggered in cases of COVID-19 deaths. We performed both immunohistochemical analysis and electron microscopy to analytically evaluate the infection status and its impact on various organs.

Materials and methods

This study was approved (N 342/2020/Oss/AOUFe0) on April 7th, 2020 by the competent Ethic Committee (CE-AVEC: Comitato Etico di Area Vasta Emilia Centro della

Regione Emilia-Romagna) according to the Helsinki Declaration of 1975 and according to the Italian law.

Case selection

A total of 60 COVID-19-positive subjects were included (Group 1); the demographic data are shown in Table 1. As controls (Group 2), we selected a total of 20 subjects, who died of multi organ failure from polytrauma ($n = 10$) and gunshot head injuries ($n = 10$) prior to 2018, with an average survival of about 10 days in intensive care wards. The case exclusion criterion was the presence of concomitant known infectious lung diseases. Samples were anonymized by assigning them an alphanumeric code.

Tissue localization of SARS-CoV-2 was detected using antibodies against the nucleoprotein and the spike protein. Overall, we tested the hypothesis that the overexpression of proinflammatory cytokines plays an important role in the development of COVID-19-associated pneumonia by estimating the expression of multiple cytokines (IL-1 β , IL-6, IL-10, IL-15, TNF- α , MCP-1), inflammatory cells (CD4, CD8, CD20, CD45), and fibrinogen.

SARS-CoV-2 RNA detection

The viral titer in each specimen was estimated using real-time reverse transcription polymerase chain reaction (RT-PCR). Swabs of the upper respiratory tract (nasopharynx and oropharynx) were taken before the autopsy, whereas swabs of the lower respiratory tract (trachea and primary bronchi) were taken during the autopsy. Postmortem swabs were processed using the reagent system for SARS-CoV-2 RT-PCR (RealStar®, Altona Diagnostics, Germany). The limit of detection of the RT-PCR was 2000 copies of viral RNA/mL. RNA was quantitatively assessed to distinguish RNA of β CoV lineage B (B- β CoV) from that of SARS-CoV-2. For this, structural E-genes, specific for B- β CoV, and S-genes, specific for SARS-CoV-2, were amplified using RT-PCR, and the cycle threshold (Ct) values were used for analysis.

Autopsies and tissue processing

Autopsies were performed in infection isolation rooms. Histological samples obtained after the autopsy were fixed in 10% buffered formalin for 48 h.

Histological and immunohistochemical analysis

We performed routine hematoxylin–eosin staining for histopathologic evaluation of each sample. Immunohistochemical analysis to evaluate the distribution of SARS-CoV-2 in the tissue samples was performed on 5 μ m thick paraffin-embedded sections of the brain (5 samples each case), heart

(7 samples each case), lung (7 samples each case), trachea (1 sample each case), kidney (2 samples each case), liver (2 samples each case), spleen (1 samples each case), stomach (1 samples each case), gut (2 samples each case), thyroid (2 samples each case), and testicles (2 samples each case). We utilized anti-nucleocapsid (Santa Cruz Biotechnology, CA, USA) and anti-spike (Sino Biological, Germany) antibodies to detect viral particles. Lung sections were evaluated for the expression of multiple cytokines (IL-1 β , IL-6, IL-10, IL-15, TNF- α , MCP-1), inflammatory cells (CD4, CD8, CD20, CD45), and fibrinogen. The dilution of antibodies and pretreatments for antigen retrieval are shown in Table 2.

Primary antibodies were detected using a biotinylated secondary antibody and horseradish peroxidase-conjugated streptavidin (4plus HRP Universal Detection, Biocare Medical, CA, USA). 3,3'-Diaminobenzidine (DAB, Biocare Medical, CA, USA) and H2O2 (Betazoid DAB Chromogen Kit, Biocare Medical, CA, USA) were used as the chromogen and substrate, respectively. Subsequent counterstaining with hematoxylin–eosin allowed visualization of cell morphology and nuclei.

Cytokines, differentiation-related proteins, and fibrinogen were subjected to a semi-quantitative evaluation. Each slide was evaluated by 2 different investigators at $\times 40$ magnification. The intensity of immunopositivity was assessed semi-quantitatively and expressed on a scale of 0–5 as follows: –, no immunoreactivity (0%); +/-, basal immunopositivity (5%); +, mild immunopositivity (10%); ++, isolated immunopositivity (33%); + + +, diffuse immunopositivity (66%), and + + + +, widespread immunopositivity (> 90%). In cases of divergent scores, a third investigator decided the final score.

Ultrastructural examination

Lung, heart, and kidney samples were collected and assessed for the presence of viral particles using electron microscopy. Samples were fixed in glutaraldehyde, post-fixed in 1% osmium tetroxide, further processed according to standard transmission electron microscopy procedures, and embedded in Poly/Bed® 812 (Polysciences, Germany). Suitable thin sections were identified by toluidine blue staining and examined using a Zeiss EM-109 transmission electron microscope (Zeiss, Germany).

Statistical analysis

Statistical analysis of the immunohistochemical experimental results, including those of the semi-quantitative estimation, were performed using the GraphPad Prism 8 software for Windows (GraphPad Software, CA, USA). The data was analyzed for normality using the Kruskal–Wallis test, followed by Dunn's multiple comparisons test to compare the

groups. For all statistical tests, a p-value < 0.05 was considered significant.

Results

RT-PCR analysis of swabs

Using RT-PCR, all swabs from Group 1 collected from the upper (nasopharynx and oropharynx) and/or the lower respiratory (trachea and primary bronchi) tracts before and during the autopsies, respectively, were positive for SARS-CoV-2. The control group was always negative on the swab result.

Histopathological analysis

Diffuse alveolar damage (DAD) was found in thirty-four cases; the main feature was exudative DAD, while in eighteen cases DAD was in the proliferative stage. We also observed desquamation of hyperplastic pneumocytes, presence of multinucleated cells, and foamy macrophages; there was also fibrosis and squamous metaplasia in advanced stages. Fourteen patients also had superimposed granulocyte focal confluent bronchopneumonia. The pulmonary vessel endothelia did not show vasculitis alterations, but the small arteries showed fibrin thrombi in twenty-three cases. (Fig. 1).

Immunohistochemical analysis

Only some of the analyzed protein markers were significant for discriminating the COVID-19 group from the control group. IL-10 was excluded from further analyses since it did not exhibit any discriminatory power.

Results of the immunohistochemical analyses, including the semi-quantitative analysis, are described using an ordinal scale, and the median value is reported. Morphometry-based microscopic analysis revealed that the immunohistochemical reaction generated by antibodies against TNF- α , IL-1 β , IL-15, IL-6, MCP-1, CD8, CD20, and CD45 was significantly different between the COVID-19 group and the control group (Fig. 2). Results of the immunohistochemical analysis of lung specimens from the COVID-19 and control groups are presented in Tables 3 and 4.

Immunohistochemical staining showed that endothelial cells expressed IL-1 β in lung samples obtained from patients of COVID-19 but not in those obtained from control individuals ($p < 0.001$) (Fig. 3A, B). Similarly, alveolar capillary endothelial cells showed strong and diffuse immunoreactivity for IL-6 (Fig. 3C, D) and IL-15 (Fig. 4A, B), observed as red dots in the cytoplasm, in the COVID-19 group but not in the control group ($p < 0.001$). In all twenty-three cases,

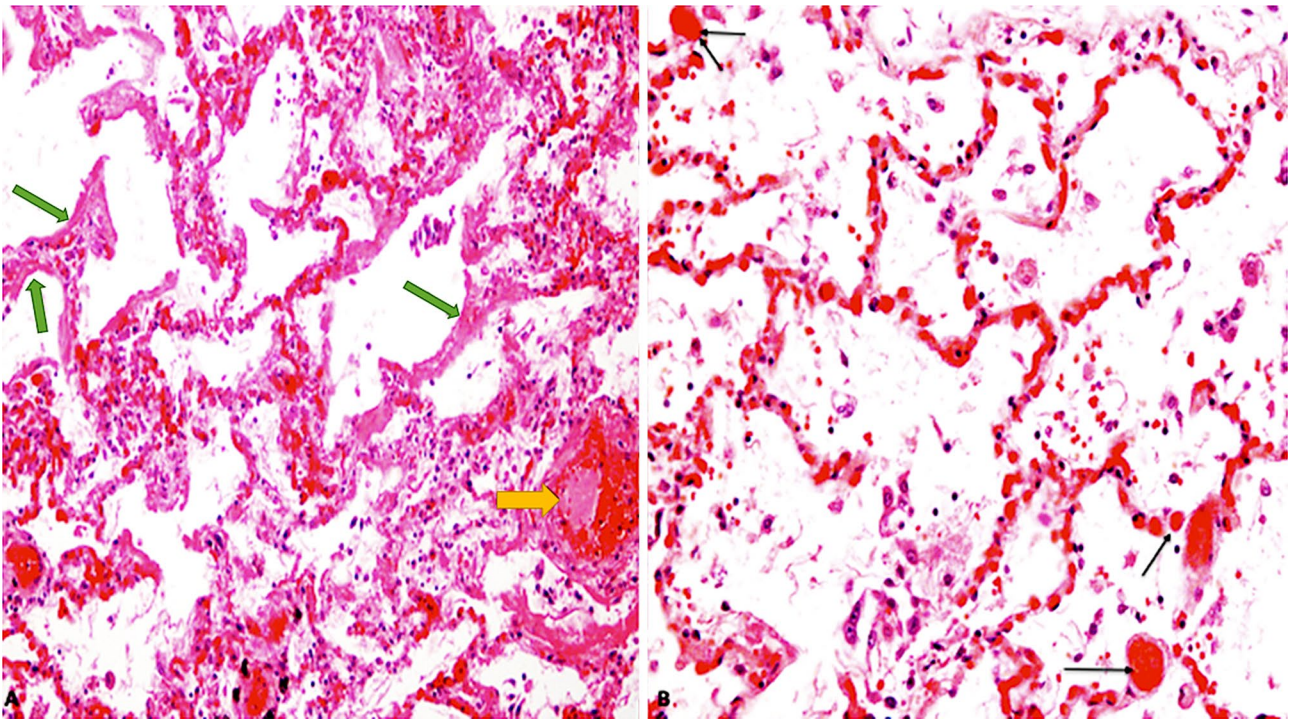

Fig. 1 **A** Lung tissue showed edema, early stage DAD with hyaline membranes (green arrows) and microvascular thrombi (yellow arrows) (H&E, $\times 40$); **B** Lung: capillary congestion, and microvascular thrombi (black arrows) (H&E, $\times 60$)

the finding of microthrombi in the pulmonary vessels correlated with intense positivity to the immunohistochemical reaction with pro-inflammatory cytokines (IL-1 β , IL-6, TNF- α). TNF- α showed a higher immunoreactivity in the

COVID-19 group (Fig. 4C, D) than in the control group ($p < 0.01$). CD8 + T cells were more numerous in the lung samples obtained from COVID-19 patients than in those obtained from control individuals ($p < 0.01$), whereas the

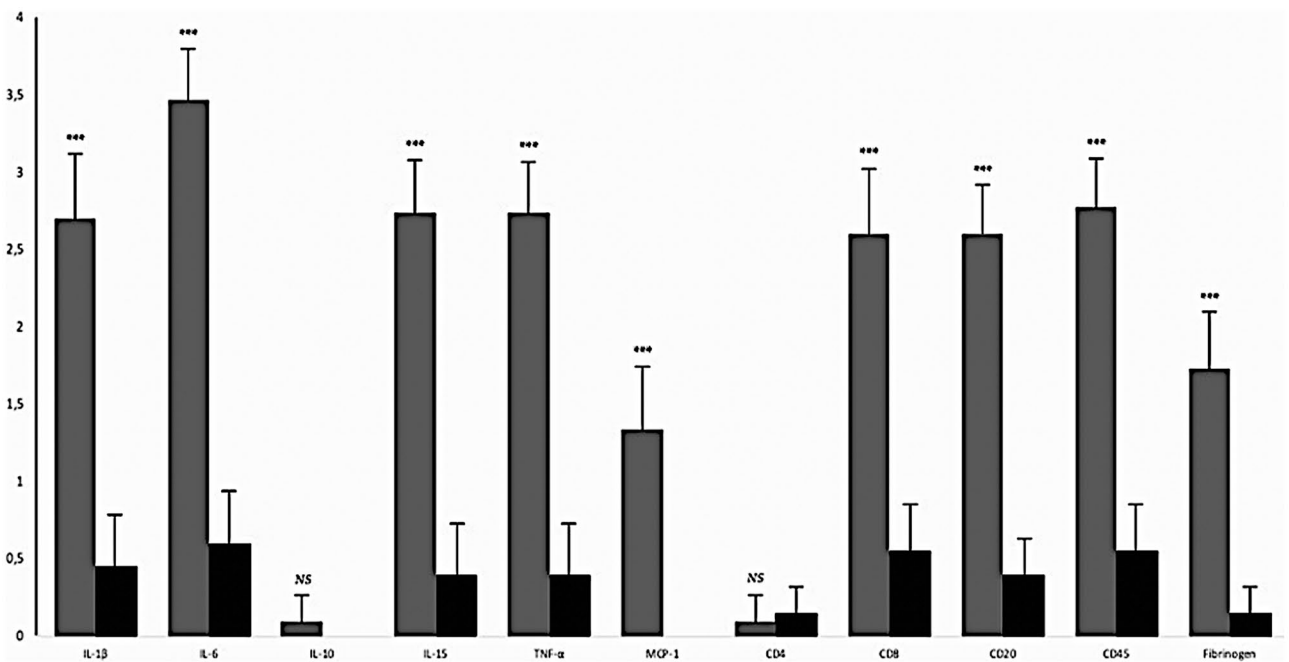

Fig. 2 Statistically significant difference in the group of COVID-19-related death (grey columns) compared to the control group (black columns) for the following cytokines: IL-1 β , IL-6, IL-15, TNF- α , MCP1, CD4, CD8, CD20, CD45, fibrinogen: NS: $p > 0.05$; **: $p < 0.01$; ***: $p < 0.001$

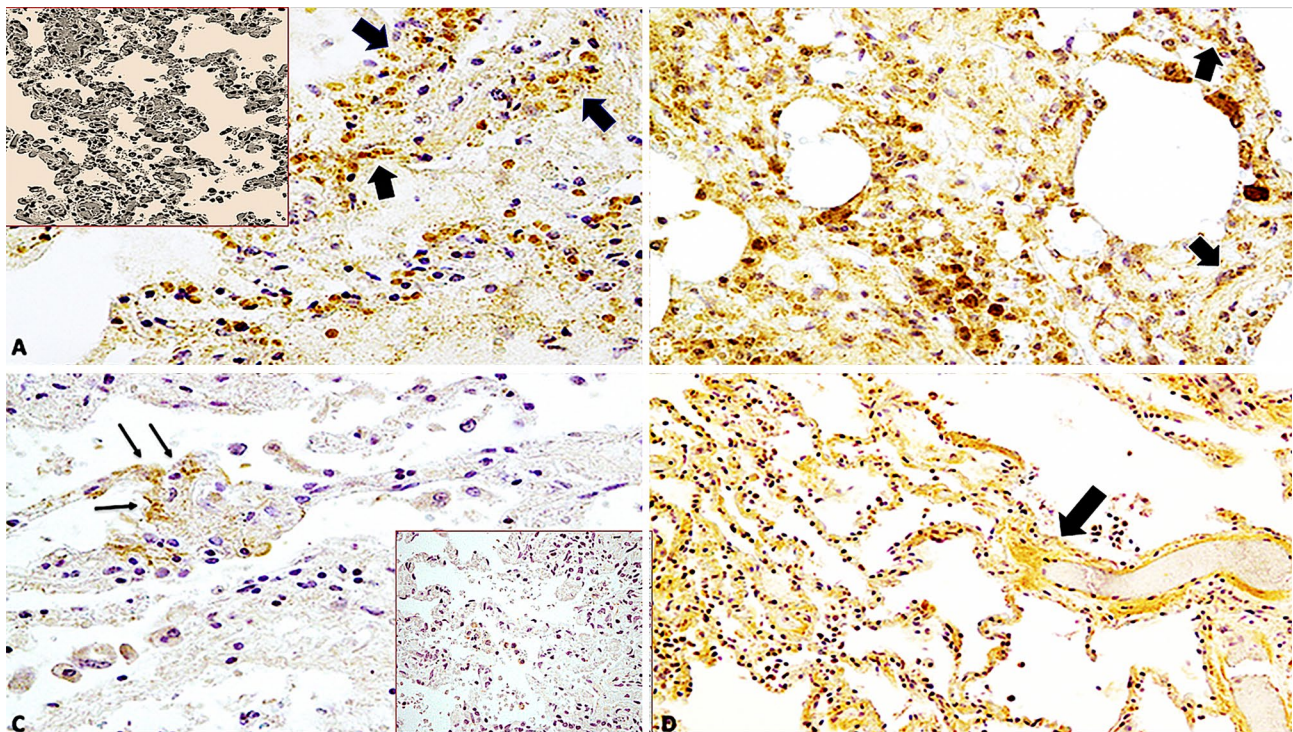

Fig. 3 **A, B** Immunohistochemical reaction of IL-1 β in group of COVID-19-related death showed a wide endothelial expression and positivity (brown reactions indicated with black arrows) in lung samples ($\times 60, \times 100$); Insert in (a): control case ($\times 60$); **C, D** IL-6 showed

a strong (black arrows) and diffusely positive reactions in capillary-alveolar endothelial cells in the COVID-19 group, expressed by brown dots in the endothelial cells than the negative control case ($\times 80, \times 40$); Insert in (c): control case ($\times 60$)

number of CD4 + T cells present adjacent to the alveolar epithelial lining was lesser in the lung samples obtained from COVID-19 patients than in those obtained from control individuals (Fig. 5).

Expression and localization of SARS-CoV-2 antigen (nucleocapsid and spike) were demonstrated in principal organs such as heart, liver and spleen using immunohistochemistry (Fig. 6).

Ultrastructural results

Electron microscopy revealed viral particles within the cells of the lungs, trachea, kidney, and large intestine (Fig. 7A, B) in the COVID-19 group. Renal glomerular endothelial cells exhibited free viral particles (74–82 nm in diameter) localized in the cytoplasm or within a vacuole (Fig. 7C, D).

Discussion

Current evidence suggests that a "cytokine storm" is the major cause of ARDS and multiple organ failure, and it has been consistently linked with fatal outcomes [81, 82]. Activated white blood cells, B cells, T cells, natural killer

(NK) cells, macrophages, dendritic cells, neutrophils, monocytes, and resident tissue cells, such as epithelial and endothelial cells, release large amounts of proinflammatory cytokines. High levels of proinflammatory cytokines, such as IL-1, IL-6, IL-7, IL-12, IFN- γ , TNF- α , IP-10, MIP-1A, MCP-1, GCSF, and IP-10, have been observed in COVID-19 patients and are generally associated with severe lung damage [83–85]. Activated resident macrophages and pneumocytes initiate an inflammatory response triggered by the presence of SARS-CoV-2 in the lungs, leading to the overproduction of proinflammatory cytokines and chemokines, which are involved in endothelial cell apoptosis, increased vascular permeability, pulmonary exudation, hypoxia, and multiple organ failure [86]. Overproduction of cytokines is related to the development of clinical symptoms. For example, IFN- γ can cause fever, chills, headaches, dizziness, and fatigue; TNF- α is associated with flu-like symptoms [87]; and IL-6 is associated with activation of the complement and coagulation cascade, which leads to diffuse intravascular coagulation (DIC). IL-6 also promotes myocardial dysfunction [88]. Together with reactive oxygen species, IL-6, IL-8, IL-1 β , GM-CSF, and other chemokines cause ARDS, leading to pulmonary fibrosis and death. In the early stages of the infection, a hyper-inflammatory state is followed by an immunosuppressed state, and this is potentially associated

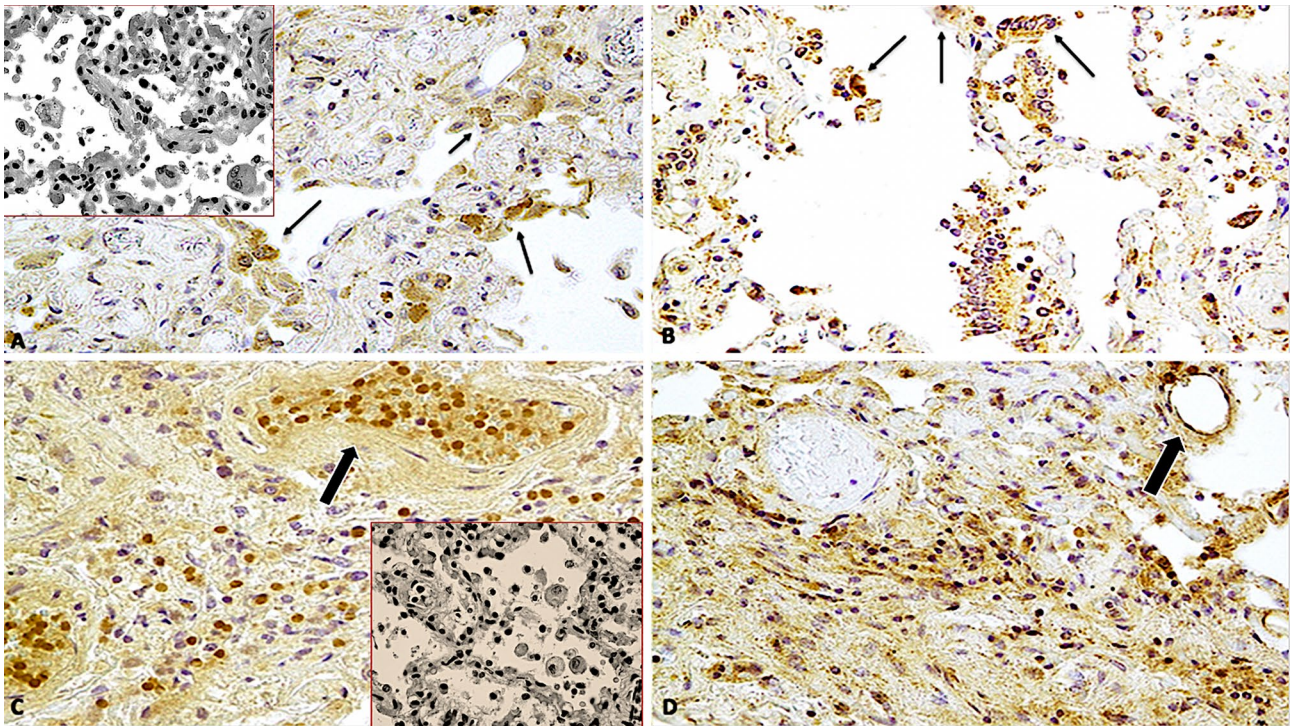

Fig. 4 **A, B** Immunohistochemical reaction of IL-15 in group of COVID-19-related death showed a strong positive reaction (arrows) in capillary-alveolar endothelial cells in lung samples ($\times 100, \times 60$); insert in (a): control case ($\times 60$); **C, D** TNF- α showed a

diffusely positive reaction in capillary-alveolar endothelial cells in the COVID-19 group, expressed by brown dots in the endothelial cells than the negative control case ($\times 100, \times 60$); insert in (c): control case ($\times 60$)

with a decrease in CD4+ and CD8+ T cells [89]. COVID-19 patients are characterized by a distinct decrease in memory T cells and cytotoxic CD8+ T cells. A decrease in total lymphocytes (CD4+ and CD8+ T cells, B cells, and NK cells) has also been reported [80]; however, the mechanism of lymphopenia is unclear and needs to be investigated further. It has been hypothesized that a direct infection of T cells with SARS-CoV-2 triggers a cytopathic effect; however, the lack of ACE-2 receptors on the lymphocytes seems to exclude the possibility of a direct injury and indicates that SARS-CoV-2 infects human T cell lines through the CD147 spike protein on the surface of T lymphocytes, leading to cell apoptosis [90]. The dysfunction of lymphocytes impairs the adaptive immune response of the host, and an uncontrolled viral infection leads to the increased macrophage infiltration, further worsening the damage to the lungs. Finally, the spread of the virus in the bloodstream directly impacts other organs and leads to a dysfunction of the systemic microcirculation, while the systemic inflammatory response causes viral sepsis. Some authors have proposed the role of neutrophils in the exacerbation of the host response to SARS-CoV-2, wherein they trigger a cascade of inflammatory reactions that facilitate micro-thrombosis and result in damage to the pulmonary, cardiovascular, and renal systems [70, 80, 91].

Clinical characteristics of patients infected with SARS-CoV-2, such as pneumonia, ARDS, sepsis, and multiple organ failure, provide evidence for the fact that the ACE-2 receptors on the ciliated cells of the airway epithelium and alveolar type II cells are the route of viral entry. It is well known that the coronavirus spike protein has 2 domains, S1 and S2. The S1 domain binds to the host ACE-2 receptor, while the S2 domain is responsible for cell membrane fusion. The inflammatory response induced by a viral infection is critical to inhibiting viral replication; however, an excessive immune response could be crucial to the pathogenesis of a disease. The interaction between the spike protein and ACE-2 receptor leads to the downregulation of ACE-2, resulting in the local enhancement of angiotensin II production and unrestricted stimulation of the angiotensin receptor (AT1-R). Additionally, binding of ACE-2 receptor with the SARS-CoV-2 spike glycoprotein induces the formation of syncytial multinucleated cells.

Studies involving cadavers are often limited to a single case or minimally invasive approaches, such as biopsies and thoracotomies, and those involving a large number of cases remain a rarity (Table 2). DAD (exudative/proliferative) with interstitial lymphocytic infiltration and atypical large pneumocytes has been reported in some cases of COVID-19. Mild infiltration of

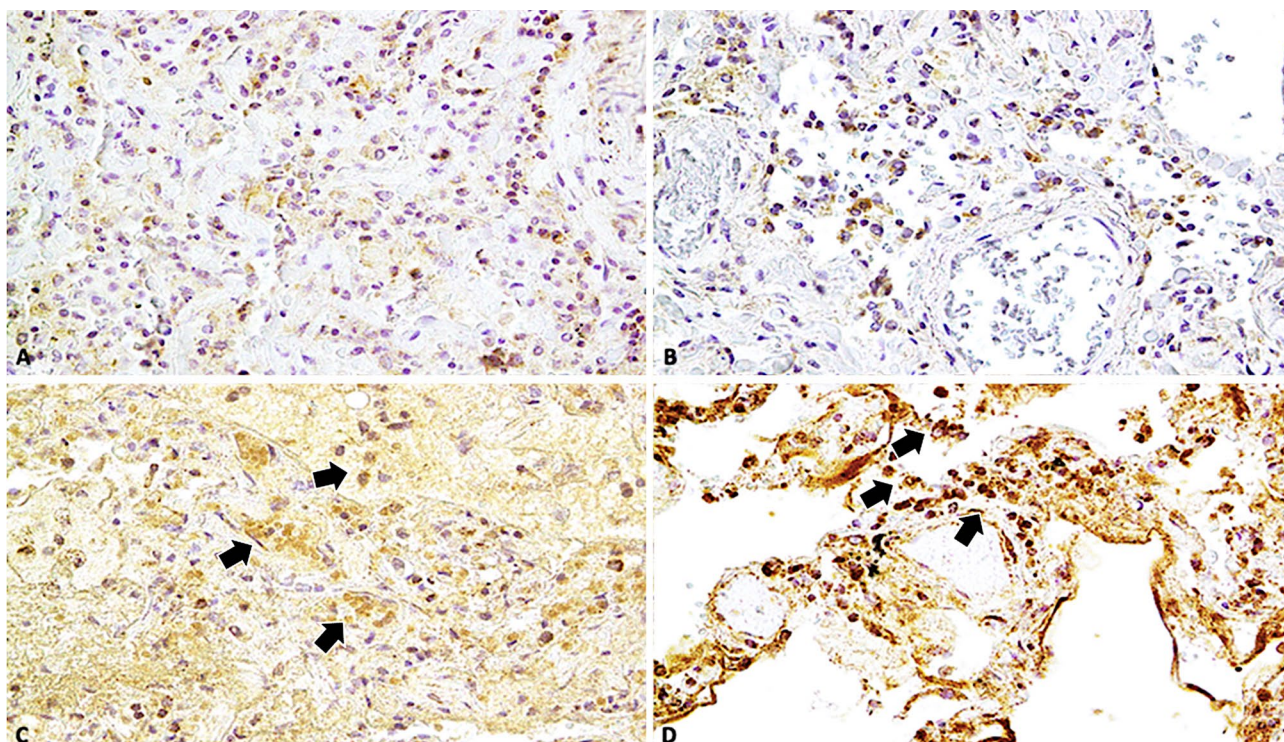

Fig. 5 A Immunohistochemical reaction to CD4+T cells demonstrated a greater positivity in lungs from control group (Group 2) than in COVID-19 group (Group 1); **B** ($\times 60, \times 80$); **C, D** CD8+T cells were more numerous adjacent to the alveolar epithelial lin-

ing in the COVID-19 group than in the control group expressed by brown reactions in the endothelial cells than the negative control case ($\times 80, \times 80$)

interstitial mononuclear inflammatory cells has been occasionally observed in cardiac samples, and the neuroinflammatory response to COVID-19 is still debated. Spleen atrophy, lymph node necrosis, focal hemorrhage, and infiltration of inflammatory cells in the kidney and liver have been reported, demonstrating the impact of the SARS-CoV-2 infection on multiple organs [42, 54, 56, 63, 72, 73]. Immunohistochemistry is

crucial in postmortem investigations, and immunohistochemical staining for various inflammatory cells, such as lymphocytes, macrophages, neutrophils, and endothelial cells, is generally performed in autopsy studies [43, 50–52, 60, 65, 77]. On the other hand, electron microscopy allows for the visualization of intracellular viral particles with distinctive spikes and solar corona distribution [44, 46, 62, 66–70, 75, 92].

Fig. 6 A Heart: immunohistochemistry demonstrated strong reactions (arrows) into the myocardiocytes ($\times 100$); **B, C** Liver cells colonized by numerous viral particles (arrows); diffuse positivity (arrows) to SARS-CoV-2 antigen [nucleocapsid (black arrows) and spike (red arrows)] into the spleen ($\times 100$)



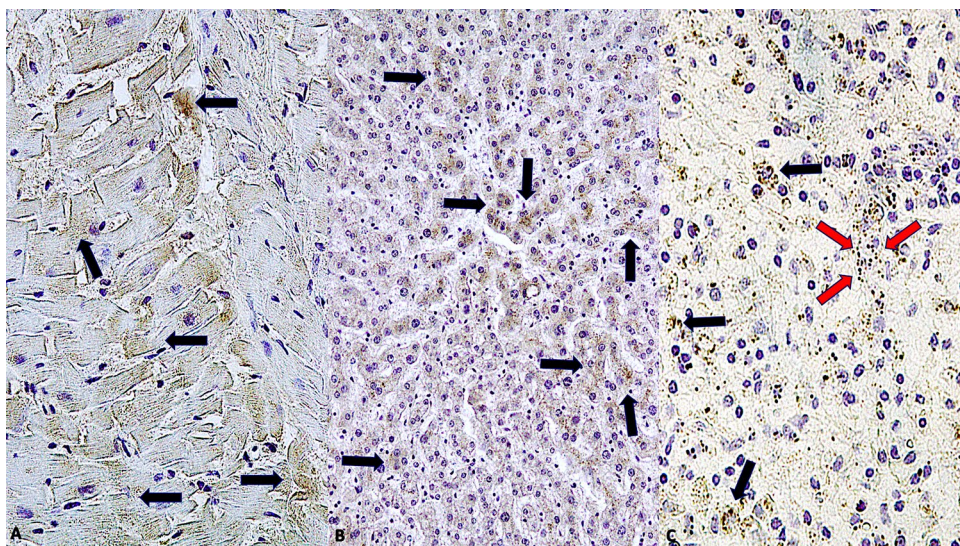

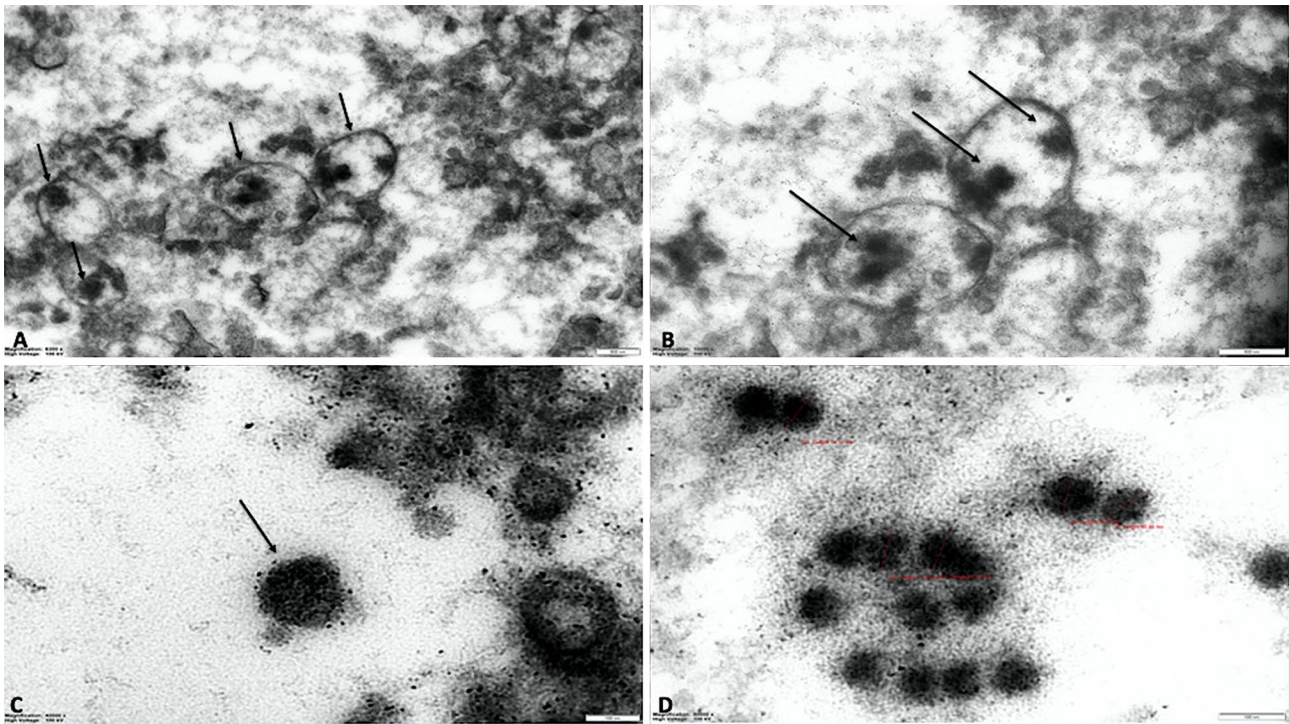

Fig. 7 A, B Lung: transmission electron microscopy demonstrated viral particles into the endothelial cells ($\times 6300, \times 10,000$; bar 500 nm); C, D Glomerular endothelial cells colonized by numerous viral particles ($\times 40,000, \times 50,000$; bar 100 nm)

Lungs and the respiratory system

Clinical studies have reported a correlation between elevated serum levels of proinflammatory cytokines, such as IFN- γ , TNF- α , IL-6, and IL-8, and lung injury and poor prognosis [93]. Postmortem specimens of SARS-CoV-2-infected lungs exhibited histological features of DAD with necrosis of the alveolar lining, hyperplasia of type II pneumocytes, intra-alveolar fibrin deposition, mild interstitial edema, and infiltration of lymphocytes in the perivascular space in the early phase of the infection [43, 44, 51, 65, 70, 72]. Our results confirm the presence of these histological findings in all cases examined. A recent report has described the following 3 fundamental characteristics that connote pulmonary changes induced by COVID-19: severe endothelial injury associated with the intracellular localization of SARS-CoV-2 and disruption of endothelial cell membrane, widespread vascular thrombosis with microangiopathy and occlusion of alveolar capillaries, and growth of new vessels via intussusceptive angiogenesis [50]. Another report also suggested that the magnitude of cytokine secretion is associated with severity of COVID-19 and that postmortem lung samples showed higher endothelial expression of IL-6 and TNF- α in the diseased condition than in control condition. These pathological modifications reflect endothelial dysfunction, which when combined with pyroptosis can lead to systemic thrombosis [94].

Our findings support this. Immunohistochemical evaluation of pro-inflammatory cytokines showed a high and widespread lung expression of IL1 β , IL-6, IL-15 and TNF- α in deaths caused by severe COVID-19 pneumonia. We also found an increase in MCP-1 expression compared to controls, which is consistent with local macrophage activation.

Infiltration of inflammatory cells, represented by CD4+ and CD8+ lymphocytes in the perivascular space, ranged from scarce to moderate according to disease severity. Some authors have described a paucity of CD8+, CD57+, and NK cells in the alveolar septa, lymphoid organs (spleen and lymph nodes), and peripheral blood of COVID-19 patients [43, 70]. A paucity of CD20+B cells has also been reported in a few cases.

Our results do not confirm these data. The immunohistochemical investigations carried out in our study revealed the presence of abundant lymphocytes (CD45+) in the alveolar septa. These were mainly identified as CD8+ T lymphocytes and B (CD20+) lymphocytes. CD4+ T lymphocytes were few in number, even less numerous than in the control group (difference not statistically significant). This difference could be attributed to the clinical history of our cases: almost all subjects died outside a hospital setting and therefore did not receive specific or symptomatic therapies that could have modulated the inflammatory response [95].

CD68+ macrophages and atypical giant cells have been observed in alveolar spaces in COVID-19 patients, and

type II pneumocytes with the enlarged, bright, eosinophilic nucleoli have been reported to increase in size in the diseased condition [70]. Intraluminal CD61 + megakaryocytes, associated with the production of fibrin and platelets, exhibited nuclear hyperchromasia and atypia in COVID-19 patients [60]. In some cases of COVID-19, superimposed bronchopneumonia has been reported, and vascular thrombosis with microangiopathy and occlusion of alveolar capillaries has also been observed in lung samples of patients with COVID-19 [63]. Immunohistochemical investigations showed a higher number of ACE-2-positive cells in the lungs of patients with COVID-19 than that in uninfected controls. Studies have reported that Ki-7 was expressed in alveolar and bronchiolar cells, indicating a high index of epithelial cell proliferation, in COVID-19 patients [43]. Squamous metaplasia in the distal airways and alveoli refers to the proliferation of bronchiolar basal cells in response to an epithelial injury. Electron microscopic analysis has revealed significant changes in endothelial morphology, including disruption of intercellular junctions, cell swelling, and a loss of contact with the basal membrane, in COVID-19 patients. Round viral particles were also observed in the tracheal, bronchial, type I, and type II alveolar epithelial cells in COVID-19 patients.

Heart and cardiovascular system

The mechanisms underlying the pathogenesis of SARS-CoV-2 in patients with cardiovascular comorbidities are still not completely understood. Increasing cardiac stress due to respiratory failure and hypoxemia, myocardial viral infection, indirect injury from a systemic inflammatory response, or a combination of all 3 mechanisms has been proposed as the underlying mechanism [96–98]. It has been hypothesized that the downregulation of ACE-2 in response to a SARS-CoV-2 infection leads to myocardial dysfunction, potentiating angiotensin II release and AT1-R stimulation [99].

In the literature, papers highlight the presence of vascular endotheliitis, thrombosis and angiogenesis in COVID-19. Endothelial and platelet dysfunction are considered important players in the multifactorial pathogenesis of COVID-19-associated coagulopathy [61].

The mechanisms involved can be summarised as follows:

1. Endothelial cell dysfunction and apoptosis could lead to basal membrane exposure resulting in macro- and/or micro-thrombotic angiopathy.
2. Endothelial cell damage due to ATII upregulation would underlie organ or generalised vasoconstrictive responses.
3. Endothelial cells have often been recognised as part of the innate immune system and could be responsible for an exacerbated response in the inflammatory phase of the disease.

4. Microangiopathy could be supported locally by an endotheliitis demonstrated by perivascular inflammatory infiltrates.
5. Generalised cellular hypoxia may finally result from mitochondrial dysfunction conducting to endothelial cell dysfunction [100].

The damaging action may occur through tissue factor (TF) activation, which occurs mainly in the endothelium, platelets and perivascular cells. Due to the increase in angiotensin 2 (AT2) in response to down-regulation of angiotensin-converting enzyme 2 (ACE-2), TF overexpression is most likely a trigger for TF activation [101]. The SARS-CoV-2 virus uses ACE2 and transmembrane serine protease 2 (TMPRSS2) to infect cells. The balance between circulating ACE2 and membrane-bound ACE2 receptor is therefore crucial to prevent SARS-CoV-2 entry into target cells, a mechanism dependent on membrane-bound ACE2 receptors [102].

It is interesting to stress the importance of pericytes. These perivascular cells are responsible for maintaining the integrity of microvessels and show high expression of the ACE2 receptor. The authors hypothesised that the decrease in pericytes and the apoptotic mechanism due to direct damage by SARS-CoV-2 could be the initial trigger of microvasculopathy [103]. The virus affects not only the epithelial cells of the lung parenchyma via ACE2, but also endothelial cells throughout the body, thus leading to generalised endothelial damage and inflammation, so-called endotheliitis. In patients with severe COVID-19 infection, endotheliitis is demonstrated both by an increase in the number of circulating endothelial cells and by elevated levels of soluble endothelial cell adhesion molecules and inflammatory cytokines [104]. In post-mortem studies, the accumulation of lymphocytes, plasma cells and macrophages under the endothelial cells and in the perivascular spaces is described [61]. Histological findings from both in vivo biopsies and post-mortem investigations, showed lymphocytic endotheliitis with apoptotic bodies and viral inclusion in various organs. Severe inflammation with endotheliitis may lead to disseminated intravascular coagulation with subsequent thrombosis of small or large vessels [98]. Pathological findings such as cell swelling, severe endothelial injury, disruption of intercellular junctions and loss of basement membrane contact in COVID-19 patients indicate the progression from activation to dysfunction until destruction of endothelial cells, which, supported by vascular endotheliitis, leads to the formation of capillary microthrombi [50, 105].

Myocardial damage and heart failure have been reported to be associated with high levels of troponin I and B-type natriuretic protein and high mortality rates [106]. There are no studies that have demonstrated the presence of

SARS-CoV-2 within the myocardial tissue, and reports of infiltration of the myocardium by macrophages and CD4 + T lymphocytes is limited to single case studies [25, 62, 107].

In the evaluation about the localization of the virus, we detected the presence of cytoplasmic inclusions in the heart stained with both anti-SARS-CoV-2 antibodies used by us. We interpreted the result as the presence of the virus in myocardiocytes. It is emphasized that myocarditis or signs of local inflammation were not detected in any case in our study.

Viral particles have been observed within endothelial cells using electron microscopy, demonstrating the direct cellular impact of SARS-CoV-2 on the cardiovascular system [108]. Direct endothelial cell damage is associated with the dysregulation of vascular tone and homeostasis, microvascular vasoconstriction and ischemia, and a pro-coagulant state. Ischemic injury of myocytes has been reported by Buja et al. [68] and Menter [44]. Arrhythmias, such as tachycardia, bradycardia, and asystole, have also been reported in COVID-19 patients and are associated with hypoxemia, metabolic derangements, systemic inflammation, or myocarditis. A possible role of the prothrombotic state has been hypothesized in COVID-19 patients exhibiting acute coronary syndromes and myocardial infarction [109].

It has been hypothesized that a thrombophilic state could be induced as a result of SARS-CoV-2 infection via the activation of the coagulation system. Prothrombin time and activated partial thromboplastin time are increased during activation of coagulation and decreased in cases of consumptive coagulopathy in patients with COVID-19; fibrinogen expression is also increased in these patients [110]. Further, the thrombin-antithrombin complex, fibrin-degradation products and D-dimers were found to be increased in the late stages of the disease. In addition, platelet counts decreased in the late stages of the infection. The mechanism under DIC in COVID-19 patients has not been clearly identified, and infection-induced coagulopathy and secondary hyperfibrinolysis are hypothesized to be involved [111]. In a study by Wichmann et al. [63], of the 12 autopsies performed, deep vein thrombosis occurred in 58% of the cases, and in one-third of these, pulmonary thromboembolism was the cause of death. Fatal pulmonary thromboembolism has also been described by Lax et al. [56]. A causal relationship between the inflammatory and reparative process, involving DAD, is hypothesized to lead to endothelial damage [62, 112].

Renal system

The impact of a SARS-CoV-2 infection on the renal system has been reported in a clinical study, wherein the patients exhibited proteinuria, hematuria, elevated blood urea nitrogen levels, and acute kidney injury [69]. In a study by Pei

et al. [113], a higher mortality was observed in the early stages of infection in patients who exhibited symptoms of renal involvement. The severity of pneumonia triggered by the SARS-CoV-2 infection is a risk factor for acute kidney injury in COVID-19 patients. Ischemic injury, cytokine storm, and direct viral infection are plausible mechanisms of renal injury in COVID-19. In addition, acute tubular necrosis, loss of brush border cells, vacuolar degeneration, dilatation of the tubular lumen with cellular debris and necrosis, and detachment of the epithelium from the tubular basement membrane have been observed via light microscopy in patients with COVID-19 [44]. Immunohistochemical staining revealed an altered ACE-2 expression pattern in the kidneys of COVID-19 patients, with elevated expression in proximal tubular cells in areas of severe acute tubular injury. The tubular and glomerular visceral epithelial cells of the kidney are the main targets of SARS-CoV-2, while the endothelium seems to be excluded from direct damage. In the kidneys, ACE-2 is expressed in the apical brush border cells of the proximal tubules and in the podocytes, while it is not expressed in the endothelial cells. This peculiar distribution may explain the presence of viral particles in the tubular epithelium and podocytes in autopsy samples subjected to electron microscopic analysis [69, 92]. Recently, the involvement of CD147, a transmembrane glycoprotein that is highly expressed on the surface of proximal tubular epithelial cells and infiltrating inflammatory cells and is targeted by SARS-CoV-2, in diseases of the kidney has been hypothesized. Ischemic changes with accumulation of plasma in Bowman's space have also been reported in some COVID-19 cases.

Conclusions

Our study highlights the morphological impact of the cytokine storm triggered by SARS-CoV-2 infection and the potent inflammatory response involved in the pathogenesis of COVID-19. The cytokines involved are a complex group of mediators, particularly proinflammatory cytokines such as IL-1 β , IL-6, IL-15, and TNF- α , which are produced at sites of tissue inflammation [83, 114, 115].

We have experimentally confirmed that there is a specific immune response, with a cytokine storm linked to coagulopathy [53]. Further autopsy studies are needed to expand this evidence and highlight the pathognomonic signs of the disease, as well as to facilitate the establishment of standard practices for collection of autopsy and postmortem data [116, 117].

Key points

1. The aim of this study was to clarify the correlation between infection due to SARS-COV-2 and the inflammatory response, and to investigate the expression of cytokines such as TNF- α , IL-1 β , IL-6, MCP-1, IL-10,

- IL-15, and leukocyte markers (CD 4, CD 8, CD20, CD 45) in cases of COVID-19 deaths.
2. Our study highlights the morphological impact of the cytokine storm triggered by SARS-CoV-2 infection and the potent inflammatory response involved in the pathogenesis of COVID-19.
 3. The cytokines involved are a complex group of mediators, particularly proinflammatory cytokines such as IL-1 β , IL-6, IL-15, and TNF- α , which are produced at sites of tissue inflammation.
 4. Post the cytokine storm, the virus targets organs that express ACE-2, such as the lungs, heart, and kidneys.

Acknowledgements We acknowledge and thank Prof. Piero G. Giuliani of the Department of Life Sciences, University of Trieste, Italy for his expertise in producing the electron micrographs shown in this paper, and Dr. Alessandra De Salvia Director of Legal Medicine, Treviso Hospital, Italy for continuous collaboration.

Author Contributions Conceptualization, M.N., S.DE. and V.F.; methodology, M.C. and P.F.; formal analysis, M.Mi.; investigation, M.N., D.B., M.M., M.Z., M.L., C.M. and S.DE.; resources, M.R.G.; data curation, O.T.; writing—original draft preparation, P.Fi. and L.A.; writing—review and editing, A.S. and M.S. All authors have read and agreed to the published version of the manuscript.

Funding Open access funding provided by Università degli Studi di Roma La Sapienza within the CRUI-CARE Agreement.

Declarations

Ethical approval This study has been approved (N 342/2020/Oss/AOUFe0) on April 7th, 2020 by the competent Ethics Committee (CE-AVEC: Comitato Etico di Area Vasta Emilia Centro della Regione Emilia-Romagna) according to the Italian law.

Open Access This article is licensed under a Creative Commons Attribution 4.0 International License, which permits use, sharing, adaptation, distribution and reproduction in any medium or format, as long as you give appropriate credit to the original author(s) and the source, provide a link to the Creative Commons licence, and indicate if changes were made. The images or other third party material in this article are included in the article's Creative Commons licence, unless indicated otherwise in a credit line to the material. If material is not included in the article's Creative Commons licence and your intended use is not permitted by statutory regulation or exceeds the permitted use, you will need to obtain permission directly from the copyright holder. To view a copy of this licence, visit <http://creativecommons.org/licenses/by/4.0/>.

References

1. Rothan HA, Byrareddy SN. The epidemiology and pathogenesis of coronavirus disease (COVID-19) outbreak. *J Autoimmun.* 2020;109:102433.
2. Adhikari SP, Meng S, Wu YJ, MaoYP, Ye RX, Wang QZ, et al. Epidemiology, causes, clinical manifestation and diagnosis, prevention and control of the coronavirus disease (COVID-19) during the early outbreak period: a scoping review. *Infect Dis Poverty.* 2020;9:29.
3. Ahn DG, Shin HJ, Kim MH, Lee S, Kim HS, Myoung J, et al. Current status of epidemiology, diagnosis, therapeutics and vaccines for novel coronavirus disease 2019 (COVID-19). *J Microbiol Biotechnol.* 2020;30:313–24.
4. Peirlinck M, Linka K, Costabal FS, Kuhl E. Outbreak dynamics of COVID-19 in China and the United States. *Biomech Model Mechanobiol.* 2020;19:2179–93.
5. Harapan H, Itoh N, Yufika A, Winardi W, Keam S, Te H, et al. Coronavirus disease 2019 (COVID-19): a literature review. *J Infect Public Health.* 2020;13:667–73.
6. Shi P, Dong Y, Yan H, Zhao C, Li X, Liu W, et al. Impact of temperature on the dynamics of the COVID-19 outbreak in China. *Sci Total Environ.* 2020;728:138890.
7. Allaerts W. How could this happen? Narrowing down the contagion of COVID-19 and preventing acute respiratory distress syndrome (ARDS). *Acta Biotheor.* 2020;68:441–52.
8. Devi S. Travel restrictions hampering COVID-19 response. *Lancet.* 2020;395:1331–2.
9. Saez M, Tobias A, Varga D, Barcelò MA. Effectiveness of the measures to flatten the epidemic curve of COVID-19. The case of Spain. *Sci Total Environ.* 2020;727:138761.
10. Tsang TK, Wu P, Lin Y, Lau EHY, Leung GM, Cowling BJ. Effect of changing case definitions for COVID-19 on the epidemic curve and transmission parameters in mainland China: a modelling study. *Lancet Public Health.* 2020;5:e289–96.
11. Sun T, Weng D. Estimating the effects of asymptomatic and imported patients on COVID-19 epidemic using mathematical modeling. *J Med Virol.* 2020;92:1995–2003.
12. Gatto M, Bertuzzo E, Mari L, Miccoli S, Carraro L, Casagrandi R, et al. Spread and dynamics of the COVID-19 epidemic in Italy: effects of emergency containment measures. *Proc Natl Acad Sci USA.* 2020;117:10484–91.
13. Moirano G, Schmid M, Barone-Adesi F. Short-term effects of mitigation measures for the containment of the COVID-19 outbreak: an experience from northern Italy. *Disaster Med Public Health Prep.* 2020;14:e3–4.
14. Du W, Han S, Li Q, Zhang Z. Epidemic update of COVID-19 in Hubei Province compared with other regions in China. *Int J Infect Dis.* 2020;95:321–5.
15. Yue M, Clapham HE, Cook AR. Estimating the size of a COVID-19 epidemic from surveillance systems. *Epidemiology.* 2020;31:567–9.
16. Han Y, Liu Y, Zhou L, Chen E, Liu P, Pan X, et al. Epidemiological assessment of imported coronavirus disease 2019 (COVID-19) cases in the most affected city outside of Hubei Province, Wenzhou, China. *JAMA Netw Open.* 2020;3:e206785.
17. Coronaviridae Study Group of the International Committee on Taxonomy of Viruses. The species Severe acute respiratory syndrome-related coronavirus: classifying 2019-nCoV and naming it SARS-CoV-2. *Nat Microbiol.* 2020;5:536–44.
18. Zhou P, Yang XL, Wang XG, Hu B, Zhang L, Zhang W, et al. A pneumonia outbreak associated with a new coronavirus of probable bat origin. *Nature.* 2020;579:270–3.
19. Lu R, Zhao X, Li J, Niu P, Yang B, Wu H, et al. Genomic characterisation and epidemiology of 2019 novel coronavirus: implications for virus origins and receptor binding. *Lancet.* 2020;395:565–74.
20. Hamid S, Mir MY, Rohela GK. Novel coronavirus disease (COVID-19): a pandemic (epidemiology, pathogenesis and potential therapeutics). *New Microbes New Infect.* 2020;35:100679.
21. Baloch S, Baloch MA, Zheng T, Pei X. The coronavirus disease 2019 (COVID-19) pandemic. *Tohoku J Exp Med.* 2020;250:271–8.
22. Sun K, Chen J, Viboud C. Early epidemiological analysis of the coronavirus disease 2019 outbreak based on crowdsourced data:


- a population-level observational study. *Lancet Digital Health*. 2020;2:e201–8.
23. McKee M. A European roadmap out of the covid-19 pandemic. Coordination between countries is crucial. *BMJ*. 2020;369:m1556.
 24. Liu K, Ai S, Song S, Zhu G, Tian F, Li H, et al. Population movement, city closure in Wuhan and geographical expansion of the 2019-nCoV pneumonia infection in China in January 2020. *Clin Infect Dis*. 2020;71:2045–51.
 25. Akhmerov A, Marbàn E. COVID-19 and the heart. *Circ Res*. 2020;126:1443–55.
 26. Edler C, Schroder AS, Aepfelbacher M, Fitzek A, Heinemann A, Heinrich F, et al. Dying with SARS-CoV-2 infection – an autopsy study of the first consecutive 80 cases in Hamburg, Germany *Int J Leg Med*. 2020;134:1275–84.
 27. Buja LM, Wolf DA, Zhao B, Akkanti B, McDonald M, Lelenwa L, et al. The emergencing spectrum of cardiopulmonary pathology of the coronavirus disease 2019 (COVID-19): Report of 3 autopsies from Houston, Texas, and review of autopsy findings from other United States cities. *Cardiovasc Pathol*. 2020;48:107233.
 28. Salerno M, Sessa F, Piscopo A, Montana A, Torrisi M, Patanè F, et al. No autopsies on COVID-19 Death: a missed opportunity and the lockdown of Science. *J Clin Med*. 2020;9:1472.
 29. Maiese A, Manetti AC, Bosetti C, del Duca F, La Russa R, Frati P, et al. SARS-CoV-2 and the brain: a review of the current knowledge on neuropathology in COVID-19. *Brain Pathol* (in press).
 30. Tzankov A, Jonigk D. Unlocking the lockdown of science and demystifying COVID-19: how autopsies contribute to our understanding of a deadly pandemic. *Virchows Arch*. 2020;477:331–3.
 31. Barth RF, Xu X, Buja LM. A call to action. The need for autopsies to determine the full extent of organ involvement associated with COVID-19. *Chest*. 2020;158:43–4.
 32. Centers for Disease Control and Prevention. Coronavirus Disease 2019 (COVID-19). Collection and submission of postmortem specimens from deceased persons with known or suspected COVID-19. 2020. <https://eaaf.org/wp-content/uploads/covid19-PDFs/EEUU/CDC-guidance-postmortem-specimens.pdf>. Accessed 22 Nov 2020.
 33. Osborn M, Lucas S, Stewart R, Swift B, Youd E. Autopsy practice relating to possible cases of COVID-19 (2019-nCov, novel coronavirus from China 2019/2020) secondary autopsy practice relating to possible cases of COVID-19 (2019-nCov, novel coronavirus from China 2019/2020). 2020. <https://www.rcpath.org/uploads/assets/d5e28baf-5789-4b0f-acecfe370eee6223/fe8fa85a-f004-4a0c-81ee4b2b9cd12cbf/Briefing-on-COVID-19-autopsy-Feb-2020.pdf>. Accessed 20 Feb 2020.
 34. Basso C, Calabrese F, Sbaraglia M, Del Vecchio C, Carretta G, Saieva A, et al. Feasibility of postmortem examination in the era of COVID-19 pandemic: the experience of a Northeast Italy University Hospital. *Virchows Arch*. 2020;477:341–7.
 35. Fineschi V, Aprile A, Aquila I, Arcangeli M, Asmundo A, Bacchi M, et al. Management of the corpse with suspect, probable or confirmed COVID-19 respiratory infection – Italian interim recommendations for personnel potentially exposed to material from corpses, including body fluids, in morgue structures and during autopsy practice. *Pathologica*. 2020;112:64–77.
 36. Santurro A, Scopetti M, D’Errico S, Fineschi V. A technical report from the Italian SARS-CoV-2 outbreak. Postmortem sampling and autopsy investigation in cases of suspected or probable COVID-19. *Forensic Sci Med Pathol*. 2020;16:471–6.
 37. Hanley B, Lucas SB, Youd E, Swift B, Osborn M. Autopsy in suspected COVID-19 cases. *J Clin Pathol*. 2020;73:239–42.
 38. Sapino A, Facchetti F, Bonoldi E, Gianatti A, Barbareschi M, on behalf of Società Italiana di Anatomia Patologica e Citologia – SIAPEC, et al. The autopsy debate during the COVID-19 emergency: the Italian experience. *Virchows Arch*. 2020;476:821–3.
 39. Keten D, Okdemir E, Keten A. Precautions in post-mortem examinations in Covid-19 – related deaths: recommendations from Germany. *J Forensic Leg Med*. 2020;73:102000.
 40. Bradley BT, Maioli H, Johnston R, Chaudhry I, Fink SL, Xu H, et al. Histopathology and ultrastructural findings of fatal COVID-19 infections in Washington State: a case series. *Lancet*. 2020;396:320–32.
 41. Giacca M, Bussani R, Schneider E, Zentilin, L, Collesi C, Ali H, et al. Persistence of viral RNA, widespread thrombosis and abnormal cellular syncytia are hallmarks of COVID-19 lung pathology. *EBioMedicine*. 2020;61:103104.
 42. Copin MC, Parmentier E, Duburcq T, Poissy J, Mathieu D, the Lille COVID-19 ICU and Anatomopathology Group. Time to consider histologic pattern of lung injury to treat critically ill patients with COVID-19 infection. *Intensive Care Med*. 2020;46:1124–6.
 43. Duarte-Neto AN, Monteiro RAA, da Silva LFF, Malheiros DMAC, de Oliveira EP, Theodoro-Filho J, et al. Pulmonary and systemic involvement in COVID-19 patients assessed with ultrasound-guided minimally invasive autopsy. *Histopathology*. 2020;77:186–97.
 44. Menter T, Haslbauer JD, Nienhold R, Savic S, Deigendesch H, Frank S, et al. Postmortem examination of COVID-19 patients reveals diffuse alveolar damage with severe capillary congestion and variegated findings in lungs and other organs suggesting vascular dysfunction. *Histopathology*. 2020;77:198–209.
 45. Xu X, Chang XN, Pan HX, Su H, Huang B, Yang M, et al. Pathological changes of the spleen in ten patients with coronavirus disease 2019 (COVID-19) by postmortem needle autopsy. *Zhonghua Bing Li Xue Za Zhi*. 2020;49:576–82.
 46. Yan L, Mir M, Sanchez P, Beg M, Peters J, Enriquez O, et al. Autopsy report with clinical pathological correlation. *Arch Pathol Lab Med*. 2020;144:1041–7.
 47. Dell’Aquila M, Cattani P, Fantoni M, Marchetti S, Aquila I, Stigliano E, et al. Postmortem swabs in the SARS-CoV-2 pandemic: report on 12 complete clinical autopsy cases. *Arch Pathol Lab Med*. 2020;144:1298–302.
 48. Bossmuller H, Traxler S, Bitzer M, Haberle H, Raiser W, Nann D, et al. The evolution of pulmonary pathology in fatal COVID-19 disease: an autopsy study with clinical correlation. *Virchows Arch*. 2020;477:349–57.
 49. Navarro Conde P, Alemany Monraval P, Medina Medina C, Jimenez Sanchez A, Teruel JCA, Ferrando Marco J, et al. Autopsy findings from the first known death from Severe Acute Respiratory Syndrome SARS-CoV-2 in Spain. *Rev Esp Patol*. 2020;53:188–92.
 50. Ackermann M, Verleden SE, Kuehnel M, Haverich A, Welte T, Laenger F, et al. Pulmonary vascular endothelialitis, thrombosis, and angiogenesis in Covid-19. *N Engl J Med*. 2020;383:120–8.
 51. Aguiar D, Lohrinus JA, Schibler M, Fracasso T, Lardi C. Inside the lungs of COVID-19 disease. *Int J Legal Med*. 2020;134:1271–4.
 52. Carsana L, Sonzogni A, Nasr A, Rossi RS, Pellegrinelli A, Zerbi P, et al. Pulmonary post-mortem findings in a series of COVID-19 cases from northern Italy: a two centre descriptive study. *Lancet Infect Dis*. 2020;20:1135–40.
 53. Cipolloni L, Sessa F, Bertozzi G, Baldari B, Cantatore S, Testi R, et al. Preliminary post-mortem COVID-19 evidence of endothelial injury and factor VIII hyperexpression. *Diagnostics (Basel)*. 2020;10:575.
 54. Bogdanović M, Atanasijević T, Popović V, Mihailović Z, Radnić B, Durmić T. Is the role of forensic medicine in the covid-19 pandemic underestimated? *Forensic Sci Med Pathol*. 2020;1–3.
 55. Grosse C, Grosse A, Salzer HJF, Dunser MW, Motz R, Langer R. Analysis of cardiopulmonary findings in COVID-19 fatalities: high incidence of pulmonary artery thrombi and

- acute suppurative bronchopneumonia. *Cardiovasc Pathol.* 2020;49:107263.
56. Lax SF, Skok K, Zechner P, Kessler HH, Kaufmann N, Koelblinger C, et al. Pulmonary arterial thrombosis in COVID-19 with fatal outcome: results from a prospective, single-center, clinicopathologic case series. *Ann Intern Med.* 2020;173:350–61.
 57. Scopetti M, Santurro A, Tartaglia R, Frati P, Fineschi V. Expanding frontiers of risk management: care safety in nursing home during COVID-19 pandemic. *Int J Qual Health Care.* 2020;33:mzaa085.
 58. Rummelink M, De Mendonca R, D'Haene N, De Clercq S, Verocq C, Lebrun L, et al. Unspecific post-mortem findings despite multiorgan viral spread in COVID-19 patients. *Crit Care.* 2020;24:495.
 59. Schaller T, Hirschebuhl K, Burkhardt K, Braun G, Trepel M, Markl B, et al. Postmortem examination of patients with COVID-19. *JAMA.* 2020;323:2518–20.
 60. Suess C, Hausmann R. Gross and histopathological pulmonary findings in a COVID-19 associated death during self-isolation. *Int J Legal Med.* 2020;134:1285–90.
 61. Varga Z, Flammer AJ, Steiger P, Haberecker M, Andermatt R, Zinkernage AS, et al. Endothelial cell infection and endotheliitis in COVID-19. *Lancet.* 2020;395:1417–8.
 62. Tombolini A, Scendoni R. SARS-CoV-2-related deaths in routine forensic autopsy practice: histopathological patterns. *Int J Legal Med.* 2020;134:2205–8.
 63. Wichmann D, Sperhake JP, Lutgehetmann M, Steure S, Edler C, Heinemann A, et al. Autopsy findings and venous thromboembolism in patients with COVID-19. A prospective cohort study. *Ann Intern Med.* 2020;173:268–77.
 64. Youd E, Moore L. COVID-19 autopsy in people who died in community settings: the first series. *J Clin Pathol.* 2020;73:840–4.
 65. Barton LM, Duval EJ, Stroberg E, Ghosh S, Mukhopadhyay S. COVID-19 autopsies, Oklahoma, USA. *Am J Clin Pathol.* 2020;153:725–33.
 66. Franks TJ, Chong PY, Chui P, Galvin JR, Lourens RM, Reid AH, et al. Lung pathology of severe acute respiratory syndrome (SARS): a study of 8 autopsy cases from Singapore. *Hum Pathol.* 2003;34:743–8.
 67. Bryce C, Grimes Z, Pujadas E, Ahuja S, Beasley MB, Albrecht R, et al. Pathophysiology of SARS-CoV-2: targeting of endothelial cell renders a complex disease with thrombotic microangiopathy and aberrant immune response. The Mount Sinai COVID-19 autopsy experience. *medRxiv.* 2020;20099960.
 68. Sessa F, Bertozzi G, Cipolloni L, Baldari B, Cantatore S, D'Errico S, et al. Clinical-forensic autopsy findings to defeat COVID-19 disease: A literature review. *J Clin Med.* 2020;9:2026.
 69. Farkash EA, Wilson AM, Jentzen JM. Ultrastructural evidence for direct renal infection with SARS-CoV-2. *J Am Soc Nephrol.* 2020;31:1683–7.
 70. Fox SE, Akmatbekov A, Harbert JL, Li G, Quincy Brown J, Vander Heide RS. Pulmonary and cardiac pathology in African American patients with Covid-19: an autopsy series from New Orleans. *Lancet Respir Med.* 2020;8:681–6.
 71. Iuga AC, Marboe CC, Yilmaz MM, Lefkowitz JH. Adrenal vascular changes in COVID-19 autopsies. *Arch Pathol Lab Med.* 2020;144:1159–60.
 72. Konopka KE, Wilson A, Myers JL. Postmortem lung findings in an asthmatic patient with Coronavirus disease 2019. *Chest.* 2020;158:e99–101.
 73. Lacy JM, Brooks EG, Akers J, Armstrong D, Decker L, Gonzalez A, et al. COVID-19: postmortem diagnostic and biosafety considerations. *Am J Forensic Med Pathol.* 2020;41:143–51.
 74. Martines RB, Ritter JM, Matkovic E, Gary J, Bollweg BC, Bullock H, et al. Pathology and Pathogenesis of SARS-CoV-2 associated with fatal coronavirus disease. *United States Emerg Infect Dis.* 2020;26:2005–15.
 75. Paniz-Mondolfi A, Bryce C, Grimes Z, Gordon RE, Reidy J, Lednicky J, et al. Central nervous system involvement by severe acute respiratory syndrome coronavirus-2 (SARS-CoV-2). *J Med Virol.* 2020;92:699–702.
 76. Rapkiewicz AV, Mai X, Carsons SE, Pittaluga S, Kleiner DE, Berger JS, et al. Megakaryocytes and platelet-fibrin thrombi characterize multi-organ thrombosis at autopsy in COVID-19: a case series. *EClinicalMedicine.* 2020;24:100434.
 77. Reichard RR, Kashani KB, Boire NA, Constantopoulos E, Guo Y, Lucchinetti CF. Neuropathology of COVID-19: a spectrum of vascular and acute disseminated encephalomyelitis (ADEM)-like pathology. *Acta Neuropathol.* 2020;140:1–6.
 78. Santoriello D, Khairallah P, Bomback AS, Xu K, Kudose S, Batal I, et al. Postmortem kidney pathology findings in patients with COVID-19. *J Am Soc Nephrol.* 2020;31:2158–67.
 79. Wang C, Xie J, Zhao L, Fei X, Zhang H, Tan Y, et al. Alveolar macrophage dysfunction and cytokine storm in the pathogenesis of two severe COVID-19 patients. *EBioMedicine.* 2020;57:102833.
 80. Okudela K, Hayashi H, Yoshimura Y, Sasaki H, Horiuchi H, Miyata N, et al. A Japanese case of COVID-19: an autopsy report. *Pathol Int.* 2020;70:820–4.
 81. Ye Q, Wang B, Mao J. The pathogenesis and treatment of the “cytokine storm” in COVID-19. *J Infect.* 2020;80:607–13.
 82. Henderson LA, Canna SW, Schulert GS, Volpi S, Lee PY, Kernan KF, et al. On the alert for cytokine storm: immunopathology in COVID-19. *Arthritis Rheumatol.* 2020;72:1059–63.
 83. Han H, Ma Q, Li C, Liu R, Zhao L, Wang W, et al. Profiling serum cytokines in COVID-19 patients reveals IL-6 and IL-10 are disease severity predictors. *Emerg Microbes Infect.* 2020;9:1123–30.
 84. Wu Y, Huang X, Sun J, Xie T, Lei Y, Muhammad J, et al. Clinical characteristics and immune injury mechanisms in 71 patients with COVID-19. *mSphere.* 2020;5:e00362–20.
 85. Mehta P, McAulley DF, Brown M, Sanchez E, Tattersall RS, Manson JJ, et al. COVID-19: consider cytokine storm syndromes and immunosuppression. *Lancet.* 2020;395:1033–4.
 86. Jose RJ, Manuel A. COVID-19 cytokine storm: the interplay between inflammation and coagulation. *Lancet Respir Med.* 2020;8:e46–7.
 87. Sun X, Wang T, Cai D, Hu Z, Chen J, Liao H, et al. Cytokine storm intervention in the early stages of COVID-19 pneumonia. *Cytokine Growth Factor Rev.* 2020;53:38–42.
 88. Chi Y, Ge Y, Wu B, Zhang W, Wu T, Wen T, et al. Serum cytokine and chemokine profile in relation to the severity of Coronavirus Disease 2019 in China. *J Infect Dis.* 2020;222:746–54.
 89. Kuppalli K, Rasmussen AL. A glimpse into the eye of the COVID-19 cytokine storm. *EBioMedicine.* 2020;55:102789.
 90. Zhang C, Wu Z, Li JW, Zhao H, Wang GQ. Cytokine release syndrome in severe COVID-19: interleukin-6 receptor antagonist tocilizumab may be the key to reduce mortality. *Int J Antimicrob Agents.* 2020;55:105954.
 91. Zhang W, Li L, Liu J, Chen L, Zhou F, Jin T, et al. The characteristics and predictive role of lymphocytes subsets in COVID-19 patients. *Int J Infect Dis.* 2020;99:92–9.
 92. Qu R, Ling Y, Zhang YHZ, Wei LY, Chen X, Li XM, et al. Platelet-to-lymphocyte ratio is associated with prognosis in patients with coronavirus disease-19. *J Med Virol.* 2020;92:1533–41.
 93. Pei G, Zhang Z, Peng J, Liu L, Zhang C, Yu C, et al. Renal involvement and early prognosis in patients with COVID-19 pneumonia. *J Am Soc Nephrol.* 2020;31:1157–65.
 94. Merad M, Martin JC. Pathological inflammation in patients with COVID-19: a key role for monocytes and macrophages. *Nat Rev Immunol.* 2020;20:355–62.

95. Giraldi G, Montesano M, Napoli C, Frati P, La Russa R, Santurro A, et al. Healthcare-associated infections due to multidrug-resistant organisms: a surveillance study on extra hospital stay and direct costs. *Curr Pharm Biotechnol*. 2019;20:643–52.
96. Barnes BJ, Adrper JM, Baxter-Stolzfus A, Borczuk A, Cools-Lartigue J, Crawford JM, et al. Targeting potential drivers of COVID-19: neutrophil extracellular traps. *J Exp Med*. 2020;217:e20200652.
97. Xu Z, Shi L, Wang Y, Zhang J, Huang L, Zhang C, et al. Pathological findings of COVID-19 associated with acute respiratory distress syndrome. *Lancet Respir Med*. 2020;8:420–2.
98. Tomasoni D, Italia L, Adamo M, Inciardi RM, Lombardi CM, Solomon SD, et al. COVID-19 and heart failure: from infection to inflammation and angiotensin II stimulation. Searching for evidence from a new disease. *Eur J Heart Fail*. 2020;22:957–66.
99. Basso C, Leone O, Rizzo S, De Gaspari M, van der Wal AC, Aubry MC, et al. Pathological features of COVID-19 associated myocardial injury: a multicenter cardiovascular pathology study. *Eur Heart J*. 2020;41:3827–35.
100. Quinaglia T, Shabani M, Breder I, Silber HA, Lima JAC, Sposito AC. Coronavirus disease-19: The multi-level, multi-faceted vasculopathy. *Atherosclerosis*. 2021;322:39–50.
101. Cañas CA, Cañas F, Bautista-Vargas M, Bonilla-Abadía F. Role of tissue factor in the pathogenesis of COVID-19 and the possible ways to inhibit it. *Clin Appl Thromb Hemost*. 2021;27:10760296211003984.
102. Pons S, Fodil S, Azoulay E, Zafrani L. The vascular endothelium: the cornerstone of organ dysfunction in severe SARS-CoV-2 infection. *Crit Care*. 2020;24:353.
103. Angeles Montero-Fernandez M, Pardo-Garcia R. Histopathology features of the lung in COVID-19 patients. *Diagn Histopathol (Oxf)*. 2021;27:123–7.
104. Vrints CJM, Krychtiuk KA, Van Craenenbroeck EM, Segers VF, Price S, Heidbuchel H. Endothelialitis plays a central role in the pathophysiology of severe COVID-19 and its cardiovascular complications. *Acta Cardiol*. 2021;76:109–24.
105. Zhang J, Tecson KM, McCullough PA. Endothelial dysfunction contributes to COVID-19-associated vascular inflammation and coagulopathy. *Rev Cardiovasc Med*. 2020;21:315–9.
106. Bojkova D, Wagner JUG, Shumliakivska M, Aslan GS, Saleem U, Hansen A, et al. SARS-CoV-2 infects and induces cytotoxic effects in human cardiomyocytes. *Cardiovasc Res*. 2020;116:2207–15.
107. Guo J, Huang Z, Lin L, Lv J. Coronavirus Disease 2019 (COVID-19) and cardiovascular disease: a viewpoint on the potential influence of angiotensin-converting enzyme inhibitors/angiotensin receptor blockers on onset and severity of Severe Acute Respiratory Syndrome Coronavirus 2 Infection. *J Am Heart Assoc*. 2020;9:e016219.
108. Shi S, Qin M, Cai Y, Liu T, Shen B, Yang F, et al. Characteristics and clinical significance of myocardial injury in patients with severe coronavirus disease 2019. *Eur Heart J*. 2020;41:2070–9.
109. Bhatraju PK, Ghassemieh BJ, Nichols M, Kim R, Jerome KR, Nalla AK, et al. Covid-19 in critically ill patients in the Seattle Region – case series. *N Engl J Med*. 2020;382:2012–22.
110. Castro R, Frishman WH. Thrombotic complications of COVID-19 infection: a review. *Cardiol Rev*. 2020;29:43–7.
111. Liao D, Zhou F, Luo L, Xu M, Wang H, Xia J, et al. Haematological characteristics and risk factors in the classification and prognosis evaluation of COVID-19: a retrospective cohort study. *Lancet Haematol*. 2020;7:e671–8.
112. Deshpande C. Thromboembolic findings in COVID-19 autopsies: pulmonary thrombosis or embolism? *Ann Intern Med*. 2020;173:394–5.
113. Tian S, Hu W, Niu L, Liu H, Xu H, Xiao SY. Pulmonary pathology of early phase 2019 novel coronavirus (COVID-19) pneumonia in two patients with lung cancer. *J Thorac Oncol*. 2020;15:700–4.
114. Tavazzi G, Pellegrini C, Maurelli M, Bellato M, Sciutti F, Bottazzi A, et al. Myocardial localization of coronavirus in COVID-19 cardiogenic shock. *Eur J Heart Fail*. 2020;22:911–5.
115. Su H, Yang M, Wan C, Yi LX, Tang F, Zhu HY, et al. Renal histopathological analysis of 26 postmortem findings of patients with COVID-19 in China. *Kidney Int*. 2020;98:219–27.
116. Liu J, Li S, Liu J, Liang B, Wang X, Li W, et al. Longitudinal characteristics of lymphocyte responses and cytokine profiles in the peripheral blood of SARS-CoV-2 infected patients. *EBio-Medicine*. 2020;55:102763.
117. Maiese A, Manetti AC, La Russa R, Di Paolo M, Turillazzi E, Frati P, et al. Autopsy findings in COVID-19-related deaths: a literature review. *Forensic Sci Med Pathol*. 2021;17:279–96.

Publisher's Note Springer Nature remains neutral with regard to jurisdictional claims in published maps and institutional affiliations.

Authors and Affiliations

Paolo Frisoni¹ · Margherita Neri¹ · Stefano D'Errico² · Letizia Alfieri¹ · Diana Bonuccelli³ · Mariano Cingolani⁴ · Marco Di Paolo⁵ · Rosa Maria Gaudio⁶ · Maurizio Lestani⁷ · Matteo Marti⁶ · Massimo Martelloni³ · Carlo Moreschi⁸ · Alessandro Santurro⁹ · Matteo Scopetti⁹ · Ombretta Turriziani¹⁰ · Martina Zanon² · Roberto Scendoni⁴ · Paola Frati⁹ · Vittorio Fineschi⁹ 

Paolo Frisoni
paolo.frisoni@unife.it

Margherita Neri
margherita.neri@unife.it

Stefano D'Errico
sderrico@units.it

Letizia Alfieri
letizia.alfieri@unife.it

Diana Bonuccelli
diana.bonuccelli@uslnordovest.toscana.it

Mariano Cingolani
m.cingolani@unimc.it

Marco Di Paolo
marco.dipaolo@unipi.it

Rosa Maria Gaudio
rosamaria.gaudio@unife.it

Maurizio Lestani
maurizio.lestani@gmail.com

Matteo Marti
matteo.marti@unife.it

Massimo Martelloni
martellonimassimo.prof@gmail.com

Carlo Moreschi
carlo.moreschi@uniud.it

Alessandro Santurro
alessandro.santurro@uniroma1.it

Matteo Scopetti
matteo.scopetti@uniroma1.it

Ombretta Turriziani
ombretta.turriziani@uniroma1.it

Martina Zanon
martina.zanon@virgilio.it

Roberto Scendoni
r.scendoni@unimc.it

Paola Frati
paola.frati@uniroma1.it

¹ Department of Medical Sciences, University of Ferrara,
Ferrara, Italy

² Department of Surgical, Medical and Health Sciences,
University of Trieste, Trieste, Italy

³ Department of Legal Medicine, Territorial Unit USL Toscana
Nordovest Lucca, Pisa, Italy

⁴ Department of Law, Institute of Legal Medicine, University
of Macerata, Macerata, Italy

⁵ Department of Surgical Pathology, Medical, Molecular
and Critical Area, Institute of Legal Medicine, University
of Pisa, 56126 Pisa, PI, Italy

⁶ Department of Translational Medicine, University
of Ferrara, Ferrara, Italy

⁷ Pathology Unit, Territorial Unit ULSS 7 Pedemontana, Alto
Vicentino Hospital, Thiene, Italy

⁸ Department of Medical Area (DAME), University of Udine,
Udine, Italy

⁹ Department of Anatomical, Histological, Forensic
and Orthopaedic Sciences (SAIMLAL), Sapienza University
of Rome, Rome, Italy

¹⁰ Department of Molecular Medicine, Laboratory of Virology,
Sapienza University of Rome, Rome, Italy