



^{89}Zr -PET imaging in humans: a systematic review

Maria Silvia De Feo¹ · Mariano Pontico² · Viviana Frantellizzi¹ · Ferdinando Corica¹ · Flaminia De Cristofaro¹ · Giuseppe De Vincentis¹

Received: 22 June 2021 / Accepted: 18 August 2021
© The Author(s) 2021

Abstract

Purpose The remarkable amount of preclinical data achieved on ^{89}Zr -PET imaging led to a significant clinical translation, concerning mainly immuno-PET applications. The aim of this systematic review is to provide a complete overview on clinical applications of ^{89}Zr -PET imaging, using a systematic approach to identify and collect published studies performed in humans, sorted by field of application and specific disease subsections.

Methods A systematic literature search of articles suiting the inclusion criteria was conducted on Pubmed, Scopus, Central, and Web Of Science databases, including papers published from January 1967 to November 2020. Eligible studies had to be performed on humans through PET imaging with ^{89}Zr -labeled compounds. The methodological quality was assessed through the Quality Assessment of Diagnostic accuracy Studies-2 tool.

Results A total of 821 articles were screened. 74 studies performed on humans were assessed for eligibility with the exclusion of further 18, thus 56 articles were ultimately selected for the qualitative analysis.

Conclusions ^{89}Zr has shown to be a powerful PET-imaging tool, in particular for radiolabeling antibodies in order to study antigen expression, biodistribution, anticancer treatment planning and follow-up. Other than oncologic applications, ^{89}Zr -radiolabeled antibodies have been proposed for use in inflammatory and autoimmune disorders with interesting results. ^{89}Zr -labeled nanoparticles represent groundbreaking radiopharmaceuticals with potential huge fields of application. To evaluate the clinical usefulness of ^{89}Zr PET-imaging in different conditions and in real-world settings, and to widen its use in clinical practice, further translation of preclinical to clinical data is needed.

Keywords ^{89}Zr · Zirconium · PET imaging · Oncologic imaging · Immuno-PET · ^{89}Zr -labeled radiopharmaceuticals

Introduction

Among the large and still growing number of valuable radiotracers developed for positron emission tomography (PET) applications in precision medicine, the emerging radiometal Zirconium-89 (^{89}Zr) has recently shown great potential in various fields of application. Produced by a medical cyclotron at a low cost, in a reasonable time and without high impurity, ^{89}Zr decays via positron emission

(23%) and electron capture (77%) to a metastable level of Yttrium ($^{89\text{m}}\text{Y}$), which in turn decays via γ -ray emission to stable ^{89}Y [73]. The associated photons of 908.97 keV (99% abundance) emitted from the excited state can be separated by setting the energy windows and are not in coincidence with the PET signal, due to the half-life of the metastable level ($t_{1/2} = 15.8$ s) [11]. The relatively low-energy of ^{89}Zr -positrons ($E_{\beta+, \text{max}} = 897$ keV; $E_{\beta+, \text{ave}} = 396.9$ keV) leads to a maximum positron-range in water of 3.6 mm, thus providing high-resolution PET images [71]. With a long half-life of 3.3 days, ^{89}Zr as other long-lived radionuclides, such as ^{64}Cu ($t_{1/2} = 12.7$ h), ^{76}Br ($t_{1/2} = 16.2$ h), ^{86}Y ($t_{1/2} = 14.7$ h

in extremely high target to-background ratios [65], but as a metallo-radionuclide, it requires complexation to prevent non-specific binding to non-targeted tissues, particularly to the bone marrow [71]. Desferrioxamine B (DFO), an iron-sequestering natural bacterial siderophore, with hydroxamate groups as binding sites for ^{89}Zr , represents by far the most commonly used bifunctional chelator, particularly suitable for labeling monoclonal antibodies (mAbs) [72]. mAbs have been widely used for both diagnostic and therapeutic purposes for decades in a broad range of medical indications, particularly in oncology [42]. The specific imaging features paired with the favorable matching between the long half-life and the slower pharmacokinetics of mAbs, make ^{89}Zr an effective imaging tool for antibody or immune-based PET, referred to as “immuno-PET” [39]. Combining the sensitivity of PET with the specificity of mAbs, immuno-PET aims to provide a non-invasive and direct readout of antigen expression, along with a reliable characterization of both pharmacokinetic and dosimetric properties of mAbs [69]. The application of radiolabeled mAbs as imaging probes for both diagnosis and antibody-based treatment planning has always been a vibrant area in molecular imaging and has generated great interest in PET-labeling strategies [33, 50]. To date, immuno-PET represents by far the widest field of application of ^{89}Zr -PET imaging, but in recent years, a growing number of studies has focused on ^{89}Zr -labeled nanoparticles (NPs) with promising results in tumor detection, drug monitoring, inflammation imaging, as well as tumor-associated macrophage and sentinel lymph mapping [70]. The substantial preclinical data flourished on ^{89}Zr -PET imaging have led to a successful translation to clinical trials.

This systematic review aims to provide a complete overview of clinical applications of ^{89}Zr -PET imaging, using a systematic approach to identify and collect published studies performed in humans.

Materials and methods

Search strategy and study selection

This systematic review was drawn up according to PRISMA guidelines [31]. An online literature search of articles that suited the inclusion criteria was conducted on Pubmed, Scopus, Central (Cochrane Library), and Web Of Science databases and included papers published from January 1967 to November 2020. The following search keywords were applied for each database: “Positron Emission Tomography” OR “PET” AND “Zirconium-89” OR “ ^{89}Zr ”. Eligible studies had to be performed on humans through PET imaging with ^{89}Zr -labeled compounds. The references of the provided articles were also examined in order to find out any

additional relevant studies. For the inclusion in the qualitative analysis English language was mandatory.

Data extraction and methodological quality assessment

General data about the article, specifically authors, journal, year of publication, country, study design, and patient characteristics, were retrieved for all the included studies.

The methodological quality was assessed through the Quality Assessment of Diagnostic accuracy Studies-2 (QUADAS 2) tool, widely used and recommended for systematic reviews of diagnostic accuracy by the Agency for Healthcare Research and Quality, Cochrane Collaboration (Cochrane Handbook for Systematic Reviews of Diagnostic Test Accuracy), and the U.K. National Institute for Health and Clinical Excellence [53, 67, 68]. Both data extraction and quality assessment were independently performed by two reviewers and eventual disagreements were resolved by unanimous approval after discussion.

Results

Search results

A total of 821 articles were screened by examining each abstract to identify potentially suitable studies. From the overall group of 821, 437 articles concerning preclinical studies, four studies performed on phantoms, 79 studies focusing on ^{89}Zr production and/or radiolabeling chemistry, as well as 68 reviews, 141 articles not satisfying the inclusion criteria and 18 articles not in English language were excluded. The 74 remaining studies performed on humans, were assessed for eligibility with the exclusion of further 18 papers (four case reports, four dosimetric studies, three studies performed on healthy volunteers, five analyses of clinical data and two studies with no full text available). 56 articles were considered suitable and ultimately selected for the qualitative analysis of

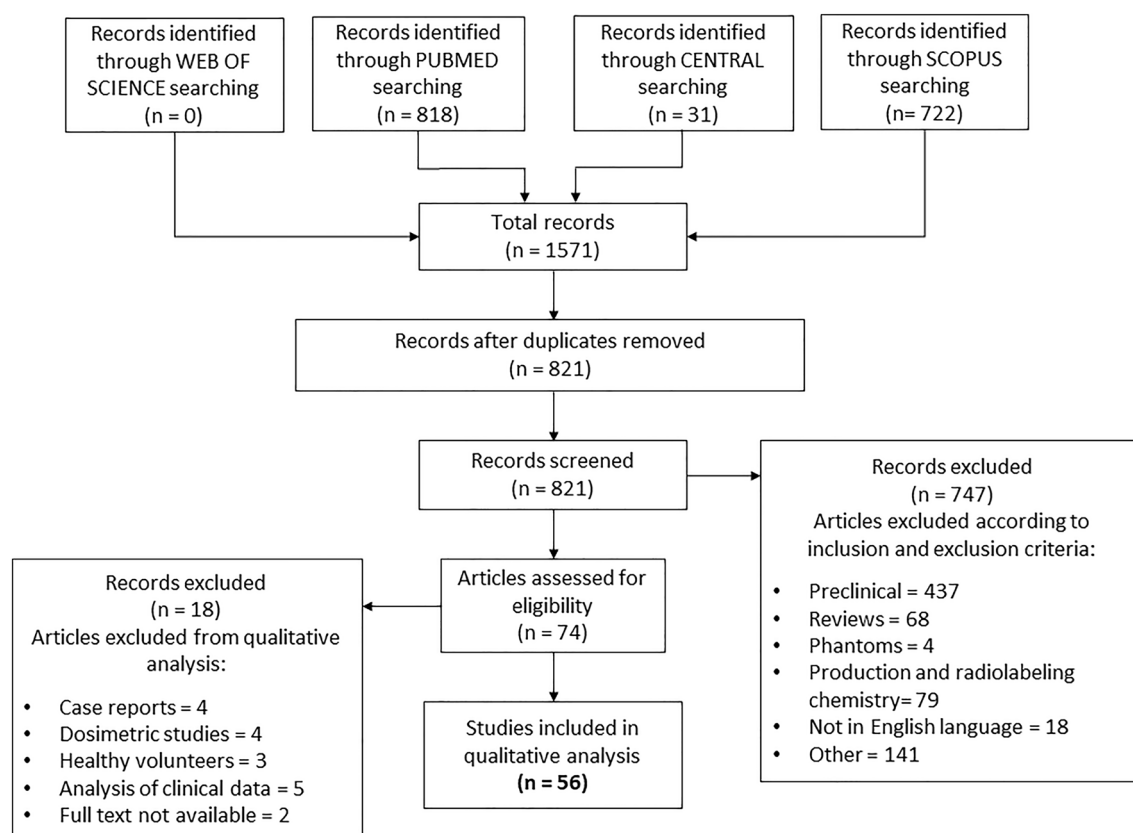

Fig. 1 Study selection flow chart

As subjects were primarily cancer patients, selected studies were mostly about immuno-PET imaging in the oncological field. A minority of studies focused on immuno-PET applications other than oncological ones ($n=6$), while only few studies ($n=4$) were performed with ^{89}Zr -labeled NPs.

Methodological quality assessment

Considering the methodological quality of the studies included as a whole, this was found to be quite good: 42 of 56 studies satisfied at least three and 22 of 56 all of the four QUADAS-2 domains for the bias risk assessment and 40 satisfied each of the three applicability assessment domains, with 49 satisfying at least two domains (Table 1). Pondering the results within each bias assessment domain in an independent way, at least 52 studies obtained a low concern of bias and no more than nine studies showed high risk in some of those (see Fig. 2 and Fig. 3). Taking into account all four bias assessment domains, only nine studies reported more than two unclear results, in relation to insufficient information given to achieve an optimal methodological protocol appraisal, and no one reported a high risk of bias more than one domain. Considering the patient selection domain, three studies had an unclear risk of bias because of

a lack of detailed information or it was not reported patients enrollment. Two studies reported high risk of bias because of the heterogeneity of the inclusion criteria. For index test domain, two studies reported high risk of bias as a consequence of different PET imaging acquisition and/or elaboration work out, leading to a certain grade of heterogeneity. A high concern of applicability was found, both in index test domains and patient selection, in three studies. Finally, the concern for global applicability was mainly low (see Figs. 4 and 5).

Discussion

^{89}Zr -immuno-PET

Oncological applications

Breast cancer As treatment options with targeting agents such as trastuzumab, pertuzumab and trastuzumab-emtansine for patients with metastatic breast cancer are largely dependent upon the presence of human epidermal growth factor receptor 2 (HER2), the development of non-invasive imaging techniques for the assessment of HER2 status has

Table. 1 Tabular visual of quality assessment results

Study	RISK OF BIAS				APPLICABILITY CONCERNS		
	PATIENT SELECTION	INDEX TEST	REFERENCE STANDARD	FLOW AND TIMING	PATIENT SELECTION	INDEX TEST	REFERENCE STANDARD
He Zheng et al. 2016							
Adams et al. 2019							
Ankersmit et al. 2019							
Heuveling et al. 2013							
Heuveling et al. 2018							
Bensch et al.2018							
Bensch et al. 2017							
Bensch* et al. 2018							
Borjesson et al. 2006							
Borjesson et al. 2009							
Bruijnen et al. 2016							
Carrasquillo et al. 2019							
Cornelis et al. 2017							
Den Hollander et al. 2015							
Dehdashti et al. 2018							
Dijkers							

Table. 1 (continued)

Lambert et al. 2015	😊	😊	😊	?	😊	😊	😊
Laforest et al. 2016	😊	😊	?	😊	😊	😊	😊
Linderberg et al. 2017	😊	?	?	😊	😊	?	😊
Matsuda et al. 2018	😊	😊	😊	😊	😊	😊	😊
Moek et al. 2019	😊	😊	😞	?	😊	?	😊
Muylle et al. 2015	😊	😊	😊	😊	😊	😊	😊
O'Donoghue et al. 2017	😊	😊	?	😊	😊	😊	😊
O'Donoghue et al. 2019	😊	😊	😊	😊	😊	😊	😊
Oosting et al. 2015	?	😊	?	😊	😊	😊	?
Oosting et al. 2016	😊	😊	😊	😊	😊	😊	😊
Osborne et al. 2014	😊	😊	?	😊	😊	😊	😊
Pandit- Taskar et al. 2014	😊	😊	?	😊	😊	😊	?
Pandit- Taskar et al. 2015	😊	😊	😊	😊	😊	😊	😊
Pandit- Taskar et al. 2016	😊	😊	😊	😊	😊	😊	😊
Pandit- Taskar et al. 2019	😊	😊	?	😊	😊	😊	😊
Rizvi et al. 2012	😊	😊	😊	😊	😊	😊	?
Ulaner et al. 2016	😊	😊	?	😊	😊	😊	?
Ulaner et al. 2017	😊	😊	?	😞	😊	😊	?
Ulaner* et al. 2017	😊	😊	?	😊	😊	😊	😊
Ulaner et al. 2020	😊	😊	?	😊	😊	😊	😊
Ulaner* et al. 2020	😊	😊	😊	😊	😊	😊	😊
Van Asselt et al. 2020	😊	😊	😞	?	😊	😞	😊
Van Brummelen et al. 2018	😊	😊	?	😊	😊	😊	😊
Van der Houven et al. 2015	😊	?	?	😞	😊	?	?
Van der Houven et al. 2019	😊	😊	😊	😊	😊	😊	😊
Van Es et al. 2017	😊	😊	😊	?	😊	😊	😊
Van Helden et al. 2019	😊						

RISK OF BIAS ASSESSMENT				
	Patient Selection	Index Test	Reference Standard	Flow and Timing
He Zheng et al. 2016	Low	High	Unclear	Low
Adams et al. 2019	Low	Low	Unclear	Unclear
Ankersmit et al. 2019	Low	Unclear	Unclear	Low
Heuveling et al. 2013	Low	Low	Low	Low
Heuveling et al. 2018	Low	Low	Unclear	Low
Bensch et al. 2018	Low	Low	Low	Low
Bensch et al. 2017	Low	Low	Unclear	Low
Bensch* et al. 2018	High	Low	Unclear	Low
Borjesson et al. 2009	Low	Low	Low	Low
Borjesson et al. 2006	Low	Low	Low	Low
Bruijnen et al. 2016	Low	Low	Low	Low
Carrasquillo et al. 2019	Low	Low	Low	Low
Corneliset al. 2017	Low	Low	Unclear	Low
Den Hollander et al. 2015	Low	Unclear	Unclear	Low
Dehdashti et al. 2018	Low	Low	Low	Unclear
Dijkers et al. 2010	Low	Low	Low	Unclear
Gaykema et al. 2013	Low	Low	Low	Low
Gaykema et al. 2014	Low	Low	Unclear	Low
Gebhart et al. 2015	Low	Low	Low	Low
Hagens et al. 2016	Low	Unclear	Unclear	Low
Hekman et al. 2018	High	Low	Unclear	Unclear
Heukelom et al. 2013	Low	Low	Low	Low
Bahce et al. 2014	Low	Low	Low	Unclear
Joraku et al. 2019	Low	Low	Low	Low
Jansen et al. 2016	Low	Low	Low	Low
Laban et al. 2019	High	Low	Unclear	Unclear
Lambert et al. 2015	Low	Low	Low	Unclear
Laforest et al. 2016	Low	Low	Unclear	Low
Linderberg et al. 2017	Low	Unclear	Unclear	Low
M				

Fig. 3 Results of risk of bias assessment through Quadas2 along with its graphic representation



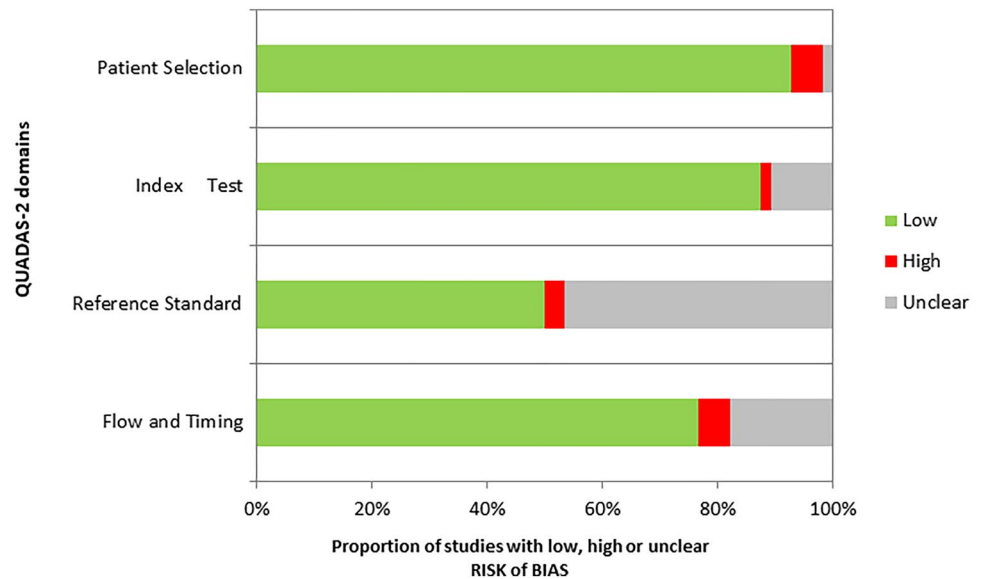

with HER2-positive lesions, with Ulaner et al. focusing on patients with HER2-negative primary breast cancer [16, 55, 56]. In 2018 Dehdashti et al. showed the potential of ^{89}Zr -trastuzumab PET in characterizing HER2 status of patients with breast cancer, in order to avoid repeat or multiple tissue sampling [13], while Bensch et al. reported its value in supporting diagnostic understanding and clinical decision making in twenty patients with unclear HER2 status after standard workup, specifically bone scan, ^{18}F -FDG PET, CT and, if feasible, biopsy [4]. The ZEPHIR trial performed by Gebhart et al. investigated the heterogeneity of advanced HER2-positive breast cancer and demonstrated the prognostic value of combining ^{18}F -FDG PET and ^{89}Zr -trastuzumab PET in predicting patient outcome under Trastuzumab-emtansine treatment [19]. In a recent work published in 2020, Ulaner et al. successfully identified HER2-positive metastases in six patients with HER2-negative primary breast cancer through ^{89}Zr -pertuzumab PET [54], after a preliminary first-in-human dosimetric study [57]. As concerning tumor angiogenesis, in 2013 Gaykema et al. performed a feasibility study with ^{89}Zr -bevacizumab PET investigating whether vascular endothelial growth factor (VEGF)-A imaging can be used for detection of primary breast tumors [17]. In a following paper, the same authors used both ^{89}Zr -trastuzumab and ^{89}Zr -bevacizumab PET to evaluate the effect of the HSP90 inhibitor NVP-AUY922 in sixteen patients with advanced HER2 or estrogen receptor-positive metastatic breast cancer [18].

Head and neck cancer (HNC) In the first in humans ^{89}Zr immuno-PET study published in 2006 by Börjesson et al., the ^{89}Zr -labeled chimeric mAb U36 showed high accuracy in the detection of both primary tumor and lymph node metastases in twenty patients head and neck squamous

cell carcinoma (HNSCC) [7]. In a later study ^{89}Zr -labeled mAb U36 was used to quantitatively assess biodistribution, uptake, organ residence times, and radiation dose in HNSCC patients planned to undergo neck dissection [8]. In a randomized controlled phase II trial, Heukelom et al. analyzed the predictive value of ^{89}Zr -cetuximab uptake to improve patient selection for chemoradiotherapy with either the anti-epidermal growth factor receptor (EGFR) mAb cetuximab, or cisplatin [22].

Prostate cancer In 2014 Osborne et al. published the results of a pilot study exploring the feasibility of ^{89}Zr -PET imaging with radiolabeled J591, a humanized mAb that specifically binds to the prostate-specific membrane antigen (PSMA) extracellular domain, in eleven patients with localized prostate cancer undergoing radical prostatectomy and demonstrated the usefulness of ^{89}Zr -J591 PET in identifying tumor foci, as well as a relationship between tumor uptake and aggressiveness, as defined by Gleason score [45]. Similar data on ^{89}Zr -J591 PET have been reported in patients with metastatic prostate cancer (mPC) by Pandit-Taskar et al., who performed a first-in-human phase I/II study comparing the detection ability of ^{89}Zr -J591 PET with conventional imaging modalities and pathology [47], following a preliminary work on safety, biodistribution and dosimetry [46]. Exploiting the relatively new identification of the six-transmembrane epithelial antigen of prostate-1 (STEAP1), O'Donoghue et al. assessed pharmacokinetics and biodistribution of ^{89}Zr

APPLICABILITY CONCERNS ASSESSMENT			
	Patient Selection	Index Test	Reference Standard
He Zheng et al. 2016	Low	Unclear	Unclear
Adams et al. 2019	Low	Low	Unclear
Ankersmit et al. 2019	Low	Low	Low
Heuveling et al. 2013	Low	Low	Low
Heuveling et al. 2018	Low	Low	Low
Bensch et al. 2018	Low	Low	Low
Bensch et al. 2017	Low	Low	Low
Bensch* et al. 2018	High	Low	Low
Borjesson et al. 2006	Low	Low	Low
Borjesson et al. 2009	Low	Low	Low
Bruijnen et al. 2016	Low	Low	Low
Carrasquillo et al. 2019	Low	Low	Low
Corneliset al. 2017	Low	Low	Low
Den Hollander et al. 2015	Low	Low	Low
Dehdashti et al. 2018	Low	Low	Low
Dijkers et al. 2010	Low	Low	Unclear
Gaykema et al. 2013	Low	Low	Low
Gaykema et al. 2014	Low	Low	Low
Gebhart et al. 2015	Low	Low	Low
Hagens et al. 2016	Low	Unclear	Low
Hekman et al. 2018	Low	Low	Unclear
Heukelom et al. 2013	Low	Low	Low
Bahce et al. 2014	Low	Low	Low
Joraku et al. 2019	Low	Low	Low
Jansen et al. 2016	Low	Low	Low
Laban et al. 2019	Unclear	Low	Low
Lambert et al. 2015	Low	Low	Low
Laforest et al. 2016	Low	Low	Low
Linderberg et al. 2017	Low	Unclear	Low
Matsuda et al. 2018	Low	Low	Low
Moek et al. 2019	Low	Unclear	Low
Muyll et al. 2015	Low	Low	Low
O'Donoghue et al. 2017	Low		

Fig. 5 Results of applicability concerns assessment through Quadas2 along with its graphic representation



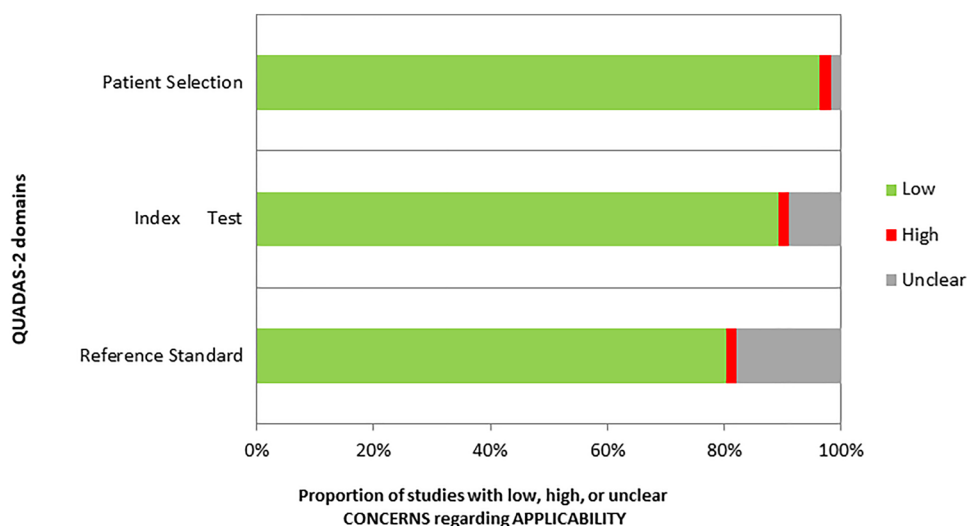

Urological malignancies The above-mentioned radiopharmaceutical has been subsequently used in a phase I/IIa PET imaging study among patients with urological malignancies (thirteen patients with prostate cancer and four patients with other urological cancer) by Joraku et al. who confirmed the safety and tolerability of ^{89}Zr -IAB2M in terms of adverse events and radiation exposure and protection [26].

Gastrointestinal tumors The mAb Trastuzumab is the first Food and Drug Administration–approved targeted agent for treatment of patients with esophagogastric adenocarcinoma (EGA) overexpressing the anti-human epidermal growth factor receptor 2 (HER2). In 2018, O'Donoghue et al. published a first report evaluating safety, pharmacokinetics, biodistribution, and dosimetry of ^{89}Zr -trastuzumab PET as a non-invasive imaging tool for assessing HER2 expression in patients with EGA [41]. Based on these data, Sanchez-Vega et al. conducted a phase II trial of afatinib, an irreversible pan-HER kinase inhibitor, in patients with trastuzumab-refractory HER2-amplified EGA, after performing functional imaging with ^{89}Zr -trastuzumab PET to determine sensitivity and resistance to therapy [52]. In a feasibility study, Moek et al. assessed the biodistribution of AMG 211, a bispecific T-cell engager against carcinoembryonic antigen on tumor cells and cluster of differentiation 3 (CD3) on T-cells, by radiolabeling AMG 211 with ^{89}Zr in patients with advanced gastrointestinal adenocarcinomas [37]. The anti-epidermal growth factor receptor (EGFR) mAbs cetuximab and panitumumab have been radiolabeled with ^{89}Zr for PET imaging in order to investigate biodistribution, tumor uptake and response to treatment in patients with advanced colorectal cancer. Van der Houven van Oordt et al. proposed ^{89}Zr -cetuximab PET/CT as a potential selection method for cetuximab treatment needing further clinical validation [35], while van Helden et al. failed to predict treatment ben-

efit and progression free survival (PFS) through ^{89}Zr -PET imaging, underlining the different factors which may correlate with intrinsic resistance to therapy [63]. In 2017, Lindenberg et al. reported the first in human experience and study of dosimetry with ^{89}Zr -panitumumab [32].

Renal cell carcinoma (RCC) To find predictive biomarkers for antiangiogenic treatment, ^{89}Zr -bevacizumab has been investigated as vascular endothelial growth factor A (VEGF-A)-binding PET-tracer in metastatic RCC (mRCC) patients. Following a pilot study revealing a significant decrease of ^{89}Zr -bevacizumab uptake during treatment with bevacizumab/interferon- α and sunitinib [43], van Es et al. reported similar findings with everolimus in thirteen patients with mRCC and prospected a potential role of ^{89}Zr -bevacizumab PET in selecting patients for everolimus treatment [62].

the selection of patients with the greatest chance of benefit from bevacizumab treatment by measuring the tumor uptake of ^{89}Zr -labeled bevacizumab in seven children with diffuse intrinsic pontine glioma (DIPG) [25]. In a recent publication den Hollander et al. imaged transforming growth factor- β (TGF- β) expression in twelve patients with recurrent high-grade glioma using ^{89}Zr -fresolimumab PET, but revealed no treatment benefit after fresolimumab [14].

Haematological malignancies ^{89}Zr has been recently used for biodistribution and radiation dosimetry studies in patients with relapsed and refractory non-Hodgkin's lymphoma (NHL) eligible for radioimmunotherapy (RIT) with ^{90}Y -labeled anti-CD20 mAbs. Rizvi et al. demonstrated that the biodistribution of ^{89}Zr -ibritumomab tiuxetan is not influenced by the simultaneous therapy with ^{90}Y -ibritumomab tiuxetan in seven patients with relapsed or refractory aggressive CD20-positive B-cell NHL [51]. In 2015, Muylle et al. showed that the administration of a standard preload of unlabeled rituximab impairs tumor targeting of the radio-conjugate in the majority of patients eligible for RIT, using ^{89}Zr -rituximab PET/CT imaging in five patients with CD20-positive B-cell lymphoma and progressive disease [38]. Following successful preclinical data, Ulaner et al. managed to measure osseous disease burden in ten patients with multiple myeloma using CD38-targeted immunologic PET imaging with ^{89}Zr -DFO-daratumumab [58].

Neuroendocrine tumors (NETs) In a recent study van Asselt et al. investigated the effect of everolimus on tumor uptake of ^{89}Zr -labeled bevacizumab in fourteen patients with advanced progressive well-differentiated NETs. The Authors revealed a reduction of ^{89}Zr -bevacizumab tumor uptake during everolimus treatment and proposed serial ^{89}Zr -bevacizumab PET as early predictive biomarker of anti-VEGF-directed treatment [60].

Lung cancer In a pilot study, Bahce et al. visualized and quantified the uptake of bevacizumab, a monoclonal antibody against vascular endothelial growth factor-A (VEGF-A), through ^{89}Zr -PET imaging in patients with advanced non-small cell lung cancer (NSCLC) and underlined the need for further investigation to validate this technique as a predictive biomarker for selecting patients for bevacizumab treatment [3].

Head and neck (HNC) and lung cancer A phase I trial with ^{89}Zr -cetuximab, a mAb specifically blocking the EGFR, was performed by van Loon et al. to determine safety and tumor uptake in three HNC patients and six NSCLC patients [64].

Pancreatic and ovarian cancer In 2016, Lamberts et al. performed an ^{89}Zr -PET imaging study with the Meso-

thelin (MSLN) antibody “MMOT0530A” in conjunction with a phase I study with the antibody–drug conjugate “DMOT4039A”, containing MMOT0530A bound to the potent mitotic agent monomethyl auristatin “MMAE” in eleven patients, seven with pancreatic and four with ovarian cancer. The authors concluded that the use of ^{89}Zr -MMOT0530A in future trials with DMOT4039A may be used to guide individualized antibody-based treatment [30].

Solid malignancies In 2017, Bensch et al. evaluated ^{89}Zr -lumretuzumab uptake before and during treatment with lumretuzumab, a human epidermal growth factor receptor 3 (HER3)-targeting mAb in twenty patients with histologically

ing the entire study protocol, no evidence for cerebral penetration of ^{89}Zr -rituximab was found [20].

Interstitial pneumonitis In 2019, Adams et al. investigated the possibility of imaging ^{89}Zr -rituximab uptake as future early predictor of treatment response in a pilot study performed in ten patients with therapy refractory interstitial pneumonitis [1].

Orbital inflammatory disease Twelve patients with thyroid eye disease and suspected idiopathic orbital inflammation were scanned by Laban et al. to assess the potential value of ^{89}Zr -rituximab PET/CT for diagnostic and therapeutic management of refractory inflammation [28].

Von Hippel-Lindau disease (VHL) Twenty-two VHL patients with at least one measurable hemangioblastoma were enrolled by Oosting et al. to assess vascular endothelial growth factor A (VEGF-A) expression through ^{89}Zr -bevacizumab PET. The Authors explored the possibility of differentiating progressive from non-progressive lesions and proposed ^{89}Zr -bevacizumab PET as a possible tool for selecting VHL patients for anti-VEGF therapy [44].

Percutaneous biopsy Cornelis et al. demonstrated the feasibility of using ^{89}Zr -labeled radiotracers for PET/CT-guided biopsy in patients with metastatic prostate or breast carcinoma. Within-suite PET/CT biopsy has successfully performed a mean of 6.2 days after diagnostic imaging with ^{89}Zr -labeled anti-PSMA (J591 antibody or minibody) or trastuzumab in seven men and five women, respectively, without the need for reinjection [12].

^{89}Zr -labeled nanoparticles

Lymphoscintigraphy

A pilot study on the clinical feasibility of PET/CT lymphoscintigraphy with ^{89}Zr -nanocolloidal albumin for sentinel nodes (SNs) identification was performed by Heuveling et al. in five patients with oral cavity cancer, in 2012. A head-to-head comparison with γ -camera-based imaging using $^{99\text{m}}\text{Tc}$ -nanocolloidal albumin showed identical drainage patterns but PET/CT lymphoscintigraphy with ^{89}Zr -nanocolloidal albumin detected additional foci near the primary tumor site and improved the visualization of lymphatic vessels, thus resulting in more detailed anatomic localization [24]. A subsequent study performed in 2018, proved the feasibility of intraoperative detection of SNs containing ^{89}Zr -nanocolloidal albumin using a handheld high-energy gamma probe in five patients with oral cavity cancer planned for surgical resection [23]. Similar results were reported by Ankersmit et al. using preoperative endoscopic injection

of ^{89}Zr -nanocolloidal albumin and intraoperative injection of the near-infrared (NIR) tracer Indocyanine Green (ICG) in ten patients with early colon cancer eligible for laparoscopic resection [2].

Atherosclerosis

In 2016, Zheng et al. used ^{89}Zr for radiolabeling CER-001, an engineered lipoprotein complex mimicking pre-beta High Density Lipoproteins (HDL), and evaluated the targeted delivery of the radiopharmaceutical in atherosclerotic carotid artery plaques of eight patients. Using serial PET/CT imaging, the authors provided evidence of targeted accumulation of ^{89}Zr -labeled CER-001 in advanced atherosclerotic plaques after infusion, thus prospecting a potential role as nano-carrier for both imaging and therapeutic purposes in future plaque-targeted delivery strategies [74].

The prevailing opinion is that the advantage of ^{89}Zr -labeled radiopharmaceuticals to provide reliable biodistribution studies, particularly in the case of slow pharmacokinetics, is worth the above mentioned limitations.

Conclusions

Following the promising preclinical data, ^{89}Zr has been successfully used in several clinical studies. The favorable imaging properties combined with the long half-life, make ^{89}Zr a versatile PET-imaging tool, particularly for radiolabeling mAbs to assess antigen expression, analyze biodistribution, plan treatment and evaluate response to anticancer therapies. Despite oncology represents by far the largest field of application, ^{89}Zr -radiolabeled mAbs have been proposed for possible use in inflammatory and autoimmune disorders with interesting results. As concerning applications other than immuno-PET, ^{89}Zr -labeled nanoparticles represent promising radiopharmaceuticals with potential huge fields of application, ranging from lymphoscintigraphy with nanocolloidal albumin to engineered nanoparticles. Further translation of preclinical data in clinical studies is needed to assess the utility of ^{89}Zr as PET-imaging agent in different settings and widen its use in clinical practice.

Authors contribution MSDF: Literature search, literature review, data extraction and manuscript writing. MP: Literature search, literature review, quality assessment and manuscript writing. VF: Manuscript writing, editing and content planning. FC: Literature search, data extraction and quality assessment. FDC: Editing and content planning. GDV: Editing and content planning.

Funding Open access funding provided by Università degli Studi di Roma La Sapienza within the CRUI-CARE Agreement. No funding has been received for this paper.

Declarations

Conflict of interest Maria Silvia De Feo, Mariano Pontico, Viviana Frantellizzi, Ferdinando Corica, Flaminia De Cristofaro and Giuseppe De Vincentis declare that they have no conflict of interest.

Ethical standards This article does not contain any studies with human participants or animal subjects performed by any of the authors.

Open Access This article is licensed under a Creative Commons Attribution 4.0 International License, which permits use, sharing, adaptation, distribution and reproduction in any medium or format, as long as you give appropriate credit to the original author(s) and the source, provide a link to the Creative Commons licence, and indicate if changes were made. The images or other third party material in this article are included in the article's Creative Commons licence, unless indicated otherwise in a credit line to the material. If material is not included in the article's Creative Commons licence and your intended use is not permitted by statutory regulation or exceeds the permitted use, you will

need to obtain permission directly from the copyright holder. To view a copy of this licence, visit <http://creativecommons.org/licenses/by/4.0/>.

References

- Adams H, Van De Garde EM, Van Moorsel CH et al (2019) [(89)Zr]Zr-rituximab PET/CT activity in patients with therapy refractory interstitial pneumonitis: a feasibility study. *Am J Nucl Med Mol Imaging* 9:296–308
- Ankersmit M, Hoekstra OS, Van Lingen A et al (2019) Perioperative PET/CT lymphoscintigraphy and fluorescent real-time imaging for sentinel lymph node mapping in early staged colon cancer. *Eur J Nucl Med Mol Imaging* 46:1495–1505
- Bahce I, Huisman MC, Verwer EE et al (2014) Pilot study of (89)Zr-bevacizumab positron emission tomography in patients with advanced non-small cell lung cancer.

16. Dijkers EC, Oude Munnink TH, Kosterink JG et al (2010) Biodistribution of ⁸⁹Zr-trastuzumab and PET imaging of HER2-positive lesions in patients with metastatic breast cancer. *Clin Pharmacol Ther* 87:586–592
17. Gaykema SB, Brouwers AH, Lub-De Hooge MN et al (2013) ⁸⁹Zr-bevacizumab PET imaging in primary breast cancer. *J Nucl Med* 54:1014–1018
18. Gaykema SB, Schröder CP, Vitfell-Rasmussen J et al (2014) ⁸⁹Zr-trastuzumab and ⁸⁹Zr-bevacizumab PET to evaluate the effect of the HSP90 inhibitor NVP-AUY922 in metastatic breast cancer patients. *Clin Cancer Res: Off J Am Assoc Cancer Res* 20:3945–3954
19. Gebhart G, Lamberts LE, Wimana Z et al (2016) Molecular imaging as a tool to investigate heterogeneity of advanced HER2-positive breast cancer and to predict patient outcome under trastuzumab emtansine (T-DM1): the ZEPHIR trial. *Ann Oncol: Off J Eur Soc Med Oncol* 27:619–624
20. Hagens MH, Killestein J, Yaqub MM et al (2018) Cerebral rituximab uptake in multiple sclerosis: A (⁸⁹Zr)-immunoPET pilot study. *Mult Scler* 24:543–545
21. Hekman MCH, Rijpkema M, Aarntzen EH et al (2018) Positron emission tomography/computed tomography with (⁸⁹Zr)-girentuximab can aid in diagnostic dilemmas of clear cell renal cell carcinoma suspicion. *Eur Urol* 74:257–260
22. Heukelom J, Hamming O, Bartelink H et al (2013) Adaptive and innovative Radiation Treatment FOR improving Cancer treatment outcome (ARTFORCE); a randomized controlled phase II trial for individualized treatment of head and neck cancer. *BMC Cancer* 13:84
23. Heuveling DA, Karagozoglu KH, Van Lingen A et al (2018) Feasibility of intraoperative detection of sentinel lymph nodes with ⁸⁹-zirconium-labelled nanocolloidal albumin PET-CT and a handheld high-energy gamma probe. *EJNMMI Res* 8:15
24. Heuveling DA, Van Schie A, Vugts DJ et al (2013) Pilot study on the feasibility of PET/CT lymphoscintigraphy with ⁸⁹Zr-nanocolloidal albumin for sentinel node identification in oral cancer patients. *J Nucl Med* 54:585–589
25. Jansen MH, Veldhuijzen Van Zanten SEM, Van Vuurden DG et al (2017) Molecular drug imaging: (⁸⁹Zr)-bevacizumab PET in children with diffuse intrinsic pontine glioma. *J Nucl Med* 58:711–716
26. Joraku A, Hatano K, Kawai K et al (2019) Phase I/IIa PET imaging study with (⁸⁹)zirconium labeled anti-PSMA minibody for urological malignancies. *Ann Nucl Med* 33:119–127
27. La MT, Tran VH, Kim HK (2019) Progress of coordination and utilization of zirconium-89 for positron emission tomography (PET) studies. *Nucl Med Mol Imaging* 53:115–124
28. Laban KG, Kalmann R, Leguit RJ et al (2019) Zirconium-89-labelled rituximab PET-CT in orbital inflammatory disease. *EJNMMI Res* 9:69
29. Laforest R, Lapi SE, Oyama R et al (2016) [(⁸⁹Zr)]

51. Rizvi SN, Visser OJ, Vosjan MJ et al (2012) Biodistribution, radiation dosimetry and scouting of 90Y-ibritumomab tiuxetan therapy in patients with relapsed B-cell non-Hodgkin's lymphoma using 89Zr-ibritumomab tiuxetan and PET. *Eur J Nucl Med Mol Imaging* 39:512–520
52. Sanchez-Vega F, Hechtman JF, Castel P et al (2019) EGFR and MET amplifications determine response to HER2 inhibition in ERBB2-amplified esophagogastric cancer. *Cancer Discov* 9:199–209
53. Schueler S, Schuetz GM, Dewey M (2012) The revised QUADAS-2 tool. *Ann Intern Med* 156:323
54. Ulaner GA, Carrasquillo JA, Riedl CC et al (2020) Identification of HER2-positive metastases in patients with HER2-negative primary breast cancer by using HER2-targeted (89)Zr-pertuzumab PET/CT. *Radiology* 296:370–378
55. Ulaner GA, Hyman DM, Lyashchenko SK et al (2017) 89Zr-trastuzumab PET/CT for detection of human epidermal growth factor receptor 2-positive metastases in patients with human epidermal growth factor receptor 2-negative primary breast cancer. *Clin Nucl Med* 42:912–917
56. Ulaner GA, Hyman DM, Ross DS et al (2016) Detection of HER2-positive metastases in patients with HER2-negative primary breast cancer Using 89Zr-trastuzumab PET/CT. *J Nucl Med* 57:1523–1528
57. Ulaner GA, Lyashchenko SK, Riedl C et al (2018) First-in-human human epidermal growth factor receptor 2-targeted imaging using (89)Zr-pertuzumab PET/CT: dosimetry and clinical application in patients with breast cancer. *J Nucl Med* 59:900–906
58. Ulaner GA, Sobol NB, O'donoghue JA et al (2020) CD38-targeted immuno-PET of multiple myeloma: from xenograft models to first-in-human imaging. *Radiology* 295:606–615
59. Vallabhajosula S, Solnes L, Vallabhajosula B (2011) A broad overview of positron emission tomography radiopharmaceuticals and clinical applications: what is new? *Semin Nucl Med* 41:246–264
60. Van Asselt SJ, Oosting SF, Brouwers AH et al (2014) Everolimus reduces (89)Zr-bevacizumab tumor uptake in patients with neuroendocrine tumors. *J Nucl Med* 55:1087–1092
61. Van Brummelen EMJ, Huisman MC, Veen D-V, LJ, et al (2018) (89)Zr-labeled CEA-targeted IL-2 variant immunocytokine in patients with solid tumors: CEA-mediated tumor accumulation and role of IL-2 receptor-binding. *Oncotarget* 9:24737–24749
62. Van Es SC, Brouwers AH, Mahesh SVK et al (2017) (89)Zr-Bevacizumab PET: potential early indicator of everolimus efficacy in patients with metastatic renal cell carcinoma. *J Nucl Med* 58:905–910
63. Van Helden EJ, Elias SG, Gerritse SL et al (2020) Correction to: [89Zr]Zr-cetuximab PET/CT as biomarker for cetuximab monotherapy in patients with RAS wild-type advanced colorectal cancer. *Eur J Nucl Med Mol Imaging* 47:2481
64. Van Loon J, Even AJG, Aerts H et al (2017) PET imaging of zirconium-89 labelled cetuximab: a phase I trial in patients with head and neck and lung cancer. *Radiother Oncol* 122:267–273
65. Verel I, Visser GW, Boerman OC et al (2003) Long-lived positron emitters zirconium-89 and iodine-124 for scouting of therapeutic radioimmunoconjugates with PET. *Cancer Biother Radiopharm* 18:655–661
66. Verhoeff SR, Van Es SC, Boon E et al (2019) Lesion detection by [(89)Zr]Zr-DFO-girentuximab and [(18)F]FDG-PET/CT in patients with newly diagnosed metastatic renal cell carcinoma. *Eur J Nucl Med Mol Imaging* 46:1931–1939
67. Whiting P, Rutjes AW, Reitsma JB et al (2003) The development of QUADAS: a tool for the quality assessment of studies of diagnostic accuracy included