

CASE REPORT

Open Access



Improving basic skills in celiac-like disease diagnosis: a case report

Vito Domenico Corleto^{1,4*}, Vincenza Patrizia Di Marino², Gloria Galli¹, Giulio Antonelli¹, Chiara Coluccio¹, Arcangelo Di Cerbo³, Stefania Uccini³ and Bruno Annibale¹

Abstract

Background: The diagnosis of Coeliac disease (CD) requires a combination of sign/symptoms, positivity of specific antibodies and duodenal histological evidence of villous atrophy. Duodenal villous atrophy, despite representing the CD landmark, is not specific since it is found in many gastrointestinal disorders. Giardiasis is one of the most common human intestinal protozoan infestations in industrialized countries whose histological duodenal mucosa damage could mimic that of CD. The present report shows how a wise clinical and laboratory assessment led us shortly to a correct diagnosis.

Case presentation: A 42-year-old outpatient woman without previous significant gastrointestinal diseases, was referred with dyspeptic symptoms, fatigue and mild diarrhea from 4 months. Her first investigations including immunoglobulin A (IgA) anti-tissue transglutaminase antibodies (anti-tTG) and stool parasitological and cultural analysis were negative. An esophagogastroduodenoscopy (EGDS) showed no mucosal alteration. But histology demonstrated a *Helicobacter Pylori* (HP) pan-gastritis while duodenal mucosa showed villous atrophy consistent with a diagnosis of CD Marsh type 3b. While on gluten-free diet (GFD) the patient didn't experience any improvement of symptoms. Duodenal biopsies were then reviewed showing the presence of trophozoites of *Giardia* on the luminal surface of the duodenal wall and at the same time, a second stool examination revealed the presence of trophozoites and cysts of *Giardia*. Treated with metronidazole, 500 mg twice daily for 6 days the patient reduced diarrhea after few days. After about 2 months of GFD she was invited to discontinue it. At the same time stool examination was repeated with negative results. She subsequently performed eradication for Hp with triple therapy (Pylera®). Around 6 months later, the patient did not complain any gastrointestinal symptoms. Serological tests were normal and at a follow-up EGDS, duodenal mucosa had normal histology with normal finger-like villi and absence of *Giardia* trophozoites.

Conclusion: This case report shows how CD diagnosis can sometimes be manifold. Intestinal villous atrophy alone may not automatically establish a diagnosis of CD. In the present case the clinical scenario could be fully explained by giardiasis. Indeed, different diagnostic tools and a multi-step approaches have been used to determine the final correct diagnosis.

Keywords: Celiac disease; *Giardia*; Differential diagnosis; Villous atrophy

* Correspondence: vito.corleto@gmail.com

¹Gastroenterology and Gastrointestinal Endoscopy Unit, Sant'Andrea University Hospital, "Sapienza" University of Rome, Rome, Italy

⁴Digestive Endoscopy Unit, Sant'Andrea University Hospital, "Sapienza" University of Rome, Via di Grottarossa 1035-1039, 00189 Rome, Italy

Full list of author information is available at the end of the article



© The Author(s). 2018 **Open Access** This article is distributed under the terms of the Creative Commons Attribution 4.0 International License (<http://creativecommons.org/licenses/by/4.0/>), which permits unrestricted use, distribution, and reproduction in any medium, provided you give appropriate credit to the original author(s) and the source, provide a link to the Creative Commons license, and indicate if changes were made. The Creative Commons Public Domain Dedication waiver (<http://creativecommons.org/publicdomain/zero/1.0/>) applies to the data made available in this article, unless otherwise stated.

Background

Coeliac disease (CD) is an immune-mediated enteropathy caused by an immune response to dietary gluten in genetically predisposed individuals. In Europe the estimated median prevalence in the general population is about 1% [1].

The definite diagnosis of CD requires a combination of sign/symptoms, positivity of specific antibodies (anti-transglutaminase and anti-endomysium) and duodenal histological evidence of villous atrophy associated to crypt hyperplasia and intraepithelial lymphocytosis [2].

Due to its heterogeneous manifestations, the relatively high percentage of false negative results of specific antibodies [3] and histological evaluation, CD diagnosis is sometimes challenging. In addition, the presence of duodenal villous atrophy, despite representing the CD landmark, is not specific since it could be a sign of other gastrointestinal disorders [4].

For these reasons, further investigations such as genetic evaluation (HLA) and/or gluten challenge with subsequent follow-up esophagogastroduodenoscopy with duodenal biopsies including the research of parasitic infections can be useful in selected cases.

Concerning our case, it is known that giardiasis is one of the most common human protozoan infestations in industrialized countries [5] with selective intestinal tropism, particularly for the duodenum, where the histological damage could mimic that of CD.

We aim to illustrate how a strict clinical observation led us to clarify in a short time a misdiagnosis of CD.

Case presentation

A 42-year-old woman, married and with two children, was referred to our hospital outpatient gastrointestinal clinic for a 4 months' history of post-prandial heartburn with frequent regurgitations, fatigue and change in bowel movements (4–5 soft stools). At the moment of the first consult, a written informed consent on the publication of personal information was obtained from the patient. She had experienced unintentional weight loss of 3 kg in about one month despite normal or even increased food intake. In her clinical history no previous significant gastrointestinal symptoms were present. The patient's older sister had been diagnosed of coeliac disease at age 20. Her personal and family history was otherwise unremarkable. She first underwent biochemical investigations including immunoglobulin A (IgA) anti-tissue transglutaminase antibodies (anti-tTG) and stool parasitological and cultural analysis. Serological testing showed normal IgA levels and negativity for anti-tTG levels and antiendomy-sial antibodies (Ema). The patient's ferritin was 33 mg/l (n.v. 30–400 mg/l), serum folate was lower than 5 nmol/l (n.v. > 7 nmol/l), haemoglobin level was normal as well as white blood cells and platelet count. The result of stool

analysis was negative for parasites and ova. Since symptoms persisted, she was then referred for an upper GI endoscopy. Esophageal and gastric mucosa did not show any macroscopic alterations. Duodenal folds were normally represented as well as mucosa. Multiple gastric antrum and corpus-fundus mucosa biopsies were taken along with biopsies from the bulb and second part of duodenum (at least four).

Gastric biopsies showed a *Helicobacter Pylori* (HP) pan-gastritis while duodenal mucosa showed villous atrophy (Fig. 1) associated with an increase in intraepithelial T lymphocyte (IEL) numbers up to more than 40 IEL/100 epithelial cells (EC), recognized by CD3 immunostaining (Fig. 2). The histologic features were consistent with a diagnosis of coeliac disease Marsh type 3b [6, 7]. She was informed of the result and advised to begin gluten-free diet (GFD). After 4 weeks of GFD the patient didn't experience any improvement of symptoms, and bowel movements with abdominal pain increased to around 6–7 daily; she was advised to prompting repeat further stool examinations. Genetic evaluation for alleles HLA specific for coeliac disease was also requested. At the same time, in order to re-evaluate initial diagnosis, duodenal biopsies were reviewed and a careful study of the duodenal mucosa showed the presence of scattered crescent-shaped randomly oriented trophozoites of *Giardia* on the luminal surface of the duodenal wall (Fig. 3). The organisms were minute, easily overlooked or mistaken for detached intestinal epithelial cells or erythrocytes. Subsequently, results of the second stool examinations revealed the presence of *G. lamblia* with findings of trophozoites and cysts. The patient was consequently treated with metronidazole, 500 mg twice daily for 6 days, showing a prompt response with a reduced frequency of diarrhea in the following days. The genetic results showed DQA1*03 and DQB1*03:02 alleles codifying for HLA-DQ8, otherwise compatible with CD diagnosis. In the following weeks, the patient intermittently maintained a GFD, but observed no difference in her well-being. Stool examination was repeated 2 months after the end of antibiotic therapy with negative results. After about 2 months of GFD she was invited to discontinue it. She subsequently performed eradication therapy for HP with triple therapy of metronidazole, tetracycline and bismuth (Pylera®).

Around 6 months later, the patient did not complain gastrointestinal symptoms. In January 2017 she repeated serological tests and a follow-up esophagogastroduodenoscopy. No alterations were found in haemoglobin, folic acid, cholesterol, triglycerides and antibodies (anti-tTG and Ema) levels. Multiple duodenal biopsies were performed, showing normal histologic appearance of the mucosa with normal finger-like villi, no evidence of increased IEL numbers and complete absence of crescent-shaped *Giardia* trophozoites (Fig. 4). The gastric biopsies showed

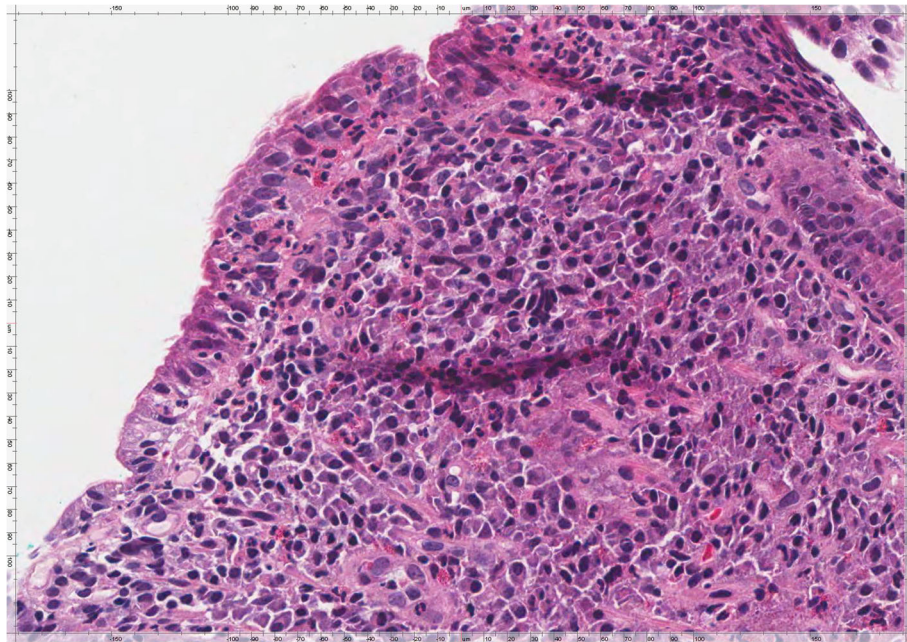

Fig. 1 Duodenal mucosa showing villous atrophy associated with increased intraepithelial lymphocyte (IEL) numbers and an unusual large number of intraepithelial granulocytes. The lamina propria is completely filled by chronic inflammatory cells with some scattered eosinophils (H&E, $\times 400$)

resolution of active HP gastritis. The patient showed no clinical signs of CD and the conclusion was that the clinical scenario could be fully explained by giardiasis.

Discussion and conclusions

This case report demonstrates how differential diagnosis can be challenging in coeliac disease diagnostic work-up.

Differently from the past, presence of duodenal villous atrophy cannot be defined as coeliac disease landmark at first sight [4]. Nowadays, the morphologic/histological changes in coeliac disease are characteristic but not specific and they must be evaluated in conjunction with clinical and laboratory evidence such as malabsorption, specific serum antibody levels and response to a gluten-free diet

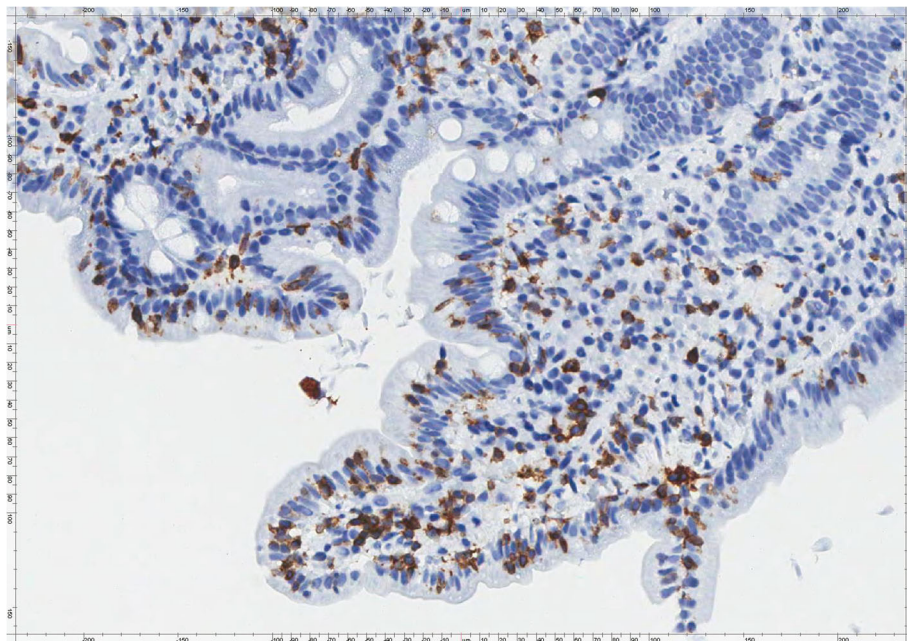

Fig. 2 CD3 immunostaining of duodenal mucosa showing an increased number of CD3+ T IEL ($\times 320$)

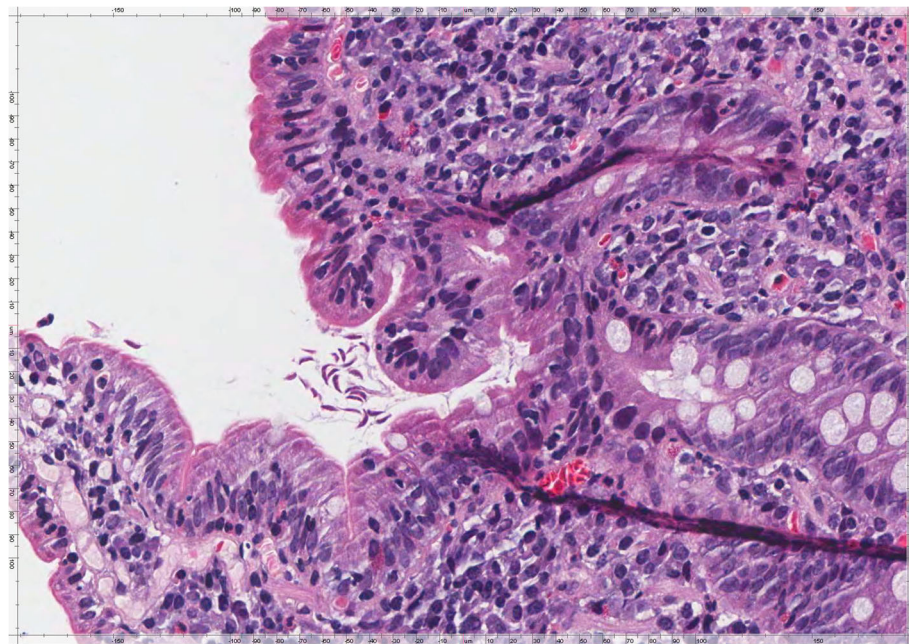

Fig. 3 Duodenal mucosa showing the presence of scattered crescent-shaped randomly oriented trophozoites of *Giardia* on the luminal surface of the duodenal wall (H&E, $\times 400$)

[8]. Various other pathological conditions mimicking coeliac disease may cause malabsorption syndrome [9]. In Giardiasis, the villous architecture is usually normal (96% of investigated patients) [5], mainly affecting the lamina propria, in which lymphoid hyperplasia and increased numbers of chronic inflammatory cells and eosinophils

are seen. Sometimes, *Giardia lamblia* can induce increase of duodenal intraepithelial lymphocytes associated or not to crypt hyperplasia and different grades of villous atrophy [10–12]. These alterations lead to a significant range of symptoms going from abdominal chronic pain to diarrhea and signs of malabsorption [13].

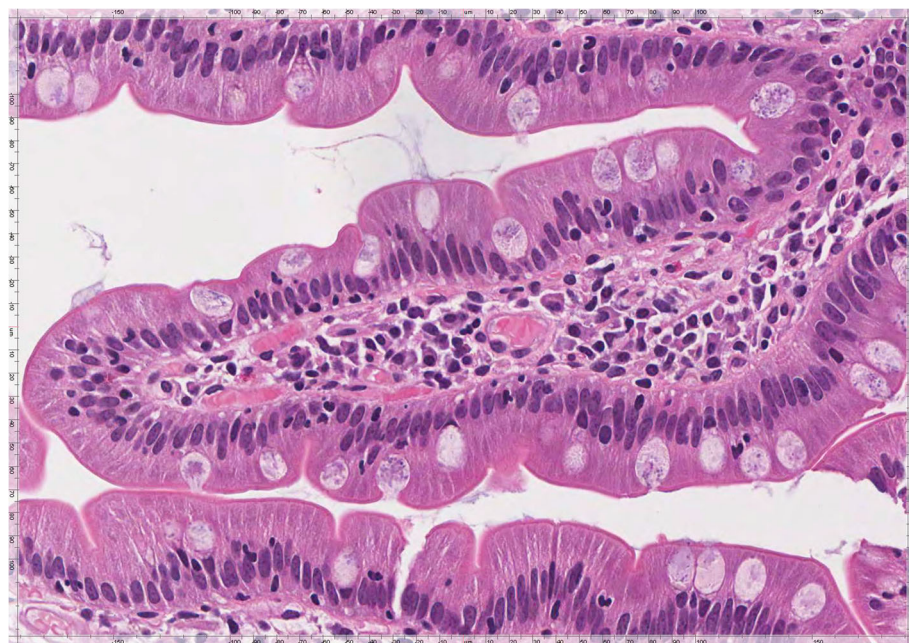

Fig. 4 Duodenal mucosa showing a normal histologic appearance with normal finger-like villi, no evidence of increased IEL numbers and complete absence of crescent-shaped *Giardia* trophozoites (H&E, $\times 400$)

In this case, the mucosa was mainly affected by evident villous atrophy associated with massive intraepithelial lymphocytosis and rich infiltration in the lamina propria by inflammatory cells. On this basis, the histologic features were more consistent with a diagnosis of coeliac disease rather than of duodenal *Giardia* infection.

However, only accurate clinical information associated with a thorough evaluation of duodenal mucosa was able to avoid misdiagnosis of coeliac disease in the present case of *Giardia lamblia* infection.

Discerning coeliac disease from Giardiasis is pivotal in order to proceed to adequate treatment. In this specific case report, strict follow-up played a key-role in achieving the final diagnosis in a limited time. In the present case, re-evaluation of clinical history and the further investigations carried out allowed to reach a final correct diagnosis in a relatively short period of time.

Recent case series and systematic reviews have shown that a wrong CD diagnosis can be reached in a consistent percentage of seronegative patients [3, 12]. In fact, a recent study on 200 seronegative patients showed a percentage of seronegative non-coeliac disease patients of 69% [14]. These patients had different causes of villous atrophy, such as giardiasis, drugs mucosal damage, Crohn disease and autoimmune enteropathy; even if some cases remained unknown [12, 14]. Until 10 years ago, prevalence of seronegative CD was reported to be around 10 to 20% [15, 16]. Nowadays, due to the increased sensitivity of serological assays (anti-tTG and Ema detection) and to the acknowledgement of different alternative diagnosis of villous atrophy and their specific diagnostic work-up, this percentage decreased to 3–5% of the total number of patients with a real diagnosis of CD [12, 17].

For these reasons, clinical, biochemical and histological re-evaluation is mandatory in some settings. Also $\gamma\delta$ intraepithelial lymphocytes evaluation through flow cytometry could be a useful tool to exclude differential diagnosis [18].

It has been reported that about 0.11% of patients of industrialized countries presented with overt *Giardia duodenalis* infection [5]. However, the same countries have shown a giardia seroprevalence up to 2%. The gold standard for *Giardia* infection diagnosis is the microscopic analysis of fecal samples in order to search for cysts and trophozoites [19], but false-negative results are commonly found due to variable parasite excretion, cyclicity of cysts or due to a low number of organisms present in the sample [20]. Considering also our case report, in case of high suspicious of parasitic infection, we suggest the examination of 3 stool samples or other diagnostic tests such as ELISA (enzyme-linked immunosorbent assay), rapid tests (immunochromatographic tests), and the detection of *Giardia* specific genes by PCR in order to avoid false negative results.

In conclusion, our case report underlines how villous atrophy alone may not automatically establish a diagnosis of coeliac disease. Indeed, since intestinal villous atrophy can be associated to other intestinal and/or systemic diseases, when considering coeliac disease and its differential diagnosis, a pivotal importance must be recognized to clinical scenario and antibodies positivity. This case report clearly shows how CD diagnosis can sometimes be manifold. Indeed, different diagnostic tools and a multi-step approaches have been used to determine the final diagnosis.

Abbreviations

Anti tTG: Anti-tissue transglutaminase antibodies;
EGDS: Esophagogastroduodenoscopy; Ema: Antiendomysial antibodies;
GFD: Gluten-free diet; HP: *Helicobacter Pylori*; IEL: Intraepithelial T lymphocyte; IgA: Immunoglobulin A

Acknowledgements

The authors wish to thank Mrs. Alessandra Meo and Dr. Eugenia Policicchio, MD for their contributions.

Funding

No funding was obtained for this study.

Availability of data and materials

Not Applicable.

Authors' contributions

VDC, VPDM, GG, GA, CC and BA enrolled, treated and followed up the patient, conceived the report, written and revised the manuscript. SU and ADC prepared and analyzed histology samples. All authors read and approved the final version of the manuscript.

Ethics approval and consent to participate

Written informed consent was obtained from the patient at the time of first consult.

Consent for publication

Written informed consent was obtained from the patient at the time of first consult.

Competing interests

The authors declare that they have no competing interests.

Publisher's Note

Springer Nature remains neutral with regard to jurisdictional claims in published maps and institutional affiliations.

Author details

¹Gastroenterology and Gastrointestinal Endoscopy Unit, Sant'Andrea University Hospital, "Sapienza" University of Rome, Rome, Italy. ²Paediatric Allergology, Allergology Unit, "Policlinico Umberto I" University Hospital, "Sapienza" University of Rome, Rome, Italy. ³Pathology Unit, Azienda Ospedaliera Sant'Andrea, "Sapienza" University of Rome, Rome, Italy. ⁴Digestive Endoscopy Unit, Sant'Andrea University Hospital, "Sapienza" University of Rome, Via di Grottarossa 1035-1039, 00189 Rome, Italy.

Received: 14 July 2018 Accepted: 23 October 2018

Published online: 03 November 2018

References

1. Fasano A, Catassi C. Clinical practice. Celiac disease. *N Engl J Med*. 2012; 367(25):2419–26.
2. Ludvigsson JF, Bai JC, Biagi F, Card TR, Ciacci C, Ciclitira PJ, et al. Diagnosis and management of adult coeliac disease: guidelines from the British Society of Gastroenterology. *Gut*. 2014;63(8):1210–28.

3. DeGaetani M, Tennyson CA, Lebwohl B, Lewis SK, Abu Daya H, Arguelles-Grande C, et al. Villous atrophy and negative celiac serology: a diagnostic and therapeutic dilemma. *Am J Gastroenterol*. 2013;108(5):647–53.
4. Pallav K, Leffler DA, Tariq S, Kabbani T, Hansen J, Peer A, et al. Noncoeliac enteropathy: the differential diagnosis of villous atrophy in contemporary clinical practice. *Aliment Pharmacol Ther*. 2012;35(3):380–90.
5. Zylberberg HM, Green PH, Turner KO, Genta RM, Lebwohl B. Prevalence and predictors of Giardia in the United States. *Dig Dis Sci*. 2017;62(2):432–40.
6. Marsh MN. Gluten, major histocompatibility complex, and the small intestine. A molecular and immunobiologic approach to the spectrum of gluten sensitivity ('celiac sprue'). *Gastroenterology*. 1992;102(1):330–54.
7. Oberhuber G, Granditsch G, Vogelsang H. The histopathology of coeliac disease: time for a standardized report scheme for pathologists. *Eur J Gastroenterol Hepatol*. 1999;11(10):1185–94.
8. Rubio-Tapia A, Hill ID, Kelly CP, Calderwood AH, Murray JA. American College of G. ACG clinical guidelines: diagnosis and management of celiac disease. *Am J Gastroenterol*. 2013;108(5):656–76 quiz 77.
9. Babbin BA, Crawford K, Sitaraman SV. Malabsorption work-up: utility of small bowel biopsy. *Clin Gastroenterol Hepatol*. 2006;4(10):1193–8.
10. Mastropasqua E, Rolandi R, Farruggio A, Lirussi F. Giardia duodenalis: a confounding factor for the diagnosis of celiac disease. *J Clin Gastroenterol*. 2003;36(2):185–6.
11. Oberhuber G, Kastner N, Stolte M. Giardiasis: a histologic analysis of 567 cases. *Scand J Gastroenterol*. 1997;32(1):48–51.
12. Schieppatti A, Biagi F, Fraternale G, Vattiato C, Balduzzi D, Agazzi S, et al. Short article: mortality and differential diagnoses of villous atrophy without coeliac antibodies. *Eur J Gastroenterol Hepatol*. 2017;29(5):572–6.
13. Lebwohl B, Deckelbaum RJ, Green PH. Giardiasis. *Gastrointest Endosc*. 2003; 57(7):906–13.
14. Aziz I, Peerally MF, Barnes JH, et al. The clinical and phenotypical assessment of seronegative villous atrophy; a prospective UK centre experience evaluating 200 adult cases over a 15-year period (2000–2015). *Gut*. 2017;66(9):1563–72.
15. Abrams JA, Diamond B, Rotterdam H, Green PH. Seronegative celiac disease: increased prevalence with lesser degrees of villous atrophy. *Dig Dis Sci*. 2004;49:546–50.
16. Dickey W, Hughes DF, McMillan SA. Reliance on serum endomysial antibody testing underestimates the true prevalence of coeliac disease by one fifth. *Scand J Gastroenterol*. 2000;35:181–3.
17. Schieppatti A, Sanders DS, Biagi F. Seronegative coeliac disease: clearing the diagnostic dilemma. *Curr Opin Gastroenterol*. 2018;34(3):154–8.
18. Valle J, Morgado JMT, Ruiz-Martín J, et al. Flow cytometry of duodenal intraepithelial lymphocytes improves diagnosis of celiac disease in difficult cases. *United European Gastroenterol J*. 2017;5(6):819–26.
19. Cama VA, Mathison BA. Infections by intestinal Coccidia and Giardia duodenalis. *Clin Lab Med*. 2015;35(2):423–44.
20. Soares R, Tasca T. Giardiasis: an update review on sensitivity and specificity of methods for laboratorial diagnosis. *J Microbiol Methods*. 2016;129:98–102.

Ready to submit your research? Choose BMC and benefit from:

- fast, convenient online submission
- thorough peer review by experienced researchers in your field
- rapid publication on acceptance
- support for research data, including large and complex data types
- gold Open Access which fosters wider collaboration and increased citations
- maximum visibility for your research: over 100M website views per year

At BMC, research is always in progress.

Learn more biomedcentral.com/submissions

